

BJP

Belgian Journal of Paediatrics

Publication of the Belgian Society of Paediatrics



BELGISCHE VERENIGING
VOOR KINDERGENEESKUNDE
SOCIÉTÉ BELGE DE PÉDIATRIE

2024 - Volume 26 - number 1 - March



Insights

The Belgian Society of Paediatrics and its Journals

Child Advocacy

The 10 Key Recommendations from the 'Care for the Child' Plan

Research article

Feasibility and safety of early mobilization in critically ill children: A prospective experimental study

Success rate of primary percutaneous balloon angioplasty in children with Pulmonary Stenosis and Noonan syndrome

In vitro measurement of the deposition of budesonide, ipratropium bromide and salbutamol, administered by jet nebulizing into a neonatal high flow nasal cannula system

Review articles

Caudal regression syndrome:
2 Case reports and literature review

Severe hypotonia and developmental delay due to an EBF3 pathogenic variant. Clinical implications of a molecular defect and narrative review

Case report

Ramsay-Hunt Syndrome in an 8-Year-Old Girl, Case Report and Literature Review

Pyometra in an 8-year-old prepubertal girl without congenital malformities, a case report

Varicella Zoster Virus reactivation causing meningitis in a 12-year-old immunocompetent girl, a case report

Van Wyk-Grumbach Syndrome: case report and review of the literature

Diagnosis of Fanconi Anaemia in child with massive pulmonary embolism: case report and literature review

Multifocal Invasive Group A Streptococcus Infection in a Previously Healthy 17-Month-Old Child: A Rare Case Report

Juvenile trabecular ossifying fibroma in an 12 year old patient, a case report

Pseudomonas aeruginosa skin infections in two immunocompetent children under one year of age

Vomiting, constipation, and weight loss as presenting symptoms of primary hyperparathyroidism in a paediatric patient: a case report

Capillary malformation – arteriovenous malformation syndrome (CM-AVM): a diagnosis not to be missed

Made in Belgium

Burden of Helicobacter pylori infection in children undergoing upper gastrointestinal endoscopy in Vietnam

Exploring the Immune Horizon: Systemic Inflammatory Diseases in the Era of SARS-CoV-2 and Beyond

Belgische Vereniging voor Kindergeneeskunde
Soci�t� Belge de P�diatrie

QUARTERLY

ISSN 2466-8907 (printed version)

ISSN 2566-1558 (digital version)

V.U./E.R. C. Chantrain (CHC-Li�ge), M. Raes (KUL)

UZ Leuven, Herestraat 49, 3000 Leuven

E-mail: BJ-Ped@hotmail.com

If you don't recommend
MenB vaccination to
your patients,

who will?

81% van de ouders beschouwt hun arts als een primaire bron van informatie over vaccinatie voor hun kinderen. (n=800)²



BEXSERO is geïndiceerd voor de actieve immunisatie van personen van 2 maanden en ouder tegen invasieve meningokokkenziekte veroorzaakt door Neisseria meningitidis groep B.¹

VERKORTE SAMENVATTING VAN DE PRODUCTKENMERKEN: Gelieve de Samenvatting van de Productkenmerken te raadplegen voor de volledige informatie over het gebruik van dit geneesmiddel. **NAAM VAN HET GENEESMIDDEL:** Bexsero suspensie voor injectie in voorgevulde spuit. Meningokokken groep Bvaccin (rDNA, component, geadsorbeerd), EU/1/12/812/001-EU/1/12/812/002-EU/1/12/812/003-EU/1/12/812/004. Farmacotherapeutische categorie: meningokokkenvaccins, ATCode: J07AH09. **KWALITATIEVE EN KWANTITATIEVE SAMENSTELLING:** Een dosis (0,5 ml) bevat: Recombinant Neisseria meningitidis groep B NHBAfusieiwit^{1,2,3}; 50 microgram • Recombinant Neisseria meningitidis groep B NadAeiwit^{1,2,3}; 50 microgram • Recombinant Neisseria meningitidis groep B fHbpfusieiwit^{1,2,3}; 50 microgram • Buitenmembraanvesikels (BMV) van Neisseria meningitidis groep Bstam. NZ98/254, gemeten als hoeveelheid totaal eiwit dat PorA P1.4 bevat²; 25 microgram • ¹ Geproduceerd in E. colicellen door recombinant DNA-technologie - ² Geadsorbeerd aan aluminiumhydroxide (0,5 mg Al³⁺) - ³ NHBA (Neisseria heparinebindend antigeen), NadA (Neisseria adhesine A), fHbp (factor Hbindend eiwit). Voor de volledige lijst van hulpstoffen, zie rubriek 6.1 van de volledige SPK. **FARMACEUTISCHE VORM:** Suspensie voor injectie. Melkwitte vloeibare suspensie. **KLINISCHE GEGEVENS: Therapeutische indicaties:** Bexsero is geïndiceerd voor de actieve immunisatie van personen van 2 maanden en ouder tegen invasieve meningokokkenziekte veroorzaakt door Neisseria meningitidis groep B. Bij het vaccineren moet rekening worden gehouden met het effect van invasieve ziekte bij verschillende leeftijdsgroepen, evenals met de variabiliteit van de epidemiologie van antigenen voor groep B stammen in verschillende geografische gebieden. Zie rubriek 5.1 van de volledige SPK voor informatie over bescherming tegen specifieke groep B stammen. Dit vaccin dient te worden gebruikt in overeenstemming met officiële aanbevelingen. **Dosering en wijze van toediening: Dosering: Tabel 1. Samenvatting van de dosering: Leeftijd bij eerste dosis: Zuigelingen van 2 tot en met 5 maanden⁴; Primaire immunisatie: Drie doses, elk van 0,5 ml. Intervallen tussen primaire doses: Niet minder dan 1 maand. Booster: Ja, één dosis tussen 12 en 15 maanden oud met een interval van ten minste 6 maanden tussen de primaire serie en de booster^{5,6}. - Primaire immunisatie: Twee doses, elk van 0,5 ml. Intervallen tussen primaire doses: Niet minder dan 2 maanden. Booster: Ja, één dosis tussen 12 en 15 maanden oud met een interval van ten minste 6 maanden tussen de primaire serie en de booster^{5,6}. • Leeftijd bij eerste dosis: Zuigelingen van 6 tot en met 11 maanden: Primaire immunisatie: Twee doses, elk van 0,5 ml. Intervallen tussen primaire doses: Niet minder dan 2 maanden. Booster: Ja, één dosis in het tweede levensjaar met een interval van minimaal 2 maanden tussen de primaire serie en de booster^{5,6}. • Leeftijd bij eerste dosis: Kinderen van 12 tot en met 23 maanden: Primaire immunisatie: Twee doses, elk van 0,5 ml. Intervallen tussen primaire doses: Niet minder dan 2 maanden. Booster: Ja, één dosis met een interval van 12 tot en met 23 maanden tussen de primaire serie en de booster^{5,6}. • Leeftijd bij eerste dosis: Kinderen van 2 tot en met 10 jaar: Primaire immunisatie: Twee doses, elk van 0,5 ml. Intervallen tussen primaire doses: Niet minder dan 1 maand. Booster: Een booster^{5,6} dient overwogen te worden bij personen met een blijvend risico op blootstelling aan meningokokkenziekte, op basis van officiële aanbevelingen⁴. • Leeftijd bij eerste dosis: Adolescenten (11 jaar of ouder) en volwassenen⁴: Primaire immunisatie: Twee doses, elk van 0,5 ml. Intervallen tussen primaire doses: Niet minder dan 1 maand. Booster: Een booster^{5,6} dient overwogen te worden bij personen met een blijvend risico op blootstelling aan meningokokkenziekte, op basis van officiële aanbevelingen⁴. • * De eerste dosis moet niet worden gegeven op de leeftijd jonger dan 2 maanden. De veiligheid en werkzaamheid van Bexsero bij zuigelingen jonger dan 8 weken zijn nog niet vastgesteld. Er zijn geen gegevens beschikbaar. - ⁴ In geval van uitstel mag de booster niet later dan op een leeftijd van 24 maanden worden gegeven. - ⁵ Zie rubriek 5.1 van de volledige SPK. De noodzaak voor en tijdsplanning van een booster^{5,6} na dit vaccinatieschema is niet vastgesteld. - ⁶ Zie rubriek 5.1 van de volledige SPK. - * Gegevens over volwassenen ouder dan 50 jaar ontbreken. **Wijze van toediening:** Het vaccin wordt toegediend via een diepe intramusculaire injectie, bij voorkeur in het anterolaterale gedeelte van de dij bij zuigelingen, of in de streek van de deltapas van de bovenarm bij oudere personen. Als meer dan één vaccin tegelijk wordt toegediend, moeten afzonderlijke injectieplaatsen worden gebruikt. Het vaccin mag niet intraveneus, subcutaan of intradermaal worden toegediend, en mag niet worden gemengd met andere vaccins in dezelfde spuit. Voor instructies over het hanteren van het vaccin voorafgaand aan toediening, zie rubriek 6.6 van de volledige SPK. **Contraindicaties:** Overgevoeligheid voor de werkzame stof(en) of voor een van de in rubriek 6.1 van de volledige SPK vermelde hulpstoffen. **Bijwerkingen: Overzicht van het veiligheidsprofiel:** De veiligheid van Bexsero is geëvalueerd in 17 onderzoeken, inclusief 10 gerandomiseerde gecontroleerde klinische studies met 10.565 proefpersonen (vanaf de leeftijd van 2 maanden) die minimaal één dosis Bexsero toegediend kregen. Van de personen die Bexsero toegediend kregen, waren 6.837 zuigelingen en kinderen (jonger dan 2 jaar), 1.051 kinderen (van 2 tot 10 jaar) en 2.677 adolescenten en volwassenen. Van de proefpersonen die de primaire immunisatieserie voor zuigelingen van Bexsero toegediend kregen, kregen 3.285 een booster^{5,6} in het tweede levensjaar. De meest voorkomende lokale en systemische bijwerkingen bij zuigelingen en kinderen (jonger dan 2 jaar) die in klinische studies zijn waargenomen, waren gevoeligheid en erytheem op de injectieplaats, koorts en prikkelbaarheid. In klinische onderzoeken bij zuigelingen gevacineerd op de leeftijden van 2, 4 en 6 maanden, is bij 69% tot 79% van de proefpersonen melding gemaakt van koorts (≥ 38°C) wanneer Bexsero gelijktijdig werd toegediend met standaardvaccins (die de volgende antigenen bevatten: 7-valent pneumokokkenconjugaat, difterie, tetanus, acellulaire pertussis, hepatitis B, geïnactiveerde poliomyelitis en Haemophilus influenzae type b) in vergelijking met 44% tot 59% van de proefpersonen die alleen de standaardvaccins kregen toegediend. Bij zuigelingen die Bexsero en standaardvaccins toegediend kregen, is ook vaak melding gemaakt van het gebruik van antipyretica. Wanneer alleen Bexsero werd toegediend, kwam koorts bij zuigelingen even vaak voor als bij standaardzuigelingenvaccins die tijdens klinische studies werden toegediend. Eventuele koorts volgde in het algemeen een voorspelbaar patroon, waarbij de meeste koortsvallen de dag na de vaccinatie over waren. De meest voorkomende lokale en systemische bijwerkingen waargenomen bij adolescenten en volwassenen waren pijn op de injectieplaats, malaise en hoofdpijn. Er is geen toename waargenomen in de incidentie of ernst van bijwerkingen bij opeenvolgende doses in de vaccinatiereeks. **Tabel met bijwerkingen:** Bijwerkingen (na primaire immunisatie of booster^{5,6}) die ten minste als mogelijk gerelateerd aan de vaccinatie kunnen worden beschouwd, zijn naar frequentie ingedeeld. De frequentie is als volgt geclassificeerd: Zeer vaak: (≥ 1/10) - Vaak: (≥ 1/100, < 1/10) - Soms: (≥ 1/1.000, < 1/100) - Zelden: (≥ 1/10.000, < 1/1.000) - Zeer zelden: (< 1/10.000) - Niet bekend: (kan met de beschikbare gegevens niet worden bepaald). De bijwerkingen worden binnen elke frequentiegroep gerangschikt in aflopende volgorde van ernst. Naast de meldingen uit klinische onderzoeken, zijn ook de wereldwijd ontvangen vrijwillige meldingen over bijwerkingen van Bexsero sinds de introductie op de markt in de volgende lijst opgenomen. Aangezien deze bijwerkingen vrijwillig zijn gemeld door een populatie van onbekende omvang, is het niet altijd mogelijk om een betrouwbare schatting van de frequentie te geven en worden ze daarom hier vermeld met de frequentie Niet bekend. **Zuigelingen en kinderen (tot en met 10 jaar):** **Bloed- en lymfestelselaandoeningen:** Niet bekend: lymfadenopathie. **Immuunsysteemaandoeningen:** Niet bekend: allergische reacties (waaronder anafylactische reacties). **Voedings- en stofwisselingsstoornissen:** Zeer vaak: eetstoornissen. **Zenuwstelselaandoeningen:** Zeer vaak: slaperigheid, ongewoon huilen, hoofdpijn. - Soms: insulinen (inclusief febrile insulinen). - Niet bekend: hypotoon-hyporesponsieve episode, meningeale prikkeling (tekenen van meningeale prikkeling zoals stijfheid van de nek of fotofobie zijn kort na de vaccinatie sporadisch gemeld. Deze symptomen waren mild en van voorbijgaande aard). **Bloedvataandoeningen:** Soms: bleekheid (zelden na booster). - Zelden: ziekte van Kawasaki. **Maagdarmsstelselaandoeningen:** Zeer vaak: diarree, braken (soms na booster). **Huid en onderhuidaandoeningen:** Zeer vaak: huiduitslag (kinderen van 12 tot en met 23 maanden) (soms na booster). - Vaak: huiduitslag (zuigelingen en kinderen van 2 tot en met 10 jaar). - Soms: eczeem. - Zelden: urticaria. - **Skeletspierstelsel en bindweefsel-aandoeningen:** Zeer vaak: artralgie. **Algemene aandoeningen en toedieningsplaatsstoornissen:** Zeer vaak: koorts (≥ 38°C), gevoeligheid op de injectieplaats (inclusief ernstige gevoeligheid op de injectieplaats, gedefinieerd als huilen wanneer de geïnjecteerde ledemaat wordt bewogen), erytheem op de injectieplaats, zwelling op de injectieplaats, verharding op de injectieplaats, prikkelbaarheid. Soms: koorts (≥ 40°C). - Niet bekend: injectieplaatsreacties (inclusief uitgebreide zwelling van de gevaccineerde ledemaat, blaren op of rondom de injectieplaats en een nodus op de injectieplaats die meer dan een maand kan aanhouden). **Adolescenten (van 11 jaar en ouder) en volwassenen:** **Bloed- en lymfestelselaandoeningen:** Niet bekend: lymfadenopathie. **Immuunsysteemaandoeningen:** Niet bekend: allergische reacties (waaronder anafylactische reacties). **Zenuwstelselaandoeningen:** Zeer vaak: hoofdpijn. - Niet bekend: syncope of vasovagale reacties op een injectie, meningeale prikkeling (tekenen van meningeale prikkeling zoals stijfheid van de nek of fotofobie zijn kort na de vaccinatie sporadisch gemeld. Deze symptomen waren mild en van voorbijgaande aard). **Maagdarmsstelselaandoeningen:** Zeer vaak: misselijkheid. **Huid en onderhuidaandoeningen:** Niet bekend: huiduitslag. **Skeletspierstelsel en bindweefsel-aandoeningen:** Zeer vaak: myalgie, artralgie. **Algemene aandoeningen en toedieningsplaatsstoornissen:** Zeer vaak: pijn op de injectieplaats (inclusief ernstige pijn op de injectieplaats, gedefinieerd als niet in staat normale dagelijkse activiteiten uit te voeren), zwelling op de injectieplaats, verharding op de injectieplaats, erytheem op de injectieplaats, malaise. - Niet bekend: koorts, injectieplaatsreacties (inclusief uitgebreide zwelling van de gevaccineerde ledemaat, blaren op of rondom de injectieplaats en een nodus op de injectieplaats die meer dan een maand kan aanhouden). **Melding van vermoedelijke bijwerkingen:** Het is belangrijk om na toelating van het geneesmiddel vermoedelijke bijwerkingen te melden. Op deze wijze kan de verhouding tussen voordelen en risico's van het geneesmiddel voortdurend worden gevolgd. Beroepsbeoefenaren in de gezondheidszorg wordt verzocht alle vermoedelijke bijwerkingen te melden via het nationale meldsysteem: **België:** Federaal Agentschap voor Geneesmiddelen en Gezondheidsproducten - Afdeling Vigilantie - Postbus 97 - 1000 Brussel - Madou - Website: www.eenbijwerkingmelden.be - e-mail: adr@fagg.be. **Luxemburg:** Centre Régional de Pharmacovigilance de Nancy ou Division de la pharmacie et des médicaments de la Direction de la santé. Site internet: www.guichet.lu/pharmacovigilance. **HOUDER VAN DE VERGUNNING VOOR HET IN DE HANDEL BRENGEN:** GSK Vaccines S.r.l, Via Fiorentina 1, 53100 Siena, Italië. **DATUM VAN DE GOEDKEURING VAN DE TEKST:** 26/04/2023 (v15). **AFLEVERINGSWIJZE:** Op medisch voorschrift. **References:** 1. SmpC Bexsero. 2. Schmitt JH, Booy R, Astron R, et al. How to optimize the coverage rate of infant and adult immunisations in Europe. BMC Med. 2007;5:11. doi:10.1186/1741-7015-5-11.**

PM-BE-BEX-ADVR-230001 - Augustus 2023 | VU: GlaxoSmithKline Pharmaceuticals s.a./n.v. Site Apollo Avenue Pascal, 2-4-6 1300 Waver Belgium

GSK

Editorial Board

Founding editors

L. Corbeel, W. Proesmans

Chief Editors

C. Chantrain, M. Raes

Associate Editors

C. Barrea, O. Danhaive, I. Decuyper, S. De Rechter,
E. Duval, V. Guy-Viterbo, L. Hoste, L. Panneel, A. Roctus, I.
Roggen, K. Van De Maele, Y. Vandenplas, K. van Hoeve,
A. Vuckovic, M. Wojciechowski

Secretariat

N. Meignen

Universities

G. Buyse (UZ Leuven), MF Dresse (ULG),
P. Smeesters (ULB), S. Van Daele (UZ Gent)
I. Gies (VUB), S. Moniotte (UCL), S. Verhulst (UZA)

BVK-SBP Executive Committee

M. Raes, President
S. Moniotte, Vice-president
G. Buyse, Secretary
P. Smeesters, Secretary
A. Raes, Treasurer
A. Malfroot, Past-president
D. Van Gysel, International societies
K Van De Maele, Social Media

Associations

A. Bael (WVK)
P. Philippet (GBPF)

Belgian Academy of Paediatrics

A. De Guchtenaere, President
S. Moniotte, vice-president
T. Jonckheer, Secretary
P. Philippet, treasurer



Contents

• Editorial	5
• Insights	
The Belgian Society of Paediatrics and its Journals	6
Willem Proesmans	
• Child Advocacy	
The 10 Key Recommendations from the 'Care for the Child' Plan	8
Ann De Guchtenaere	
• Research article	
Feasibility and safety of early mobilization in critically ill children: A prospective experimental study	11
Damien Moerman, Gregory Reyckler, Pauline Bednarek, Stephan Clément de Cléty, Thierry Detaille, Laurent Houtekie	
Success rate of primary percutaneous balloon angioplasty in children with Pulmonary Stenosis and Noonan syndrome	17
Lukas Rubbens, Laura Muiño-Mosquera, Joseph Panzer, Daniel De Wolf, Hans De Wilde, Katya De Groote, Ilse Meerschaut, Wendy Dewals, Luc Bruydonckx, Kristof Vandekerckhove, Mahmoud Zaqout	
In vitro measurement of the deposition of budesonide, ipratropium bromide and salbutamol, administered by jet nebulizing into a neonatal high flow nasal cannula system	23
Koenraad Smets, Marlies Van Overwalle, Marie Pauwels, Alain G. Verstraete, Sarah Van Vooren	
• Review articles	
Caudal regression syndrome: 2 Case reports and literature review	29
Magalie Heylen, Katrien Jansen	
Severe hypotonia and developmental delay due to an EBF3 pathogenic variant. Clinical implications of a molecular defect and narrative review	34
Caroline Van Kerkhoven, Luty Mumba, Julie Harvengt, Jean-Paul Misson	
• Case report	
Ramsay-Hunt Syndrome in an 8-Year-Old Girl, Case Report and Literature Review	40
Anna Driesen, Tamasz Bernaerts	
Pyometra in an 8-year-old prepubertal girl without congenital malformities, a case report	44
Annemie Luyckx, Koen Kaïret, Elisabeth Elst	
Varicella Zoster Virus reactivation causing meningitis in a 12-year-old immunocompetent girl, a case report	46
Tessa Van der Auwera, Luc Pattyn, Aalt Van Roest	
Van Wyk-Grumbach Syndrome: case report and review of the literature	48
Victoria Collet, Jean-René Nelson, Caroline Beau	
Diagnosis of Fanconi Anaemia in child with massive pulmonary embolism: case report and literature review	53
Pierre H. François, Lucie Rouffange, Stefan Schiffers, Pierre Philippet, Christophe Chantrain	
Multifocal Invasive Group A Streptococcus Infection in a Previously Healthy 17-Month-Old Child: A Rare Case Report	57
Ysaline Marchione, Marc Hainaut	
Juvenile trabecular ossifying fibroma in an 12 year old patient, a case report	59
Mara Lahr, Marc Servais, Jean-Evrard Cabay, Eugène Mutijima Nzaramba, Marie-Françoise Dresse, Claire Geurten	
Pseudomonas aeruginosa skin infections in two immunocompetent children under one year of age	62
Charlotte Dupriez, Marine Creuven, Christelle Christiaens, Vincent Bernier	
Vomiting, constipation, and weight loss as presenting symptoms of primary hyperparathyroidism in a paediatric patient: a case report	65
Anneleen Engelen, Eline Hensels, Marieke Den Brinker, Hilde Dotremont, Annick France, Karolien Van De Maele	
Capillary malformation – arteriovenous malformation syndrome (CM-AVM): a diagnosis not to be missed	68
Phaedra Willaert, Hannelore De Maeseneer, Dirk Van Gysel	
• Made in Belgium	
Burden of Helicobacter pylori infection in children undergoing upper gastrointestinal endoscopy in Vietnam	71
PhD thesis presented on November 28 th , 2023 at the Université Libre de Bruxelles, Belgium by CamTu Nguyen	
Exploring the Immune Horizon: Systemic Inflammatory Diseases in the Era of SARS-CoV-2 and Beyond	73
TPhD thesis presented on November 16 th , 2023 at Ghent University, Ghent, Belgium by Levi Hoste	

NOUVEAU: PODCAST ACCRÉDITÉ POUR LES MÉDECINS SUR L'ALLERGIE AUX PROTÉINES DE LAIT DE VACHE

Ecoutez le podcast avec le **Dr Kamal EL ABD** (Allergopédiatre, Responsable du secteur d'allergologie pédiatrique au CHC de Liège et secrétaire du BAPALL*) sur la prise en charge de **l'allergie aux protéines de lait de vache** et le rôle des **synbiotiques**.

BIENTÔT
DISPONIBLE



INSCRIVEZ-VOUS!

Scannez le code QR et recevez une notification dès que le podcast est en ligne.

Ou allez directement sur <https://bit.ly/Podcast-APLV>

NUTRICIA

*BAPALL: BELGIAN ASSOCIATION OF PEDIATRIC ALLERGISTS (Association belge de pédiatres allergologues). La BAPALL a été créée fin 2023 sous l'égide de la société belge de pédiatrie pour promouvoir l'allergologie pédiatrique en Belgique. Pour plus d'informations: bapall.secretary@gmail.com (en attendant le site internet).

Important: le lait maternel est l'aliment idéal pour les nourrissons. Ces informations sont exclusivement destinées au corps (para)médical.
E.R. : Danone Belux sa, Quai des Usines 160, 1000 Bruxelles - 01/2024

Editorial

Spring into action!

Snowdrops and daffodils are already giving way to blossoming trees and birds singing the return of the season of love...spring is back! Spring is a time of renewal, of life waking up, expressing itself, ready to grow, to mature, to shine ...

This cycle of seasons is fundamental to the natural world around us. It is also fundamental to the human species. Since time immemorial, mankind has celebrated through numerous religious festivals, traditions and customs the chance of turning the page, the opportunity to leave behind or forget the hardships and cold of winter and to welcome a new impetus, a new light, a new warmth. In this perpetual movement, we all know, as individuals, how important it is to be able to stop, to pause, simply to look at where we've come from, where we are, and where we're going... where we want to go.

This dynamic is very important in 2024. In many countries around the world, in Europe and particularly in Belgium, we will be called upon to reflect on our plans for society, our models of organization and democracy. We are going to be invited to choose on those who will represent us in defining and deciding the directions of our collective life. In 2024, some 4.1 billion people - half the world's population - will have the opportunity to vote in multiple ballots organized in 68 countries around the globe. This is unprecedented since universal suffrage was instituted in France in 1792! For the first time, this choice will also involve our oldest patients. Young people over the age of 16 will have the right to elect their representatives to the European Parliament. In a continent facing major challenges, it is legitimate to share this responsibility with the adults of tomorrow. It will be essential to inform them, to listen to them and not let them down!

As a scientific society and as a pediatric healthcare community, we have also taken the opportunity to look back and reflect on our past and our future. According to an official announcement in *Paris médical: la semaine du clinicien* 1923; 48: 160, the Belgian Society of Paediatrics (BVK/SBP) was founded on Sunday 14th January 1923. The first president was Prof Péchère, rue des Drapiers, Brussels. The annual membership fee was "25 francs". For more than 100 years, the BVK/SBP was managed by many eminent persons with different personalities and has weathered many storms. The BVK/SBP was and still is the only national pediatric scientific society in Belgium. One of its main objectives is to organize, coordinate, support, stimulate scientific and educative activities and initiatives for all Belgian pediatricians and fellows in pediatrics, with the focus on general pediatrics as well as on pediatric subspecialties and in close collaboration with other pediatric-related medical disciplines, nurses, paramedics and all care givers involved in child and adolescent care.

We are very pleased and grateful that 4 distinguished *éminences grises*, who partially shaped the BVK/SBP over the past years, were prepared to share with us their thoughts and reflexions on our Belgian Society of Paediatrics and his activities. In the first issue of the 2024 volume, Prof Willem Proesmans, KULeuven will shed light on one of the flagships of the BVK/SBP: The Belgian Journal of Paediatrics.

A new section is also launched within this current issue. In the last months, the Belgian Academy of Paediatrics (BAOP), in collaboration with other professionals, paediatrics patients and patient representatives, took the initiative to develop a "Care for the Child" -plan. It offers a comprehensive framework to realize the principle of not leaving child behind. The Plan was explained during the 52nd Congress of the Belgian Society of Paediatrics in Antwerp and is available on the website of the BAOP (www.baop.be). We hope that this plan will put our children and patients at the center of our future decision-makers' attention. Through the section "Child Advocacy", the Belgian Journal of Paediatrics is willing to join this initiative and to give children a voice in healthcare. Prof Ann De Guchteneare, who coordinated the Masterplan development, will introduce the 10 recommendations that were presented on March 14th, 2024.

In addition to these, we are proud to publish several case reports and original studies. The "Made in Belgium" section continues to reflect the quality of the scientific work carried out by Belgian paediatric teams. Levi Hoste from Ghent University summarizes his exploration of the immune horizon through the study of systemic inflammatory diseases in the era of SARS-CoV-2. This PhD was presented on November 16th, 2023. CamTu Nguyen explains her collaborative work between the Free University of Brussels and the City Children's Hospital of Ho Chi Minh City. She studied the burden of *Helicobacter pylori* infection in children undergoing upper gastrointestinal endoscopy in Vietnam. This thesis was presented in Brussels on November 28th, 2024.

On behalf of the entire editorial board, we wish you a pleasant reading and a rejuvenating spring!

Christophe Chantrain and Marc Raes, editors-in-chief

Uw vragen of commentaar
Vos questions ou commentaires



BELGISCHE VERENIGING
VOOR KINDERGENEESKUNDE
SOCIÉTÉ BELGE DE PÉDIATRIE

Comité de rédaction - Redactieraad
M. Raes - C. Chantrain

Gasthuisberg - Kindergeneeskunde

Herestraat 49 - 3000 Leuven

E-mail BJ-Ped@hotmail.com

The Belgian Society of Paediatrics and its Journals

Willem Proesmans

Paediatric nephrologist. Emeritus Professor KU Leuven

willem.proesmans@kuleuven.be

Keywords

Belgian Journal of Paediatrics; history.

The Belgian Society of Paediatrics was founded in 1923 supposedly with the title in French only - as was the tradition in Belgium for all kinds of societies those days - namely *Société Belge de Pédiatrie*. Little information is available today on the number of members or the programs of the annual meetings.

After the second world war, in 1946, a journal was created, this time with a Latin title: *Acta Paediatrica Belgica*. This choice possibly made it more comfortable for both Dutch and French speaking Belgian paediatricians to collaborate. Yet, at this time, there were only few medical doctors working as paediatricians and most of them were French speaking working mainly in private practices in Brussels, the capital of the country with French as the increasingly popular language. In contrast, the Society acquired in addition to its original name a bilingual name: *Société Belge de Pédiatrie* (SBP) besides *Belgische Vereniging voor Kindergeneeskunde* (BVK). Both denominations are still in use to this very day.

With increasing numbers of paediatricians, the journal became a bilingual one with French remaining the dominant language for publications and announcements. It is impossible to judge its qualities, impact and popularity by standards of today. There were 4 issues a year and this was still the situation in the late sixties when the Department of Paediatrics at the Leuven University took an important initiative.

Acta Paediatrica incorporated in the European Journal of Pediatrics

After a short but brilliant career in Congo - the former Belgian colony named Zaire by Mobutu some years later - professor Roger Eeckels became head of the Department of Paediatrics at the Leuven University Hospital in 1969 to replace professor Pierre Denys who had died that year. R. Eeckels aimed at a strong collaboration not only among the different Belgian universities in both parts of the country, but also between universities in neighbouring countries especially The Netherlands, Germany and The United Kingdom. Moreover, he judged the *Acta Paediatrica Belgica* out of key with modern times. He was lucky to get acquainted with Jürgen Spranger, *Direktor der Kinderklinik of Mainz*. As the forward-looking editor in chief of the *Zeitschrift für Kinderheilkunde* he decided to transform it into an English journal named *European Journal of Pediatrics* (EJP) which he launched in 1975 with the aim of fulfilling its promising title. To achieve this goal, he laboured for a progressive incorporation of a large number of national journals published in most West European countries, the first such journal included being the Hungarian Pediatric Journal. R. Eeckels was enthused about the idea and the invitation to join this venture. He was, however, not sure whether the Belgian paediatricians would be prepared or eager to deliver papers of high quality for the new journal.

He therefore started a survey among his university colleagues and suggested them to submit, in their language of choice, good quality papers to the *Acta Paediatrica Belgica*. R. Eeckels was a true polyglot, being exceptionally competent in medical Dutch, French and English. He decided not only to translate all new submissions into English but also to write for each one a referee's report with suggestions for improvement

in case of adequate potential. Despite some reluctance he succeeded to publish, as the new editor, 4 volumes of the kind starting in 1978.

The time was ripe for the next step. In 1982 *Acta Paediatrica Belgica* was given up and officially incorporated into the EJP. Accordingly, the EJP became the official journal of the Belgian Society of Paediatrics (BVK/SBP). R. Eeckels joined the editorial board as assistant editor.

The birth of the Mini Acta Belgica (1982-1998)

This transition was not immediately supported by all members of the BVK/SBP. To the surprise of many colleagues and friends it turned out to be a perilous undertaking. Even within the Leuven Department of Paediatrics there was some reluctance. It was felt that many paediatricians were not sufficiently familiar with the English medical terminology to read the journal or to publish their work. There was another problem of financial nature. The BVK/SBP had been supported quite substantially and for ages by the pharmaceutical industry, especially the milk-producing companies in Belgium and surrounding countries. Since J. Spranger decided not to include any publicity in the EJP, the leaders of the BVK/SBP experienced this loss of income as collateral damage.

Professor Lucien Corbeel was an inspired and experienced paediatrician with a double belonging. He combined a parttime supervisorship for infectious diseases at the Leuven University Hospital with a private practice in Vilvoorde, nearby Brussels. Moreover, he had been very active in the BVK/SBP and an efficient mediator for all kinds of Belgian struggles since he had an excellent command of both national languages. Most of all, he personally managed to publish personally quite regularly on topics of general interest in French journals by preference. He found the end of the *Acta Paediatrica Belgica* most regrettable. In spite of his high esteem for R. Eeckels he decided to go on with the business as usual for the BVK/SBP by creating on his own initiative what he called "*The Mini Acta*" for which he organized both the scientific and the financial sides of the undertaking as the editor. This was very much appreciated mainly by the pharmaceutical companies as well as by most paediatricians in private practice. The contribution of publicity enabled the editor to deliver the small journal to all Belgian paediatricians for free. Surprisingly, L. Corbeel further contributed on a regular basis to the EJP as a reviewer or a co- author.

Tijdschrift van de Belgische Kinderarts / Journal du Pédiatre Belge

When in 1999 I was elected President of the BVK/SBP I had two projects one for the Society another for its journal. To start with, it was felt that the *Mini Acta* was not only a misnomer but also a mixed blessing for the Society which deserved better given the arrival of many more specialized members of staff in most Belgian universities. In contrast to this, the number of subscriptions to the EJP remained low despite the advantageous fee for members of the BVK/SBP. Thirdly, there was a clear tendency for choosing a French journal as an alternative especially in the ranks of the French-speaking colleagues.

My first proposal to transform the Mini Acta into a bilingual journal with a professional editorial staff was accepted. We gave the journal again a double name: *Tijdschrift van de Belgische Kinderarts / Journal du Pédiatre Belge*. It was rather easy to find motivated collaborators to support L. Corbeel as editor and the first issue of the new volume was published in 1999. The older generation felt this was like a revival of the good old *Acta Paediatrica Belgica*.

My second proposal was to consolidate the combination of membership of the BVK/SBP on the one hand and subscription to the EJP. Springer Verlag made the subscription cheaper and the Society should empower this project among the members. The board agreed as did most influential academic staff members.

In the meantime, a new editorship was created for the EJP: it was a shared job by myself and professor Beat Steinman from the *Kinderspital* in Zürich. This position was a great opportunity for me to make the deal become successful. I also invited two colleagues from two different Belgian universities to join me in the Leuven editorial office. By doing so a substantial effort was made to improve the journal in several ways. Within a short time, more papers were submitted and the number of publications increased accordingly in spite of our policy to be more critical than our predecessors. I introduced several new types of papers in order to attract more authors. Papers entitled **Eponyms** summarized origin and new aspects of well-known syndromes. **What is new?** became the title for invited papers on recent advances in the knowledge of a great variety of disorders. **Short Reports** were meant to replace the too many Case Reports of questionable value. **Clinical Practice** aimed at bringing into the journal the experience of many renown authors from all over the world with according contributions. Finally, a section of papers entitled **Teaching papers** was created with the same intention. Clinical Practice articles were especially popular since they dealt with topics for which very little or no evidence-based material was available

In less than two years the number of pages was doubled. In fact, this was disadvantageous since increasing the number of pages brings about a decrease of the so-called impact factor (IF). When I started in 1999, the impact factor was 0.93 and when I left the editorial board in 2014 it was 1.96. In comparison, the IF of the *Archives of Diseases in Childhood* – just to mention one famous academic journal on General Paediatrics – roughly tripled from 1.7 in 1999 to 5.2 in 2022. In that year, my successor as editor in chief of the EJP, P. Dewinter, obtained IF-score of 3.6 for which he deserves congratulations.

Thanks to L. Corbeel, the new Belgian bilingual Journal was quite successful. Its first volume appeared in 1999. Belgian paediatricians could submit papers in the language of their preference and the journal was free of charge. Yet the younger generation of academic paediatricians felt this was not what they wanted in the light of the “publish or perish” challenge they were facing with. Additional concerns were how to cope with modern technology, the abundance of journals worldwide with easy access and the everlasting linguistic problems typical for the Belgian society. Last but not least, in theory the EJP was still the official organ of the BVK/SBP but in real life there was little flesh on the bone. When L. Corbeel became ill and had to abandon his many tasks, some of his collaborators came up with what they considered a better alternative.

The Belgian Journal of Paediatrics: 2015

Although I was not involved in this process, it looks like there was more enthusiasm than ever among the many institutions involving paediatricians and the care for sick children. Leuven played a key role with doctor Marc Raes who was joined by professor Samy Cadranel staff member at *L'Hôpital Universitaire de l'Enfant* in Brussels and a passionate personality in many of his activities especially within the BVK/SBP. The name chosen for the new Journal was *Belgian Journal of Paediatrics* (BJP) which would become the official journal of the Society. There was an immediate support by the pharmaceutical companies and the publisher of the former format took over. Members of the BVK/SBP have access not only to the new journal but also to a series of journals all around the world. The first edition dates from 2015. There are 4 volumes a year and the publications cover the broad field of Paediatrics. All academic institutions from all parts of the

country participate in publishing. It remains however an almost exclusive Belgian journal which is a mixed blessing.

I cannot further comment on the teething troubles of this journal and the obvious progress made. I only want to end this contribution by formulating some general remarks and recommendations although my personal experience is outdated and the recent revolutions, both medical and digital, transcend me.

Reflexions

Can some lessons be taken from the past history of the BVK/SBP and its journals? Generally speaking, if a country has a national Society for Paediatrics, it is natural and desirable to have a journal of its own, the minimal goal being a tool for communication, information and teaching. Such a journal should be linked to membership and the fee for members should include access to the journal. The journal might take advantage from some independency in that the editor is not the president of the Society and the editorial board is constituted of a large group of experts in the field. There is a need for reviewers who provide professional and respectful criticism. They should make the editor's work easier by offering ways to improve the value of the manuscript. Reviewers from abroad are essential. The utmost goal is to provide a journal which is attractive in many ways.

A good example of such a conceptual construction is, I believe, the *Archives of Diseases in Childhood*, the official journal of the *Royal College of Paediatrics*. The question is whether the journal should be an exclusive publication tool for paediatricians working in the country at stake. The problem is to be attracted by potential authors from outside the country. A concern is to find reviewers capable of the work requested.

My experience is limited to the editorial work for the EJP. The major challenges have been to stimulate authors from Belgium and abroad - inviting them did partially resolve the problem, to find motivated and earnest reviewers - and some indeed were brilliant and to offer help for people with a poorly written manuscript carrying an interesting message. To my surprise, many famous authors were poor reviewers and vice versa.

Yet, Belgium is a small and complicated country in every way. There is the language controversy, there are cultural differences between the populations of the north and the south and there is a lot of competition between the many universities. Therefore, general rules are not necessarily applicable when dealing with such an undertaking as establishing a national society and a journal. Therefore, paediatricians should be supportive as well as understanding of those colleagues, courageous enough to put their shoulders under the matter.

The BJP has some imperfections that could be overcome by rather simple technical tools. Each volume is overloaded. The letters are very small and hard to read for older people. The tables as well as the figures are unattractive carrying too much information in a difficult to analyse presentation. A more problematic issue is the length of the manuscripts; in general, they are too long which damages their attractiveness.

My last comment is about the common thread throughout my story on the BVK/SBP and its Journal. The BVK/SBP struggled with title and format of its journal. The choice for the Latin name was, in my view, an ingenious solution for multilingual countries. It is no surprise that the same choice was made for instance in Switzerland (*Helvetica Paediatrica Acta*). Mini-Acta was a rather unfortunate way to cope with the hypothetical fear of losing national identity when progressive academic paediatricians made a praiseworthy attempt to incorporate the Belgian journal into an European project. I am convinced that the BVK/SBP missed an opportunity. When the European project was abandoned, the bilingual name came back together with publications in both Dutch and French. The choice did not satisfy the Belgian academic paediatrician and a logic final (?) choice was made for an English name. The new name implies that the BJP is open to a broader audience than the Belgian paediatrician but I am not sure this is the purpose of the actual editorial board. In my view, it is mainly aiming at stimulating publications by young Belgian paediatricians and this is a respectable target in its own. There is still work to be done and quite some creativity will be needed. I sincerely hope for further progress in spite of the increasing complexity of the medical world and the birth of the unpredictable new player in the field called AI.

The 10 Key Recommendations from the 'Care for the Child' Plan

Ann De Guchtenaere

President Belgian Academy of Paediatrics

info@BAOP.be

Keywords

Child advocacy.

Introduction

Professionals from various child-related sectors support the core principle to *safeguard the children's rights and maximize efforts to ensure children receive opportunities to reach their full potential.*

Recognizing children's complete exclusion from policy-making, the Belgian Academy of Paediatrics (BAOP) -in collaboration with other professionals, paediatric patients and patient representatives- took the initiative to develop this 'Care for the Child'-plan. It offers a comprehensive framework to realize the aforementioned principle, leaving no child behind.

In parallel, and based on the principles of the Plan, 10 recommendations for policymakers have been developed and endorsed by a wide range of child health professionals.

rather than a commitment to quality and outcome-based principles. Consequently, patients in Belgium are at risk to experience unmet needs in health care and health care-related domains of quality of life.

The Plan Care for the Children and Young Persons and the 10 Recommendations are therefore based in every detail on the 'fairness' principle for every child, transcends a disease-oriented approach and is based on two well-known and crucial core principles: Equality and Equity.

The principles of Equality and Equity are pivotal for ensuring quality, sustainable and 'fair' health care, and both principles balance each other. It is this balance that ensures the right health outcomes and a tailored care pathway (1) (Figure 1, Table 1).

Core Principles

All children are entitled to *survival, protection, development and participation.*

The United Nations Convention of the Rights of the Child (UNCRC), ratified by our country will celebrate its 35th birthday in 2024. The UNCRC is comprehensive (one and indivisible) and protects not only the right of children to preventive, promotive and curative health care. It protects the right of every child to grow to his full potential.

Our country is renowned internationally for its robust and high-quality health care system, employing highly trained and specialized health care professionals who deliver state-of-the-art and innovative care; and yet, despite this reputation, our health care system is characterized by fragmentation, a deficiency in integrated coordination, and an emphasis on performance

Figure 1: Pitfall of discrimination based on for example pathology, age, social situation,...

Every child, regardless of type of care, type of condition and location of care!

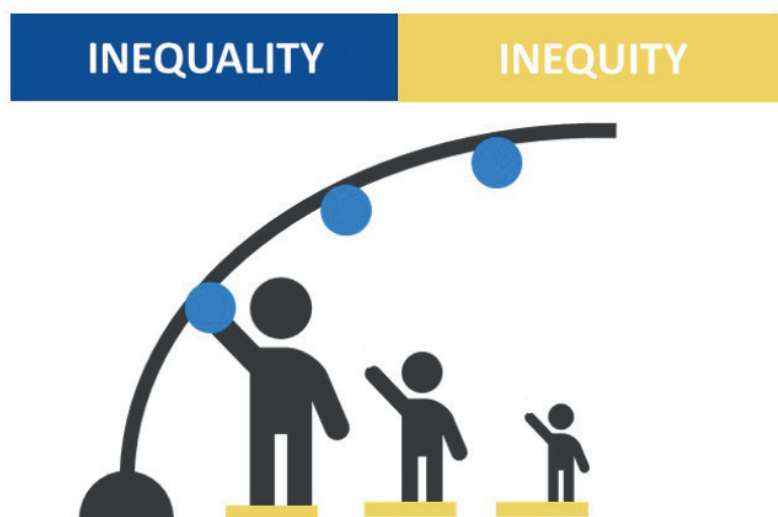

Table 1

EQUALITY	EQUITY
<p>Equality ensures fair and equal-quality, accessible health care for children, regardless of type of illness, type of care, and location of care. Both the UNCRC and the European Association for Children in Hospital (EACH) charter form the core and foundation from which any policy in the care for children initiates and should not deviate.</p> <p>Equality provides a robust structural and equal of quality child health/paediatric care grounded in common core principles.</p>	<p>Equity is about assessing the individual care needs of a child and family, enabling them to achieve the goals of Equality in a way tailored to their unique situation. It emphasizes tailored care with a focus on the unique context of the child. In this sense, Equity represents "context-based practice", serving as a tool for health care professionals to deviate from standards and evidence-based practices.</p> <p>Equity are the specific care paths grafted on the structure and core of Equality.</p>



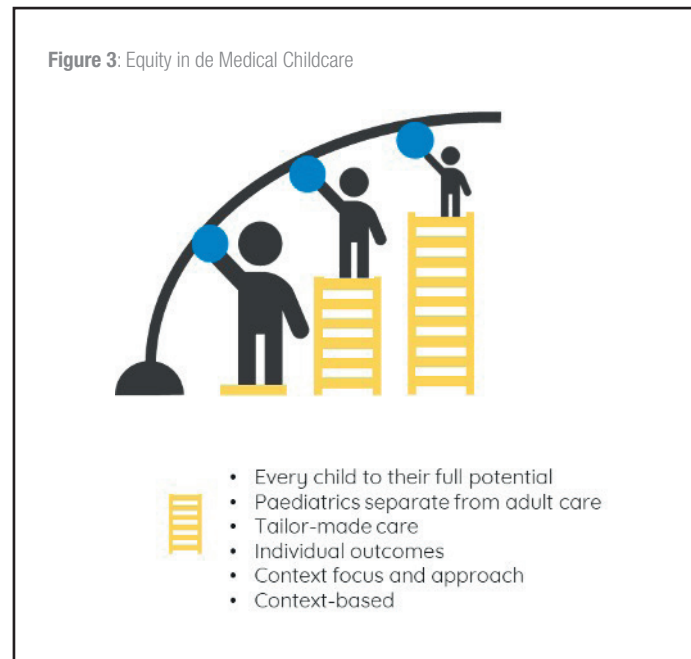

The 10 Recommendations

1. Base all decisions on children's rights, including within healthcare (EACH charter). Review the Patient Rights Act!
2. Give children, young people, and parents (foster parents, guardians, caregivers, etc.) a structural voice in determining healthcare policies (children's council, etc.).
3. Invest significantly more in all forms of prevention and prioritize prevention on the political agenda.
4. Establish an annual Child Report for Belgium, containing all relevant data on children's health, growth, development and disease (determine this data and all relevant health determinants for children in collaboration with an expert group).
5. Provide short-term incentives for intersectoral collaboration and connection.
6. Ensure a guarantee of quality care for the child through adequate (interprofessional) training on healthy, vulnerable, and sick children, as well as through mandatory child-specific competencies and lifelong learning. Consult children and experts for this. Make these competencies transparent and clearly visible to children, parents and health-care professionals.
7. Acknowledge that (chronically) ill children, children who have a difficult start (such as prematurity) and/or grow up in poverty, are extra vulnerable. Focus on vulnerable children!
8. Value the professionals involved in child healthcare, no longer considering them as an inconvenient appendix to adult care.
9. Establish as soon as possible a structural, Inter-federal expert group and give them a mandate for:
 - Drafting a new care program for paediatrics.
 - Developing a proposal for more preventive and integrated care involving ONE-K&G-Kaleido doctors, CLB and PSE doctors, general practitioners, paediatricians, child- and youth psychiatrists, paediatric nurses, paramedics, etc.
10. Appoint a National Minister for/of the child with coordinating and overarching powers.

Disclaimer

No part of this Recommendations may be reproduced, copied, stored in a retrieval system or transmitted in any form or by any means. Either electronically, mechanically or by photocopying, recording or any other means, without the prior written permission of the Belgian Academy of Paediatrics and partners. ©2024

REFERENCE

1. CIFS Health. Equality vs Equity in Healthcare: Both Are Important. Copenhagen Institute for Future Studies.



Onze meest geavanceerde formule

Ontwikkeld voor de combinatie met en na borstvoeding



8 keer minder kans op kolieken¹

Dankzij onze unieke combinatie van pre-^{*} en postbiotica^{**}



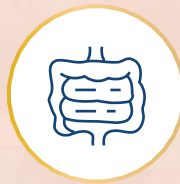

Gemakkelijke gastro-intestinale tolerantie¹⁻⁵



Zachte ontlasting, die lijkt op die van borstvoede baby's⁶⁻⁷

Dankzij β -palmitaat en prebiotica scGOS:lcFOS (9:1)



Zonder toegevoegde palmolie

Recycleerbare verpakking



Belangrijk: Borstvoeding is de ideale voeding voor baby's. Informatie uitsluitend bestemd voor het (para)medisch corps.
^{*}scGOS/lcFOS (9:1) ^{**}Onze postbiotica zijn het resultaat van ons uniek fermentatieproces. Referenties: **1.** Rodriguez-Herrera A, et al. Nutrients, 2019;11(7):1530. **2.** Miles AM & Calder PC. Nutr Res, 2017;44:1-8. **3.** Bronsky J, et al. JPGN, 2019;68:742-60. **4.** Delplanque B, et al. JPGN, 2015;61:8-17. **5.** Kennedy K, et al. Am J Clin Nutr, 1999;70:920-7. **6.** Rodriguez-Herrera A, et al. JPGN, 2016a;62: Abstract G-P-230:422 **7.** Havelicekova Z, et al. Nutrition Journal, 2016;15:28 - V.U.: N.V., Danone Belux - Werkhuizenkaai 160 - 1000 Brussel

Feasibility and safety of early mobilization in critically ill children: A prospective experimental study

Damien Moerman^{a,b,d}, Gregory Reychler^{b,c,d}, Pauline Bednarek^a, Stephan Clément de Cléty^a, Thierry Detaille^a, Laurent Houtekie^a

^a Pediatric Intensive Care Unit, Cliniques universitaires Saint-Luc, Université catholique de Louvain, Brussels, Belgium

^b Institut de Recherche Expérimentale et Clinique (IREC), Pôle de Pneumologie, ORL & Dermatologie, Université catholique de Louvain, Brussels, Belgium

^c Department of Pneumology, Cliniques universitaires Saint-Luc, Université catholique de Louvain, Brussels, Belgium.

^d Secteur de Kinésithérapie et Ergothérapie, Cliniques universitaires Saint-Luc, Université catholique de Louvain, Brussels, Belgium

damien.moerman@saintluc.uclouvain.be

Keywords

Early mobilization ; feasibility ; pediatric intensive care unit ; pediatrics ; critically ill children ; safety.

Abstract

Objectives:

The study aims to evaluate the feasibility and the safety of early mobilization in critically ill children under 2 years old and its impact on comfort scores.

Methods:

Children were recruited in our tertiary care pediatric intensive care unit. One session of upper and lower limb mobilization was performed within 48 hours after admission. The heart rate (HR), respiratory rate (RR), systolic and diastolic blood pressures (SBP and DBP, respectively) and pulse oximetry oxygen saturation (SpO₂) were recorded before (T0) and at the end of the mobilization (T1). Parameters were also noted at 10 min (T2), 30 min (T3) and 1 hour after the end of the mobilization (T4). The EDIN score and the Comfort-B score were used to assess comfort.

Results:

Twenty patients were included and mobilized. HR, SBP and DPB showed no change at the end of the mobilization compared to baseline (138 bpm ± 20 vs 133 bpm ± 15; 101 mmHg ± 18 vs 94 mmHg ± 12; 54 mmHg ± 11 vs 49 mmHg ± 7, respectively). RR and SpO₂ did not statistically change during the study. Four sessions of mobilization were interrupted because of discomfort associated with increased EDIN and Comfort-B scores. No technical adverse events were recorded.

Interpretation:

Early mobilization is feasible and safe in most stable critically ill children under 2 years old as long as the height and type of surgery allow for mobilization of the patient. Discomfort was observed in 20% of the children.

Introduction

Children admitted to the pediatric intensive care unit (PICU) can experience cognitive, psychologic, and functional sequelae as a consequence of critical illness. Immobility is associated with complications including muscle weakness, pressure ulcers, and venous thromboembolism that may impact the length of stay in the PICU (1). As a result, there is a great interest in early mobilization. The perceived benefits of early mobilization in critically ill children are a shorter duration of mechanical ventilation, improved wake – sleep rhythm and a shorter length of stay in the PICU (1). Nevertheless, the efficacy of early mobilization in the pediatric population remains unclear due to the low level of evidence (2). Moreover, the feasibility and safety remain poorly described in this population: the main barriers reported were hemodynamic instability, the risk of vascular catheters and endotracheal tubes dislocation, and the sedation level (1,3).

Early mobilization is defined as non-mobility interventions (passive range of motion) to prevent muscle atrophy and maintain range of motion (ROM) and mobility interventions (active ROM, in bed cycling, transfers) to enhance endurance, strength, and balance (3). Early mobilization should be started within 48 hours of PICU admission (4). In a Canadian survey, only 10% of children admitted to the PICU were mobilized within 48 hours of admission (4). The chest physiotherapy sessions were favored over mobilization (4). Despite different working practices, the

physical therapists are infrequently consulted for early mobilization in European PICUs (5). This low frequency of prescription could be explained by the lack of expertise of the medical team to recognize a patient who would require early rehabilitation and the absence of dedicated physiotherapists to the PICU (6). Nevertheless, the numbers of children who received physical therapy increased when a mobilization protocol was implemented in the PICU (7,8).

In addition, the feasibility and safety of early mobilization has been demonstrated in critically ill children older than 3 years (9,10). Younger age has been identified as a barrier to physical rehabilitation, (4,11] despite reassuring studies on the safety of early mobilization in children younger than 3 years old (4,8,11,12). An inpatient rehabilitation program based on standardized care pathways was shown to be safe for infants (median age: 1.1 years) after extracorporeal ventricular assist device placement (12). Early mobilization after liver transplantation in children (median age: 1.1 years) was also well tolerated (8). No adverse events associated with early mobilization were observed (8,12).

Based on these statements, we hypothesized that an adapted early mobilization program can be performed safely without major changes in parameters. The aim of this study was to evaluate the feasibility and the safety of early mobilization in critically ill children under the age of 2 years by investigating the impact on cardiorespiratory parameters and comfort scores.

Materials and methods

Setting

A prospective experimental study was conducted in the PICU at Cliniques universitaires Saint-Luc from September 2016 to February 2017 following the STrengthening the Reporting of OBservational studies in Epidemiology (STROBE statement). The PICU is a polyvalent tertiary unit caring for various pathologies, including pediatric cardiac surgery and liver transplantation. This study was performed in line with the principles of the Declaration of Helsinki. The protocol study was approved by our institutional research ethics board (2016/11JUL/316). The clinical trial was recorded in the National Library of Medicine registry (NCT02958124).

Written informed consent was obtained from parents or legal guardians for all patients included in the study.

Participants

All children younger than 2 years of age admitted for 24 to 48 hours in our PICU were eligible for inclusion. Children with cardiorespiratory instability were excluded. Cardiorespiratory stability was defined as no sweating, no signs of respiratory distress (nasal flaring, increased work of breathing, paradoxical breathing, stridor, grunting), adequate oxygenation [pulse oximetry within the target values of the child, oxygen index (OI) ≤ 20 (OI is a marker of the severity of hypoxic respiratory failure, combining FiO_2 , PaO₂ and mean airway pressure (MAP): $OI = FiO_2 \times MAP \times PaO_2^{-1}$. The higher the value, the more severe the oxygenation disorder)], Positive End Expiratory Pressure (PEEP) between 4 and 8 cmH₂O], inspiratory pressure ≤ 30 cmH₂O, adequate respiration (respiratory rate or RR twice maximum the target values), adequate heart rate (HR) and systolic arterial blood pressure (increased by maximum of 20% compared to basal state), arterial or venous pH ≥ 7.25 , no inotrope/vasoactive drugs (except for dobutamine ≤ 5 $\mu\text{g}/\text{kg}/\text{min}$ or milrinone ≤ 0.8 $\mu\text{g}/\text{kg}/\text{min}$, corresponding to a low severity of hemodynamic impairment allowing safe mobilization), lactic acid ≤ 2.5 mmol/L. The cardiorespiratory parameters were collected 30 min before the start of the mobilization session.

Children receiving high frequency oscillatory ventilation or extracorporeal membrane oxygenation or with delayed chest or abdomen closure were also excluded.

Protocol study

Monitoring data and scores were documented at the first mobilization session between 24 and 48 hours after admission. Only one mobilization session per patient was included in the study; further sessions were not recorded. Passive mobilization of the upper and lower limbs was performed by the same trained physiotherapist. Shoulder circumductions, elbow flexions and extensions, wrist and fingers flexions and extensions, pelvis movements, triple bilateral flexions (like pedaling) and feet flexions and extensions were performed bilaterally. All these movements were performed in all patients and each movement was repeated for 10 times. The range of motion was maximal. Mobilization was carried out 30 min after morning care. During one hour after the session, no procedure or manipulation was carried out to ensure the validity of measurements. Each child received continuous or discontinuous enteral feeding. At the time of the study, there were no institutional guidelines for early mobilization.

Use of sedative and analgesic medications were based on local protocols according to international recommendations. The specific choice of drug and its administration interval depended on the personal evaluation of the physician in charge of the child, with the help of the bedside nurses and comfort scales. Continuous or discontinuous sedation or analgesia are administered to ensure safety and to control discomfort while keeping children awake. In case of minor agitation or crying during the session, some non-pharmacological facilitators such as pacifier, glucose, cuddly toys, music or massage were used to comfort the child. No additional sedation was given during the mobilization.

The mobilization was interrupted in case of important agitation, defined by reaching the discomfort threshold (Echelle Douleur Inconfort Nouveauné (EDIN) and Comfort-Behavior (Comfort-B) scales) accompanied by one of the following criteria: increased work of breathing (nasal flaring,

paradoxical breathing, stridor, grunting), increase in HR $> 20\%$ compared to basal state, increase in systolic or diastolic blood pressure (SBP or DBP) $> 20\%$ compared to basal state, occurrence of hypotension, increase in RR > 2 times the normal values, decrease in oxygen saturation (SpO₂) of $> 4\%$ below the target values of the child for > 60 sec, or accidental catheter removal (arterial, central venous, peripheral or urinary catheter).

Outcome measures

The primary outcome was the feasibility and safety of early mobilization in children aged 0 - 2 years old admitted in the PICU. The feasibility was defined as the ability to perform one full mobilization session of all upper and lower limbs through their full range of motion in critically ill children. The safety was assessed by the stability defined by change of respiratory and hemodynamic parameters. All the variables (HR, RR, SBP, DBP and SpO₂) were measured using a bedside monitor (Philips, Amsterdam, the Netherlands). These parameters were recorded continuously and noted before (T0), at the end (T1), 10 min (T2), 30 min (T3) and 1 hour after the mobilization (T4) (Figure 1). Adverse events such as endotracheal tube removal or catheter loss (arterial, central venous, peripheral or urinary catheter) were also recorded.

Figure 1: Experiment timeline.

T0, before the mobilization; T1, at the end of the mobilization; T2, 10 min after; T3, 30 min after and T4, 1 hour after the end of the mobilization.



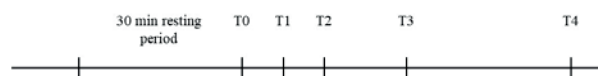

The secondary outcome was to evaluate the impact of early mobilization on comfort assessed by the EDIN score for extubated children and the Comfort-B score for intubated children. The EDIN score is a score used to quantify the pain and discomfort in preterm and neonatal children (13). Nevertheless, this scale was chosen because it was already used in daily standard care to assess the comfort of children up to 9 months in our PICU. Five criteria (face, body, sleep, relational and reassurance necessity) are rated from 0 to 3 points. The higher the score, the worse the comfort: a cutoff score above 5 suggests discomfort. The Comfort-B score was developed and validated to measure pain and discomfort in mechanically ventilated children from birth to adolescence in PICU (14). When using the Comfort-B score, no other pain or sedation scale is necessary. We used the new version of Comfort-B score, without the physiological items: the arterial blood pressure and HR are difficult to assess. Each item (alertness, calmness or agitation, respiratory response, movements, muscle tone and facial tension) is rated from 1 to 5. The total score is calculated by adding up all individual scores: a score below 10 indicates excessive sedation, between 11 to 17 is the child comfortable, from 17 to 22 (potentially painful or discomfort) and a score > 23 indicates a clearly uncomfortable, painful child. We defined our discomfort threshold as a score greater than 5 on the EDIN score and above 17 on the Comfort-B score (13-14). Comfort assessments were performed before (T0) and at the end of the mobilization (T1), and 10 min after the session (T2).

During the mobilization, four patterns of behaviors were also recorded (calm, grimace, crying and agitation).

Statistical methods

The sample size was estimated on HR variation. Preliminary data from 10 subjects were used. Considering a standard deviation (SD) value of 14 bpm, adopting a significance level of .05, a power of 80%, the sample size was estimated to be 19 participants. This change of 14 bpm is also described as a reference from a pediatric study (15). Statistical analyses were performed using SPSS Statistics 25.0 (IBM Company, Armonk, New York, USA). The analysis of all outcomes followed the intention-to-treat principle. All values were expressed as mean \pm standard deviation, when data were normally distributed, otherwise by median, minimum

and maximum values. Parametric and nonparametric analyses were used in accordance with the results of the Kolmogorov-Smirnov test. Repeated measures analysis of variance were used to evaluate the effect of mobilization on hemodynamic and respiratory parameters (within factors: time). Mauchly's sphericity was verified. Friedman test was used in the absence of the distribution normality. This nonparametric test was also used to measure the comfort of the child. All these statistical tests used a significance level of 5%.

Wilcoxon rank-sum tests were applied for post hoc comparisons using the Bonferroni correction, comparing each time point to another to find the significant change. Significance level was therefore set at $p < .01$.

Statistical analysis

The study focuses on the analysis of the year 2020 compared to 2019. To ensure that 2019 was representative of years prior to COVID-19, the PED attendance rates in 2020 were also compared to PED attendance in 2017 and 2018. The number of PED admissions was compared over the same period between 2017 and 2020. With the exception of the PED attendance rate, no further analysis was done on the patients included in 2017 and 2018.

Attendance rate ratios, exact 95% confidence intervals (95% CI) and mid p -values were computed.

Comparison of the admissions to the PED between 2019 and 2020 was performed after exclusion of the children older than 15 years or with missing data (Figure 1). Chi-square test and Mann-Whitney tests were used to calculate prevalence ratios (PR) with 95% CI.

The median of the delay between the onset of symptoms and admission was derived from a survival analysis (Kaplan-Meier) and a log-rank test was used to compare this delay between 2019 and 2020.

All tests were two-tailed and the significance level was set at $\alpha = 0.05$. Statistical analysis was performed with Stata/IC15.0 and Jamovi 1.1.9.0. The graphics were generated with GraphPad Prism 8.4.3.

Results

A total of 135 infants were eligible for inclusion. Ninety-three patients were excluded, of whom 72 due to cardiorespiratory instability, 18 due to absence of parental consent and 3 due to delayed chest or abdomen closure. Forty-two children were recruited. Among them, 14 children discontinued the study for inapplicable protocol due to their height: their height did not allow triple bilateral flexion of the lower limbs (pedaling). Eight post-surgical patients had contraindications to the mobilization because the surgical site involved the spine or the esophagus (esophageal anastomosis). A total of 20 infants were included (Figure 2). The baseline characteristics of the patients are described in Table 1.

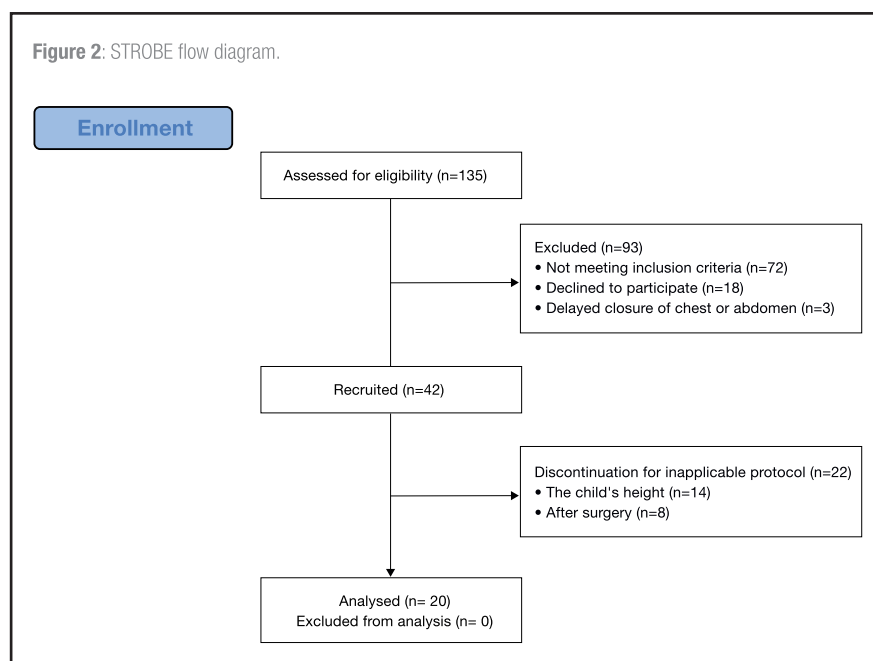

Table 1: Clinical characteristics of the patients at baseline.

Variables	Total (n = 20)
Age (days)	162 [1; 434]
Weight (kg)	6 [3; 10]
Female gender	12 (60)
Reasons for admission	
Congenital heart disease	14 (70)
Neurologic disease	3 (15)
Lung disease	2 (10)
Digestive disease	1 (5)
Ventilation	
Spontaneous breathing without NIV	15 (75)
Invasive ventilation	5 (25)

NIV, non-invasive ventilation.

Values are expressed as median with min-max values in square brackets, or numbers with percentage in round brackets.

Primary outcomes

Feasibility and safety

Twenty patients were included and mobilized: 15 spontaneously breathing without respiratory support and 5 invasively mechanically ventilated children. Sixteen sessions were completed and 4 sessions (3 cardiac patients and 1 patient with head trauma) were discontinued because of important agitation.

Table 2 shows physiologic and safety outcomes. The HR varied during the study period ($p = .03$) and changed significantly between T1 and T3 ($p < .01$). The SBP and DBP were also influenced by mobilization during the study period ($p = .02$ and $p = .04$, respectively). The SBP significantly decreased between T1 and T3 and, T1 and T4 ($p = .009$ and $p = .005$, respectively). The DBP also significantly decreased between T1 and T2 ($p = .006$). HR, SBP and DBP showed no change at T1 compared to baseline. RR and SpO_2 did not statistically change during the study.

Four mobilization periods were stopped early discontinued because of a 20% increase in HR ($n=2$), a 20% increase in SBP and DBP ($n=3$) or a 4% decrease in SpO_2 ($n=3$). All the parameters returned to baseline 10 minutes after early termination.

No adverse events were observed.

Secondary outcomes

EDIN scores changed over time ($p = .02$). EDIN scores showed no significant difference between T0 and T1. However, EDIN scores changed significantly between T1 and T2 ($p < .01$). Before mobilization, all the 15 spontaneously breathing patients were non-painful with EDIN scores ranging from 0 to 5. After mobilization, 3 of these 15 children had a score above 5. Mobilization was discontinued in 2 of them due to an increase in EDIN score from 2 to 7 and from 5 to 14. In the 5 ventilated patients, mobilization was discontinued in 2 patients due to an increase in Comfort-B score from 8 to 22 and from 10 to 19 (Figure 3).

Table 2: Change in parameters at different times.

	T0	T1	T2	T3	T4	p-value
HR (bpm)	133 ± 15	138 ± 20	129 ± 15	128 ± 14	131 ± 14	.03 ^{a*}
RR (cycles/min)	31 ± 13	33 ± 12	32 ± 12	30 ± 10	32 ± 13	.64 ^a
SBP (mmHg)	94 ± 12	101 ± 18	96 ± 14	93 ± 13	93 ± 13	.02 ^{a*}
DBP (mmHg)	49 ± 7.0	54 ± 11	49 ± 8.0	48 ± 8.0	49 ± 7.0	.04 ^{a*}
SpO ₂ (%)	99 [87; 100]	98 [81; 100]	98 [88; 100]	99 [89; 100]	98 [89; 100]	.44 ^b
EDIN scale (point)	2 [0.0; 5.0]	2 [0.0; 14.0]	2 [0.0; 6.0]			.02 ^{b*}

HR, heart rate; RR, respiratory rate; SBP, systolic blood pressure; DBP, diastolic blood pressure; SpO₂, peripheral oxygen saturation.

T0, before the mobilization; T1, at the end of the mobilization; T2, 10 min after; T3, 30 min after and T4, 1 hour after the end of the mobilization.

Values expressed as mean ± SD or median with min–max values in square brackets.

^a p-value (Within Subjects – Factor = Time); ^b p-value (Friedman test); * p < .05.



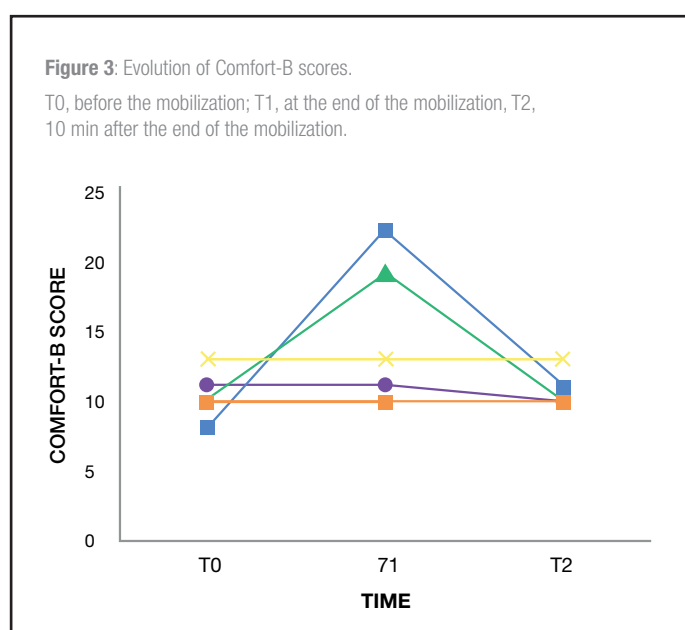

Four types of reactions were noticed during the mobilization session: calm (n=8), agitation (n=6), tears (n=4) and grimaces (n=2). Half of the children needed facilitators such as glucose, cuddly toys or massage to calm down.

Discussion

The aim of this study was to examine the feasibility and safety of early mobilization for children from 0 to 2 years in the PICU. Practical recommendations for early mobilization in critically ill children are lacking (4,16).

The feasibility and safety of early mobilization were evaluated in 20 children aged 1 day to 14 months admitted to the PICU. HR, SBP and DBP showed no change at the end of the mobilization (T1) when compared to baseline. RR and SpO₂ did not change significantly during the study period. In some children some parameters changed after the mobilization session without clinical importance. No technical adverse events were recorded. Our results are similar to other pediatric studies. Choong et al. showed no difference in cardio-respiratory and hemodynamic parameters after passive mobilization with a cycloergometer or active mobilization with a video-game in children aged 3 to 17 years (17). Abdulsatar et al. also reported feasibility of a 25 minutes WiiTM session for 8 children aged 3 to 18 years without changes in HR, RR, blood pressure and SpO₂, compared baseline (18). Additionally, these studies, like ours, showed no accidental tube displacements or extubations.

Sessions were feasible in 16 cases (80%) and discontinued in 4 cases (20%). All the children were calm and stable before treatment but they wiggled and turned during the mobilization.

Discomfort in these children was shown by changes in EDIN and Comfort-B scores, as well as hemodynamic and respiratory parameters. They all calmed down without need for sedative drug administration. Few studies focus on discomfort expressed by agitation as an adverse event (19). In the pediatric population, study data suggest that rates of potential safety events range from 1% to 6% (5,11,19). The European PARK-PICU study reported 6% potential adverse events: the most frequently reported events were a decrease in SpO₂, a change in HR and blood pressure (6). Adverse events are also described in critically ill adults. Schweickert et al. encountered one severe adverse event in 498 mobilization sessions in ventilated patients (desaturation less than 80%) (20). Hickmann et al. reported that adverse events, such as hypotension, hypertension and tachycardia, occurred in 10 activities (0.8% of total sessions) (21). The incidence of early mobilization adverse events in critically ill adults ranges from 1% to 6% including parameters changes, tube removals, skin injuries and falls (22–25).

We used facilitators such as a pacifier, glucose, cuddly toys, music or massage to relax the child during the mobilization. These facilitators can be considered as bias for evaluation of the child's behavior in the face of early mobilization. However, our nursing staff regularly uses these non-pharmacological techniques during treatments to avoid increasing sedation and analgesics. We therefore considered this technique to be common during the physiotherapy session with infants.

Several limitations to our study should be noted. First, our cohort was small due to strict inclusion criteria and surgical contraindications, the main limiting factor regarding external validity. Second, we did not include sedative and analgesic drug doses which could have had an impact on our results. Nevertheless, our unit has a strong culture of optimizing analgesia and minimizing sedation while maintaining infant safety and comfort. In addition, the comfort scales do not allow good discrimination of agitation and pain. Finally, our study did not assess the benefits of early mobilization. Muscle strength in young children is difficult to evaluate in clinical settings due to lack of non-invasive and reliable assessment tools. Peripheral muscle ultrasound could be a promising tool for bedside muscle assessment in children, as demonstrated in adults (26–29).

Conclusion

Early mobilization is feasible and safe in most stable critically ill children under 2 years old as long as the height and type of surgery allow for mobilization of the patient. Discomfort expressed by agitation is described as an adverse event. Future large-scale studies are still needed to assess the effect of early mobilization in children under 2 years old.

Acknowledgments

Professeur William D'Hoore (Institut de recherche santé et société, Université catholique de Louvain) is gratefully acknowledged for his assistance during statistical analysis.

Conflict of interest

The authors have no conflicts of interest to declare. No financial or nonfinancial benefits have been received or will be received from any party related directly or indirectly to the subject of this article.

GR has received research support from the Institut de Recherche Expérimentale et Clinique (Université catholique de Louvain, Brussels, Belgium).

Ethical considerations

This study was performed in line with the principles of the Declaration of Helsinki. Ethical approval was granted by the regional Ethic Committee in Cliniques universitaires Saint-Luc and Université catholique de Louvain in Brussels (2016/11JUL/316).

Written informed consent was obtained from parents or legal guardians for all patients included in the study.

REFERENCES

1. Geven BM, Maaskant JM, van Woensel JBM, Verbuggen SCAT, Ista E. Barriers and perceived benefits of early programmes in Dutch paediatric intensive care units. *Nurs Crit Care*. 2023;28(4):519-25.
2. Cuello-Garcia CA, Mai SHC, Simpson R, Al-Harbi S, Choong K. Early mobilization in critically ill children: A systematic review. *J Pediatr*. 2018;203:25-33.
3. Choong K, Foster G, Fraser DD, Hutchison JS, Joffe AR, Jouvet PA, et al. Canadian Critical Care Trials Group. Acute rehabilitation practices in critically ill children: a multicenter study. *Pediatr Crit Care Med*. 2014;15(6):e270-9.
4. Choong K, Canci F, Clark H, Hopkins RO, Kudchadkar SR, Lati J, et al. Practice recommendations for early mobilization in critically ill children. *J Pediatr Intensive Care*. 2018;7(1):14-26.
5. Ista E, Scholefield BR, Manning JC, Harth I, Gawronski O, Bartkowska-Śniatkowska A, et al; EU PARK-PICU Collaborators. Mobilization practices in critically ill children: a European point prevalence study (EU PARK-PICU). *Crit Care*. 2020;24(1):368.
6. Choong K, Koo KK, Clark H, Chu R, Thabane L, Burns KE, et al. Early mobilization in critically ill children: a survey of Canadian practice. *Crit Care Med*. 2013;41(7):1745-53.
7. Wieczorek B, Ascenzi J, Kim Y, Lenker H, Potter C, Shata NJ, et al. PICU Up!: Impact of a quality improvement intervention to promote early mobilization in critically ill children. *Pediatr Crit Care Med*. 2016;17(12):e559-66.
8. Tsuboi N, Nozaki H, Ishida Y, Kanazawa I, Inamoto M, Hayashi K, et al. Early mobilization after pediatric liver transplantation. *J Pediatr Intensive Care*. 2017;6(3):199-205.
9. Choong K, Awladthani S, Khawaji A, Clark H, Borhan A, Cheng J, et al. Early exercise in critically ill youth and children, a preliminary evaluation: The wEECYCLE pilot trial. *Pediatr Crit Care Med*. 2017;18(11):e546-54.
10. Tsuboi N, Hiratsuka M, Kaneko S, Nishimura N, Nakagawa S, Kasahara M, et al. Benefits of early mobilization after pediatric liver transplantation. *Pediatr Crit Care Med*. 2019;20(2):e91-7.
11. Kudchadkar SR, Nelliott A, Awojodu R, Vaidya D, Traube C, Walker T, et al; Prevalence of Acute Rehabilitation for Kids in the PICU (PARK-PICU) Investigators and the Pediatric Acute Lung Injury and Sepsis Investigators (PALISI) Network. Physical rehabilitation in critically ill children: A multicenter point prevalence study in the United States. *Crit Care Med*. 2020;48(5):634-44.
12. Hollander SA, Hollander AJ, Rizzuto S, Reinhartz O, Maeda K, Rosenthal DN. An inpatient rehabilitation program utilizing standardized care pathways after paracorporeal ventricular assist device placement in children. *J Heart Lung Transplant*. 2014;33(6):587-92.
13. Debillon T, Zupan V, Ravault N, Magny JF, Dehan M. Development and initial validation of the EDIN scale, a new tool for assessing prolonged pain in preterm infants. *Arch Dis Child Fetal Neonatal Ed*. 2001;85(1):F36-41.
14. van Dijk M, Peters JW, van Deventer P, Tibboel D. The COMFORT Behavior Scale: a tool for assessing pain and sedation in infants. *Am J Nurs*. 2005;105(1):33-6.
15. Gomes GR, Calvete FP, Rosito GF, Donadio MV. Rhinopharyngeal retrograde clearance induces less respiratory effort and fewer adverse effects in comparison with nasopharyngeal aspiration in infants with acute viral bronchiolitis. *Respir Care*. 2016;61:1613-9.
16. (16) Moerman D, Houtekie L. Early mobilization in the pediatric intensive care unit. *Méd Intensive Réa*. 2016;25:542-8.
17. Choong K, Chacon MDP, Walker RG, Al-Harbi S, Clark H, Al-Mahr G, et al. In-bed mobilization in critically ill children: A safety and feasibility trial. *J Pediatr Intensive Care*. 2015;4(4):225-34.
18. Abdulsatar F, Walker RG, Timmons BW, Choong K. "Wii-Hab" in critically ill children: a pilot trial. *J Pediatr Rehabil Med*. 2013;6(4):193-204.
19. LaRosa JM, Nelliott A, Zaidi M, Vaidya D, Awojodu R, Kudchadkar SR. Mobilization safety of critically ill children. *Pediatrics*. 2022;149(4):e2021053432.
20. Schweickert WD, Pohlman MC, Pohlman AS, Nigos C, Pawlik AJ, Esbrook CL, et al. Early physical and occupational therapy in mechanically ventilated, critically ill patients: a randomised controlled trial. *Lancet*. 2009;373(9678):1874-82.
21. Hickmann CE, Castanares-Zapatero D, Bialais E, Dugernier J, Tordeur A, Colmant L, et al. Teamwork enables high level of early mobilization in critically ill patients. *Ann Intensive Care*. 2016;6(1):80.
22. Bailey P, Thomsen GE, Spuhler VJ, Blair R, Jewkes J, Bezdjian L, et al. Early activity is feasible and safe in respiratory failure patients. *Crit Care Med*. 2007;35(1):139-45.
23. Burtin C, Clerckx B, Robbeets C, Ferdinante P, Langer D, Troosters T, et al. Early exercise in critically ill patients enhances short-term functional recovery. *Crit Care Med*. 2009;37(9):2499-505.
24. Bourdin G, Barbier J, Burle JF, Durante G, Passant S, Vincent B, et al. The feasibility of early physical activity in intensive care unit patients: a prospective observational one-center study. *Respir Care*. 2010;55(4):400-7.
25. Fossat G, Baudin F, Courtes L, Bobet S, Dupont A, Bretagnol A, et al. Effect of in-bed leg cycling and electrical stimulation of the quadriceps on global muscle strength in critically ill adults: A randomized clinical trial. *JAMA*. 2018;320(4):368-78.
26. Le Neindre A, Fossat G. Relevance of thoracic and muscular ultrasound in critical care physiotherapy. *Méd Intensive Réa*. 2017;26:425-34.
27. Tillquist M, Kutsogiannis DJ, Wischmeyer PE, Kummerlen C, Leung R, Stollery D, et al. Bedside ultrasound is a practical and reliable measurement tool for assessing quadriceps muscle layer thickness. *JPEN J Parenter Enteral Nutr*. 2014;38(7):886-90.
28. Paris MT, Mourtzakis M, Day A, Leung R, Watharkar S, Kozar R, et al. Validation of bedside ultrasound of muscle layer thickness of the quadriceps in the critically ill patient (VALIDUM Study). *JPEN J Parenter Enteral Nutr*. 2017;41(2):171-80.
29. Segers J, Hermans G, Charususin N, Fivez T, Vanhorebeek I, Van den Berghe G, et al. Assessment of quadriceps muscle mass with ultrasound in critically ill patients: intra- and inter-observer agreement and sensitivity. *Intensive Care Med*. 2015;41(3):562-3.

Mustela®

Baume universel

aux 3 extraits d'avocat
certifié **BIO**

99,7%
d'ingrédients
d'origine
naturelle*

Soin **multi-usage** qui **nourrit, répare et protège** toutes les **zones sèches** du visage et du corps.
Une formule unique pour couvrir les besoins de la peau de **toute la famille.**



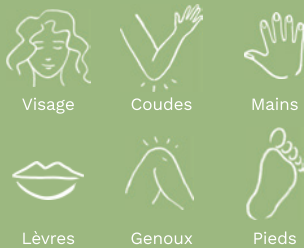

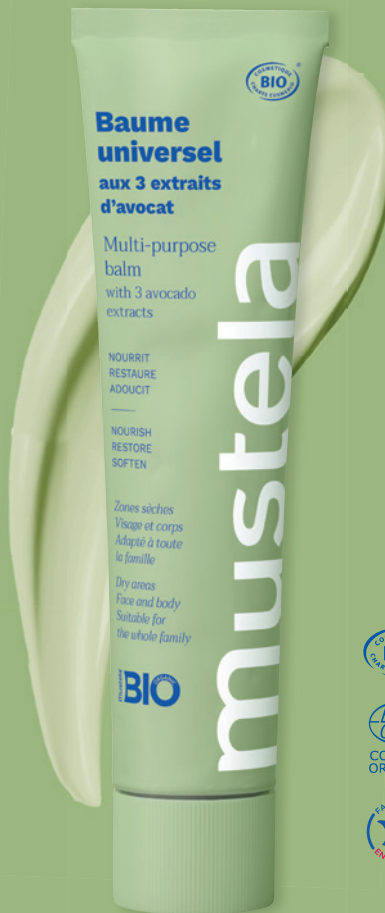

Produit cosmétique
Tube de 75ml
Tube et étui recyclables**

* Valeur calculée sur la base de la norme ISO 16128.
** Critères de tri du marché belge

Success rate of primary percutaneous balloon angioplasty in children with Pulmonary Stenosis and Noonan syndrome

Lukas Rubbens^a, Laura Muiño-Mosquera^{b,d}, Joseph Panzer^b, Daniel De Wolf^{b,c}, Hans De Wilde^b, Katya De Grootte^b, Ilse Meerschaut^{b,c}, Wendy Dewals^a, Luc Bruydonckx^a, Kristof Vandekerckhove^{b,*}, Mahmoud Zaqout^{a,*}

^a Department of Pediatrics, division of pediatric cardiology, Antwerp University Hospital, Belgium.

^b Department of Pediatrics, division of pediatric cardiology, Ghent University Hospital, Belgium.

^c Department of Pediatrics, division of pediatric cardiology, University Hospital Brussels, Belgium.

^d Center of Medical Genetics, Ghent University Hospital, Belgium.

* These authors share last authorship

lukasrubbens@gmail.com

Keywords

Noonan syndrome ; supralvalvular pulmonary stenosis ; balloon valvuloplasty.

Abstract

Background: Noonan syndrome (NS) is associated with different types of congenital heart defects (CHD), the most common of which is supralvalvular pulmonary stenosis ((SV)PS). Possible treatment options are percutaneous balloon pulmonary valvuloplasty (BVP) or surgical intervention. The anatomical location of the PS may help predict BVP failure. We aimed to identify factors predicting treatment outcome and reintervention rate of BVP in these patients.

Methods: Medical records of children with a diagnosis of NS and in follow-up at Antwerp- and Ghent University Hospitals from 2000 to 2022 were retrospectively reviewed.

Results: Thirty-two children were identified with a SVPS, either isolated or in combination with other CHD. Sixty-nine percent of the children with PS had SVPS. Isolated SVPS was identified as a risk factor for intervention.

Surgical or percutaneous intervention was necessary in 17/32 patients with PS (53%). All but 2 children with pulmonary valve stenosis had SVPS. Fifteen (13 with SVPS) underwent percutaneous balloon dilatation, of which 10 (67%) needed a second intervention, but all of them ultimately needed surgical repair due to persistent stenosis. The global success rate of percutaneous intervention in children with Noonan and SVPS was (31, 1%).

Conclusion: SVPS is a frequently encountered CHD in children with NS. The prevalence of SVPS was similar for all NS associated genes. Isolated SVPS is a risk factor for intervention. The success rate of BVP in patients with NS and SVPS is low. BVP might still be useful in selected cases.

Introduction

Noonan syndrome (NS) is a genetically heterogeneous condition with a high prevalence of heart disease (70-90%) (1). A genetic mutation of the RAS-MAPK signalling pathway can be identified in 75% (*PTPN11*, *SOS1*, *KRAS*, *NRAS*, *RAF1*, *RIT1*, *BRAF*, *SHOC2* or *CBL*) of cases (2). The predominant cardiac lesion is pulmonary stenosis (PS), affecting 50% of patients with NS (3,4). Approximately half of these patients will require treatment (5). First-line treatment of PS consists of a percutaneous balloon valvuloplasty (BVP) (6). This treatment is highly successful in non-syndromic patients with PS, with a re-intervention rate of 5-10% (7). However, the results in syndromic patients (e.g. NS) are suboptimal with a high re-intervention rate (60-65%), and the need for surgery after (repeated) BVP is significant (5,8). The reason why BVP fails to alleviate the stenosis is still not clear. One possible explanation is the associated dysplastic morphology of the pulmonary valve leaflets as the root cause of a suboptimal response (9). Other authors describe the presence of a supralvalvular pulmonary stenosis (SVPS) as a predictor of BVP failure (10). Other possible contributing factors that have been studied (age, weight, pre-BVP haemodynamic parameters (e.g. pulmonary valve (PV) pressure gradient), associated cardiac defects) were proven not to be significant predictors of treatment success (5,6). Genotype-phenotypes studies showed higher prevalence of PS and a more severe stenosis in carriers of a pathogenic variant in *PTPN11* compared to other genes (11). Due to the high prevalence of severe PS requiring intervention and the high rate of re-intervention after BVP, identification of risk factors for treatment and re-intervention is warranted. A change in approach to the

treatment of PS in NS might be necessary considering that a primary surgical intervention could avoid the need for multiple procedures.

The aims of our study were to examine factors predicting the need for a primary intervention for PS in patients with NS, to evaluate the success rate of BVP as first-line treatment in these patients and to identify possible predictors for re-intervention (treatment failure).

Methods

A retrospective medical record review was performed on all clinically diagnosed NS patients at Antwerp and Ghent University Hospitals between January 2000 and December 2022. Only patients with a PS were included in this study. Patients with a concomitant genetic diagnosis in addition to NS or with an age of more than 18 years of age at the time of diagnosis were excluded from the study.

The subtype of PS was defined according the anatomical location as described by echocardiography and/or catheterisation. Identification of an SVPS by echocardiogram was based on the interpretation of the anatomic location by the operator during catheterisation. PS subtype was determined by the anatomical narrowing of the pulmonary valve as seen during the performance of the angiogram. When a PS was classified differently by angiogram than echocardiogram, the result of the angiogram was deemed superior and therefore decisive as echocardiogram is known to have a significantly lower diagnostic yield (10).

All relevant demographic characteristics such as associated pathogenic gene variant, PV pressure gradient, PS and subtype, other congenital heart

Table 1: Comparison of patients who underwent an intervention for PS with patients who did not.

	Total cohort	Intervention	No Intervention	p-value
Total number of patients	32 (100%)	17 (53%)	15 (47%)	
Sex	19 female (59%)	9 female (53%)	10 female (67%)	0,491
Age	2,0 months [1,0 – 6,0]	2,0 months [1 – 4,5]	3,0 months [1 – 27]	0,100
Weight	4,1 kg [4,1 – 6,2]	4,9 kg [4,1 – 6,2]	4,9 kg [3,7 – 10,4]	0,807
Associated gene				0,051
<i>PTPN11</i>	17 (53%)	10 (59%)	7 (47%)	
<i>SOS1</i>	6 (19%)	1 (6%)	5 (33%)	
<i>RIT1</i>	4 (13%)	4 (23%)	0 (0%)	
<i>RAF1</i>	1 (3%)	0 (0%)	1 (7%)	
<i>BRAF</i>	1 (3%)	1 (6%)	0 (0%)	
Unknown	3 (9%)	1 (6%)	2 (13%)	
Subtype PS				0,005
VPS	10	2 (11,5%)	8 (53%)	
SVPS	9	4 (23,5%)	5 (33%)	
Combined VPS and SVPS	13	11 (65%)	2 (14%)	
PV pressure gradient	40,0 mmHg [25,0 – 70,0]	70,0 mmHg [45,0 – 75,0]	25,0 mmHg [18,0 – 39,0]	< 0,001

Abbreviations: VPS = Valvular Pulmonary Stenosis ; SVPS = Supravalvular Pulmonary Stenosis ; PS = Pulmonary Stenosis.

malformations, type of intervention (BVP or surgery) and complications were reviewed. Intervention decision was based on the gradation of PS after multidisciplinary meetings with (interventional) pediatric cardiologists and pediatric cardiac surgeons. Patients were treated whose peak systolic gradient across the pulmonic valve was 60mmHg or greater. Treatment success was defined as not requiring further interventions during the study period.

Statistical analysis was performed using 'IBM SPSS Statistics 26'. All included continuous parameters were assessed for a normal distribution through the use of a Shapiro-Wilk test. None of the included parameters were normally distributed. Continuous data are expressed as median [interquartile range]. Intergroup comparisons were analysed by the Mann-Whitney U-test, Fisher's exact test or Kruskal-Wallis test as appropriate. A p-value of < 0,05 was considered as statistically significant.

The study was approved by the medical ethical committee of both the Antwerp- and Ghent University Hospital (EC2022/0141).

Results

We identified 32 patients with NS that met the inclusion criteria. The median age at diagnosis was 2 months. Of these patients 59% were female. A comparison of patients who underwent an intervention and

those who did not is shown in table 1. There were no differences in demographics between the two groups. There were significantly more patients with a combined valvular pulmonary stenosis (VPS) and SVPS who underwent a BVP.

Seventeen patients (53%) had a pathogenic variant in the *PTPN11* gene. Six patients (19%) had a pathogenic *SOS1* variant. Four patients (13%) had a pathogenic *RIT1* variant. There was one patient with a pathogenic *RAF1* variant and one patient with a pathogenic *BRAF* variant. The other patients did not have a known associated genetic cause. There was no significant difference in the distribution of associated pathogenic gene variants between the two groups.

A total of 22/32 (69%) had an SVPS (either alone or combined with a VPS). The other ten children had an isolated VPS. No subvalvular PS was found in our cohort. A comparison between the three groups is shown in table 2. There were no demographic differences.

When comparing the existence of isolated VPS with isolated SVPS or a combination of both, there is a significant difference in the PV pressure gradient ($P < 0,001$). The PV pressure gradient is highest when a combination of VPS and SVPS is present (figure 1). When comparing the three groups separately, a significantly higher PV pressure gradient

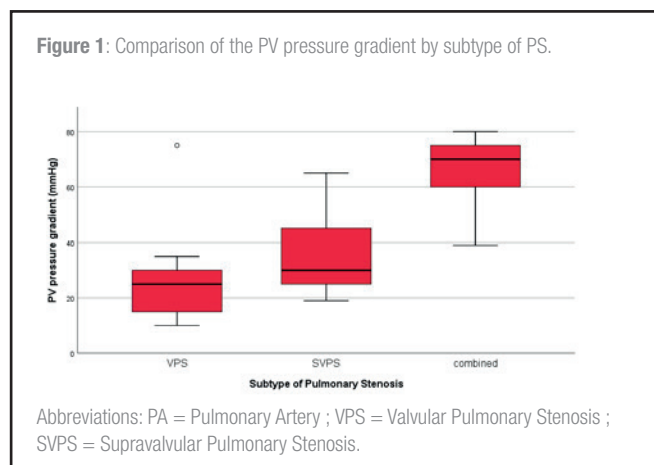

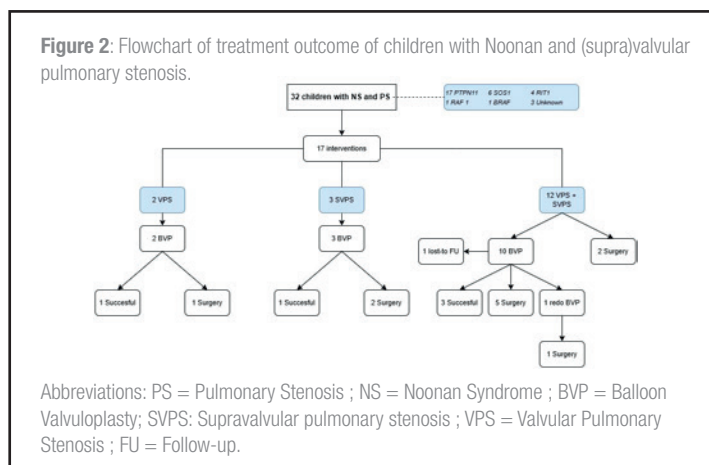

Table 2: Comparison between groups according to the anatomical location of the PS.

	Total cohort	VPS	Isolated SVPS	Combined	p-value
Number of patients	32 (100%)	10 (31%)	9 (28%)	13 (41%)	
Sex	19 female (59%)	5 female (50%)	6 female (67%)	8 female (61%)	0,815
Age	2,0 months [1,0 – 6,0]	4,5 [0,8 – 88,8]	1,0 months [1,0 – 2,0]	4,0 months [2,0 – 4,5]	0,051
Weight	4,1 kg [4,1 – 6,2]	5,1 kg [3,1 – 11,4]	4,8 kg [4,3 – 5,2]	5,0 kg [4,1 – 6,7]	0,726
Associated gene					0,876
<i>PTPN11</i>	17 (53%)	5 (50%)	5 (56%)	7 (54%)	
<i>SOS1</i>	6 (19%)	2 (20%)	1 (9%)	3 (23%)	
<i>RIT1</i>	4 (13%)	1 (10%)	1 (9%)	2 (15%)	
<i>RAF1</i>	1 (3%)	0 (0%)	1 (9%)	0 (0%)	
<i>BRAF</i>	1 (3%)	0 (0%)	1 (9%)	0 (0%)	
Unknown	3 (9%)	2 (20%)	0 (0%)	1 (8%)	
PV annulus	7,0 mm [7,0 – 8,5] (n=20)	7,5 mm [5,5 – 9,5] (n=4)	7,0 mm [6,5 – 8,5] (n=7)	8,0 mm [7,0 – 8,8] (n=9)	0,709
PV pressure gradient	40,0 mmHg [25,0 – 70,0]	25 mmHg [12,5 – 32,5]	30,0 mmHg [22,5 – 46,0]	70,0 mmHg [55,0 – 75,0]	<0,001
Intervention performed	17 (53%)	2 (20%)	4 (44%)	11 (85%)	0,005

Abbreviations: VPS = Valvular Pulmonary Stenosis ; SVPS = Supravalvular Pulmonary Stenosis ; PV = Pulmonary Valve.

is found in a combined PS in comparison to an isolated VPS (respectively 70,0 mmHg [55,0 – 75,0] vs. 25,0 mmHg [12,5 – 32,5] ; $p = 0,001$) and in comparison to an isolated SVPS (respectively 70,0 mmHg [55,0 – 75,0] vs. 30,0 mmHg [22,5 – 46,0] ; $p = 0,001$). No statistical difference was found between an isolated VPS and isolated SVPS (respectively 25,0 mmHg [12,5 – 32,5 vs. 30,0 mmHg [22,5 – 46,0] ; $p = 0,286$).

The need for intervention is significantly higher in the combined group (11/13 (85%)) compared to isolated SVPS (4/9 (56%)) or VPS (2/10 (20%)) ($p = 0,005$).

Seventeen patients (53%) needed treatment for PS. In five (33%) patients PS subtype was classified differently due to the results of the angiogram. A flowchart of the treatment outcome can be found in figure 2.

Fifteen patients (2 VPS and 13 SVPS) underwent BVP as first-line treatment. Of these patients, ten (67%) required re-intervention due to treatment failure. The success group was compared with the re-intervention group in table 3. There were no differences in demographics. Carrying a pathogenic variant in the *PTPN11* gene was significantly associated with a successful treatment ($p = 0,010$). Of the patients who needed a second intervention, one underwent a repeat BVP. All other patients underwent a surgical correction (commissurotomy (with shaving) and autologous patching of the main pulmonary artery) either as a second or third re-intervention. All BVP's were done with a Tyshak II balloon. Median time to re-intervention was 1 month [1 – 3,5]. Eight (89%) re-interventions were performed within three months. One re-intervention was performed after approximately 3 years. One patient requiring a re-intervention was transferred to another centre. One patient died after surgical intervention due to cardiac failure. Median time to follow-up in the success group was 134 months [67 – 144]. Two patients had primary surgical treatment to correct multiple cardiac defects during one intervention.

Within the subgroup of patients with SVPS fifteen patients (4 with isolated SVPS) underwent treatment of which 2 surgical treatment and 13 BVP. Six patients (4 in the BVP group) were successfully treated and did not need a re-intervention. Nine were unsuccessful (of which one lost to follow-up). There was no statistical difference between the two groups ($p = 1,0$). Due to the low number of patients it was not possible to perform a survival analysis.

Discussion

The main goals of this study are to identify factors predicting treatment for PS in children with NS, to evaluate the success-rate of BVP as first-line treatment and to identify factors predicting treatment failure with BVP.

The main results are listed below. These results will be discussed one by one.

1. In children with NS and PS there is a high prevalence of SVPS.
2. SVPS is associated with a significantly higher PV gradient in comparison to other subtypes of PS, leading to more interventions.
3. Children carrying a pathogenic variant in *PTPN11* were less likely to need a re-intervention.
4. The re-intervention rate after failed BVP for PS in patients with NS is high.
5. Higher immediate drop in PV gradient after BVP was associated with treatment success.
6. SVPS is associated with high re-intervention rates but could still benefit from BVP.

Our study showed that 70% of patients with NS and PS actually had SVPS (either isolated or in combination with VPS). It has been widely described that the most common congenital heart defect in children with NS is a PS. The prevalence of SVPS as a subtype of PS however has not been clearly stated in other cohorts (3,7). Only two studies treated SVPS as a separate entity and reported a prevalence of 35-50% (5,10), which is markedly lower than in our study. However, both studies excluded patients with a mild stenosis (defined as a PV pressure gradient < 40mmHg) which could explain the differences between their findings and ours.

Valve dysplasia has been regularly discussed as a possible reason for treatment failure. Patients with NS are recognised to have dysplastic pulmonary valve leaflets that may inherently be more refractive to relief of obstruction by BVP resulted in a high re-intervention rate after BVP (7). This was in agreement with McCrindle et al. who described that the associated dysplastic morphology of the pulmonary valve leaflets in NS patients was thought to be the root cause of a suboptimal response (9). In our cohort the main reason of re-intervention or intervention failure seems to be the existence of an SVPS.

Table 3: Comparison between success group and re-intervention group after BVP.

	Total cohort	Success group	Re-intervention group	p-value
Total number of patients	15 (100%)	5 (33%)	10 (67%)	
Sex	8 female (53%)	1 female (20%)	7 female (70%)	0,119
Age	4,0 months [2,0 – 7,0]	6,0 months [3,0 – 41,5]	3,0 months [2 – 6,3]	0,201
Weight	6,3kg [4,7 – 6,5]	6,0 kg [5,6-15,0]	5,0 kg [4,1 – 6,4]	0,061
Associated gene				0,093
<i>PTPN11</i>	8 (53%)	5 (100%)	3 (30%)	
<i>SOS1</i>	1 (7%)	0 (0%)	1 (10%)	
<i>RIT1</i>	4 (27)	0 (0%)	4 (40%)	
<i>BRAF</i>	1 (7%)	0 (0%)	1 (10%)	
Unknown	1 (7%)	0 (0%)	1 (10%)	
Type of PS				0,660
SVPS	3 (20%)	1 (20%)	2 (20%)	
SVPS + VPS	10 (67%)	3 (60%)	7 (70%)	
VPS	2 (13%)	1 (20%)	1 (10%)	
PV annulus	7,0 mm [6,25 – 8,75] (n=13)	7,5 mm [6,25 – 9,5] (n=4)	7,0 mm [5,0 – 9,0] (n=7)	0,600
PV pressure gradient pre-intervention	74,0 mmHg [62,5 – 75,0]	67,5 mmHg [60,0 – 75,0]	75,0 mmHg [70,0 – 80,0]	0,232
PV pressure gradient post-intervention	55,0 [36,0 – 69,0]	40,0 mmHg [28,0 – 42,0]	66,5 mmHg [58,8 – 72,5]	0,006
BVP balloon dm to PS annulus ratio	1,29 [1,17 – 1,40]	1,2 [1,18 – 1,43] (n = 3)	1,33 [1,14 – 1,4] (n = 7)	0,967

Abbreviations: PS = pulmonary stenosis; SVPS = supra-valvular pulmonary stenosis; VPS = valvular pulmonary stenosis; PV = pulmonary valve; PA = Pulmonary Artery; BVP = balloon valvuloplasty; dm = diameter.

Among all NS patients screened, pathogenic variants in the *PTPN11* gene were most frequently reported (56%). This is similar to previous literature reports (11). Although carrying a *PTPN11* gene variant has been associated with more severe PS, needing treatment in approximately 50% of cases, we were unable to confirm this association (11). We found that there was a significantly higher proportion of patients carrying a variant in the *PTPN11* gene that had a successful treatment in comparison to patients carrying a variant in a different involved gene or to patients in whom the molecular cause was not found. It was not possible to evaluate other genes as a separate group due to the low number of patients. RAF1 for example is known to be associated with the risk of a more severe PS (12). However in our study only one patient had a RAF1 mutation and did not require any treatment.

The re-intervention rate of BVP after primary treatment was 67%. Of the nine patients needing a re-intervention and in whom follow-up data was available, only one underwent a second BVP. This treatment was unsuccessful. The other nine patients underwent a successful surgical repair. Although in non-syndromic patients re-intervention rates were reported to be as low as 15% (8), the re-intervention rate in NS has been shown to be much higher, ranging from 41% to 65% (5,7,12). These results are similar to those found in our study.

In our study there is a significantly lower post-procedural PV pressure gradient in the success group. This is consistent with McCrindle et al. who found that a higher post-BVP residual gradient is associated with a suboptimal outcome in non-syndromic patients (9). Holzmann et al. however found no difference in the residual gradient in patients with NS. Notably, the results in the study of Holzmann et al. showed a lower PV pressure gradient in the success group, although it did not reach statistical significance (5).

In our study, there was no significant difference in the need for re-intervention in patients with VPS versus patients with an SVPS. This result is consistent with the work by Holzmann et al. who reported similar

results (5). However, a recent study by Abumehdi et al. reported that SVPS is significantly associated with the need for a re-intervention after BVP (12). A major difference is that our cohort size is smaller than the cohort size of Abumehdi et al. (n = 15 vs. n = 52), which is the largest reported series of performed BVP's in children with NS until present. In our study there were only 2/15 (13%) patients with a VPS that needed treatment in comparison to 22/54 (41%) in the study by Abumehdi et al. It is possible that a larger cohort could lead to a different result. In these studies, there are no children reported with an isolated SVPS. It would be beneficial in future studies to include this as a separate entity.

None of the patients in the success group needed a second intervention. However, follow-up is short so far. It should be noted that the time to re-intervention was around 1-3 months. The success group has a median follow-up of 134 months, making the need for re-intervention unlikely.

Limitations

This study is performed retrospectively over more than 20 years. Therefore the information gathered from older patients is subjected to unavailability and therefore leads to missing data.

Secondly, the small number of patients in this cohort means results should be interpreted with caution. For example, the genotype-phenotype correlation between carriers of pathogenic variants in *PTPN11* and success rate could be a random finding due to the low number of included patients.

The decision to perform a re-intervention was done in a multidisciplinary setting with cardiologist and cardiac surgeons. However, in about 20 years the treating clinicians have changed. It can't be excluded that this has resulted in a different threshold to perform a(n) (re)intervention.

The definition of supra-valvular stenosis is not clearly defined in the literature which could lead to interpretation bias. It would be relevant for future studies to address the lack of definition to reduce heterogeneity and facilitate comparisons.

Conclusion

SVPS is a frequent manifestation of PS in patients with NS and leads to a more severe PS when combined with a VPS, frequently mandating early treatment. Isolated SVPS was found in approximately 1/3 of all pulmonary stenoses and seems to be less severe. No other factors could be found predicting treatment necessity.

The re-intervention rate after BVP of a PS in children with NS is higher than in non-syndromic patients. SVPS may be a risk factor predicting failure, though could not be withheld in this study. Next to that, the underlying pathogenesis of an isolated SVPS is most likely different from that of combined VPS and SVPS. One of the problems identified in this study is that the echo prediction of SPVS is unreliable as catheterization laboratory findings frequently differed (33%). Therefore, BVP might still be useful as the intervention is significantly less invasive compared to surgery and has a success rate of 31,1%. These findings need to be discussed with the parents in order to make a joint decision on the best primary treatment option on an individual basis. A greater post-procedural drop in PV pressure gradient seems to be predictive of successful treatment, also in children with NS but obviously this is known only after having performed the procedure. A pathogenic *PTPN11* gene variant in association with NS with PS might be associated with a higher success rate of BVP. Larger studies are needed to hopefully identify which patients will benefit most from primary BPS and in whom it should not even be attempted.

Funding statement: The authors received no specific funding from any funding agency for this study.

Conflicts of interest

The authors declare that they have no conflicts of interest to report regarding the present study.

REFERENCES

1. Hemmati P, Dearani JA, Daly RC, King KS, Ammash NM, Cetta F, et al. Early Outcomes of Cardiac Surgery in Patients with Noonan Syndrome. *Semin Thorac Cardiovasc Surg*. 2019;31(3):507-13.
2. Roberts AE, Allanson JE, Tartaglia M, Gelb BD. Noonan syndrome. *Lancet*. 2013;381(9863):333-42.
3. Linglart L, Gelb B. Congenital heart defects in Noonan syndrome: Diagnosis, management, and treatment. *Am J Med Genet Part C Semin Med Genet*. 2020;184(1):73-80.
4. Marino B, Digilio MC, Toscano A, Giannotti A, Dallapiccola B. Congenital heart diseases in children with Noonan syndrome: An expanded cardiac spectrum with high prevalence of atrioventricular canal. *J Pediatr*. 1999;135(6):703-6.
5. Holzmann J, Tibby SM, Rosenthal E, Qureshi S, Morgan G, Krasemann T. Results of balloon pulmonary valvoplasty in children with Noonan's syndrome. *Cardiol Young*. 2018;28(5):647-52.
6. El-Saeidi S, Hamza H, Agha H, Soliman M, Attia W, El-Kaffas R, et al. Experience with balloon pulmonary valvuloplasty and predictors of outcome: A ten-year study. *Cardiol Young*. 2020;30(4):482-88.
7. Prendiville TW, Gauvreau K, Tworog-Dube E, Patkin L, Kucherlapati RS, Roberts AE, et al. Cardiovascular disease in Noonan syndrome. *Arch Dis Child*. 2014;99(7):629-34.
8. Masura J, Burch M, Deanfield JE, Sullivan ID. Five-year follow-up after balloon pulmonary valvuloplasty. *J Am Coll Cardiol*. 1993;21(1):132-6.
9. McCrindle BW. Independent predictors of long-term results after balloon pulmonary valvuloplasty. Valvuloplasty and Angioplasty of Congenital Anomalies (VACA) Registry Investigators. *Circulation*. 1994;1751-9.
10. Poupart S, Navarro-Castellanos I, Raboisson M, Lapierre C, Dery J, Miro J, et al. Supravalvular and Valvular Pulmonary Stenosis: Predictive Features and Responsiveness to Percutaneous Dilatation. *Pediatr Cardiol*. 2021;42(4):814-20.
11. Shehade-Awwad N, Yeshayahu Y, Pinhas-Hamiel O, Katz U. Differences in severity of cardiovascular anomalies in children with Noonan syndrome based on the causative gene. *Front Pediatr*. 2022;10:946071.
12. Abumehdi M, Mehta C, Afifi ARSA, Yong SF, Chaudhari M, Bhole V, et al. Supravalvular pulmonary stenosis: A risk factor for re-intervention in Noonan syndrome with pulmonary valve stenosis. *Catheter Cardiovasc Interv*. 2022;99(5):1538-44.

SPA® Reine

Natuurlijk zuiver, van de bron tot de fles.

“ EEN STRIKT GECONTROLEERD WATER. ”

Interview met Arnaud Collignon, Water Resources Manager bij SPA®, die uitleg geeft over de beschermingsmaatregelen in de stroomgebieden in de Venen en over de uitgevoerde controles om zuiver, zwak gemineraliseerd water met een constante samenstelling te garanderen.

“ CRITERIA VOOR HET LABEL “ GESCHIKT VOOR DE BEREIDING VAN BABYVOEDING. ”

AC: Om het label “ geschikt voor de bereiding van voeding voor zuigelingen ” te verkrijgen, moet water aan verschillende criteria voldoen: een zeer hoge zuiverheidsgraad, constant in de tijd en een lage minerale samenstelling, wat het geval is voor SPA® Reine omdat het laag gemineraliseerd is met een zeer laag gehalte aan calcium, fluoride, chloride en natrium, maar ook aan nitraten en nitrieten. SPA® Reine beantwoordt perfect aan al deze criteria. Daarom is het water van SPA® Reine de eerste keuze voor baby's en voor moeders die borstvoeding geven. SPA®

Uiterst mineraalarm

SPA® Reine is uiterst mineraalarm: het heeft een droogrest van slechts 38 mg per liter. Dit is de hoeveelheid mineralen die overblijft na verdamping van het water. Mineraalarm water belast je lichaam niet onnodig.

Zeer laag natriumgehalte (zout)

SPA® Reine bevat slechts 3 mg natrium per liter, waardoor het geschikt is voor zoutarme diëten.

Uiterst zuiver

Dankzij de pure, ongerepte natuur, de uitzonderlijke bescherming sinds meer dan 125 jaar en de lange ondergrondse reis is SPA® Reine een van de zuiverste waters van Europa.

“ DAGELIJKSE ANALYSES, UITGEVOERD DOOR EEN ERKEND LABORATORIUM. ”

AC: Het Spa-water voldoet aan alle vereisten van de Europese regelgeving op dit gebied. Zo wordt het water dagelijks geanalyseerd om zijn microbiologische kwaliteit en chemische samenstelling te evalueren. Het wordt gecontroleerd bij de bron, en voor en na het bottelen. Om uitmuntendheid te garanderen, gaat de controle van het water zelfs verder dan de regelgeving met regelmatige controles op een brede waaier aan microbiologische, fysisch-chemische en organische parameters door het Spadel Laboratorium (gecertificeerd volgens ISO 17025). Bovendien controleren onafhankelijke laboratoria het water regelmatig op de afwezigheid van opkomende verontreinigende stoffen (bestrijdingsmiddelen en hun metabolieten, residuen van geneesmiddelen, hormoonverstoorders, virussen...). Naast de wekelijkse microbiologische controles analyseerde Spadel in 2020 zo'n 53.204 parameters van het Spa-water.

“ EEN STROOMGEBIED VRIJ VAN MENSELIJKE ACTIVITEIT. ”

AC: Het beschermingsgebied van het mineraalwater van Spa is meer dan 13.000 hectare groot. Binnen deze perimeter is er geen enkele industriële activiteit, geen landbouw en geen pesticiden, om de zeer hoge zuiverheid van het water te garanderen. Van de bron tot de fles blijft het water in een gesloten circuit en ziet het geen daglicht. Alle materialen die met het water in contact komen, of het nu gaat om leidingen of verpakkingen, worden regelmatig getest en geanalyseerd om te garanderen dat zij inert en niet-verontreinigend zijn. Ook de verpakking garandeert de kwaliteit en de zuiverheid van het water. De productielijnen worden continu gecontroleerd. Al deze procedures en controles, van de bron tot de fles, maken het mogelijk om een water van hoge kwaliteit en met een onberispelijke zuiverheid aan te bieden en te garanderen.

Beter drinken. Beter leven.

In vitro measurement of the deposition of budesonide, ipratropium bromide and salbutamol, administered by jet nebulizing into a neonatal high flow nasal cannula system

Koenraad Smets^a, Marlies Van Overwalle^a, Marie Pauwels^a, Alain G. Verstraete^{b,c}, Sarah Van Vooren^b

^a Ghent University Hospital, Department of Neonatal Intensive Care, Ghent, Belgium

^b Ghent University, Department of Diagnostic Sciences, Ghent, Belgium

^c Ghent University Hospital, Department of Laboratory Medicine, Ghent, Belgium

koenraad.smets@uzgent.be

Keywords

Aerosols ; cannula, high flow neonatal ; drugs, in vitro deposition ; infant, newborn ; nebulizers.

Abstract

Objective: to determine what proportion of nebulized drugs is deposited through the prongs of a neonatal high flow nasal cannula circuit. **Methods:** Total cannula output, aerosol deposition in the tubes of the oxygen nasal cannula and the amount of compounds residue in the sidestream disposable were determined by two different and independent *in vitro* experiments performed in triplicate. Quantification of the compounds was performed using high-pressure liquid chromatography with high resolution mass spectrometric detection. **Setting:** nebulization of budesonide, ipratropium bromide and salbutamol with a jet nebulizer into a humidified and heated (37°C) Optiflow™ nasal cannula system for 20 minutes at a flow of 6 L/min. **Main outcome measures:** Percentage of compounds in cannula output. **Results:** For all compounds, both *in vitro* experiments resulted in a total cannula output of less than 1%. A small amount of the compounds (i.e., 0.27 to 3.62 % of the nominal dose) could be measured in the rinsing water of the nasal cannula tubes and the highest amount (i.e., 28.43 to 53.63%) remained in the sidestream disposable nebulizer chamber. **Conclusion:** Routine use of nebulization in neonatal high flow nasal cannula circuits is not recommended. Further research is needed to determine if optimizing nebulizing conditions can result in a therapeutic amount of drugs delivered through an Optiflow™ nasal cannula system in order to simultaneously deliver oxygen and medication without patient manipulation.

Introduction

Nebulization of corticosteroids (e.g., budesonide), anticholinergics (e.g., ipratropium bromide) and beta-agonists (e.g., salbutamol) has been widely accepted in the treatment of neonatal respiratory illnesses, yet its efficiency remains matter of debate (1). Generally, a face mask connected to a jet nebulizer is used for the delivery of pulmonary aerosol medication. However, in neonatal units, newborns frequently receive high flow nasal cannula (HFNC) oxygen therapy for respiratory support. If these patients additionally require aerosolized drugs, the connection of a jet nebulizer to the HFNC circuit may be considered as a simple solution to deliver medication without the interruption or modification of the concomitant oxygen therapy, thereby improving the efficiency and tolerance of the overall procedure (2-5). However, clinical studies on the delivery of drugs via HFNC observed controversial efficacy, questioning the *in vitro* delivery adequacy of the system (6-8). *In vitro* studies exhibit controversial results as well. In some studies significant amounts of aerosolized drugs have been measured at the cannula outlet and other studies reported insufficient cannula outlet due to several barriers, like aerosol deposition, impeding efficient nebulization through HFNC circuits (9-11). Several settings like type nebulizer system, nebulizing time, flow rate, temperature, the starting volume, position of the nebulizer, size of nasal cannula and type of humidification system were found to influence aerosol efficiency through an HFNC system (10-13). Nevertheless, an optimized aerosol drug delivery system through an HFNC circuit for infants still does not exist. Consequently, for every specific setup, an *in vitro* study on the cannula outlet is recommended. According to Rubin and Fink an effective nebulizer should deliver at least 50 % of the total dose as respirable aerosol (14).

The objective of this study is to measure what proportion of frequently used nebulized drugs in neonates (i.e., budesonide, ipratropium bromide and salbutamol) is delivered from the nasal cannula after nebulizing them with a jet nebulizer through a humidified and heated (37°C) Optiflow™

nasal cannula system for 20 minutes at a flow of 6 L/min, and what proportion remains in the tubing and chamber.

Materials and methods

1. Materials

The setup for this experiment was the same as we use in clinical practice in the neonatal intensive care unit and consisted of an Optiflow™ tubing kit, the Optiflow™ nasal cannula, a heating element (Fisher & Paykel Healthcare, Auckland, New Zealand) and a Sidestream Disposable Nebulizer Chamber (Philips Respironics, Chichester, UK). Commercially available budesonide (0.25 mg/mL), ipratropium bromide (0.25 mg/2mL) and salbutamol (0.5 mg/mL) were used for both the experimental design and as reference standards for the mass spectrometric analysis of budesonide, ipratropium and salbutamol respectively. NaCl 0.9% solution was obtained from Braun (Meisungen, Germany), the internal standard salbutamol-D3 from the National Measurement Institute (North Ryde, Australia) and triamcinolone acetonide-D6 from Clearysynth (Mumbai, India). The collection device for drug detection, ExaBreath®, was placed at our disposal by SensABues (Stockholm, Sweden). Acetonitrile and methanol were purchased from Biosolve (Valkenswaard, The Netherlands). For all experiments, ultrapure water produced by a Milli-Q® Reference A plus system from Merck KGaA (Darmstadt, Germany) was used.

2. In vitro Optiflow™ system setup

The position of the nebulizer is close to the nasal prongs, downstream of the humidifier (Fig. 1). To the sidestream disposable nebuliser chamber, 0.250 mL of commercially available budesonide, ipratropium bromide and salbutamol were added and diluted with 1.250 mL of NaCl 0.9% solution. This 2 mL suspension was nebulized using a jet nebulizer through a humidified and heated (37°C) Optiflow™ nasal cannula system for 20 min at a flow rate of 6 L/min and FiO₂ = 21%.

Total cannula output was determined by collecting the nebulized aerosol on the basis of two different and independent in vitro experiments performed in threefold. In the first experiment the nasal prongs of the oxygen nasal cannula were directly plugged into the ExaBreath[®]. The ExaBreath[®] was tightly sealed with Parafilm. This device contains an electrostatic based filter which is used to capture and retain the aerosol particles originating from the nebulizer. The mouthpiece and control bag from the ExaBreath[®] were not used. After completion of the nebulization experiment, compounds were extracted from the filter of the ExaBreath[®] by removing the filter from the device, spiking it with 50 μ L internal standard solution (50 mg/L salbutamol-D3 and triamcinolone acetonide-D6 in methanol) and placing it in a 10 mL test tube containing a 1 mL sterile pipet tip (Fig. 2). The sterile pipet is used as a tool to hold the filter at the top of the tube so that after centrifugation the centrifuged solution can be separated from the filter. The pipet is sterile to minimize any contamination or effect of the tip on the analysis. The inner part of the ExaBreath[®] was rinsed with 2 mL of methanol to collect the aerosol drops that stayed behind on the inner surface of the device. The 2 mL rinsing solution was then added to the filter. The test tubes were vortexed (10 seconds), placed on a roller mixer (5 min) and centrifuged (10 min, 3200 rpm). The filter and pipet tip were removed from the test tube and 100 μ L of the centrifuged solution was transferred to an autosampler vial containing 900 μ L of ultrapure Milli-Q water. Vials were manually vortexed for 15 seconds and budesonide, ipratropium and salbutamol were quantified (see below). To determine the percentage of the compounds that reached the ExaBreath[®] after nebulizing, the ExaBreath[®] filter was, in a separate experiment also performed in threefold, spiked with the same total amount of compound that was added to the sidestream disposable (i.e., 0.250 mL of the respective solutions) and with the same amount of internal standards. These filters were not subjected to any nebulization and subsequently extracted with the same extraction protocol. The mean instrumental response obtained from these experiments was regarded as a 100% recovery and compared with the mean response from the in vitro experiments.

A second independent in vitro setup to determine total cannula output was additionally performed. In that experiment, the nasal prongs of the oxygen nasal cannula were directly submerged into a test tube containing 1 mL ultrapure water, that was tightly sealed with Parafilm. After completion of the nebulization, the solution was directly analyzed as described below. The mean instrumental response from these experiments (n=3) was compared with the mean response obtained from dissolving the total amount of compound that was added to the sidestream disposable into 1 mL ultrapure water (same volume as in the test tube of the experiment).

Besides determining the total cannula output, in all experiments, the substantial deposition (droplets that remained in the tubes of the oxygen nasal cannula) and amount of compound that remained in the sidestream disposable were also determined by rinsing both devices with 1 mL ultrapure water after completion of the nebulizing experiment. Compounds in this rinsing solutions were quantified as described below.

3. Quantification of the compounds

For every experiment, 1 μ L of extract, solution or rinsing water was injected into an Ultimate 3000 ultra-high pressure chromatographic system (Thermo Fisher Scientific Waltham, MA, USA) consisting of an Accucore phenylhexyl-column (2.6 μ m, 100 mm x 2.1 mm, Thermo Fisher Scientific). The column and autosampler temperature were set at 40°C and 4°C respectively. The mobile phase consisted of a mixture of A (2 mM ammonium formate, 0.1% formic acid in ultrapure water) and B (2 mM ammonium formate, 0.1% formic acid,

Figure 1: Experimental setup for the collection of nebulized aerosol by the ExaBreath[®]. A: Sidestream disposable nebuliser chamber with aerosol solution, B: ExaBreath[®] with electrostatic based filter, C: Tube connected to compressed air, D: Optiflow[™] tubing kit, E: Optiflow[™] nasal cannula.

Figure 2: Extraction of budesonide, ipratropium and salbutamol from the filter.



1% water in 50/50 (v/v) methanol/acetonitrile). A linear gradient with the following proportions of solvent B was applied: 0.0 – 2.0 min at 2%, 2.0 – 5.0 min from 2% to 80%, 5.0 – 6.0 min at 80%, 6.0 – 6.5 min from 80% to 90%, 6.5 – 7.0 min at 90%, 7.0 – 7.5 min from 90% to 95%. The flow rate was 0.4 mL/min. After separation, the compounds were detected using a Q-Exactive Hybrid Quadrupole orbitrap mass spectrometer (Thermo Fisher Scientific) equipped with a heated electrospray ionization source, operating in positive ionization mode. The following ionization source parameters were used: sheath, auxiliary and sweep gas flow rate at 45, 15, and 0 arbitrary units (au), respectively; heater and capillary temperature at 350 and 300 °C respectively, spray voltage at 350 kV and S-lens RF level at 70.0. A full scan mode was used, scanning from 150 to 500 mass to charge ratio (m/z) with a resolution of 70000. The automatic gain control target was set at balanced (1 × 1e6 ions) with a maximum injection time of 200 ms. Diisooctyl phthalate (391.28429 m/z) was used as lock mass. The data were processed using Tracefinder 3.3 (Thermo Fisher Scientific). Detection of each compound was based on their retention time and exact mass to charge ratio (Table 1). Analysis of components was performed by ultra-high-performance

Table 1: Ions used for quantification, exact masses and retention times of the compounds. m/z = mass to charge ratio; (M+H)⁺ = protonated parent ion; (M)⁺ = parent ion.

Compound	Ion used for quantification	m/z	Retention time (min)
Budesonide	(M+H) ⁺	431.24282	5.48
Ipratropium	(M) ⁺	332.22202	4.04
Salbutamol	(M+H) ⁺	240.15942	3.26
Salbutamol-D3	(M+H) ⁺	243.17825	3.25
Triamcinolone acetonide-D6	(M+H) ⁺	441.25540	5.15

Table 2: Mean percentage (\pm standard deviation) of budesonide, ipratropium and salbutamol initially added to the sidestream disposable measured in the ExaBreath[®], the sidestream disposable nebulizer chamber and the rinsing water of the nasal cannula tubes after completion of the experiment (n=3).

	ExaBreath [®] (%)	Residue in sidestream disposable (%)	Nasal cannula tubes (%)
Budesonide	0.22 \pm 0.10	33.15 \pm 3.91	0.45 \pm 0.22
Ipratropium	0.35 \pm 0.20	48.89 \pm 3.86	2.07 \pm 1.10
Salbutamol	0.42 \pm 0.21	44.99 \pm 4.71	1.93 \pm 1.34

liquid chromatography-high resolution mass spectrometry, resulting in a chromatogram for each component and for an internal standard. Quantification of the compounds was performed by calculating the corresponding responses (ratio of area of the compound and area of the corresponding internal standard). For budesonide, the deuterated internal standard triamcinolone-acetonide-D6 was used. For salbutamol and ipratropium, salbutamol-D3 was chosen as internal standard.

As no human or animal subjects were involved, ethical committee approval was not obtained for this study.

Results

Based on the mean instrumental response obtained from the spiked ExaBreath[®] filter experiment without nebulizing (100% recovery) and the mean instrumental response obtained from the in vitro experiment, the amount of budesonide, ipratropium and salbutamol that reached the ExaBreath[®] after nebulizing was found to be only 0.22 \pm 0.10 %, 0.35 \pm 0.20 % and 0.42 \pm 0.21 % respectively of the initial amount of compound added to the sidestream disposable nebulizer chamber (Table 2). In a second experiment where nasal prongs of the oxygen nasal cannula were directly submerged into a test tube containing 1 mL ultrapure water, no budesonide and salbutamol could be detected and the total cannula output from ipratropium was less than 1%. The solution that remained in the sidestream disposable nebulizer chamber and in the tubes of the oxygen nasal cannula after the experiment were also collected and analyzed. The collected data showed that 33.15 \pm 3.91 %, 48.89 \pm 3.86 % and 44.99 \pm 4.71 % of the initial amount of budesonide, ipratropium and salbutamol, remained in the sidestream disposable nebulizer chamber after completion of the experiment. For all the compounds, only a small fraction could be detected in the nasal cannula tube (Table 2).

Discussion

When budesonide, ipratropium bromide and salbutamol were nebulized using a jet nebulizer through a humidified and heated (37°C) Optiflow[™] nasal cannula system for 20 minutes at a flow of 6 L/min, for all compounds, less than 1% actually leaves the nasal prongs of the oxygen nasal cannula. A small amount of the compounds could be measured in the rinsing water of the nasal cannula tubes and the highest amount remained in the sidestream disposable nebulizer chamber. These results are in line with Dugernier et al. who found that pulmonary drug delivery of diethylenetriaminepentaacetic acid using a jet nebulizer through the HFNC was between 0.7 and 2.0 % of the nominal dose and substantial deposition was observed in the single limb circuit, the humidification chamber and the nasal cannula (13). Zhou et al found that 65 to 67% of solution left behind after nebulization with the SideStream, irrespective of relative humidity conditions (15). O'Callaghan and Barry found that more than 90 percent of the primary droplets become trapped on internal structures or remained in the sidestream disposable nebulizing chamber when using jet nebulizers (16).

The nebulizer performance is much less for budesonide than for salbutamol. Budesonide is a suspension medicine, with a particle size distribution peak during nebulization that is larger than the one of a solution medicine, such as salbutamol (15). That is one of the reasons

why the output of a suspension is less than that of an aqueous solution when nebulization is used (17).

As nebulizing budesonide, ipratropium and salbutamol using a jet nebulizer through a humidified and heated (37°C) Optiflow[™] nasal cannula system for 20 minutes at a flow of 6 L/min resulted in a delivery percentage far less than 50%, routine use of this specific set-up is not recommended. Numerous in vitro studies reported a range of factors strongly affecting delivery efficacy (i.e., nebulizer system, delivery gas type, nebulizing time, flow rate, temperature, droplet size, the starting volume, positioning of the nebulizer, size of nasal cannula), of which the administered gas flow rate is believed

to play a critical role (8,9,11-14,18,19). Both Perry in 2013, and Daily in 2017 demonstrated that increasing gas flow rates significantly decreases the inspired dose of aerosol (11,12). High flow gas rates might induce particle impaction in the HFNC circuit. In our set-up, we suspect that temperature played an important role in the low delivery efficacy. The concentration of budesonide, ipratropium and salbutamol in the sidestream disposable was higher after the experiment than before the experiment, indicating that water had evaporated. A likely cause is the use of heated air (37°C), necessary for the HFNC. The conventional procedure for nebulizing compounds involves the formation of an aerosol, without the use of heated air. In a conventional setup, the concentration of the compounds in the liquid droplets will be equal to the concentration of the compounds in the sidestream disposable nebulizer chamber. However, when the nebulizer is coupled to an Optiflow[™] nasal cannula system for the administration of oxygen, heated air is required. Furthermore, budesonide, ipratropium and salbutamol are known to be thermolabile compounds (20-22). This explains the low efficiency when using heated air during nebulizing and why the combined amount of compound measured in the ExaBreath[®], nasal cannula tubes and the sidestream disposable after nebulizing does not add up to 100%. On the other hand, it might be that not the full amount of component in the tubes was collected after rinsing.

In our neonatal unit we used to position the nebulizer downstream of the humidifier. In adult intensive care units the nebulizer is mainly placed at the inlet of the humidifier (23). Réminiac demonstrated that, in adult HFNC circuits, placing nebulizers immediately upstream from the humidification chamber is the most efficient position (8). Placement of aerosol devices between the humidifier and the patient results in a greater aerosol deposition in the tube that can occlude the nasal prongs (24).

This study has some limitations. The experimental setting was restricted to a fixed flow and one size of prongs. Perry et al showed that the inspired dose of salbutamol decreased with smaller sized cannulas (11). The use of different flows and of prongs with other sizes will influence the deposition of medication, as might the type of circuit used. As such, results of this in vitro study can not be generalized to all types of circuits and all flow settings. Therefore, each neonatal unit practicing nebulization in high flow circuits should measure the efficacy of deposition of medication with their own set-up. The in vitro setting excludes the influence of the patient, whose breathing efforts might influence the quantity of medication that effectively reaches the respiratory system. In adults with "quiet" breathing patterns, the inhaled dose seems to increase with lower flow rates while in a "distressed" breathing pattern, the aerosol delivery is higher when gas flow reaches approximately 50% of the inspiratory flow (19). If the same would be applicable in (preterm) neonates, in whom the inspiratory flow is low (ranging from 0.8 L/min to 3.5 L/min), lowering the flow rate to less than 50% of the inspiratory flow might compromise some physiologic benefits of HFNC (19,25). Finally, in the second experiment the nasal prongs were submerged into a sealed test tube. Additional pressure built up in the test tube during the experiment may have affected the final deposition of medication. To verify this, the experiment should be repeated with components for which total cannula output is known. Unfortunately, knowledge about this is currently lacking.

Conclusion

This in vitro study showed that nebulizing budesonide, ipratropium bromide and salbutamol using a jet nebulizer through a humidified and heated (37°C) Optiflow™ nasal cannula system with a flow of 6L/min, does not result in clinical relevant deposition of these drugs at the nasal interface. Therefore, routine use of that specific set-up in neonatal units should not be recommended. However, in vitro studies miss several important patient factors, underscoring the need for more anatomically accurate models. Validated deposition models using the airway geometry of children of different ages do not exist to date. Therefore, well-designed studies in neonatal patients are necessary to determine how nebulizing conditions can be optimized in order to result in a therapeutic amount of drugs delivered through an Optiflow™ nasal cannula system, enabling delivery of oxygen and medication simultaneously without patient manipulation.

Conflicts of interest

The authors have no conflicts of interest to declare.

REFERENCES

1. Mazela J, Polin RA. Aerosol delivery to ventilated newborn infants : historical challenges and new directions. *Eur J Pediatr*. 2011;170:433–444.
2. Amirav I, Borojeni AAT, Halamish A, Newhouse MT, Golshahi L. Nasal versus oral aerosol delivery to the lungs in infants and toddlers. *Pediatr Pulmonol* 2014;50:276–283.
3. Coates AL, Ho SL. State of the Art Drug Administration by Jet Nebulization. *Pediatr Pulmonol* 1998;423:412–423.
4. Janssens HM, Tiddens HAWM. Aerosol therapy : The special needs of young children. *Pediatr Respir Rev*. 2006;7:83–85.
5. Valencia-Ramos J, Miras A, Cilla A, Ochoa C, Arnaez J. Incorporating a nebulizer system into high-flow nasal cannula improves comfort in infants with bronchiolitis. *Respir Care* 2018;63:886–893.
6. Morgan SE, Mosakowski S, Solano P, Hall JB, Tung A. High-flow nasal cannula and aerosolized β agonists for rescue therapy in children with bronchiolitis: a case series. *Respir Care* 2015;60:161–165.
7. Bennett G, Joyce M, Sweeney L, Macloughlin R. In vitro determination of the main effects in the design of high-flow nasal therapy systems with respect to aerosol performance. *Pulm Ther* 2018;4:73–86.
8. Réminiac F, Vecellio L, Heuzé-Vourc'h N, Petitcollin A, Respaud R, Cabrera M, et al. Aerosol therapy in adults receiving high flow nasal cannula oxygen therapy. *J Aerosol Med Pulm Drug Deliv* 2016;29:134–141.
9. Ari A, Harwood R, Sheard M, Fink JB. In vitro comparison of heliox and oxygen in aerosol delivery using pediatric high flow nasal cannula. *Pediatr Pulmonol* 2011;46:795–801.
10. Bhashyam AR, Wolf MT, Marcinkowski AL, Saville A, Thomas K, Carcillo JA, et al. Aerosol delivery through nasal cannulas: an in vitro study. *J Aerosol Med Pulm Drug Deliv* 2008;21:181–188.
11. Perry SA, Kesser KC, Geller DE, Selhorst DM, Rendle JK, Hertzog JH. Influences of cannula size and flow rate on aerosol drug delivery through the vapotherm humidified high-flow nasal cannula system. *Pediatr Crit Care Med* 2013;14:e250–e256.
12. Dailey PA, Harwood R, Walsh K, Fink JB, Thayer T, Gagnon G, Ari A. Aerosol delivery through adult high flow nasal cannula with heliox and oxygen. *Respir. Care* 2017;62:1186–1192.
13. Dugernier J, Hesse M, Jumetz T, Roeseler E, Depoortere V, Michotte JB, et al. Aerosol delivery with two nebulizers through high-flow nasal cannula : a randomized cross-over single-photon emission computed tomography study. *J Aerosol Med Pulm Drug Deliv* 2017;30:349–358.
14. Rubin BK, Fink JB. Aerosol therapy for children. *Respir Care Clin North Am* 2001;7:175–213.
15. Zhou Y, Ahuja A, Irvin CM, Kracko D, McDonald JD, Cheng YS. Evaluation of nebulizer performance under various humidity conditions. *J Aerosol Med* 2005; 18: 283–293.
16. O'Callaghan C, Barry PW. Asthma drug delivery devices for children. *BMJ* 2000;320:664.
17. O'Riordan TG. Formulations and nebulizer performance. *Respir Care* 2002; 47: 1305–1312.
18. Herregodts J, Van Vooren S, Deschuyteneer E, Dhaese SAM, Stove V. Measuring antibiotics in exhaled air in critically ill, non-ventilated patients : A feasibility and proof of concept study. *J Crit Care* 2019;51:46–50.
19. Calabrese C, Annunziata A, Marinello DF, Allocca V, Imitazione P, Cauteruccio R, et al. Aerosol delivery through high-flow nasal therapy: Technical issues and clinical benefits. *Front Med*. 2023 Jan 9: doi:10.3389/fmed.2022.1098427.
20. Felix FS, Silva LCC, Angnes L, Matos JR. Thermal behavior study and decomposition kinetics of salbutamol under isothermal and non-isothermal conditions. *J Therm Anal Calorim* 2009;95:877–880.
21. Kasawar GB, Farooqui M. Development and validation of a stability indicating RP-HPLC method for the simultaneous determination of related substances of albuterol sulfate and ipratropium bromide in nasal solution. *J Pharm Biomed Anal* 2010;52:19–29.
22. Naikwade SR, Bajaj AN. Development of a validated specific HPLC method for budesonide and characterization of its alkali degradation product. *Can J Anal Sci Spectrosc* 2008;53:114–122.
23. Li J, Tu M, Yang L, Jing G, Fink J, Burtin C et al. Worldwide clinical practice of high-flow nasal cannula and concomitant aerosol therapy in the adult ICU setting. *Respir Care* 2021; 66: 1416–1424.
24. Bränlich J, Wirtz H. Oral versus nasal high-flow bronchodilator inhalation in chronic obstructive pulmonary disease. *J Aerosol Med Pulm Drug Deliv* 2018; 31: 248–254.
25. Bhutani VK, Sivieri EM. Pulmonary function and graphics. In: Goldsmith JP, Karotkin EH, editors. *Assisted ventilation of the neonate*. Philadelphia: Saunders; 2003. p.293–309.



How to clean and care for baby's skin

The power of Pampers® wipes

Nothing is as plump and perfect as a baby's skin, but, not all is as perfect as it seems. From the moment a baby is born, this soft and squishy barrier is hard at work, protecting them from infection, irritants and much more.^{1,2} All whilst still being delicate and vulnerable!

Did you know that at birth, the stratum corneum is up to 30% thinner than adult skin? And that baby's skin continues to develop even beyond the first 3 years of life!^{3,4,5,6}

That's not all; for roughly the first two and half years of their life, babies' bottoms are covered 24 hours a day by a diaper, where the skin is exposed to humidity and irritants like pee and poo... **This is why it's up to all of us to protect babies' delicate skin from day one!**



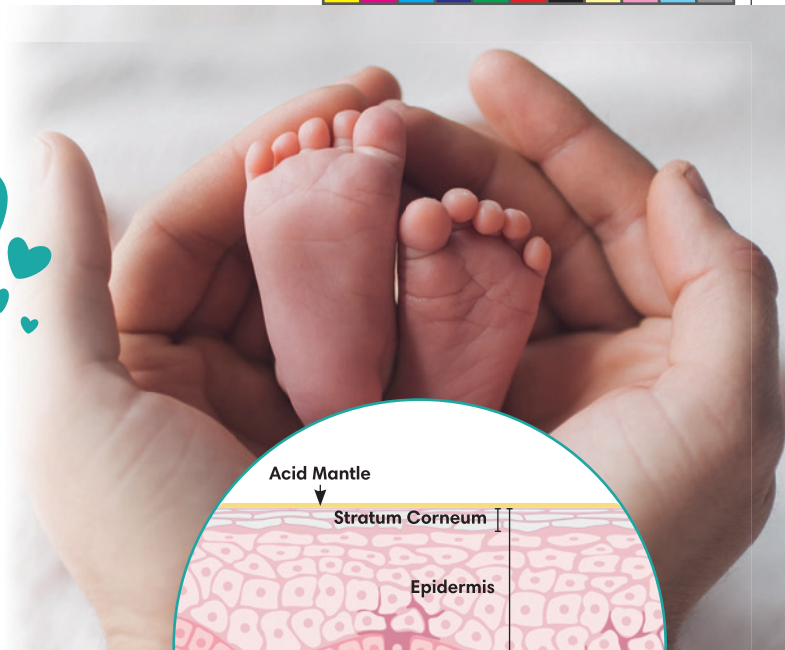

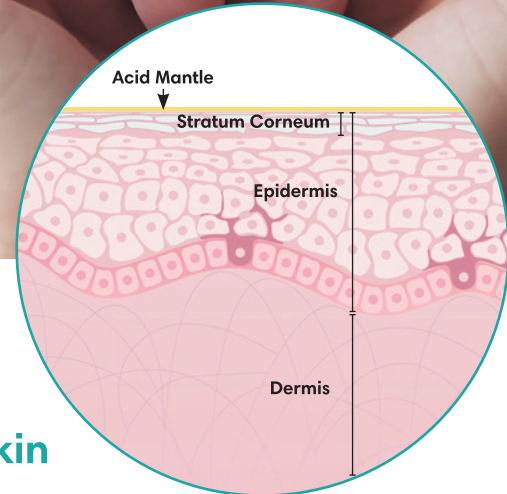

Understanding pH Balance for Healthy Baby Skin

Balanced skin pH (between 4-6)

- Healthy baby skin surface is naturally acidic
- During the first days of life, baby's skin develops a protective layer - an acid mantle - which helps healthy development of stratum corneum and protects against infection⁷

Elevated skin pH (above 6.0)

- Increases the activity of fecal enzymes that break down the skin barrier
- Damages the stratum corneum barrier, changes the microbial flora and increases the risk of infection⁸



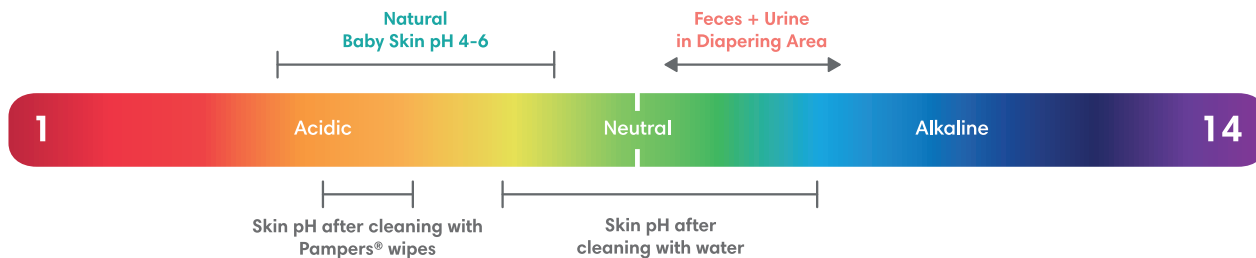

Why water and cotton might not be enough?

Cleaning method is important in helping to restore natural skin pH

Pampers® baby wipes are made of a soft, cloth-like substrate, with a **unique blend of fibre shapes and sizes** which keep them **absorbent, and flexible to pick up mess from every crease and curve** of the skin while staying gentle. Intentionally designed wipe lotion - such as Pampers® baby wipes - has a number of ingredients that help to **clean skin, and help restore healthy skin pH**.^{9,12} While water is a foundational component of baby wipes, water alone is not optimal to support baby's skin.

Ingredients in Pampers® Wipes

- pH** **pH Buffering System**
Helps restore natural skin pH
- Emulsifiers**
Efficiently remove urine and stool
- Conditioners**
Help restore skin appearance and improves feel
- Preservatives**
Inhibit the growth of germs

Include citric acid based buffering system that helps restore skin's natural acidic pH and help inactivate fecal enzymes

Contain water and emulsifiers to remove both water-soluble and oily mess

Soft with conditioners to gently glide across skin

Inclusion of a mild preservative to help prevent the growth of germs

Water has a poor pH-buffering power and neutral pH. It cannot restore skin's natural pH and decrease fecal enzyme activity^{3,9,10}

Poor cleaner, especially of oily substance found in stool and on skin^{3,9,11}

Washing with water alone can have a drying effect on infant skin^{3,10}

Cannot stop germs from growing

Pampers® Wipes - everyday safe and high performing products

Over the past decades at Pampers®, we have been innovating to provide everyday safe & high performing products that can be used confidently.

We not only intentionally design products to protect your little ones skin, all of Pampers® baby wipes and their ingredients undergo rigorous testing to ensure they are safe, effective and gentle for babies' delicate skin. Every product we make must live up to the most demanding standards of all - yours.

Gentle Skin Protection

Helps restore natural skin pH, made with 99% water



Dermatologically tested



100% Plant-Based Fibres and 10% Premium Cotton



Suitable from Day One



Recommended by SHA dermatologists



Tested for impurities

What is NOT in Pampers® Harmonie Aqua

- ✗ Parabens
- ✗ Dye
- ✗ Ethanol/Rubbing Alcohol
- ✗ Natural Rubber Latex
- ✗ Methylisothiazolinone
- ✗ Sulfates
- ✗ Fragrances
- ✗ Phenoxyethanol



We are accelerating our journey towards plastic free wipes

Our Harmonie wipes

are now fully plastic-free

And we will not stop there!

Progressing towards

70% recycled plastic from industrial residues in our lids and outer bags

We remain committed to

correct disposal

With clear "Do not flush logo" across our portfolio, and SUP logo on plastic SKU, in compliance with the EU regulation

Why do we believe biodegradability for wipes can be misleading?

Regardless of their composition...

A used wipe is typically wrapped inside a used diaper and then disposed of in normal household waste, which is usually incinerated or landfilled where biodegradability makes no sense



Many authorities don't accept human waste in the organic bin in Europe

Baby wipes are used to clean baby's bottom, meaning that they contain human waste (pee and poo), and therefore pathogens, creating a biohazard in home composting



Biodegradability claims can be perceived as a 'license to litter' plastic into the environment for consumers¹³

1 Zimmerer, R.E., Lawsom, K.D., and Calvert, C.J. The effects of wearing diapers on skin. *Pediatric Dermatology*, 1986; 3: 95-101. 2 Thanopolou (2016), Update On Newborn Skincare, presentation at ESPD Symposium (Paris 2016). 3 Telofski, L., Morello AP, M+D50:061ack Correa C et al. The infant skin barrier: can we preserve, protect and enhance the barrier? *Dermatol Res and Pract.* 4 Stamatos GN, Nikolovski J, Luedtke MA, et al. Infant skin microstructure assessed in vivo differs from adult skin in organization and at the cellular level. *Pediatr Dermatol* 2010;27:125-131. 5 Oranges T, Dini V, Romanelli M. 16 Skin Physiology of the Neonate and Infant: Clinical Implications. *Adv Wound Care (New Rochelle)*. 2015 Oct 1; 4(10): 587-595. 6 Darmstadt GL, Dinulos JG. Neonatal skin care. *Pediatr Clin North Am.* 2000;47(4):757-782. 7 Stamatos GN, Nikolovski J, Luedtke MA, et al. Infant skin microstructure assessed in vivo differs from adult skin in organization and at the cellular level. *Pediatr Dermatol* 2010;27:125-131. 8 Gustin J, Bohman L, Ogle J, Choudhary T, Li L, Fadayel G, Mitchell M, Narendran V, Visscher MO, Carr AN. Use of an emollient-containing diaper and pH-buffered wipe regimen restores skin pH and reduces residual enzymatic activity. *Pediatric Dermatology*. 2020. 37(4):626-631. 9 Lambers H, Piessens S, Bloem A, Prook H, Finkel P. Natural skin surface pH is on average below 5, which is beneficial for its resident flora. *International Journal of Cosmetic Science*. 2006; 28:359-370. 10 Blume-Peytavi U, Cork MJ, Faergemann J, Szczepa J, Vanaclocha F, Gelmetti C. Bathing and cleansing in newborns from day 1 to first year of life: recommendations from a European round table meeting. *Journal of the European Academy of Dermatology and Venereology*. 2009;23(7):751-759. 11 C. Gelmetti, "Skin cleansing in children". *Journal of the European Academy of Dermatology and Venereology*, vol. 15, supplement 1, pp. 12-15, 2001. 12 Adam, R, et al. *Pediatric Dermatology* 2009; 26(5): 506-13. 13 Biodegradable plastics have a tendency to be littered more often as shown in the UNEP report *Biodegradable plastics and marine litter: misconceptions, concerns, and impacts on marine environments* (2015), p. 29 and Brook Lyndhurst for Zero Waste Scotland, *Rapid evidence assessment of littering behaviour and anti-litter policies* (2012), p. 6 and 22.

Caudal regression syndrome: 2 Case reports and literature review

Magalie Heylen^{a,c}, Katrien Jansen^{b,c}

^a Faculty of Medicine, KU Leuven, Belgium

^b Department of Development and Regeneration, KU Leuven, Belgium

^c University Hospitals Leuven, Department of Pediatrics, Leuven, Belgium

magalie.heylen@student.kuleuven.be

Keywords

Caudal regression syndrome ; caudal dysplasia syndrome ; caudal agenesis ; sacral agenesis ; sacral dysgenesis ; sacral regression ; nervous system malformations ; spine ; sacrum ; congenital ; anorectal malformation ; imperforated anus ; musculoskeletal ; VACTERL ; vertebral defects ; renal agenesis ; vesico-ureteral reflux ; neurogenic bladder ; neurogenic bowel

Abstract

Caudal regression syndrome (CRS) is a rare congenital disorder in which there is abnormal fetal development of the caudal partition of the spine. CRS has a broad clinical spectrum with variable anomalies of the lumbosacral spine, lower limbs, anorectal complex and genitourinary tract. Patients present with a variety of symptoms or features. We report two clinical cases, describing the clinical manifestations and diagnosis of these patients. We discuss the importance of screening for additional anomalies, early intervention and multidisciplinary follow-up.

Introduction

Caudal regression syndrome (CRS) is a rare congenital disorder in which there is an abnormal fetal development of the caudal partition of the spine. CRS encompasses a broad clinical spectrum with variable anomalies of the lumbosacral spine, lower limbs, anorectal complex, and genitourinary tract (1).

We present two clinical cases describing the clinical manifestations and diagnosis of these patients. We discuss the importance of screening for additional anomalies, early intervention, and multidisciplinary follow-up.

Case report 1

A 6-month-old girl was referred to the pediatric neurological department for evaluation of constipation associated with a sacral dimple. Since the introduction of solid foods, she had difficulty passing stools with a frequency of 2 to 3 bowel movements per week. Frequent enemas and laxatives were necessary. Sometimes even manual evacuation was required.

She was born at term but small for gestational age. Her birth length was 45 cm (-2.1 SD) and birth weight was 2660g (-1.6 SD). However, her head circumference was within the normal range. The pregnancy was complicated by gestational hypertension, which was treated with labetalol. There were no other chronic maternal conditions, infections, or drug use reported during pregnancy. In particular, the mother did not suffer from diabetes. Prenatal ultrasound showed no anomalies.

On clinical examination she presented with a sacral dimple and an abnormal intergluteal cleft, with the anus positioned more ventrally. The lower limbs appeared shorter compared to the rest of the body. She had no motor or sensory deficits and normal lower limb reflexes. She achieved expected motor and cognitive milestones. Additional imaging revealed sacral and coccygeal dysgenesis, a dysplastic lumbar vertebra with a neural cleft and a hemivertebra at Th9. These anomalies contributed to the development of a secondary S-shaped thoracolumbar scoliosis. In addition, partial fusion was observed between the right 6th and 7th ribs and the left 2nd and 3rd ribs (Fig. 1a). Magnetic resonance imaging also showed a tethered cord, tight filum terminale

and a dilated ventriculus terminalis (Fig. 1b). Ultrasound and voiding cystourethrogram examinations revealed a crossed fused renal ectopia with hydronephrosis, a small overactive bladder, and a Mullerian duct anomaly, with agenesis of the right adnex and suspicion of a unicornuate uterus (Fig. 1c).

She is currently 18 months old and requires frequent enemas, laxatives and manual evacuation of stools. She receives a low dose of anticholinergic drugs and prophylactic antibiotics for her neurogenic bladder dysfunction and vesicoureteral reflux. She had one urinary tract infection (UTI) before being diagnosed and treated.

Case report 2

A newborn with CRS was referred to our institution at 14 days of age for further diagnosis and management. He was born with an imperforate anus and immediately underwent colostomy. X-ray examination showed sacral agenesis. On day 12 he had hydronephrosis and experienced suboptimal bladder emptying, which necessitated a bladder catheterization. Other clinical features included a sacral Mongolian spot, bilateral rocker bottom feet, moderately limited hip extension, and hypotrophy of the lower legs, particularly on the left side. Lower limb and anocutaneous reflexes were weak, while plantar reflexes were absent. Sensation appeared normal, although objective testing is not feasible in a newborn at two weeks of age. He was born at term to a non-diabetic mother.

Further magnetic resonance imaging revealed a sacral agenesis without no other vertebral anomalies. The conus medullaris ended bluntly with a normal position at the L1 vertebral level. Abdominal ultrasound showed a left renal agenesis with hypertrophy of the right kidney. A micturating cystourethrogram showed a small bladder and urinary dribbling. The bladder neck was open, and the urethra was dilated due to a hypercontractile external sphincter. This sphincter dyssynergia required early catheterization. He had a febrile UTI at the age of 10 days after cystography, which was treated with therapeutic antibiotics. Prophylactic antibiotics were started after this UTI. Intermittent catheterization and oxybutynin were instituted to treat the overactive neurogenic bladder with hydronephrosis.

Figure 1: (A) RX full spine; (B) MRI showing tethered cord, tight filum terminale, dilated ventriculus terminalis; (C) Voiding cystourethrogram showing a small oval shaped bladder, dilated ureter, and overflow of contrast in Mullerian duct.

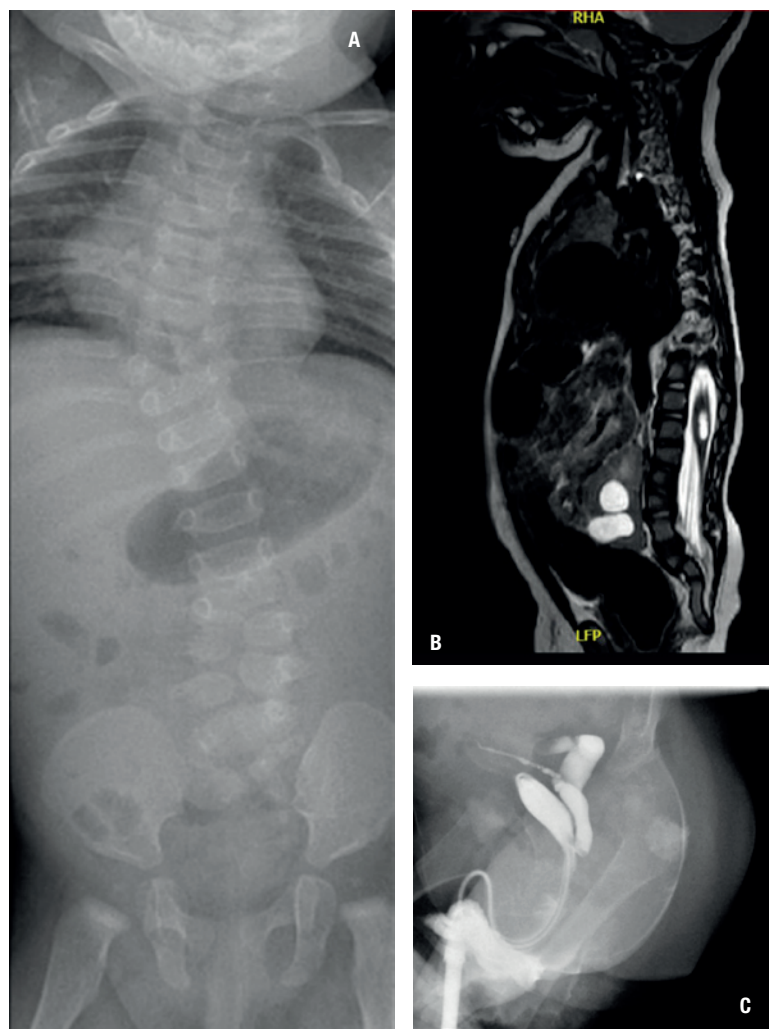

Figure 2: Sacral agenesis.



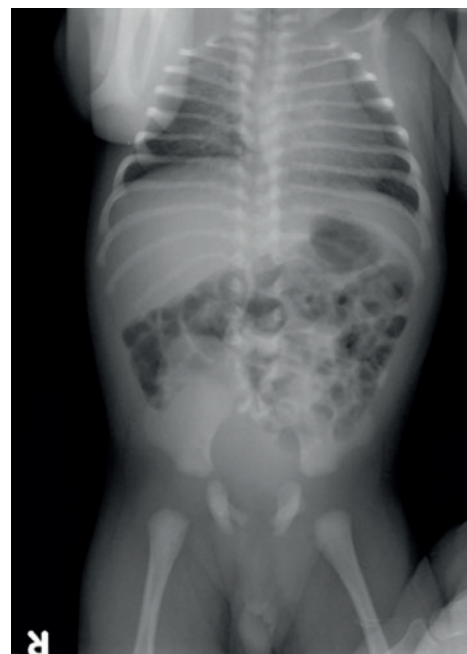

the severity of the original damage, the final degree of vertebral aplasia will range from absence of the coccyx to aplasia of all coccygeal, sacral, lumbar, and lower thoracic vertebrae (2,5,6).

The exact cause of the insult is unclear but maternal diabetes is the most associated environmental factor (3). The prevalence of CRS is reported to be 200 times higher in diabetic pregnancies (7,8). Most cases are sporadic but Currarino syndrome, a dominantly inherited sacral agenesis, is often associated with mutations within the HLXB9 gene (9,10). Other associated factors include teratogens, such as retinoic acid, and vascular anomalies that alter blood flow (3,11).

Clinical manifestations

Patients with CRS present with a broad range of symptoms or features. This is illustrated in Tables 1 and 2 by the presenting features of CRS patients found in the literature. Classic external features consist of shortened intergluteal cleft, small gluteal masses, flattened buttocks, bilateral buttock dimples, narrow hips, distal leg atrophy, and talipes deformities, with or without proximal joint deformities and contractures (3). Other orthopedic anomalies include caudal vertebral agenesis (usually sacrococcygeal), vertebral dysplasia or agenesis, hip dysplasia, popliteal webbing, frog leg position and in extreme cases, sirenomelia (3).

Although the neurological manifestations include both motor and sensory deficits, motor impairment is usually predominant with relative sparing of the sensory function (2). Patients with CRS present with a broad spectrum of disability, ranging from individuals who can walk to complete limb hypotrophy. Several reports show that the motor level corresponds well with the level of the vertebral defect (3,6). High sacral defects correlate with more severe motor deficits and short conuses that are blunted, club or wedge shaped and have lost their usual taper, as if the caudal portion is missing (3,12). Low sacral malformations are associated with conuses that are extremely elongated to well below L1 and are variously tethered by thick filums or distended by large terminal hydromyelia (3). Neurological symptoms may be progressive in case of an associated tethered cord (6).

The incidence of genitourinary anomalies is reported to be approximately 72% (13). The most common anomalies include neurogenic bladder, renal dysplasia or agenesis and impaired renal function. Hydronephrosis, dysplasia or agenesis of other parts of the genitourinary system and renal ectopia have also been described (13,14). Urinary incontinence

A laparoscopic pull through procedure was performed at 4 months of age with colostomy removal 6 months later. He is currently 10 years old and has regular follow-up visits in the departments of pediatric neurology, gastroenterology, nephrology, urology and orthopedics. He walks with orthoses. He performs regular enemas to establish fecal continence. He has continued intermittent catheterization, had multiple intravesical Botox injections, a detrusorectomy and a bladder augmentation without achieving full urinary continence. He has a normal renal function.

Discussion

CRS is also known as caudal dysplasia syndrome, caudal agenesis, sacral agenesis, sacral dysgenesis or regression. Duhamel was the first to use the term CRS to describe this entity in 1961(1). The incidence is estimated to be 1-5/100.000 live births (2).

Pathoembryogenesis and Etiology

CRS is caused by a developmental failure in the secondary neurulation during the early stages of gestation. Secondary neurulation comprises further neural development of the caudal cell mass occurring distal to the caudal neuropore after completion of primary neurulation. The caudal cell mass gives rise to the caudal spinal cord distal to S2 (conus medullaris), the filum terminale and the distal nerve roots by canalization and retrogressive differentiation in the fifth week of gestation. Besides the formation of the caudal spinal cord, the caudal cell mass is also involved in the formation of the sacrum and the development of the primitive cloaca into the genitourinary tract and anorectal organs (3,4).

If also part of the true notochord fails to develop, both the primary and secondary neurulation processes are affected (5). Depending on

Table 1: Presenting features of patients with caudal regression syndrome published in the last five years. (NR: Not reported, M: male, F: Female).

Cases	Age at diagnosis	Sex	Main presenting feature(s)	Spinal anomalies	Other anomalies present?
Ferreira et al., 2021	Newborn	F	Prenatal suspicion of spina bifida occulta: meningocele with lowered medullary cone. Neonatal diagnosis Currarino syndrome with recto-sacral mass	Partial sacral agenesis, anterior myelomeningocele, spinal cord tethering, cone in L4	Gastro-intestinal
Soltani et al., 2018	Newborn	M	Paraplegia, atrophic legs, and flexion contracture both knees	Vertebral column ending to dysplastic L2 vertebra. Club shape conus T12 level.	Limb, genitourinary
Mehdi et al., 2021	Newborn	M	Widely spaced nipples, slanting eyes, low set ears, underdeveloped genitals and lower limbs. Curved spine with thoracolumbar dimple and hair growth.	Total sacral and partial lumbar agenesis. Not further reported.	Limb, genitourinary, cardiac
Bevanda et al., 2020	Newborn	M	Anus atresia and rectovesical fistula	Sacral agenesis below S2, Cone ending T11-12 level.	Limb, genitourinary, gastro-intestinal, cardiac
Ponde et al., 2021	3 days	M	Anorectal malformation	Sacral agenesis below S3. Not further reported.	NR
	14 months	M	Congenital talipes equinovarus deformity	Total sacral agenesis. Not further reported.	Limb, other not reported
Mwamanenge et al., 2023	2 months (born 30 weeks gestation)	M	Respiratory distress syndrome due to transposition of great arteries with large VSD, bilateral hip and knee flexion contracture, dimples femoral trochanter area, short neck, low-set ears, undescended testes and microphallus	Complete agenesis lumbar, sacral and coccygeal spine. Not further reported.	Limb, genitourinary, gastro-intestinal, cardiac
Khandelwal et al., 2020	2 months	NR	Bilateral talipes equinovarus	Complete sacral agenesis. Wedge-shaped cone ending T12 level.	Limb, genitourinary
Dayasiri et al., 2020	2 months	M	Narrow pelvis, dimpled buttocks, bilateral knee flexion contractures, leg muscle atrophy, congenital talipes equinovarus, microphallus, displaced patulous anus, and constant leakage of urine and stools	Agenesis L5 and below. Thickened cone ending L1 level.	Limb, genitourinary, gastro-intestinal
Diallo et al., 2022	5 months	M	Chronic constipation	Agenesis L3 and below. Squared cone ending T11 level, with tapering ending L2 level. Syrinx T11-L1 (17 x 1 mm)	Limb, gastro-intestinal
Khanna et al., 2019	8 months	M	Anal imperforation and superior vesical fissure	Sacral agenesis, not further specified.	Genitourinary, gastro-intestinal
Karthiga et al., 2021	8 months	M	Reduced movement of lower limbs	Dysplastic L5 and S2 vertebra, Sacral agenesis S3-S5. Low lying conus with thickened filum terminale and tethered cord, dorsolumbar syringohydromelia.	Limb
Hage et al., 2020	13 months	F	Chronic urinary bladder infections	Sacral agenesis S3-5. Drumstick-shaped cone ending L1 level.	Limb, genitourinary
Ali Akhaddar, 2020	2 years	M	Walking disability and sphincter incontinence (hypoplastic and akinetic lower extremities)	Agenesis below T9. Abrupt termination cone at T6 level.	Limb
Kang et al., 2021	31 months	M	Chronic constipation	Agenesis distal sacrum. Club-shaped cone ending at T12/L1 level, thickened filum terminale.	Gastro-intestinal, genitourinary, hearing impairment
Graul et al., 2019	18 years	F	Scoliosis and back pain	Partial sacral agenesis below S2, only 4 lumbar vertebrae, cone ending at S1/S2 level	No
Shin et al., 2019	29 years	F	Pelvic mass identified during a routine gynecological examination, chronic constipation	Asymmetrical sacral agenesis below S2 level right, below S4 level left. Anterior sacral meningocele.	Genitourinary, gastro-intestinal
Rebelo et al., 2020	48 years	M	Chronic constipation after anal imperforation correction surgery	Right partial sacral agenesis. Not further reported.	Gastro-intestinal

Table 2: Radiographic features in prenatal diagnosis of caudal regression syndrome published in the last five years. (NR: Not reported, M: Male, F: Female).

Cases	Age at diagnosis	Sex	Radiographic features
Taylor et al., 2019	21 weeks gestation	NR	Complete sacrococcygeal agenesis, abnormalities lumbar vertebrae at L4-L5, atrophic lower limbs, mild bilateral talipes.
Mahmoud et al., 2023	24 weeks gestation	NR	Sacral agenesis and abrupt termination of lumbar spine at T12/L1 level. Spinal cord stops at the mid-thoracic level.
	29 weeks gestation	NR	Maligned spine with mild thoracic kyphosis, absent lumbar lordosis and absent sacral spine. The spinal canal appears wide and ends abruptly. Termination spinal cord just below level of fetal kidneys. Ventricular septal defect, and two vessels umbilical cord.
Zhang et al., 2019	26 weeks gestation	NR	Shorter spine, partial agenesis lumbar and sacrococcygeal vertebrae. Flexed lower limbs without movement, left-sided talipes varus, situs ambiguous with levocardia, complex congenital heart defect (heterotaxy syndrome).
Kylat & Bader, 2020	30 weeks gestation	F	Hypoplastic lower limbs with bilateral clubfoot, low vertebral and sacral anomalies, polyhydramnios.
Charach et Yagel, 2021	30 week gestation	NR	Polyhydramnios, horseshoe kidney, a missing lumbar and sacral vertebral column.

and/or constant dribbling are the most frequent urological symptoms among children aged four and older (85%) (6). Recurrent urinary tract infections are also common (74%), sometimes leading to end-stage renal disease (6).

Gastrointestinal anomalies include imperforate anus, anorectal atresia, fistulas, esophageal or duodenal atresia, bowel incontinence, or obstipation, with a reported overall incidence of approximately 42% (13). CRS occurs in approximately 13 to 54% of patients with imperforate anus, necessitating a thorough assessment of neonates with imperforate anus (6).

In 24% of patients, CRS may be associated with pulmonary hypoplasia or dysplasia and congenital cardiovascular anomalies, such as patent ductus arteriosus, ventricular septal defect, atrial septal defect, vascular anomalies of the pulmonary artery and aorta and its branches (13).

Because multiple systems are often involved, CRS may be a component of complex syndromes, including VACTERL (vertebral anomaly, anal atresia, cardiac anomaly, tracheoesophageal fistula, renal anomaly, limb anomaly), OEIS (omphalocele, cloacal exstrophy, imperforate anus, spinal defects), and Currarino triad (caudal agenesis, presacral mass, anorectal anomalies) (2).

Diagnostic workup

Prenatal ultrasound is a sensitive tool for the diagnosis of major defects. Diagnostic features are most commonly a sudden interruption of the spine due to the absence of vertebrae, disproportionately smaller lower extremities, and a froglike position of the lower limbs. Transvaginal ultrasound has proven to be an effective tool for earlier prenatal detection of CRS (15). In the first trimester CRS can be suspected by observing of a short crown-rump length or an increased nuchal translucency measurement (15,16). Prenatal magnetic resonance imaging is valuable to assess the degree of vertebral body dysgenesis and genitourinary, gastrointestinal, and musculoskeletal anomalies.

As in our patients CRS is often diagnosed postnatally in cases with more subtle clinical signs at presentation. Postnatal investigations were performed in the first case because of obstipation with a sacral dimple and, in the second case because of an imperforate anus with a neurogenic bladder.

Postnatal evaluation for CRS should include plain abdominal radiographs and ultrasound of the spine and kidneys. MRI of the spinal cord is indicated in all cases with signs of spinal dysraphism or CRS, such as vertebral or midline cutaneous abnormalities, imperforate anus, neurogenic bladder or other urogenital anomalies (6). In the presence of urinary tract abnormalities, a thorough urological evaluation is recommended to prevent irreversible renal damage secondary to urinary incontinence and urinary tract infections. A voiding cystourethrogram is needed to rule out vesicoureteral reflux.

A classification system described by Pang et al. depends on the amount of remaining sacrum and the articulation between the pelvis and the spine (3). Notably, the motor level closely aligns with the level of the vertebral defect (3,6). This structured framework serves as a valuable tool for consistent documentation, outcome prediction and effective treatment planning. Pang's classification divides CRS into five types (3). It identifies the complete absence of the sacrum with or without lumbar vertebrae agenesis as type I and II respectively. Type I and II are further divided into type Wide (W) and Narrow (N) based on the position of the ilia. In type W the ilia articulate with the lateral sides of the lowest vertebrae, whereas in type N the caudal endplate of the lowest vertebrae is resting above the articulate or fused ilia. In type III, S1 is present but the lower sacral segments are missing to varying degrees. Type IV consists of various forms of hemisacrum. Type V includes total to subtotal coccygeal agenesis (2,3).

Treatment and Prognosis

Prognosis depends on the severity of spinal involvement and associated malformations. If vital systems are unaffected, infants with CRS are expected to survive and they usually have a normal mental function (6,17). Although patients with CRS patients face many challenges, most have a good quality of life (14). Most children are ambulatory (18). Early diagnosis and supportive management of the associated anomalies are very important to prevent further consequences. For example, neurogenic bladder was present in both our cases. Early intervention with catheterization or anticholinergic drugs to prevent renal damage is warranted. These cases corroborate the importance of a multidisciplinary approach and long-term follow-up.

Conclusion

Caudal regression syndrome is a rare congenital disorder with a variable presentation. Various anomalies of the lumbosacral spine, nervous system, lower limbs, anorectal complex and genitourinary tract can be present. This entity should be considered when a child presents with anomalies of the sacrum, lower limbs or suffers from chronic constipation or neurogenic bladder. Early diagnosis and multidisciplinary follow-up may prevent further complications.

Conflicts of interest

The authors declare no conflict of interest.

REFERENCES

- Duhamel B. From the Mermaid to Anal Imperforation: The Syndrome of Caudal Regression. *Arch Dis Child.* 1961 Apr;36(186):152-5.
- Lee JY, Shim Y, Wang KC. Caudal Agenesis: Understanding the Base of the Wide Clinical Spectrum. *J Korean Neurosurg Soc.* 2021 May;64(3):380-385.

3. Pang D. Sacral agenesis and caudal spinal cord malformations. *Neurosurgery*. 1993 May;32(5):755-78; discussion 778-9.
4. Catala M. Overview of Secondary Neurulation. *J Korean Neurosurg Soc*. 2021 May;64(3):346-358.
5. Rossi A, Cama A, Piatelli G, Ravegnani M, Biancheri R, Tortori-Donati P. Spinal dysraphism: MR imaging rationale. *J Neuroradiol*. 2004 Jan;31(1):3-24.
6. Emami-Naeini P, Rahbar Z, Nejat F, Kajbafzadeh A, Khashab ME. Neurological Presentations, Imaging, and Associated Anomalies in 50 Patients With Sacral Agenesis. *Neurosurgery* 2010 10;67(4):894-900.
7. Reece EA, Hobbins JC. Diabetic embryopathy: pathogenesis, prenatal diagnosis and prevention. *Obstet Gynecol Surv*. 1986 Jun;41(6):325-35.
8. Versiani BR, Gilbert-Barness E, Giuliani LR, Peres LC, Pina-Neto JM. Caudal dysplasia sequence: severe phenotype presenting in offspring of patients with gestational and pregestational diabetes. *Clin Dysmorphol*. 2004 Jan;13(1):1-5.
9. Belloni E, Martucciello G, Verderio D, Ponti E, Seri M, Jasonni V, et al.. Involvement of the HLXB9 homeobox gene in Currarino syndrome. *Am J Hum Genet*. 2000 Jan;66(1):312-9.
10. Lynch SA, Wang Y, Strachan T, Burn J, Lindsay S. Autosomal dominant sacral agenesis: Currarino syndrome. *J Med Genet*. 2000 Aug;37(8):561-6.
11. Warner T, Scullen TA, Iwanaga J, Loukas M, Bui CJ, Dumont AS, et al.. Caudal Regression Syndrome-A Review Focusing on Genetic Associations. *World Neurosurg*. 2020 Jun;138:461-467.
12. Nievelstein RA, Valk J, Smit LM, Vermeij-Keers C. MR of the caudal regression syndrome: embryologic implications. *AJNR Am J Neuroradiol*. 1994 Jun;15(6):1021-9.
13. Qudsieh H, Aborajoo E, Daradkeh A. Caudal regression syndrome: Postnatal radiological diagnosis with literature review of 83 cases. *Radiol Case Rep*. 2022 Sep 29;17(12):4636-4641.
14. Hage D, Iwanaga J, Dumont AS, Tubbs RS. Caudal regression syndrome and a pelvic kidney: case report. *Anat Cell Biol*. 2020 Dec 31;53(4):509-511.
15. Baxi L, Warren W, Collins MH, Timor-Tritsch IE. Early detection of caudal regression syndrome with transvaginal scanning. *Obstet Gynecol*. 1990 Mar;75(3 Pt 2):486-9.
16. González-Quintero VH, Tolaymat L, Martin D, Romaguera RL, Rodríguez MM, Izquierdo LA. Sonographic diagnosis of caudal regression in the first trimester of pregnancy. *J Ultrasound Med*. 2002 Oct;21(10):1175-8.
17. Singh SK, Singh RD, Sharma A. Caudal regression syndrome--case report and review of literature. *Pediatr Surg Int*. 2005 Jul;21(7):578-81.
18. Caird MS, Hall JM, Bloom DA, Park JM, Farley FA. Outcome study of children, adolescents, and adults with sacral agenesis. *J Pediatr Orthop*. 2007;27(6):682-685.

Severe hypotonia and developmental delay due to an *EBF3* pathogenic variant. Clinical implications of a molecular defect and narrative review.

Caroline Van Kerkhoven^{a,b}, Luty Mumba^c, Julie Harvengt^d, Jean-Paul Misson^{a,e}

^a University of Liège, Faculty of Medicine, Liège, Belgium

^b CHU de Liège, Department of Pediatrics, Liège, Belgium

^c Vivalia, Hôpital D'Arlon, Department of Pediatrics and Department of Travel Medicine, Arlon, Belgium

^d CHU de Liège, Department of Human Genetics, Liège, Belgium

^e Vivalia, Hôpital de Libramont, Department of Neuropediatrics, Libramont, Belgium

cvankerkhoven@student.uliege.be

Keywords

Hypotonia ; Ataxia ; Developmental delay ; HADDs ; *EBF3* gene ; Rare diseases ; Child.

Abstract

Hypotonia Ataxia and Delayed Development Syndrome (HADDs) is a neurodevelopmental syndrome due to missense pathogenic variants of the *EBF3* gene, located on chromosome 10q26.3. In most cases, these variants appear de novo and the transmission is autosomal dominant. HADDs would affect about 200 people worldwide and is characterized by a high clinical variability in the expression of these different symptoms : severe hypotonia, failure to thrive, psychomotor delay, digestive and feeding disorders, vesicoureteral anomalies, strabismus, and moderate facial dysmorphism. Although our knowledge is still limited, the significance of these symptoms seems to depend upon the *EBF3* expression during embryogenesis. Animal studies suggest that *EBF3* plays a critical role in neuronal migration and differentiation and interacts with *CDKN1A*, *NeuroD*, and *ARX* regulation pathways. With respect to diaphragmatic and vesicoureteral dysfunction and hypotonia, *EBF3* appears to be involved in myocyte calcium metabolism. In addition, *EBF3* has recently been identified as a novel tumor suppressor gene in some cancers. Further research on the *EBF3* gene and the associated pathological pathways is needed to improve our understanding of HADDs and to provide appropriate care for such rare diseases.

Introduction

Worldwide, several million children are born each year with neurological disturbances or with congenital neurodevelopmental disorders. Historically, their diagnosis relied on clinicians' ability to recognize and associate clinical signs and compare them with previously reported cases in the literature. The development of genetic techniques has made it possible to associate certain clinical signs based on the detection of chromosomal aberrations, and more recently, through the detection of pathogenic variants at the molecular level, thus becoming diagnostic markers. Over the last two decades, advances in molecular biology have focused on studying the disorders associated with these pathogenic variants. The intention has been to study their consequences in order to understand the biochemical mechanisms behind the expression of specific clinical and biological signs specific to these syndromes.

The case we report concerns a child with a significant developmental delay and clinical signs indicative of a rare syndrome : Hypotonia Ataxia Delayed Development Syndrome (HADDs). The discovery of a pathogenic variant in molecular biology allowed us to define the diagnostic marker. Beyond the identification of this anomaly and the gene whose expression is disturbed by it, it is interesting to analyze the neurobiological disturbances susceptible to explain the different symptoms.

Case report

A Caucasian girl was born by cesarean section at 36 weeks to non-consanguineous parents with no significant medical history. Her birth weight was 2.605 kg. She was born with mild respiratory distress requiring short-term non-invasive respiratory support, followed by a few hours of monitoring in the neonatal intensive care unit (NICU). The Guthrie test was negative.

Since her birth, she has been described by her parents as a rather quiet child, not very mobile and lacking energy. Not very reactive, she does not smile or cry vigorously. In spite of a very intense psychomotor rehabilitation

program, her evolution remained very slow. She was able to develop eye contact and visual exchange with smiling. Archaic and osteotendinous reflexes were present, and no acute neurological events, such as seizures, were described. Her evolution was characterized by severe hypotonia, slow weight gain and significant failure to thrive (Figure 1), pathological gastroesophageal reflux and severe feeding difficulties leading to dehydration episodes requiring hospitalization, and chronic constipation resistant to conventional treatments. No swallowing problems were reported. She was initially fed through a nasogastric tube. However, this method was quickly proved to be insufficient and justified gastrostomy placement at 18 months

Figure 1: Weight curve showing an important slow weight gain and a significant failure to thrive < P3. She was initially fed by nasogastric tube. This method quickly proved to be insufficient and justified the gastrostomy placement at the age of 18 months.

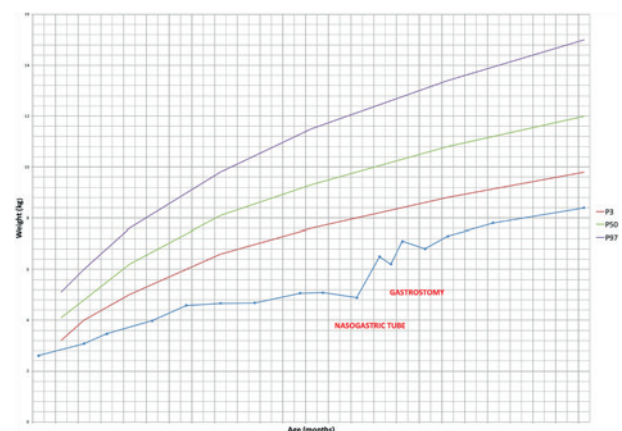

Figure 2: Brain MRI shows a discrete alteration of the cerebral gyration made of deeper sulci in the frontal area.



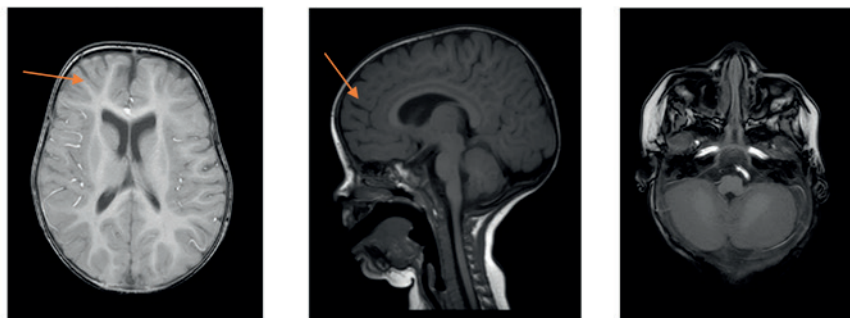

of age (Figure 1). She also had grade II left vesicoureteral reflux, which was responsible for recurrent urinary tract infections. Cardiac check-up was normal. A comprehensive workup was performed which allowed to rule out neuromuscular pathology, gastrointestinal pathology, malabsorption, endocrine or metabolic disorders. Her brain MRI showed a discrete alteration of the cerebral gyration consisting of deeper sulci in the frontal area (Figure 2). Routine genetic studies were also inconclusive, both for the molecular karyotype and for any other syndromic research.

Despite a multidisciplinary rehabilitation program, her follow-up was still characterized by severe hypotonia and psychomotor retardation. At the age of 20 months, she could turn around and sit up by herself for short periods of time. She couldn't walk, even with assistance, but could crawl only on short distances. She had eye contact and eye tracking but did not speak. She could make only a few cries and babbles. Eight months later, she begins to say a few words such as mom and dad. She can now stand without help and presents with ataxia; she can also take a few steps with a walker. Some dysmorphism was reported with a broad forehead and low implanted ears. She also presented with right convergent strabismus. Finally, a whole-body x-ray revealed scoliosis.

Ultimately, the association of the symptoms led to perform a whole exome sequencing. This revealed a de novo missense *EBF3* pathogenic variant c.626G>A (p.Arg209Gln).

Discussion

Hypotonia Ataxia Delayed Development Syndrome (HADDs) is characterized by the association of several major symptoms albeit of variable expression: severe hypotonia, ataxia, psychomotor delay, failure to thrive, digestive and feeding disorders, vesicoureteral anomalies, strabismus, and moderate facial dysmorphism. It was first described in Texas in 2016 (1). Specifically, HADDs is a neurodevelopmental syndrome caused by missense pathogenic variants of the *EBF3* gene located on chromosome 10q26.3.

Based on available information from the HADDs Foundation, *EBF3* pathogenic variants affect approximately 200 people worldwide. The incidence of *EBF3* pathogenic variants is estimated to be approximately 3 per 100 million people and affect both sexes equally (1). The *EBF3* gene is located on chromosome 10 at position 10q26.3. Each structural protein of *EBF3* is composed of a DNA binding domain (N-terminal), a transcript factor/Ig-like/plexin domain of unknown function, a helix-loop-helix domain (critical for homo- and hetero-formation), and a C-terminal transactivation domain (2-5). According to the literature, the most commonly described pathogenic variants are missense variants are the most frequently described (54% of cases). Duplications (18% of cases), nonsense mutations (15% of cases), frameshifts (8% of cases), and splice-site (5% of cases) have also been described. In most cases, these variants appear de novo and result in loss of gene function. Transmission is autosomal dominant. A literature review is provided in Table 1.

According to Gene Reviews, only 42 cases of HADDs from 39 unrelated families have been identified (6). Their phenotypes are extremely variable

because HADDs is characterized by a wide clinical variability with each symptom (Table 2). Moreover, no correlation could be established between the position of the affected amino acids and the clinical signs. Nevertheless, moderate facial dysmorphism, hypotonia, and ataxia were observed in 88.2%, 82.9%, and 81.5% of these patients respectively. Strabismus was described in 81% of the cases. Developmental delay was reported in 95.1% of the cases. This includes learning difficulties in reading and writing, as well as a speech delay, some children remain nonverbal. In addition, most of the time a pronunciation defect persists. Developmental delay also includes delayed motor development.

MRI abnormalities were found in only 35.3% of the patients. Genitourinary anomalies and digestive disorders are described in 34-51% of the cases. Failure to thrive and/or short stature affect approximately half of the patients. Additional clinical signs such as autistic features, behavioral disorders, epilepsy, high pain tolerance, or musculoskeletal anomalies, are described in only 24-41% of the cases. Finally, it is important to note that there is a significant phenotypic overlap between patients with an *EBF3* pathogenic variants and patients with larger microdeletions in the terminal portion of chromosome 10 (7, 8).

The pathophysiology of HADDs is summarized on Figure 3. *EBF3* interacts with several cofactors involved at different stages of brain development such as *CDKN1A*, *NeuroD* and *ARX* (2, 4, 9-13). It is involved in the Cajal-Retzius migration process, the regulation of the cell cycle within the ventricular zone and their migration to the cortex as well as the differentiation of some classes of neurons. This does not lead to spectacular malformations but to subtle disturbances of neuronal organization and intracortical relations (10). The ultimate consequence is an intellectual disability and a mental retardation (14, 15). As in the central nervous system, *EBF3* interacts at muscular level with a few factors and peptides, such as myoD protein, *ATP2a1*, and *SERCA1*. These proteins are essential to maintain a proper contractility of the sarcolemma and influence Ca²⁺ transport within the muscle fibers (16). The role of *EBF3* in urinary disorders remains unclear. It appears to influence similar molecular and cellular processes in sphincter contractility as they do in muscle tissue (4, 10, 11). It may involve dysregulation of several cofactors such as *ARX*, *HPSE2* and *LRIG2*, which are also involved in the Uro-Facial Syndrome (11). Disturbances in muscle contractility may also be hypothesized to explain intestinal dyskinesia and constipation. In addition, *EBF3* has recently been identified as a novel tumor suppressor gene in some cancers by inducing apoptosis (2, 4, 5). Notably, none of the HADDs cases reported to date have been associated with oncologic disease.

Figure 3: Pathophysiological mechanism of *EBF3* gene. The significance of the different symptoms of HADDs seem to rely upon the *EBF3* expression in different tissues during embryogenesis.

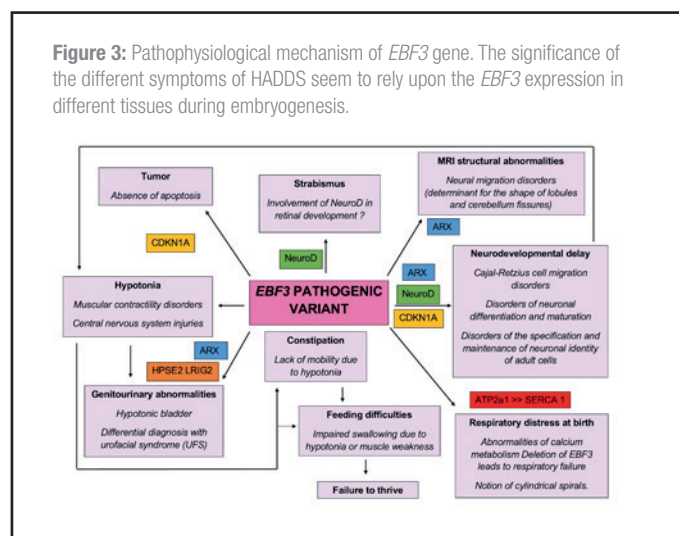

Table 1: Literature review (2-5, 7, 9-11, 13, 16-21). **Part 1:** EBF3 gene mutation and a maximum 4 non evaluated clinical features (included in table 2).

Ref Nr.	Individuals	Pathogenic variant	Growth	Developmental Delay	Hypotonia	Ataxia	Epilepsy	Dysmorphia	MRI	View	Genitourinary	Gastrointestinal	Others
2	Girl 9 years, 3 months	c.625C>T (p.Arg209Trp) Missense (inherited)	22kg (P3) 119 cm (<P3) HC 50 cm (P3)	Intellectual disability Motor delay Speech delay	-	+	+	+	Normal	Strabismus	-	-	-
2	Boy 3 years, 4 months	c.625C>T (p.Arg209Trp) Missense (inherited)	11 kg (<P3) 91 cm (<P3) HC 48.3 cm (<P3)	Intellectual disability Motor delay Speech delay	-	+	+	+	NE	Strabismus	-	-	-
2	Boy 5 years, 9 months	c.913C>T (p.Gln305*) Nonsense	21 kg (P50-75) 108 cm (P25) HC 51.3 cm (P25)	Intellectual disability Motor delay Speech delay Normal with increasing age	-	+	-	-	Normal	Strabismus	-	Igurnal hernia	2 nd and 3 rd toe syndactyly
2	Boy 16 years, 6 months	c.196A>G (p.Asn66Asp) Missense	45.8 kg (P3) 169 cm (P25-50) HC 57 cm (P25-50)	Intellectual disability Motor delay Speech delay Dysarthria	-	+	-	+	Vermis hypoplasia	Strabismus	-	Gastroesophageal reflux Esophagitis	Behavioral disorders
2	Boy 4 years, 6 months	c.1101-1G>T Splice site	25.67 kg (<P3) 110.5 cm (P7.5)	Intellectual disability Motor delay Speech delay	+	NE	-	NE	Normal	Strabismus	-	-	-
2	Girl 2 years, 7 months	c.530C>T (p.Pro177Leu) Missense	13.3 kg (P50) 90.2 cm (P50) HC 49.7 cm (P70)	Intellectual disability Motor delay Speech delay	+	+	-	+	Normal	Strabismus	-	-	-
2	Boy 23 months	c.422A>G (p.Tyr141Cys) Missense	10.6 kg (P10) HC 49.7 cm (P70)	Intellectual disability Motor delay Speech delay	+	-	-	-	Normal	Strabismus	-	-	Congenital heart disease
2	Girl 13 years	c.512G>A (p.Gly171Asp) Missense	42.2 kg (P25) NE	Intellectual disability Motor delay Speech delay	+	+	NE	+	Normal	NE	Neurogenic bladder Bilateral vesicoureteral reflux	Constipation Feeding difficulties	2 nd and 3 rd toe syndactyly Moderate scoliosis
2	Girl 25 years	c.907C>T (p.Arg303*) Nonsense	55 kg (P50) 167 cm (P50)	Intellectual disability Motor delay Speech delay	-	-	-	+	NE	Normal	-	-	-
2	Boy 3 years, 5 months	c.469_477dup (p.His157_158dup) 3bp duplication	12.4 kg (P3) 95 cm (P25) HC 51 cm (P40)	Intellectual disability Motor delay Speech delay	+	NE	-	+	Vermis hypoplasia, small cerebellar lobes	Strabismus	Recurrent urinary tract infection Phimosis	Constipation	-
9	Boy 7 years	c.488G>A (p.Arg163Gln) Missense	NE	Developmental delay Dysarthria	+	+	NE	+	Vermis hypoplasia, small cerebellar lobes	Strabismus	Micropenis Cryptorchidism	Gastroesophageal reflux	Decreased fetal movements
9	Girl 5 years	c.488G>A (p.Arg163Gln) Missense	NE	Developmental delay Dysarthria	+	+	NE	+	Vermis hypoplasia	Strabismus	-	Feeding difficulties	Decreased fetal movements High pain tolerance
9	Girl 3 years	c.488G>T (p.Arg163Lys) Missense	NE	Developmental delay Dysarthria	+	NE	NE	+	Normal	NE	-	Dysphagia	High pain tolerance Motor stereotypies
4	Boy 2 years, 6 months	c.191A>C (p.Lys64Thr) Missense	10.890 kg (P3) HC 47 cm (P10)	Sitting at 19 months Stands on its own, does not walk. No verbal, he understands his parents	+	+	-	+	NE	NE	Micropenis	-	High pain tolerance No social contact Pectus excavatum
4	Girl 24 years	c.244delG (p.Val82TrpfsX50) Frameshift	68.5 kg (P85) 149.5 cm (<P3) HC 56 cm (P75)	Sitting at 9 months Walking at 2 years Speaks normally, dysarthria	+	-	-	+	Normal	Strabismus	-	-	Autistic features Laryngomalacia Hypothyroidism Scoliosis ++
4	Girl 10 years	c.471C>A (p.His157Gln) Missense	27.2 kg (P10) 131.5 cm (P10) HC 52.5 cm (P50)	Sitting at 12 months Walking at 3 years Speaks at 5 years, dysarthria, fine motor difficulties	+	NE	-	+	NE	Strabismus	Bilateral vesicoureteral reflux Neurogenic bladder Renal duplication	-	Behavioral difficulties, autism, 2 nd and 3 rd toe syndactyly, sleeping disorders
4	Girl 11 years	c.486-1G>A (IV55-1G>A) Splice site	30.2 kg (P10) 129 cm (<P3)	Walks with help only Nonverbal	+	+	-	+	Vermis hypoplasia	Strabismus	-	Constipation Nasogastric tube	Autistic features Headaches
4	Girl 11 years	c.616C>T (p.Arg206X) Nonsense	51.6 kg (P95) 131 cm (P2) HC 54.2 cm (P75)	Sitting at 4 months Walking at 10 months, dysarthria Speaks at 10 months, dysarthria	+	+	-	+	Delayed myelination at 2 years	Refraction error	Recurrent urinary tract infections, hydronephrosis	-	Obesity
4	Boy 15 months	c.626G>A (p.Arg209Gln) Missense	8 kg (<P3) 72.2 cm (P3)	No walking at 12 months, babbling at 8 months, but no words at 12 months	+	+	+	+	Abnormal	Strabismus	Micropenis	-	No social smile Decreased fetal movements
4	Girl 4 years	c.1402_1414delT3 (p.Thr48Profs**10) Frameshift	14.7 kg (P50) 104 cm (P50) HC 47.2 cm (P10)	Sitting at 8 months Walking at 2 years Stands with support at 2 years Walking at 5 years and 8 months Speech = 50 words at 6 years ½	-	+	-	-	Normal	-	Recurrent urinary tract infection	-	Hypertonia of the hips
3	Girl 2 years	c.487C>T (p.Arg163Trp) Missense	Height (<P3) Weight & HC (P25)	Developmental delay Sitting at 12 months Does not walk at 2 years 2-3 words seen at 2 years Stands with support at 2 years Walking at 5 years and 8 months Speech = 50 words at 6 years ½ Dysarthria Intellectual disability, school (IQ 71)	+	-	NE	+	Normal	Strabismus	Urethra stenosis Bicornuate uterus	-	Pectus excavatum
5	Boy 13 years	c.488 G>C (p.Arg163Pro) Missense	Height (<P3) HC (P75-90)	Sitting at 9 months Stands with support at 19 months Walking at 2 years Speech = 50 words at 6 years ½ Dysarthria	+	+	-	+	Vermis atrophy	Strabismus	Left cryptorchidism	-	High-pitched voice, pectus excavatum
5	Boy 7 years	c.530 C>T (p.Pro177Leu) Missense	Normal height Normal weight HC (P50-75)	Stands with support at 20 months, (speech delay), dysarthria Speaks at 20 months	+	+	-	+	Normal	Strabismus	-	-	High pain tolerance Behavioral difficulties
5	Boy 8 years, 4 months	c.355 + 1 G>C Unknown pathogenic variant	Height & Weight (<P3) Microcephaly	Stands with support at 2 years Walking after 4 years Speaks at 3 years (speech delay) Normal school	+	+	NE	+	Normal	Strabismus	-	-	Small toes and fingers
5	Girl Unknown age	c.579 G>T (p.Lys193Asn) Missense	Short stature Normal HC	Head support at 2 years Sitting at 30 months Stands with support at 4 years, do not walk Speech: < 20 words at age 10 Special school	+	-	+	+	Normal	Strabismus	Bilateral vesicoureteral reflux	Feeding difficulties	-
5	Girl 8 years, 5 months	c.280_283del (p.Gln94Lysfs*37) Frameshift	Short stature Small weight Small HC	Sitting at 12 months Walking at 2 years, 8 months Speech: a few sentences, echolalia and dysarthria Special school	+	+	+	+	Subtle cortical dysplasia	Strabismus	Neurogenic bladder, bilateral vesicoureteral reflux Recurrent urinary tract infections	Constipation Feeding difficulties	-

Ref Nr.	Individuals	Pathogenic variant	Growth	Developmental Delay	Hypotonia	Ataxia	Epilepsy	Dysmorphia	MRI	View	Genitourinary	Gastrointestinal	Others
5	Girl 4 years, 8 months	c.554 + 1 G>A	Normal weight Normal height Microcephaly	Head support at 18 months Sits at 18 months Do not stand up Do not walk Do not speak Special school	+	+	+	-	Normal	Nystagmus	Bilateral vesicoureteral reflux Renal cysts Recurrent urinary tract infections	-	-
5	Boy 14 years	c.616 C>T (p.Arg206*) Nonsense (inherited)	Normal weight Normal height Normal HC	Sitting at 8 months Stands with support Walking at 16 months Speech: Normal school	+	+	-	+	Normal	Normal	-	-	Behavioral difficulties
5	Girl 9 years	c.616 G>T (p.Arg206*) Nonsense (inherited)	Normal weight Normal height Normal HC	Sitting at 8-9 months Walking at 16 months Speech: first words after 2 years, ten words after 2 years %	+	+	-	+	Normal	Normal	-	-	Behavioral difficulties
11	Girl Died at 17 years old	c.626 G>A (p.Arg209Gln) Missense	Short stature ++ Microcephaly	Developmental delay Do not walk Speech: 2 words at 3 years	+	NE	NE	+	Normal	NE	Bilateral vesicoureteral reflux Neurogenic bladder Recurrent urinary tract infections Died from acute renal failure	Constipation	2 nd and 3 rd toe syndactyly, Aromenticular diastasis DD with orofacial syndrome (OFS)
16	Boy 18 years	c.616C>T (p.Arg206*) Nonsense (inherited)	NE	Intellectual deficiency Sitting at 13 months Walking at 27 months Speaks normally at 18 years, no mental retardation	+	+	-	+	NE	Strabismus	Neurogenic bladder	Feeding difficulties	Laryngomalacia Hypertonia Aortic valve Scoliosis Muscle cramps Muscle biopsy at the age of 3 (cylindrical spindles)
7	Girl 34 years	c.622dup (p.Met208AsnfsTer56) Duplication (de novo)	Normal height Normal HC	No development delay but clumsy Walking at 15 months No ID	+	-	NE	+	Normal at 34 years	Strabismus	Vesicoureteral reflux Recurrent urinary tract infections	-	Behavioral difficulties Terror
7	Girl > 16 years	c.622dup (p.Met208AsnfsTer56) Duplication (inherited)	Normal height Normal HC	Developmental delay Walking at 24 months No ID	+	+	NE	+	Normal	Strabismus	-	-	Behavioral difficulties Congenital calcaneovalgus Pes planus
7	Girl > 16 years	c.622dup (p.Met208AsnfsTer56) Duplication (inherited)	Normal height Normal HC	No motor delay (walking at 14 months) but clumsy Speech delay No ID	-	+	NE	NE	NE	Strabismus	Renal cyst Recurrent urinary tract infections	-	Behavioral difficulties Terror Verdigo
7	Girl 5-15 years	c.622dup (p.Met208AsnfsTer56) Duplication (inherited)	Normal height Normal HC	Developmental delay Walking at 17 months No ID	+	+	NE	NE	NE	Strabismus	-	-	Behavioral difficulties Pes planus
7	Girl 5-15 years	c.622dup (p.Met208AsnfsTer56) Duplication (inherited)	Normal height Normal HC	Developmental delay Walking at 20 months No ID	-	+	NE	+	Normal	Strabismus	Smaller right kidney Recurrent urinary tract infections	-	Terror Pes planus Proximal radius abnormalities
7	Girl 1-5 years	c.622dup (p.Met208AsnfsTer56) Duplication (inherited)	Short stature Normal HC	Motor delay No speech delay No ID	+	+	NE	NE	Normal	Strabismus	Recurrent urinary tract infections	-	Terror Pes planus
7	Girl 5-15 years	c.626C>T (p.Arg209Trp) Missense	Normal height Normal HC	Developmental delay Walking at 22 months No ID	+	+	NE	NE	Vermis hypoplasia	Strabismus	-	-	Terror Pes planus
7	Girl 5-15 years	c.1183C>T (p.Arg385Ter) Missense (inherited from mosaic mother)	Normal height Normal HC	Motor delay Walking at 16 months No speech delay No ID	+	+	NE	NE	Normal	Strabismus	-	-	Terror Pes planus
7	Boy < 2 years	c.530C>T (p.Pro177Leu) Missense	Normal height Normal HC	Developmental delay No walking at 17 months	+	+	NE	NE	Abnormal	-	Hydrocoele testis	Feeding difficulties Vomiting	Respiratory distress at birth Weak cry
GY	Girl 2 years, 4 months (may 2021)	c.626 G>A (p.Arg209Gln) Missense	8,800 kg (< P3) 78 cm (< P3) HC 48 cm (P65)	Speech: few words Sits, moves on all fours, stands while holding on a chair, can take a few steps with a walker, thumb-index grasp, turns pages in a book	+	+	-	+	Large sulci Vermis atrophy	Strabismus	Bilateral vesicoureteral reflux Neurogenic bladder Recurrent urinary tract infections	Feeding difficulties Nasogastric tube, gastrostomy Constipation Gastrointestinal reflux	Sleeping disorders Hypercalcaemia

Table 1: Literature review (2-5, 7, 9-11, 13, 16-21). Part 2: EBF3 gene mutation with less than 4 evaluated clinical features.

Ref Nr.	Individuals	Pathogenic variant	Growth	Developmental Delay	Hypotonia	Ataxia	Epilepsy	Dysmorphia	MRI	View	Genitourinary	Gastrointestinal	Others
10	Boy Unknown age (first visit at 5 months)	c.512 G>A (p.G171D) Missense	NE	Developmental delay	+	+	NE	+	Abnormal cerebellum	NE	NE	NE	NE
17	Boy 4 years, 8 months	c.872 T>A (p.L291*) Nonsense	NE	Motor delay Speech delay, dysarthria Do not go to school	NE	+	-	-	NE	NE	-	Feeding difficulties	-
18	Unknown gender Unknown age	c.232 C>T (p.Gln78*) Nonsense	NE	NE	NE	NE	NE	NE	NE	NE	NE	NE	Autistic features
16	Girl 31 years (mother of individual 31)	c.616C>T (p.Arg206*) Nonsense	NE	Developmental delay Walking at 2.5 years Speech delay	+	NE	NE	+	NE	NE	NE	NE	Scoliosis Muscular weakness with cramps Muscle biopsy at the age of 31 (cylindrical spindles)
19	Girl 6 years	c.318C>G (p.Asn106Lys) Missense Consanguineous family	NE	Developmental delay Intellectual deficiency Speech delay	NE	+	NE	NE	NE	NE	NE	NE	NE
20	Unknown gender Unknown age	Unknown mutation Missense	NE	Developmental delay Intellectual deficiency	NE	NE	NE	NE	NE	NE	NE	NE	Autistic features
13	Girl 11 years	De novo 600 kb deletion at 10p26.3 3 genes: MGMT, EBF3 & GLRX	NE	Head control at 12 months, sitting at 18 months, walking at 30 months No words at 3 years	+	NE	Suspicious	+	Normal	Strabismus	No renal abnormalities Urinary tract infection	Gastro-intestinal reflux	Small weight birth (< P3) Pes planus Recurrent otitis Autistic features
21	Girl 5-15 years	Deletion ?	Normal height Normal HC	Developmental delay No walking at 17 months No ID	+	+	NE	NE	Superior part of vermis atrophy	-	-	NE	Terror Behavioral difficulties Pes planus

Table 2: Prevalence in the literature of clinical signs observed in HADDs.

	Prevalence in the literature
Hypotonia	82,9%
Ataxia	81,5%
Developmental delay - Intellectual deficiency - Motor delay - Speech delay	95,1%
Moderate dysmorphism	88,2%
Epileptic seizures	24%
Autistic features and/or behavioral disorders	29,2%
Abnormal RMI	35,3%
Strabismus	81%
Failure to thrive and/or short stature	51,4%
Genito-urinary abnormalities - Recurrent urinary tract infections - Vesicoureteral reflux - Neurogenic bladder - Renal disorder - Micropenis - Phimosis - Cryptorchidism - Bicornuate uterus	51,2%
Gastrointestinal disorders - Gastro-esophageal reflux/dysphagia - Feeding difficulties - Constipation - Inguinal hernia	34,1%
Musculoskeletal abnormalities - Syndactyly 2nd/3rd toe - Scoliosis - Pectus excavatum - Muscle weakness/cramps - Pes planus	41,5%
Heart defects	<5%
Pathogenic variants - Missense - Nonsense - Duplication - Frameshift - Splice-site	54% 15% 18% 8% 5%

Currently, there is no cure for HADDs. Only symptomatic treatments can improve the quality of life. Multidisciplinary care involving psychologists, speech therapists, physical therapists, and occupational therapists is essential. Assessing the prognosis of HADDs patients remains challenging due to the recent discovery of this syndrome (1).

Conclusion

HADDs is an extremely rare genetic syndrome in which the principal symptoms of severe hypotonia, ataxia, global developmental delay, strabismus, failure to thrive, and muscular dysfunction appear to be linked to a pathogenic variant of the *EBF3* gene. Other clinical manifestations have been reported with a large inter-individual variability. Further research on the *EBF3* gene and the associated pathological pathways is needed to improve our understanding of HADDs and provide appropriate care in such rare diseases.

Conflict of interest

All authors declare no conflicts of interests.

REFERENCES

- EBF3_HADDs_Foundation. HADDs Education Packed. Houston, Texas, USA: EBF3 HADDs Foundation; [cited 2023 February 20]. Available from: <https://www.hadds.org/>.
- Harms FL, Girisha KM, Hardigan AA, Kortüm F, Shukla A, Alawi M, et al. Mutations in *EBF3* Disturb Transcriptional Profiles and Cause Intellectual Disability, Ataxia, and Facial Dysmorphism. *Am J Hum Genet.* 2017;100(1):117-27.
- Blackburn PR, Barnett SS, Zimmermann MT, Cousin MA, Kaiwar C, Pinto EVF, et al. Novel de novo variant in *EBF3* is likely to impact DNA binding in a patient with a neurodevelopmental disorder and expanded phenotypes: patient report, in silico functional assessment, and review of published cases. *Cold Spring Harb Mol Case Stud.* 2017;3(3):a001743.
- Tanaka AJ, Cho MT, Willaert R, Retterer K, Zarate YA, Bosanko K, et al. De novo variants in *EBF3* are associated with hypotonia, developmental delay, intellectual disability, and autism. *Cold Spring Harb Mol Case Stud.* 2017;3(6).
- Sleven H, Welsh SJ, Yu J, Churchill MEA, Wright CF, Henderson A, et al. De Novo Mutations in *EBF3* Cause a Neurodevelopmental Syndrome. *Am J Hum Genet.* 2017;100(1):138-50.
- Narayanan DL, Kutsche K, Girisha KM. *EBF3* Neurodevelopmental Disorder. Gene reviews: University of Washington, Seattle, Seattle (WA); 2021.
- Ignatius E, Puosi R, Palomäki M, Forsbom N, Pohjanpelto M, Alitalo T, et al. Duplication/triplication mosaicism of *EBF3* and expansion of the *EBF3* neurodevelopmental disorder phenotype. *Eur J Paediatr Neurol.* 2022;37:1-7.
- Mardo V, Hultén M, Chao HT. 10q25 and 10q26 deletions Oxted, Surrey, UK: rarechromo.org; 2022 [cited 2023 February 20]. Available from: <https://rarechromo.org/media/information/Chromosome%2010/10q25%20and%2010q26%20deletions%202022%20FTNW.pdf>.
- Chao HT, Davids M, Burke E, Pappas JG, Rosenfeld JA, McCarty AJ, et al. A Syndromic Neurodevelopmental Disorder Caused by De Novo Variants in *EBF3*. *Am J Hum Genet.* 2017;100(1):128-37.
- D'Arrigo S, Moscatelli M, Ciaccio C, Pantaleoni C, Castello R, Chiapparini L. Abnormal cerebellar foliation in *EBF3* mutation. *Neurology.* 2020;94(21):933-5.
- Harkness JR, Beaman GM, Teik KW, Sidhu S, Sayer JA, Cordell HJ, et al. Early B-cell Factor 3-Related Genetic Disease Can Mimic Urofacial Syndrome. *Kidney Int Rep.* 2020;5(10):1823-7.
- Dubois L, Vincent A. The COE--Collier/Olf1/*EBF3*--transcription factors: structural conservation and diversity of developmental functions. *Mech Dev.* 2001;108(1-2):3-12.
- Lopes F, Soares G, Gonçalves-Rocha M, Pinto-Basto J, Maciel P. Whole Gene Deletion of *EBF3* Supporting Haploinsufficiency of This Gene as a Mechanism of Neurodevelopmental Disease. *Front Genet.* 2017;8:143.
- GeneCards. *CDKN1A* Gene - Cyclin Dependent Kinase Inhibitor 1A. Rehovot, Israel: Weizmann Institute of Science 2023 [cited 2023 February 20]. Available from: <https://www.genecards.org/cgi-bin/carddisp.pl?gene=CDKN1A>.
- GeneCards. *NeuroD1* Gene - Neuronal Differentiation 1. Rehovot, Israel: Weizmann Institute of Science 2023 [cited 2023 February 20]. Available from: <https://www.genecards.org/cgi-bin/carddisp.pl?gene=NEUROD1&keywords=neuroD>.
- Becroft SJ, Olive M, Querada LG, Gallano P, Ojanguren I, McLean C, et al. Cylindrical spirals in two families: Clinical and genetic investigations. *Neuromuscul Disord.* 2020;30(2):151-8.
- Hildebrand MS, Jackson VE, Scerri TS, Van Reyk O, Coleman M, Braden RO, et al. Severe childhood speech disorder: Gene discovery highlights transcriptional dysregulation. *Neurology.* 2020;94(20):e2148-e67.
- Husson T, Lecoquierre F, Cassinari K, Charbonnier C, Quenez O, Goldenberg A, et al. Rare genetic susceptibility variants assessment in autism spectrum disorder: detection rate and practical use. *Transl Psychiatry.* 2020;10(1):77.
- Monies D, Abouelhoda M, Assoum M, Moghrabi N, Rafiullah R, Almontashiri N, et al. Lessons Learned from Large-Scale, First-Tier Clinical Exome Sequencing in a Highly Consanguineous Population. *Am J Hum Genet.* 2019;105(4):879.
- Iossifov I, O'Roak BJ, Sanders SJ, Ronemus M, Krumm N, Levy D, et al. The contribution of de novo coding mutations to autism spectrum disorder. *Nature.* 2014;515(7526):216-21.
- Ignatius E, Isohanni P, Pohjanpelto M, Lahermo P, Ojanen S, Brillhante V, et al. Genetic background of ataxia in children younger than 5 years in Finland. *Neurol Genet.* 2020;6(4):e444.

Si vous ne recommandez pas la vaccination contre le MenB à vos patients, qui le fera ?

81% des parents considèrent leur médecin comme la source principale d'information concernant la vaccination de leurs enfants (n=800)²

BEXSERO
Vaccin méningococcique groupe B
(ADNr, composant, adsorbé)

BEXSERO est indiqué pour l'immunisation active des sujets à partir de l'âge de 2 mois contre l'infection invasive méningococcique causée par *Neisseria meningitidis* de groupe B.¹

RÉSUMÉ ABRÉGÉ DES CARACTÉRISTIQUES DU PRODUIT : Veuillez vous référer au Résumé des Caractéristiques du Produit pour une information complète concernant l'usage de ce médicament. **DÉNOMINATION DU MÉDICAMENT :** Bexsero suspension injectable en seringue préremplie. Vaccin méningococcique groupe B (ADNr, composant, adsorbé) ; EU/1/12/812/001 ; EU/1/12/812/002 ; EU/1/12/812/003 ; EU/1/12/812/004. Classe pharmacothérapeutique : vaccins méningococciques, Code ATC : J07AH09. **COMPOSITION QUALITATIVE ET QUANTITATIVE :** Une dose (0,5 ml) contient : Protéine de fusion recombinante NHBA de *Neisseria meningitidis* groupe B^{1,2,3} ; 50 microgrammes • Protéine recombinante NadA de *Neisseria meningitidis* groupe B^{1,2,3} ; 50 microgrammes • Protéine de fusion recombinante fHbp de *Neisseria meningitidis* groupe B^{1,2,3} ; 50 microgrammes • Vésicules de membrane externe (OMV) de *Neisseria meningitidis* groupe B, souche NZ98/254 mesurée en tant que proportion de l'ensemble des protéines contenant l'antigène PorA P1.4² ; 25 microgrammes • ¹ produite dans des cellules d'E. coli par la technique de l'ADN recombinant - ² adsorbée sur hydroxyde d'aluminium (0,5 mg Al³⁺) - ³ NHBA (antigène de liaison à l'héparine de *Neisseria*), NadA (adhésine A de *Neisseria*), fHbp (protéine de liaison du facteur H). Pour la liste complète des excipients, voir rubrique 6.1 du RCP complet. **FORME PHARMACEUTIQUE :** Suspension injectable. Suspension liquide blanche opalescente. **DONNÉES CLINIQUES :** **Indications thérapeutiques :** Bexsero est indiqué pour l'immunisation active des sujets à partir de l'âge de 2 mois contre l'infection invasive méningococcique causée par *Neisseria meningitidis* de groupe B. L'impact de l'infection invasive à différentes tranches d'âge ainsi que la variabilité épidémiologique des antigènes des souches du groupe B dans différentes zones géographiques doivent être pris en compte lors de la vaccination. Voir rubrique 5.1 du RCP complet pour plus d'informations sur la protection contre les souches spécifiques au groupe B. Ce vaccin doit être utilisé conformément aux recommandations officielles. **Posologie et mode d'administration :** **Posologie :** Tableau 1. **Résumé de la posologie :** **Age lors de la première dose :** Nourrissons de 2 à 5 mois^a. **Primovaccination :** Trois doses de 0,5 ml chacune. **Intervalles entre les doses de primovaccination :** 1 mois minimum. **Rappel :** Oui, une dose entre l'âge de 12 et 15 mois avec un intervalle d'au moins 6 mois entre la primovaccination et la dose de rappel^{b,c}. **Primovaccination :** Deux doses de 0,5 ml chacune. **Intervalles entre les doses de primovaccination :** 2 mois minimum. **Rappel :** Oui, une dose entre l'âge de 12 et 15 mois avec un intervalle d'au moins 6 mois entre la primovaccination et la dose de rappel^{b,c}. **Age lors de la première dose :** Nourrissons de 6 à 11 mois. **Primovaccination :** Deux doses de 0,5 ml chacune. **Intervalles entre les doses de primovaccination :** 2 mois minimum. **Rappel :** Oui, une dose au cours de la deuxième année de vie avec un intervalle d'au moins 2 mois entre la primovaccination et la dose de rappel. **Age lors de la première dose :** Enfants de 12 à 23 mois. **Primovaccination :** Deux doses de 0,5 ml chacune. **Intervalles entre les doses de primovaccination :** 2 mois minimum. **Rappel :** Oui, une dose avec un intervalle de 12 à 23 mois entre la primovaccination et la dose de rappel. **Age lors de la première dose :** Enfants de 2 à 10 ans. **Primovaccination :** Deux doses de 0,5 ml chacune. **Intervalles entre les doses de primovaccination :** 1 mois minimum. **Rappel :** Selon les recommandations officielles, une dose de rappel peut être envisagée chez les sujets présentant un risque continu d'exposition à infection méningococcique^d. **Age lors de la première dose :** Adolescents (à partir de 11 ans) et adultes^e. **Primovaccination :** Deux doses de 0,5 ml chacune. **Intervalles entre les doses de primovaccination :** 1 mois minimum. **Rappel :** Selon les recommandations officielles, une dose de rappel peut être envisagée chez les sujets présentant un risque continu d'exposition à infection méningococcique^d. **Age lors de la première dose :** La première dose ne doit pas être administrée avant l'âge de 2 mois. La sécurité et l'efficacité de Bexsero chez les nourrissons de moins de 8 semaines n'ont pas encore été établies. Aucune donnée n'est disponible. **b** En cas de retard, la dose de rappel ne devrait pas être administrée au-delà de l'âge de 24 mois. **c** Voir rubrique 5.1 du RCP complet. La nécessité et le moment d'administration d'autres doses de rappel n'ont pas encore été déterminés. **d** Voir rubrique 5.1 du RCP complet. **e** Il n'existe aucune donnée chez les adultes de plus de 50 ans. **Mode d'administration :** Le vaccin est administré par une injection intramusculaire profonde, de préférence dans la face antéro-latérale de la cuisse chez le nourrisson ou dans la région du muscle deltoïde du haut du bras chez les sujets plus âgés. Des sites d'injection distincts doivent être utilisés si plusieurs vaccins sont administrés simultanément. Le vaccin ne doit pas être injecté par voie intraveineuse, sous-cutanée ni intradermique et ne doit pas être mélangé avec d'autres vaccins dans la même seringue. Pour les instructions concernant la manipulation du vaccin avant administration, voir la rubrique 6.6 du RCP complet. **Contre-indications :** Hypersensibilité aux substances actives ou à l'un des excipients mentionnés à la rubrique 6.1 du RCP complet. **Effets indésirables :** **Résumé du profil de sécurité :** La sécurité de Bexsero a été évaluée lors de 17 études, dont 10 essais cliniques randomisés contrôlés portant sur 10 565 sujets (âgés de 2 mois minimum) ayant reçu au moins une dose de Bexsero. Parmi les sujets vaccinés par Bexsero, 6 837 étaient des nourrissons et des enfants (de moins de 2 ans), 1 051 étaient des enfants (entre 2 et 10 ans) et 2 677 étaient des adolescents et des adultes. Parmi les nourrissons ayant reçu les doses de primovaccination de Bexsero, 3 285 ont reçu une dose de rappel au cours de leur deuxième année de vie. Chez les nourrissons et les enfants (de moins de 2 ans), les réactions indésirables locales et systémiques les plus fréquemment observées lors des essais cliniques étaient : sensibilité et érythème au site d'injection, fièvre et irritabilité. Dans les études cliniques menées chez les nourrissons vaccinés à 2, 4 et 6 mois, la fièvre (≥ 38 °C) était rapportée chez 69 % à 79 % des sujets lorsque Bexsero était coadministré avec des vaccins de routine (contenant les antigènes suivants : pneumocoque heptavalent conjugué, diphtérie, tétanos, coqueluche acellulaire, hépatite B, poliomyélite inactivée et Haemophilus influenzae de type b), contre 44 % à 59 % des sujets recevant les vaccins de routine seuls. Une utilisation plus fréquente d'antipyrétiques était également rapportée chez les nourrissons vaccinés par Bexsero et des vaccins de routine. Lorsque Bexsero était administré seul, la fréquence de la fièvre était similaire à celle associée aux vaccins de routine administrés aux nourrissons pendant les essais cliniques. Les cas de fièvre suivaient généralement un schéma prévisible, se résolvant généralement le lendemain de la vaccination. Chez les adolescents et les adultes, les réactions indésirables locales et systémiques les plus fréquemment observées étaient : douleur au point d'injection, malaise et céphalée. Aucune augmentation de l'incidence ou de la sévérité des réactions indésirables n'a été constatée avec les doses successives du schéma de vaccination. **Liste tabulée des effets indésirables :** Les effets indésirables (consécutifs à la primovaccination ou à la dose de rappel) considérés comme étant au moins probablement liés à la vaccination ont été classés par fréquence. Les fréquences sont définies comme suit : Très fréquent : (≥ 1/10) - Fréquent : (≥ 1/100 à < 1/10) - Peu fréquent : (≥ 1/1 000 à < 1/100) - Rare : (≥ 1/10 000 à < 1/1 000) - Très rare : (< 1/10 000). Fréquence indéterminée : (ne peut être estimée sur la base des données disponibles). Dans chaque groupe de fréquence, les effets indésirables sont présentés par ordre de sévérité décroissante. Outre les événements rapportés lors des essais cliniques, les réactions spontanées rapportées dans le monde pour Bexsero depuis sa commercialisation sont décrites dans la liste ci-dessous. Comme ces réactions ont été rapportées volontairement à partir d'une population de taille inconnue, il n'est pas toujours possible d'estimer de façon fiable leur fréquence. Ces réactions sont, en conséquence, listées avec une fréquence indéterminée. **Nourrissons et enfants (jusqu'à l'âge de 10 ans) :** Affections hématologiques et du système lymphatique : Fréquence indéterminée : lymphadénopathie. **Affections du système immunitaire :** Fréquence indéterminée : réactions allergiques (y compris réactions anaphylactiques). **Troubles du métabolisme et de la nutrition :** Très fréquent : troubles alimentaires. **Affections du système nerveux :** Très fréquent : somnolence, pleurs inhabituels, céphalée. Peu fréquent : convulsions (y compris convulsions fébriles). Fréquence indéterminée : épisode d'hypotonie-hyperactivité, irritation des méninges (des signes d'irritation des méninges, tels qu'une raideur de la nuque ou une photophobie, ont été rapportés sporadiquement peu de temps après la vaccination. Ces symptômes ont été de nature légère et transitoire). **Affections vasculaires :** Peu fréquent : pâleur (rare après le rappel). Rare : syndrome de Kawasaki. **Affections gastrointestinales :** Très fréquent : diarrhée, vomissements (peu fréquents après le rappel). **Affections de la peau et du tissu sous-cutané :** Très fréquent : rash (enfants âgés de 12 à 23 mois) (peu fréquent après le rappel). Fréquent : rash (nourrissons et enfants âgés de 2 à 10 ans). Peu fréquent : eczéma. Rare : urticaire. **Affections musculosquelettiques et systémiques :** Très fréquent : arthralgies. **Troubles généraux et anomalies au site d'administration :** Très fréquent : fièvre (≥ 38 °C), sensibilité au niveau du site d'injection (y compris sensibilité sévère au site d'injection définie par des pleurs lors d'un mouvement du membre ayant reçu l'injection), érythème au site d'injection, gonflement du site d'injection, induration au site d'injection, irritabilité. Peu fréquent : fièvre (≥ 40 °C). Fréquence indéterminée : réactions au site d'injection (incluant un gonflement étendu du membre vacciné, vésicules au point d'injection ou autour du site d'injection et nodule au site d'injection pouvant persister pendant plus d'un mois). **Adolescents (à partir de 11 ans) et adultes :** **Affections hématologiques et du système lymphatique :** Fréquence indéterminée : lymphadénopathie. **Affections du système immunitaire :** Fréquence indéterminée : réactions allergiques (y compris réactions anaphylactiques). **Affections du système nerveux :** Très fréquent : céphalée. Fréquence indéterminée : syncope ou réaction vasovagale à l'injection, irritation des méninges (des signes d'irritation des méninges, tels qu'une raideur de la nuque ou une photophobie, ont été rapportés sporadiquement peu de temps après la vaccination. Ces symptômes ont été de nature légère et transitoire). **Affections gastrointestinales :** Très fréquent : nausées. **Affections de la peau et du tissu sous-cutané :** Fréquence indéterminée : rash. **Affections musculosquelettiques et systémiques :** Très fréquent : myalgies, arthralgies. **Troubles généraux et anomalies au site d'administration :** Très fréquent : douleur au point d'injection (y compris douleur sévère au point d'injection définie par une incapacité à mener à bien des activités quotidiennes normales), gonflement du site d'injection, induration au point d'injection, érythème au site d'injection, malaise. Fréquence indéterminée : fièvre, réactions au site d'injection (incluant gonflement étendu du membre vacciné, vésicules au point d'injection ou autour du site d'injection et nodule au site d'injection pouvant persister plus d'un mois). **Déclaration des effets indésirables suspectés :** La déclaration des effets indésirables suspectés après autorisation du médicament est importante. Elle permet une surveillance continue du rapport bénéfice/risque du médicament. Les professionnels de santé déclarent tout effet indésirable suspecté via le système national de déclaration : **Belgique :** Agence Fédérale des Médicaments et des Produits de Santé - Division Vigilance - Boîte Postale 97 - 1000 Bruxelles - Madou - Site internet : www.notifieruneffetindesirable.be - e-mail : adr@afmps.be. **Luxembourg :** Centre Régional de Pharmacovigilance de Nancy ou Division de la pharmacie et des médicaments de la Direction de la santé. Site internet : www.guichet.lu/pharmacovigilance. **TITULAIRE DE L'AUTORISATION DE MISE SUR LE MARCHÉ :** GSK Vaccines S.r.l. Via Fiorentina 1, 53100 Siena, Italie. **DATE D'APPROBATION DU TEXTE :** 26/04/2023 (v15). **MODE DE DELIVRANCE :** Sur prescription médicale.

Références : 1. SmPC Bexsero. 2. Schmitt JH, Booy R, Astron R, et al. How to optimize the coverage rate of infant and adult immunisations in Europe. BMC Med. 2007;5:11. doi:10.1186/1741-7015-5-11. PM-BE-BEX-ADVR-230002 - Août 2023 | ER: GlaxoSmithKline Pharmaceuticals s.a./n.v. Site Apollo Avenue Pascal, 2-4-6 1300 Wavre Belgium

GSK

Case Report

Ramsay-Hunt Syndrome in an 8-Year-Old Girl, Case Report and Literature Review

Anna Driesen^a, Tamasz Bernaerts^b

^a Division of Dermatology, University Hospitals Leuven, Belgium

^b Heilig Hartziekenhuis, Department of Pediatrics, Mol, Belgium

anna.driesen@student.kuleuven.be

Keywords

Ramsay-Hunt syndrome ; facial paralysis ; acyclovir ; varicella-zoster virus.

Abstract

Ramsay-Hunt syndrome results from reactivation of latent varicella-zoster virus and subsequent spread to the seventh (and sometimes eighth) cranial nerve. The syndrome results in unilateral painful vesicular lesions on the external ear with ipsilateral facial weakness or paralysis. Other symptoms may include generalized malaise, altered taste, lacrimation, paroxysmal neuralgic ear pain, and hearing abnormalities. Due to its rare occurrence in young children and the inconsistent co-occurrence of pathognomonic vesicles and peripheral facial paralysis, diagnosis may be delayed or missed. As a result, many affected pediatric patients do not receive appropriate therapy with high-dose corticosteroids in combination with acyclovir.

Introduction

Varicella-zoster virus (VZV) is a pathogenic human herpesvirus responsible for the induction of chickenpox during primary infection. Subsequently, the virus establishes latency in neuronal cells within ganglia, including cranial nerve ganglia such as the geniculate ganglion. Reactivation of the virus primarily affects the facial nerve and often involves the vestibulocochlear nerve, resulting in Ramsay-Hunt syndrome (RHS). The annual incidence of RHS is approximately 5 per 100,000 people, with only 14% of reported cases occurring in children under the age of 16 (1).

The characteristic clinical triad includes facial paralysis, painful erythematous vesicular lesions on the external ear, and vestibulocochlear dysfunction. Other variable features may include nausea, vomiting, altered taste, lacrimation, and paroxysmal neuralgic ear pain. Typically, the disease manifests unilaterally, although rare cases of bilateral facial paralysis have been documented.

The annual incidence of facial nerve palsy in children is estimated to be 21 per 100,000. Common etiologies include idiopathic peripheral facial nerve palsy (Bell's palsy), acute otitis media, and Lyme disease, with RHS accounting for only 2.8% of all cases (2).

James Ramsay Hunt first described the syndrome in 1907, but there is little published large-scale research on its treatment. The recommended approach is a gold-standard combination of systemic acyclovir and high-dose corticosteroids.

Case presentation

An 8-year-old girl presented to the emergency department with drooping of the right corner of her mouth and inability to close her right eye. In addition, she reported pain in her right ear for the previous 3 days, accompanied by excessive tearing in her right eye, for which her general practitioner had previously prescribed an eye ointment. On admission to the emergency department, the patient presented with right-sided lagophthalmos and general malaise, leading to two episodes of vomiting. There were no complaints of tinnitus, hearing loss, dizziness, loss of taste or sensitivity, and no fever. Her medical history revealed no evidence of significant prior varicella infection, tick bite, or erythema migrans. In addition, there was no mention of a possible traumatic cause related to oral, maxillofacial, or nose-throat-ear surgical procedures. Subsequent clinical examination of the ear, nose, and throat revealed acute peripheral facial palsy on the right side. There were no symptoms or clinical findings of nystagmus or meningeal excitation. The severity of facial paralysis was

graded according to the House-Brackmann scale (Table 1), with a grade IV status at the time of admission. Laboratory tests, including a complete blood count, C-reactive protein, and erythrocyte sedimentation rate, were within normal limits. Additional serologic testing was performed to identify an underlying viral or bacterial etiology of the facial nerve disorder.

Given the acute vomiting, a lumbar puncture was conducted to exclude central nervous system involvement. Magnetic Resonance Imaging (MRI) and Computed Tomography (CT) scans were not performed due to the patient's young age, the sudden onset of nerve paralysis, and the absence of a previous affliction.

Table 2 provides a chronological overview of the main symptoms and associated treatments. Intravenous corticosteroid therapy (60 mg/day) and ceftriaxone (100 mg/kg/day) were initiated. The anti-inflammatory properties of corticosteroids were expected to reduce the acute facial nerve swelling within the bony canal, thereby reducing the likelihood of residual symptoms. The administration of antibiotics was prompted by the possible occurrence of Lyme borreliosis, given the endemic prevalence of *Borrelia burgdorferi* in the geographical area, the seasonal context of

Table 1: House-Brackmann scale for assessing nerve damage in facial paresis.

Grade	Description	Characteristics
I	Normal function	Normal mimicry in all regions
II	Mild dysfunction	Mild asymmetry of mouth and forehead, complete eye closure with minimal effort
III	Moderate dysfunction	Mild asymmetry of the mouth, full eye closure with effort, slight movement of the forehead
IV	Moderate to severe dysfunction	Asymmetric mouth, incomplete eye closure, no forehead movement
V	Severe dysfunction	Slight mouth movement with effort, incomplete eye closure
VI	No movement	No movement

Table 2: Timeline of symptoms and associated treatments

	Day -3	Day 0	Day 1	Day 2	Day 3	Day 4	Day 5	Day 13
Symptoms	Right-sided earache, lacrimation	Right-sided facial paralysis, vomitus		Right-sided auricular herpetic vesicles			Dismissal	Control
HB grade		IV					II	I
Therapy		CS (60 mg p.o.) + ceftriaxone (100 mg/kg i.v.)	CS (60 mg p.o.) + ceftriaxone (100 mg/kg i.v.)	CS (60 mg p.o.) + aciclovir (100 mg/kg i.v.)	CS (60 mg p.o.) + aciclovir (100 mg/kg i.v.)	CS (60 mg p.o.) + aciclovir (100 mg/kg i.v.)	CS in 4-day tapering schedule + valaciclovir (60 mg/kg p.o.)	Stop treatment

CS = corticosteroids; HB = House-Brackman scale.

spring at the time of admission, and the conceivable pathogenic extent of such an infection (3). To protect the cornea of the affected eye, artificial tears were applied during the day and eye ointment and an eye patch were applied at night. No additional reports of nausea or vomiting were documented during the course of the admission.

On the second day after admission, the patient developed herpetic vesicles on the right auricle. CSF PCR was positive for VZV, confirming RHS. Intravenous aciclovir (100 mg/kg/d) was added to the corticosteroids for five days. Ceftriaxone was discontinued because of negative *Borrelia* serology and CSF PCR. The patient was discharged on day 6 with significant clinical improvement of facial paralysis, graded II on the House-Brackmann scale, and desiccation of the vesicular lesions.

Gradual tapering and discontinuation of corticosteroid therapy was achieved over a four-day period. Subsequently, the patient was started on oral valaciclovir (60 mg/kg/day), which was prescribed until the next follow-up visit 8 days later. During this follow-up, mild and limited asymmetry persisted at the ocular and oral levels. A follow-up visit 4-6 weeks after discharge revealed further resolution of symptoms.

Discussion

Acute peripheral facial paralysis in pediatric patients presents with a variety of potential etiologies, including infectious, neoplastic, traumatic, or idiopathic, as outlined in Table 3. Since idiopathic causes account for approximately half of all cases, and given the lack of a clear infectious focus on initial presentation, Bell's palsy initially emerged as the preferred diagnosis in our patient. Despite the negative history and clinical examination, Lyme disease could not be completely excluded, given the endemicity of *Borrelia burgdorferi* in the patient's home area and the temporal context of spring at admission. Notably, VZV, Epstein-Barr virus, and Coxsackievirus are the most commonly documented viral pathogens associated with peripheral facial paralysis.

RHS is a neurological disorder that may result from reactivation of VZV. The diagnosis of RHS is primarily based on clinical manifestations, as serologic testing is limited to the detection of antibodies to VZV, the presence of which does not unequivocally indicate ongoing infection. Confirmatory tests can be performed on cerebrospinal fluid or specimens obtained from herpetic vesicles, and sometimes tear fluid. In addition, MRI scans are used to rule out other conditions and may show swelling of the seventh cranial nerve, which is stained by contrast.

The timing of herpetic vesicles in relation to facial paralysis varies between children and adults. In children, these vesicles typically appear several days after the onset of facial paralysis, while in adults they often occur simultaneously (4). This observation underscores the importance of close and vigilant monitoring of children suspected of having RHS.

Table 3: Most described medical condition associated with acute peripheral facial paresis in children

Medical condition	Disease or pathogen
Idiopathic	Bell's palsy
Infectious - Bacterial - Viral	Lyme disease Herpes simplex virus/ Varicella zoster virus/ Coxsackievirus/ Epstein-Barr virus/ Cytomegalovirus/ Mumps virus/ Adenovirus/ Rubella virus/ Influenza B
Neoplastic	Acute leukemia/ Schwannoma/ Cholesteatoma
Traumatic & iatrogenic	
Others	Acute otitis media

While spontaneous remission with complete recovery occurs in only about 20% of VZV infections resulting in facial paralysis, numerous case series and cohort studies have shown that a combination of antiviral therapy and corticosteroids can improve the overall prognosis and reduce the risk of complications such as permanent facial paralysis and deafness (5). In addition, antiviral therapy may have a significant beneficial effect on subjective hearing loss and vestibulocochlear nerve excitability testing (NET). A combination of aciclovir and corticosteroids is recommended to improve the rate of recovery of seventh and eighth cranial nerve function (6). Treatment should be initiated within 72 hours of symptom onset to take advantage of the narrow therapeutic window (7). However, the lack of pathognomonic vesicles and reliable early detection tests for VZV infection often leads to delayed diagnosis, especially in cases of zoster sine herpete, where an initial misdiagnosis as Bell's palsy leads to monotherapy with high-dose corticosteroids (8). While acyclovir is traditionally considered the drug of choice, valaciclovir may be used as a maintenance treatment due to its lower dosing frequency and better adherence.

Varicella vaccination is considered an effective approach to prevent RHS in children, although vaccinated individuals are not completely immune to varicella and its associated complications. Although the incidence of VZV reactivation appears to be lower in vaccinated children than in those who contract natural varicella infection, further studies are needed to prove the effectiveness of vaccination in preventing RHS (9).

Conclusion

RHS is a rare complication of latent VZV infection involving the facial nerve and occasionally the vestibulocochlear nerve. Despite its rarity, RHS can manifest in young children whose history of varicella infection is not always well documented. Clinicians must be aware that the hallmark symptoms of RHS, including peripheral facial palsy, vesicular rash, and otalgia, may not occur simultaneously. While the diagnosis is primarily based on clinical features, confirmatory testing can aid in accurate identification. Prompt initiation of treatment with a combination of antiviral and corticosteroid therapy within 72 hours of symptom onset is essential to improve prognosis and minimize neurologic dysfunction. Vigilant monitoring is essential for children with facial paralysis, with the nerve excitability test and the House-Brackmann scale serving as tools to assess the impact of the disease. Varicella vaccination has the potential to prevent RHS, although further research is needed to determine its efficacy in this regard.

Conflict of interest

The authors mention no conflict of interest.

REFERENCES

1. Kansu L, Yilmaz I. Herpes zoster oticus (Ramsay Hunt syndrome) in children: case report and literature review. *Int J Pediatr Otorhinolaryngol* 2012 Jun;76(6):772-6.
2. Jenke A, Stoek L, Zilbauer M, Wirth S, Borusiak P. Facial palsy: etiology, outcome and management in children. *Eur J Paediatr Neurol*. 2011;15(3):209-13.
3. Cook SP, Macartney KK, Rose CD, Hunt PG, Eppes SC, Reilly JS. Lyme disease and seventh nerve paralysis in children. *Am J Otolaryngol*. 1997;18(5):320-3.
4. Monsanto RdC, Bittencourt AG, Neto NJB, Beilke SCA, Lorenzetti FTM, Salomone R. Treatment and Prognosis of Facial Palsy on Ramsay Hunt Syndrome: Results Based on a Review of the Literature. *Int Arch Otorhinolaryngol*. 2016 Oct;20(4):394-400.
5. Peitersen E. Bell's palsy: the spontaneous course of 2,500 peripheral facial nerve palsies of different etiologies. *Acta Otolaryngol Suppl*. 2002;549:4-30.
6. Kinishi M, Amatsu M, Mohri M, Saito M, Hasegawa T, Hasegawa S. Acyclovir improves recovery rate of facial nerve palsy in Ramsay Hunt syndrome. *Auris Nasus Larynx*. 2001 Aug;28(3):223-6.
7. Murakami S, Hato N, Horiuchi J, Honda N, Gyo K, Yanagihara N. Treatment of Ramsay Hunt syndrome with acyclovir-prednisone: significance of early diagnosis and treatment. *Ann Neurol*. 1997 Mar;41(3):353-7.
8. Fader F, Gendeh HS, Goh BS. Where are the vesicles? A case report of Ramsay Hunt syndrome. *Malays Fam Physician*. 2022 Mar;17(1):90-3.
9. Hato N, Fau KH, Honda N, Fau HN, Gyo K, Fau GK, et al. Ramsay Hunt syndrome in children. *Ann Neurol*. 2000 Aug;48(2):254-6.

125
JAAR

NUTRICIA
ONDERZOEK

Syneo® gaat **VERDER DAN** **SYMPTOOMBESTRIJDING** bij koemelkeiwitallergie

KLINISCHE STUDIES HEBBEN AANGETOOND DAT SYNEO KAN LEIDEN TOT...

- Een positief effect op astma-achtige symptomen, GI klachten en atopische dermatitis¹⁻³
- Minder gerapporteerde infecties en antibioticagebruik en minder gerapporteerde GI-infecties die leiden tot ziekenhuisopnames⁴⁻⁶

Het Syneo-complex wordt ondersteund door klinische data van meer dan 10 jaar onderzoek bij meer dan 1500 zuigelingen met allergie.



Download hier het volledige overzicht van klinisch onderzoek met Syneo

NUTRICIA

Heeft u vragen? Neem dan contact op met uw Nutricia contactpersoon binnen uw regio of met:

Nutricia Babyvoedinglijn (gratis)
0800 16 685

Nutricia Medical Careline (gratis)
0800 99 486

Belangrijk: Borstvoeding is de ideale voeding voor zuigelingen. Nutrilon Pepti Syneo is een voeding voor medisch gebruik. Dieetvoeding bij koemelkeiwitallergie. Neocate Syneo is een voeding voor medisch gebruik. Dieetvoeding bij koemelkeiwitallergie, meervoudige voedselallergieën en andere indicaties waarbij een dieet op basis van aminozuren wordt aanbevolen. Te gebruiken onder medisch toezicht. Informatie uitsluitend bestemd voor het (para) medisch korps. Referenties: 1. Van der Aa LB, et al. Clin Exp Allergy. 2010;40(5):795-804. 2. Hubbard GP, et al. Immun Inflamm Dis. 2022;10(6):e636. 3. Van der Aa LB, et al. Allergy. 2011;66(2):170-7. 4. Burks AW, et al. Pediatr Allergy Immunol. 2015;26(4):316-322. 5. Candy D, et al. Pediatr Res. 2018; 83(3):677-686. 6. Fox AT, et al. Clin Transl Allergy. 2019;9(1):5. V.U. : Danone Belux nv - Werkhuizenkaai 160 - 1000 Brussel - 02/2024

Pyometra in an 8-year-old prepubertal girl without congenital malformities, a case report

Annemie Luyckx^{a,b}, Koen Kaïret^b, Elisabeth Elst^b

^a University of Antwerp, Faculty of Medicine and Health Sciences, Wilrijk, Belgium

^b AZ Voorkepen, Department of Pediatrics, Malle, Belgium

annemie.luyckx@student.uantwerpen.be

Keywords

Pelvic inflammatory disease ; Pyometra ; Child ; Pediatric gynecology.

Abstract

Pelvic inflammatory disease is an inflammation of the upper genital tract, mostly presenting in sexually active woman. Pyometra, a pus collection in the uterine cavity which cannot be drained, can occur in woman with PID. An 8-year-old girl presented with persisting fever, weight loss and abdominal pain. Clinical examination showed an abdominal mass. Computed Tomography suggests a pyometocolpos. Gynecological infections should be included in the differential diagnosis of abdominal pain with fever in young girls. Thorough clinical examination, sampling and sufficient imaging should be included. Treatment of Pyometra exist off parenteral broad-spectrum antibiotics and if necessary chirurgical drainage.

Introduction

Pyometra, or the accumulation of pus in the uterus due to cervical occlusion or stenosis is a rare condition, primarily affecting postmenopausal women. In younger women and children, factors such as hypoestrogenized endometrium, cervical stenosis, and exposure to transient bacteremia are more likely to cause obstruction and accumulation of pus (1). The incidence of pyometra in the general population is 0,2% (1).

Pelvic inflammatory disease (PID) is, by definition, an inflammation of the upper genital tract involving any or all of uterus, fallopian tubes or ovaries and the term is by convention reserved for sexually transmitted micro-organisms.

Although pyometra is a form of PID, it can be caused by non-sexually transmitted organisms (2). In 85% of PID cases, sexually transmitted bacteria, such as *Chlamydia trachomatis* and *Neisseria gonorrhoeae*, are responsible. The remaining 15% are caused by other cervical (e.g. *Mycoplasma genitalum*), respiratory (e.g. *Streptococcus pneumoniae*), or gastrointestinal (e.g. *Escherichia coli*) pathogens (2). PID is most common in sexually active adolescent females, particularly in the 15-25 age group (2).

In 2015, one case was published by Barry et al., together with a review of 12 other cases from 1948 to 2015 (1). The average age of these patients was 9 months, except for one 12-year-old with anorexia nervosa. In only 4 cases could the causative pathogen be identified. Three infants had an *E. coli* infection and one had a *Pseudomonas infection* (1). Since 2016, only two cases have been found in the literature: a prepubertal girl with pyometocolpos due to congenital vaginal agenesis and another 8-month-old African girl with recurrent pyometra (3, 4).

Thus, there are only 15 published cases of pyometra in children since 1948 (1, 3, 4). The present case represents the first Belgian prepubertal girl diagnosed with pyometra without congenital anomalies.

It is essential to diagnose pyometra promptly, as increased intrauterine pressure can cause pus to be drained through the fallopian tubes, potentially leading to peritonitis (1).

Case

An 8-year-old prepubertal girl with no significant family or personal medical history was admitted to the pediatric ward after experiencing fever for nine days, a 12% weight loss, and abdominal pain for 11 days, accompanied by occasional vomiting and bloody diarrhea. The girl had initially consulted her general practitioner after two days of fever, where a urine dipstick revealed hematuria. The diagnosis of urinary tract infection was withheld and she was subsequently treated with oral amoxicillin. However, despite the antibiotic therapy, her fever persisted for another seven days. She then consulted the pediatrician.

On admission, clinical findings revealed an uncomfortable, prepubertal girl with a tender, swollen abdomen and a palpable mass in the hypogastric region. External vaginal examination showed no signs of trauma or infection. No significant cardiac, respiratory, or neurological findings were noted, and vital parameters were stable, except for the persistent fever.

Laboratory tests showed elevated inflammatory markers with a C-reactive protein of 425 mg/l (<5 mg/l) and a mild leukocytosis of 16,83 x 10⁹th /L leucocytes (4-10 x 10⁹th /L) with 12,96 x 10⁹th/L neutrophils (1-9 x 10⁹th/L). Platelets were also elevated to 647 x 10⁹th/L (150-350 x

Figure 1: CT scan of the patient at presentation.

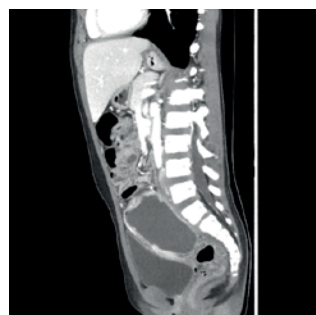

Figure 2: MRI of the patient three months after treatment.



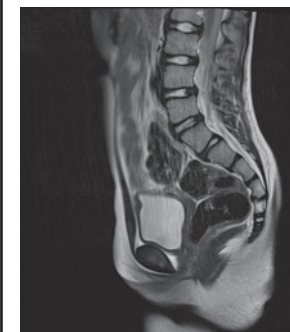

10*9th/L). Kidney and liver function were normal. Empirical intravenous cefotaxime was started admission after urine and stool cultures were obtained.

An abdominal CT scan revealed an enlarged, fluid-filled uterus measuring 8,6 cm x 4,8 cm with no other abdominal abnormalities (Figure 1).

On the second day of admission, a hysteroscopy and vaginal examination under general anesthesia revealed a narrow cervix with drainage of a small amount of pus, confirming the diagnosis of pyometra. No congenital malformations or clinical signs of sexual abuse were found during the examination. Pus samples and cervical and vaginal swabs were taken. No uterine lavage or continuous drainage catheter was used during the hysteroscopy.

Given the differential diagnosis of sexual abuse, our approach in this case involved multiple discussions with both the patient and her parents. It is noteworthy that the parents demonstrated a high degree of understanding and cooperation throughout this process. In particular, the absence of any concerning indicators, coupled with a consistently consistent narrative from the patient and a reassuring vaginal examination, led to the decision to forego further investigative measures, until cultures were known.

Treatment included intravenous amoxicillin-clavulanic acid (100 mg/kg/day) and metronidazole (30 mg/kg/day), with metronidazole discontinued after five days. Clinical findings progressively improved,

and follow-up included systematic blood sampling and ultrasound, which revealed a reduction in infectious parameters and collection volume.

Pus culture showed presence of *Escherichia coli* and *Streptococcus anginosus*, both susceptible to amoxicillin-clavulanic acid.

Urine, stool, cervical and vaginal cultures remained sterile, possibly because antibiotic therapy was administered prior to culture collection or possibly because of nonspontaneous drainage of pus due to stenosis.

After ten days of intravenous antibiotic treatment, the C-reactive protein level decreased to 16 mg/L, and the volume of the pus collection on ultrasound decreased to 3.3 cm x 0.9 cm.

After discharge, oral amoxicillin-clavulanic acid was continued for four days. The medication was well tolerated and no side effects or complications were observed.

One week after discharge, a blood sample showed a negative CRP and an ultrasound showed no residual intrauterine fluid.

A follow up MRI was performed one month after discharge to rule out residual collections and possible post-infection sequelae such as hydrosalpinx or post-inflammatory peritoneal adhesions (Figure 2). These post-inflammatory complications are easily detected by MRI (3). Fortunately, in this case MRI showed no evidence of residual fluid, hydrosalpinx or peritoneal adhesions.

(Figure 2) (3).

There were no further clinical or anamnestic signs of child abuse at these follow-up visits, so this differential diagnosis was abandoned.

Discussion

Abdominal pain and fever in children are commonly associated with urinary tract infections, but other causes such as gastroenteritis, appendicitis, and pyometra should be considered. A comprehensive clinical examination is essential for diagnosis (5-7). In young children with unexplained fever above 38°C, a urinalysis is essential and urine culture is critical for the diagnosis of urinary tract infection. Empiric broad-spectrum antibiotics can be initiated if the urine sediment is positive, taking into account local antibiotic resistance patterns (4-7). Of note, resistance rates to amoxicillin are high in Belgium, and its use should be based on antimicrobial susceptibility (7).

Radiological investigations may be useful, with ultrasound recommended before CT to exclude gynecologic causes (8).

In the review of published cases by Barry et al., many patients had a history of previous acute gastroenteritis (AGE) (1). In this case, the patient also experienced gastroenteritis symptoms, such as fever, vomiting, and diarrhea, suggesting a possible ascending infection as the cause of pelvic inflammatory disease or urinary tract infection (UTI) (1). Hygiene practices in this age group, such as wiping from back to front, may have contributed to this condition, highlighting the importance of personal hygiene education. These hygiene practices are often suboptimal, because at this age they may no longer seek parental assistance for perianal hygiene (8, 9). After a secondary anamnesis it appeared that the patient wiped her bottom from the back to the front.

The article by Barry et al. hypothesized that ovarian steroids and an estrogenized endometrium may provide protection against ascending infections. Young women who have not yet reached puberty do not have this protection and are therefore more at risk for ascending genital infections (1). The possibility of sexually transmitted diseases and pathogens must be considered in the differential diagnosis of pyometra, in all children, given the pathogenesis of PID in adults. Therefore, child abuse should be considered in all pediatric cases of pyometra.

Conclusion

Pyometra and gynecologic infections should be considered in the differential diagnosis of abdominal pain with fever in young girls, especially in the absence of other abdominal focus of infection such as UTI, or AGE. A comprehensive clinical examination, specimen sampling, and imaging are crucial when there is a history of persistent fever, abdominal pain, and weight loss. Empirical initiation of antibiotics prior to obtaining cultures can complicate the diagnosis and mask certain pathogens and infection parameters. Treatment should include broad-spectrum parenteral antibiotics, with surgical drainage if necessary.

Conflicts of interest

There was no conflict of interest in this case report.

REFERENCES

1. Barry C. Pyometra in childhood. *Obstet Gynecol.* 2015;125(5):1035-8.
2. Jennings LK, Krywko DM. *Pelvic Inflammatory Disease: StatPearls Publishing, Treasure Island (FL); 2022.*
3. Czeyda-Pommersheim F, Kalb B, Costello J, Liao J, Meshksar A, Arif Tiwari H, et al. MRI in pelvic inflammatory disease: a pictorial review. *Abdom Radiol (NY).* 2017;42(3):935-50.
4. Kiritta R, Balyorugulu G, Ahmed M, Christopher F, Miltenburg AS, Kihunrwa A. Recurrent obstructive uropathy secondary to pyometocolpos in an 8-month-old infant: a case report. *J Med Case Rep.* 2020;14(1):237.
5. NICE. Urinary tract infection in children and young people. Manchester, UK: National Institute for Health and Care Excellence 2013 [updated 2022 July 27; cited 2023 May 20]. Available from: <https://www.nice.org.uk/guidance/qs36/resources/urinary-tract-infection-in-children-and-young-people-pdf-2098609602757>.
6. NICE. Urinary tract infection (lower): antimicrobial prescribing. Manchester, UK: National Institute for Health and Care Excellence; 2018 [updated 2022 May; cited 2023 May 20]. Available from: <https://www.nice.org.uk/guidance/ng109/resources/urinary-tract-infection-lower-antimicrobial-prescribing-pdf-66141546350533>.
7. Sciensano. Antibiotica Resistentie in België en Europa Brussels, Belgium 2022 [cited 2023 May 20]. Available from: <https://www.sciensano.be/nl/gezondheidsonderwerpen/antibioticaresistentie/cijfers>
8. Leung AK, Sigalet DL. Acute abdominal pain in children. *American family physician.* 2003;67(11):2321-7.
9. Fahimzad A, Taherian M, Dalirani R, Shamshiri A. Diaper type as a risk factor in urinary tract infection of children. *Iran J Pediatr.* 2010;20(1):97-100.

Varicella Zoster Virus reactivation causing meningitis in a 12-year-old immunocompetent girl, a case report

Tessa Van der Auwera^{a,b}, Luc Pattyn^b, Aalt Van Roest^b

^a University Hospitals Leuven, Department of Pediatrics, Leuven, Belgium

^b AZ Turnhout, Department of Pediatrics, Turnhout, Belgium

tessavanderauwera@gmail.com

Keywords

Varicella-zoster virus ; meningitis ; child.

Abstract

Varicella-zoster virus (VZV) presents as chickenpox during primary infection. The virus becomes dormant in the dorsal root ganglia and can reactivate. Neurological complications of VZV reactivation have been described and may present without the typical herpes zoster rash. We present a case of a 12-year-old girl with persistent headache, photophobia, nausea, and vomiting. Cerebrospinal fluid showed lymphocytic pleocytosis and positive PCR for VZV. VZV meningitis is a rare diagnosis in immunocompetent children. However, our case suggests that sudden onset and persistent headache may rarely be caused by reactivation of VZV, even in the absence of a typical rash.

Introduction

Varicella-zoster virus (VZV), along with herpes simplex viruses 1 and 2, is a member of the alphaherpesvirinae subfamily. VZV can be spread by droplets from the upper respiratory tract or by direct contact and causes chickenpox as a primary infection. After primary infection, the virus becomes dormant in the dorsal root ganglia and cranial nerve ganglia. VZV can reactivate and the most commonly described disease is shingles (herpes zoster), a (painful) vesicular dermatomal rash. Reactivation of VZV is most common in elderly or immunocompromised patients (1).

Neurological complications have been described in both primary infection and reactivation of VZV. Possible neurologic complications of VZV reactivation include meningitis, encephalitis, transverse myelitis, large vessel encephalitis, and cranial nerve palsies. VZV reactivation can occur without the typical shingles rash, making PCR testing an important diagnostic tool (2).

Central nervous system infection from VZV reactivation can be difficult to recognize, especially if the disease presents without the typical shingles rash. In addition, VZV is often not recognized as a possible pathogen in an immunocompetent child or young adult. We present a case of a 12-year-old girl who presented with acute headache without rash or fever. A lumbar puncture revealed signs of meningitis, and PCR testing confirmed VZV as the causative agent.

Case

A 12-year-old girl presented to the emergency department with a 3-day history of persistent headache. There was no significant past medical history. She described the pain as throbbing and localized it to the frontal region. The pain was associated with nausea, vomiting, sonophobia and photophobia. She was afebrile, had a normal neurological clinical examination and no nuchal rigidity. There were no skin lesions present. Laboratory values showed no elevated markers of infection.

She was admitted for observation and symptomatic treatment of her headache. Intravenous tramadol hydrochloride, acetaminophen, ketorolac and alizapride had little effect. Because she did not respond to any of the medications, further investigations were indicated. The ophthalmologic examination with fundoscopy and the CT scan of the brain were both normal and showed no evidence of increased intracranial pressure. A lumbar puncture was performed because of persistent symptoms without a known cause and to rule out a treatable infection. Measurement of the

opening pressure showed an increased intracranial pressure of more than 50 cmH₂O (N < 28 cmH₂O). Cerebrospinal fluid (CSF) cell count showed a lymphocytic pleocytosis (589 WBC/ μ L and 86% lymphocytes), elevated protein (0.71 g/dL, reference rang 0.15-0.45 g/dL) and low glucose (47 mg/dL N 40-80 mg/dL). PCR meningitis-encephalitis panel identified Varicella-zoster virus as the cause of meningitis. Brain MRI scan with angiography and EEG were normal. Additional serologic tests showed the presence of varicella zoster virus IgG, but no IgM. In depth history revealed that she had a primary infection with VZV when she was two years old.

Acyclovir was started for a period of 12 days and a good clinical response was seen after a few days. A repeat lumbar puncture on day 10 showed negative PCR for VZV, but the opening pressure measurement was not repeated. Follow-up at 6 months showed no sequelae.

Discussion

We present the case of a 12-year-old immunocompetent girl with persistent and debilitating headache, in whom VZV reactivation was surprisingly found in the central nervous system. Central nervous system complications of VZV reactivation in immunocompetent children and adolescents have been described in the literature, but are uncommon (3-8). The best known presentation of VZV reactivation is shingles with the typical (painful) vesicular dermatomal rash. Central nervous system complications may occur without the typical rash. A recent review of 25 cases shows that 24% of these children with VZV reactivation meningitis presented without the typical rash (9). This review included both VZV reactivations after natural infection as well as after vaccination. Our patient presented without nuchal rigidity. In a retrospective case series describing 11 patients with central nervous infection due to varicella reactivation were described, only 27% of the patients had nuchal rigidity (10).

Studies estimating the prevalence of VZV meningitis and encephalitis have been performed in recent years, but most have been conducted in an adult patient population and include immunocompromised patients. In a prospective Finnish study, 8% of the cases of aseptic meningitis or encephalitis were positive for VZV (11). A retrospective study of adult patients with a clinical diagnosis of viral meningitis or encephalitis showed that 2.1% of the CSF samples were positive for VZV(10). Both

studies were conducted in an adult patient population and one of the studies included only immunocompetent patients (11). Data on pediatric patients are scarce and the prevalence cannot be estimated.

VZV central nervous system infections are mostly seen in the elderly with declining cell-mediated immunity or in immunosuppressed patients. With recent advances in PCR diagnostic testing, VZV central nervous system infections due to reactivation are also seen in immunocompetent patients and even children. One known risk factor for the development of childhood zoster is a varicella infection during the first year of life, but our patient had chickenpox at the age of 2 years (12). Although new insights have been gained into the latency and reactivation of VZV, more needs to be discovered to fully understand why the virus reactivates (13).

Vaccination against VZV is performed with a live attenuated vaccine and after vaccination, the vaccine strain of VZV also becomes dormant in the dorsal root and cranial nerve ganglia. A study conducted in California from 2000 to 2006 reported a decreased risk of herpes zoster in vaccinated children (14). However, VZV reactivation can still occur after vaccination. An article reviewing vaccine safety in the United States with data from 1995 to 2005 reported 52 cases of herpes zoster in vaccinated individuals, 10 of which were confirmed to be due to vaccine strain VZV and 7 of which were due to wild-type VZV (15). In the remaining cases, the VZV was not further specified. Two of these cases had herpes zoster and meningitis and were confirmed to have vaccine strain VZV in their CSF. A recent review article comparing VZV reactivation meningitis after natural infection and after immunization showed that the reactivation meningitis occurred at a younger age and at a shorter interval after immunization (9). Most of the children in the review received only one dose of the vaccine. A two dose schedule is currently recommended.

In our patient, lumbar puncture showed an elevated opening pressure of > 50 cmH₂O, but funduscopy showed no signs of papilledema. Nitrous oxide was used during the procedure, which may cause an increase in intracranial pressure, especially in patients with altered intracranial compliance (16). There were no other factors that could increase the intracranial pressure during the procedure. The pronounced increase in intracranial pressure is unlikely to be entirely due to the use of nitrous oxide. An increase in intracranial pressure has been reported in the literature in patients with viral meningitis, particularly varicella and enterovirus meningitis (17, 18). In an observational retrospective study of patients with aseptic meningitis, 16 of the 116 patients had increased intracranial pressure, but only 40% had papilledema (18).

Cerebrospinal fluid (CSF) analysis showed lymphocytic pleocytosis with high protein and low glucose levels. This may also be associated with tuberculous meningitis. Therefore, the differential diagnosis may be more difficult, especially in regions where tuberculosis is endemic. Although we expect lower CSF glucose levels in tuberculous meningitis than presented in our case. However, low CSF glucose are also seen in other viral central nervous system infections such as West Nile virus, herpes simplex virus, cytomegalovirus and HIV infection (19).

The Infectious Disease Society of America recommends the use of acyclovir IV (10–15 mg/kg every 8 hours for 10–14 days) for VZV encephalitis (20). This recommendation is based on case reports and small case series, but no clinical trial has been conducted. There are no recommendations for VZV meningitis. However, the same therapy is initiated because of the potential morbidity and sequelae after a central nervous system infection with VZV. Data on the sequelae of VZV meningitis in the pediatric population are limited and further research is needed.

Conclusion

We have presented a case of an atypical presentation of meningitis with persistent headache, photophobia, nausea and vomiting, but without nuchal rigidity or vesicular rash. Our case highlights the need for further investigation in the setting of atypical, debilitating and persistent acute-onset headache. If no common cause is found in the initial investigations, PCR analysis must be performed. Our case shows that a sudden onset of persistent headache, even in absence of a typical rash is rarely caused by reactivation of VZV.

Conflict of interest

The authors have no conflicts of interest to declare with regard to the topic discussed in this manuscript.

REFERENCES

1. Shors T. Understanding viruses. 2017 2023-08-01. In: Understanding viruses [Internet]. Burlington, Massachusetts, USA: Jones & Bartlett Publishers; [491-526]. Available from: <https://books.google.be/books?hl=nl&lr=&id=sDDFDAAQBA-J&oi=fnd&pg=PP1&dq=Shors+T,+Understanding+Viruses&ots=9kvas5Uheh&sig=2Cw3s7TSfPiOUttBOQW0qILyAE#v=onepage&q=Shors%20T.%20Understanding%20Viruses&f=false>.
2. Gilden DH, Kleinschmidt-DeMasters BK, LaGuardia JJ, Mahalingam R, Cohrs RJ. Neurologic complications of the reactivation of varicella-zoster virus. *N Engl J Med*. 2000;342(9):635-45.
3. Esposito S, Bosis S, Pinzani R, Morlacchi L, Senatore L, Principi N. A case of meningitis due to varicella zoster virus reactivation in an immunocompetent child. *Ital J Pediatr*. 2013;39:72.
4. Ciancia S, Crisafi A, Fontana I, De Fanti A, Amarri S, Iughetti L. Encephalitis due to herpes zoster without rash in an immunocompetent 12-year-old girl: case report and review of the literature. *BMC Pediatr*. 2020;20(1):348.
5. Yasuda R, Minami K, Ogawa A, Okada H, Terakawa R, Koike Y, et al. Herpes zoster and meningitis in an immunocompetent child: a case report. *J Med Case Rep*. 2019;13(1):182.
6. Iyer S, Mittal MK, Hodinka RL. Herpes zoster and meningitis resulting from reactivation of varicella vaccine virus in an immunocompetent child. *Ann Emerg Med*. 2009;53(6):792-5.
7. Peña JA, Pirics ML, DiCaprio HS, Julapalli MR, Phelps BR, Castagnini LA, et al. Varicella reactivation presenting as shingles and aseptic meningitis in an immunocompetent 11-year-old boy. *Clin Pediatr (Phila)*. 2009;48(4):435-7.
8. Barry R, Prentice M, Costello D, O'Mahony O, DeGascun C, Felsenstein S. Varicella Zoster Reactivation Causing Aseptic Meningitis in Healthy Adolescents: A Case Series And Review Of The Literature. *Pediatr Infect Dis J*. 2020;39(9):e278-e82.
9. Amaral V, Shi JZ, Tsang AM, Chiu SS. Primary varicella zoster infection compared to varicella vaccine reactivation associated meningitis in immunocompetent children. *J Paediatr Child Health*. 2021;57(1):19-25.
10. Becerra JC, Sieber R, Martinetti G, Costa ST, Meylan P, Bernasconi E. Infection of the central nervous system caused by varicella zoster virus reactivation: a retrospective case series study. *Int J Infect Dis*. 2013;17(7):e529-34.
11. Kupila L, Vuorinen T, Vainionpää R, Hukkanen V, Marttila RJ, Kotilainen P. Etiology of aseptic meningitis and encephalitis in an adult population. *Neurology*. 2006;66(1):75-80.
12. Guess HA, Broughton DD, Melton LJ, 3rd, Kurland LT. Epidemiology of herpes zoster in children and adolescents: a population-based study. *Pediatrics*. 1985;76(4):512-7.
13. Baird NL, Zhu S, Pearce CM, Viejo-Borbolla A. Current In Vitro Models to Study Varicella Zoster Virus Latency and Reactivation. *Viruses*. 2019;11(2).
14. Civen R, Chaves SS, Jumaan A, Wu H, Mascola L, Gargiullo P, et al. The incidence and clinical characteristics of herpes zoster among children and adolescents after implementation of varicella vaccination. *Pediatr Infect Dis J*. 2009;28(11):954-9.
15. Chaves SS, Haber P, Walton K, Wise RP, Izurieta HS, Schmid DS, et al. Safety of varicella vaccine after licensure in the United States: experience from reports to the vaccine adverse event reporting system, 1995-2005. *J Infect Dis*. 2008;197 Suppl 2:S170-7.
16. Tobias JD. Applications of nitrous oxide for procedural sedation in the pediatric population. *Pediatr Emerg Care*. 2013;29(2):245-65.
17. Ravid S, Shachor-Meyouhas Y, Shahar E, Kra-Oz Z, Kassis I. Reactivation of varicella presenting as pseudotumor cerebri: three cases and a review of the literature. *Pediatr Neurol*. 2012;46(2):124-6.
18. Ben-Dov M, Fellner A, Keret O, Lotan I, Goldstein L, Mezd-Koursh D, et al. Elevated lumbar puncture opening pressure in aseptic meningitis. *J Clin Neurosci*. 2022;106:55-60.
19. Shrikanth V, Salazar L, Khoury N, Wootton S, Hasbun R. Hypoglycorrhachia in adults with community-acquired meningitis: etiologies and prognostic significance. *Int J Infect Dis*. 2015;39:39-43.
20. Tunkel AR, Glaser CA, Bloch KC, Sejvar JJ, Marra CM, Roos KL, et al. The management of encephalitis: clinical practice guidelines by the Infectious Diseases Society of America. *Clin Infect Dis*. 2008;47(3):303-27.

Van Wyk-Grumbach Syndrome: case report and review of the literature

Victoria Collet, Jean-René Nelson, Caroline Beau

Centre Hospitalier Libourne, department of Pediatrics, Libourne, France

victoria.collet@ch-libourne.fr

Keywords

Hypothyroidism ; precocious puberty ; Van Wyk-Grumbach syndrome ; case report.

Abstract

Van Wyk-Grumbach syndrome (VWGS) is a rare cause of precocious puberty due to long-standing hypothyroidism. We report an 8-year-old girl presenting with vaginal bleeding. She had short stature and normal bone age. Pelvic ultrasound showed enlarged multicystic ovaries and cranial imaging revealed pituitary hyperplasia. Laboratory results showed elevated follicle-stimulating hormone with suppressed luteinizing hormone, hyperestrogenism, and hyperprolactinemia. Subsequent evaluation revealed severe autoimmune hypothyroidism. Based on the clinical findings and imaging VWGS was diagnosed and showed excellent response to thyroid replacement therapy. Hypothyroidism should be considered in prepubertal females with incomplete precocious puberty even in patients with a normal bone age.

Introduction

First described in 1960, Van Wyk-Grumbach syndrome (VWGS) is characterized by long-standing primary hypothyroidism, isosexual precocious puberty, delayed bone age, multicystic ovaries and pituitary enlargement, in varying combinations (1,2). In isosexual precocity, children develop early phenotypically appropriate secondary sexual characteristics. This rare syndrome is a clinical diagnostic challenge as untreated juvenile hypothyroidism classically leads to delayed puberty. The reversion of the pubertal development after thyroid hormone replacement was an essential finding in this syndrome (1).

Here, we report an 8-year-old patient presenting with vaginal bleeding who was subsequently diagnosed as VWGS, highlighting the importance of careful clinical evaluation of patients with precocious puberty for concurrent signs of hypothyroidism. We provide a brief review of the literature.

Case presentation

An 8-year-old girl presented to the emergency department of our institution with vaginal bleeding. There was no history of local trauma or other bleeding manifestations. Her past medical history was unremarkable. On physical examination, her height was 122,5 cm (-1.5 standard deviation score (SDS)), her weight was at the mean at 27,9 kg and her body mass index was 18,6 kg/m² (+2 SDS). Her breast and pubic hair development were staged as Tanner 2 and she had no axillary hair. The external genitalia showed signs of estrogenization including increased size and color of the labia majora. There were no traumatic lesions.

On investigation, bone age was in accordance with the chronological age using the Greulich and Pyle atlas. Pelvic ultrasound revealed a pubertal size uterus with a body to cervix ratio > 1.2, a thickened endometrium and enlarged cystic ovaries (Figure 1). Hematologic investigations revealed mild normocytic anemia and a normal coagulation profile. Hormonal laboratory results showed low prepubertal luteinizing hormone (LH) levels but elevated follicle-stimulating hormone (FSH) levels,

Figure 1: Pelvic ultrasonographic findings. (a) Sagittal image showing a pubertal size uterus measuring 50 x 21 mm with a thickened endometrium (1.6 cm). (b, c) Multicystic enlarged right and left ovaries measuring 42 x 18 x 14 mm and 60 x 27 x 24 mm respectively.

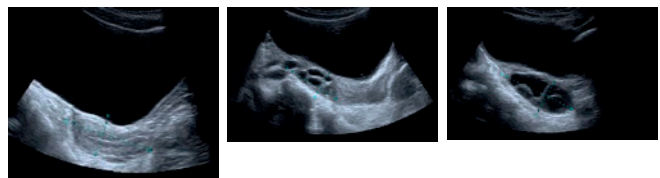

Figure 2: Cranial magnetic resonance imaging. (a, b) Sagittal and transverse scan showing enlargement of the pituitary gland (arrow) measuring 18.5 x 17.5 x 11.5 mm with homogeneous enhancement, suprasellar extension and compression of the optic chiasm.



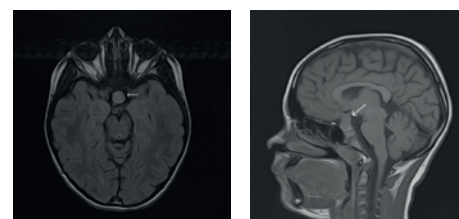

hyperestrogenism, and hyperprolactinemia (Table 1). The luteinizing hormone-releasing hormone stimulation test showed a predominant FSH response with suppressed LH. Cranial magnetic resonance imaging revealed pituitary gland hyperplasia with suprasellar extension and invasion of the cavernous sinus (Figure 2).

At follow-up, physical examination revealed features suggestive of hypothyroidism: increasing weight gain, dry scaly skin, constipation, and dull behavior. There was no goiter. Workup revealed severe primary hypothyroidism, with highly elevated levels of thyroid-stimulating

Table 1: Laboratory results at diagnosis and at follow-up.

Laboratory test (SI unit)	At diagnosis	After 2 months of treatment	After 12 months of treatment	Normal range
FSH (IU/l)	8.4		4.7	Prepubertal : 0,3-3
LH (IU/l)	< 0,1		0.8	Prepubertal : 0.3-2
Estradiol (pg/ml)	32			< 10
Prolactin (ng/ml)	61		5.5	< 20
TSH (mUI/l)	920	0.9	0.53	0.66-4.14
FT4 (ng/l)	0.3	18.6	13.4	9-16.5
FT3 (pg/ml)	< 0.26			2.7-5.2
Anti-TG (UI/ml)	5370		340	<40
Anti-TPO (UI/ml)	> 3000		59	< 25
Anti-TPO (UI/ml)	1 (3%)	1 (6%)	0 (0%)	
Anti-TPO (UI/ml)	1 (3%)	1 (6%)	0 (0%)	

(FSH: follicle-stimulating hormone; LH: luteinizing hormone; TSH: thyroid-stimulating hormone; FT4: free thyroxine; FT3: free triiodothyronine; Anti-TG: Anti-thyroglobulin antibody; Anti-TPO: Anti-thyroid peroxidase antibody).

hormone (TSH), extremely low levels of free thyroxine (FT4) and free triiodothyronine (FT3). Autoimmune hypothyroidism was diagnosed with significant elevations of antithyroid antibodies (Table 1). Thyroid doppler ultrasonography showed a normal volume for age, heterogeneous echogenicity and normal parenchymal vascularity.

Thyroid hormone replacement was initiated at 100 mcg/day and resulted in significant clinical improvement after 2 months: prompt cessation of vaginal bleeding, weight loss, resolution of constipation and improvement in mood and school performance. Her height had increased by 1 cm, and her weight decreased by 2.9 kg. There was no regression, nor progression of pubertal development. Her TSH level normalized and her free thyroxine level increased. There was a normalization of the FSH, LH, estradiol and prolactin (Table 1). She developed normal puberty with menarche at 12.5 years of age. At her last examination at the age of 16 years, her weight was 55 kg (mean) and her height was 162 cm (-0.5 SDS). Her adult height fell within her mid parental height range.

Discussion

Precocious puberty may be a rare complication of untreated juvenile hypothyroidism which is usually associated with delayed puberty. A 10-year retrospective study reported a 24% incidence of precocious puberty among 33 children with severe hypothyroidism (3). The classic features of this isosexual precocity include breast development with or without galactorrhea, menstrual bleeding and large multicystic ovaries (2,4). Although less commonly described in boys, affected males present with premature testicular enlargement without virilization (5). Other unique pubertal features include delayed pubic and axillary hair growth and paradoxically short stature with delayed bone maturation. Biochemical evaluation reveals high FSH concentrations with low non-stimulable LH (2,4,5). These discordant features should draw the clinicians' attention and help to point towards the diagnosis of VWGS.

We present a case of VWGS in an 8-year-old patient with severe long-term untreated autoimmune hypothyroidism, peripheral precocious puberty including early menarche and thelarche, along with enlarged multicystic ovaries and pituitary hyperplasia. She had a short stature without delayed bone maturation which is usually a distinguishing feature to differentiate VWGS from the classic causes of precocious puberty (1). A review of the literature revealed 3 cases of VWGS with normal bone age (6–8). Durbin et al reported an 11-year-old girl whose precocious pubertal changes were not obvious and whose bone age

was normal. They explained that their patient already experienced pubertal changes prior to the development of hypothyroidism. They concluded that VWGS can occur at different stages of pubertal development and lead to different clinical presentations (6). The delay in bone age presumably also depends on the duration and severity of hypothyroidism. Moreover, high serum estradiol levels, which promote growth, could decrease the degree of bone age delay.

Although all patients present with a clinical phenotype of hypothyroidism, this is often not the primary reason for referral (5). The insidious onset of vague symptoms such as short stature, weight gain, dry skin, constipation, fatigue and poor school performance may delay diagnosis (9). In addition, the other associated symptoms of

VWGS may distract clinicians from the underlying causal hypothyroidism. This is illustrated in our case report as several suggestive features of hypothyroidism were discovered only at follow-up. Careful clinical examination and thyroid function should therefore be performed in patients with precocious puberty and short stature, especially when bone maturation is not advanced. VWGS is predominantly associated with long-standing acquired hypothyroidism such as autoimmune thyroiditis, but cases have been reported secondary to unrecognized congenital hypothyroidism (5).

Although discussed by many authors, the pathophysiologic mechanisms of VWGS remain unclear. In primary hypothyroidism, the reduction of thyroid hormones leads to a lack of negative feedback on the hypothalamus resulting in elevated thyrotropin-releasing hormone (TRH) (2,9). Elevated TRH induces thyrotrophic hyperplasia, which is responsible for pituitary enlargement and increased TSH production. It can also lead to lactotrophic hyperplasia resulting in hyperprolactinemia as seen in our case (2,5,9). Although early studies hypothesized that high levels of TRH also induced excessive production of gonadotropins through the pituitary-hypothalamic axis, later studies demonstrated molecular similarities between TSH and FSH receptors, which share a common alpha subunit leading to cross-reactivity (1,10). The most accepted theory is that high levels of TSH stimulate the FSH receptor, resulting in increased estrogen secretion, cystic ovarian enlargement and precocious puberty with breast development and vaginal bleeding (10). Axillary and pubic hair are absent as there is no adrenarche. Another theory explaining the discordance of FSH and LH postulates that hyperprolactinemia increases ovarian sensitivity to gonadotrophins and in turn inhibits LH secretion while producing FSH (2–4). However, prolactin levels are not always elevated (2).

VWGS has good prognosis after thyroid hormone replacement therapy. In the present case, stabilization of pubertal development and normalization of biochemical parameters were achieved after substitution therapy with L-thyroxine. Although no imaging follow-up was performed in our patient, regression of ovarian cyst size and pituitary gland hyperplasia have been described in the literature (2,5,6). Moreover, our patient entered physiologic puberty at an appropriate age, resumed a normal growth velocity and eventually reached her target height. Although most case reports describe remarkably rapid catch-up growth after thyroid hormone replacement, some report a reduced final height compared to mid-parental height (5). Niedziela et al. report that even in the setting of long-term acquired hypothyroidism, the predicted

final height may be within the normal range (8). In contrast, Cabrera et al. report that more than half of their prepubertal patients with severe hypothyroidism were smaller than 2 SDS beneath their target height (3). Indeed, growth recovery may be incomplete, depending on the severity of hypothyroidism prior to treatment and the catch-up period before true puberty occurs (2,5). Longer-term studies are needed to better characterize growth outcomes in these pediatric patients with severe, long-standing hypothyroidism.

Conclusion

This rare syndrome represents a diagnostic challenge. Although delayed bone age is a distinctive feature, VWGS can occur in individuals with normal bone maturation. Thyroid function tests should therefore be performed in patients with precocious puberty without advanced growth and bone maturation. Thyroid hormone replacement provides rapid clinical improvement although adult height should be documented in long-term and multicenter studies.

Conflicts of interest

There are no conflicts of interest.

REFERENCES:

1. Van Wyk JJ, Grumbach MM. Syndrome of precocious menstruation and galactorrhea in juvenile hypothyroidism: an example of hormonal overlap in pituitary feedback. *J Pediatr.* 1960;57(3):416-35.
2. Baranowski E, Högl W. An unusual presentation of acquired hypothyroidism: the Van Wyk-Grumbach syndrome. *Eur J Endocrinol.* 2012;166(3):537-42.
3. Cabrera SM, DiMeglio LA, Eugster EA. Incidence and characteristics of pseudoprecocious puberty because of severe primary hypothyroidism. *J Pediatr.* 2013;162(3):637-9.
4. Waddankeri S, Waddankeri M, Waddankeri S, Arora K. The clinical septet of Van Wyk-Grumbach syndrome: a case series from a tertiary care centre in Kalyana Karnataka, India. *TouchREVIEWS Endocrinol.* 2023;19(1):98-102.
5. Kusuma Boddu S, Ayyavoo A, Hebbal Nagarajappa V, Kalenahalli KV, Muruda S, Palany R. Van Wyk Grumbach syndrome and ovarian hyperstimulation in juvenile primary hypothyroidism: lessons from a 30-case cohort. *J Endocr Soc.* 2023;7(6):bvad042.
6. Durbin KL, Diaz-Montes T, Loveless MB. Van Wyk and Grumbach syndrome: an unusual case and review of the literature. *J Pediatr Adolesc Gynecol.* 2011;24(4):e93-96.
7. Hunold A, Alzen G, Wudy SA, Bluetters-Sawatzki R, Landmann E, Reiter A, et al. Ovarian tumor in a 12-year old female with severe hypothyroidism: A case of Van Wyk and Grumbach syndrome. *Pediatr Blood Cancer.* 2009;52(5):677-9.
8. Niedziela M, Korman E. Severe hypothyroidism due to autoimmune atrophic thyroiditis - predicted target height and a plausible mechanism for sexual precocity. *J Pediatr Endocrinol Metab.* 2001;14(7):901-7.
9. Zhu W, Yang Y, Zhao Y, Tang H, Zhang X, Shi R, et al. Primary juvenile hypothyroidism concurrent with huge bilateral cystic ovaries: Case report and literature review. *Arch Pediatr.* 2021;28(1):96-100.
10. Anasti JN, Flack MR, Froehlich J, Nelson LM, Nisula BC. A potential novel mechanism for precocious puberty in juvenile hypothyroidism. *J Clin Endocrinol Metab.* 1995;80(1):276-9.

DIETARY MANAGEMENT OF COW'S MILK ALLERGY (CMA) CLINICAL BENEFITS OF SYNBIOTICS

CMA is common in infants and children, presenting with a range of symptoms affecting the gastrointestinal (GI) tract, skin and respiratory tract¹⁻³. The gut microbiota plays a pivotal role in the development of the immune system. However, research has shown that infants with CMA have an altered gut microbiome compared with healthy breastfed infants⁴⁻⁹. In addition, infants with CMA also face an increased susceptibility to infections compared with infants and children without CMA¹⁰. The impact of CMA goes beyond the clinical symptoms, impacting families and the wider healthcare system¹¹.

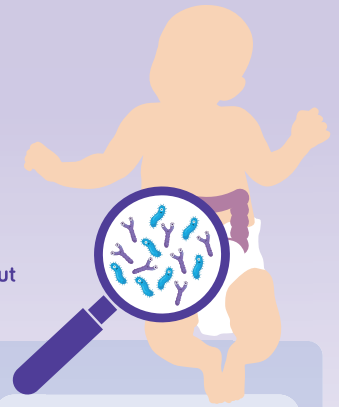

Breastmilk composition contains a wide range of important bioactive compounds which promote a healthy gut microbiota and immune system development¹².

Synbiotics are a combination of prebiotics (substrates that are selectively utilised by host microorganisms conferring a health benefit¹³) and probiotics (live microorganisms which when administered in adequate amounts confer a health benefit on the host¹⁴)¹⁵.

New innovations have allowed formula advancements with the inclusion of synbiotics in extensively hydrolysed formulas (eHF) and amino acid based formulas (AAF).

Studies have shown that hypoallergenic formulas with synbiotics support the gut microbiota in infants with CMA, prompting favourable shifts in gut microbial composition that are more reflective of the gut microbiota of healthy breastfed infants^{9,16-19}. Evidence consistently shows positive effects of synbiotics on immune-related outcomes^{9,17-20}.



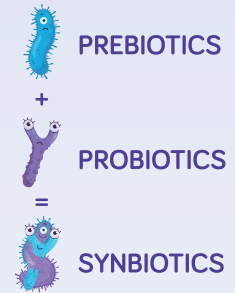

CLINICAL STUDIES

To date, several studies have been conducted with hypoallergenic formulas with a unique blends of synbiotics (eHF: B. breve M-16V and scGOS/lcFOS^{17,21,22} and AAF: B. breve M-16V and scFOS/lcFOS^{9,21,23}). Results have consistently demonstrated that these formulas are well tolerated, have a good safety profile, and support normal growth. Exploratory outcome data* from these studies have reported additional interesting and clinically relevant findings.

- = eHF related research
- = AAF related research



Dermatological symptoms

- Demonstrated greater improvement of atopic dermatitis**¹⁷



Infections

- Fewer infections¹⁸ and GI infections²⁰
- Fewer ear infections¹⁹



Medication use

- Reduced need for medication for functional GI disorders¹⁸
- Lower percentage of infants required antibiotics^{9,18}
- Lower use of dermatological medication¹⁹
- Reduction of asthma medication at one year follow up²¹



Respiratory

- Lower prevalence of asthma-like symptoms at one year follow-up²¹



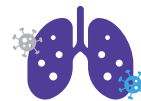

Hospitalizations

- Fewer hospitalizations due to infections²⁰



GI

- Improved stool consistency and colour, closer to those of healthy breastfed infants²³
- Reduction in constipation and dry stools¹⁷



* based on evaluation of adverse events and safety parameters in studies in infants with CMA receiving an hypoallergenic formula with synbiotics in comparison with hypoallergenic formula without synbiotics.
** in the subgroup of infants with IgE-associated atopic dermatitis.

REAL WORLD EVIDENCE (RWE) STUDIES

Randomised controlled trials (RCTs) and RWE studies are often considered complementary^{24,25}. RWE reflects how treatments are utilized and their effectiveness in routine clinical practice, providing insights into real-world treatment patterns, adherence, and outcomes. To date, RWE studies in CMA infants given eHF or AAF with a synbiotic blend have shown consistent results with published RCTs.

Hubbard et al. (2022)²⁶

Single-arm, prospective study of CMA infants receiving eHF with synbiotics

- Improvements in severity of abdominal pain, burping, flatulence, constipation
- Improvements in atopic symptoms including rhinitis and itchy eyes
- Reduction in hospital visits and medications in the six months follow-up
- Improvements in caregiver reported quality of life

Sorensen et al. (2021)²⁷

Retrospective matched cohort comparing case records of CMA infants managed with AAF with synbiotics or AAF without synbiotics, found AAF with synbiotics to be associated with

- Lower rate of healthcare contacts
- Lower rates of infections and medication prescriptions
- Fewer gastro-intestinal, skin and/or respiratory symptoms
- Potential healthcare cost-savings

SYSTEMATIC REVIEW



Sorensen et al. (2021)²⁸

Meta-analysis of four RCTs of CMA infants receiving AAF with synbiotics compared to AAF without synbiotics

- Significantly fewer infections
- Lower overall medication use
- Fewer hospital admissions

PEPTI SYNEO® (eHF) AND NEOCATE® SYNEO® (AAF)

Pepti Syneo (eHF) and Neocate Syneo (AAF) contain both the probiotic (*Bifidobacterium breve M-16V*), and prebiotics (eHF: short chain GOS/long chain FOS; AAF: short chain FOS/long chain FOS, ratio 9:1). The synergy between the probiotic and prebiotics helps mimic the diversity, quantity and functionality of oligosaccharides in human milk and have a bifidogenic effect^{29,30}.

These key components modulate the gut microbiota of CMA infants to improve the compositional profile closer to that of a healthy breastfed infant. This is important to support immune system development and therefore long term health^{9,17-19,27}.

Pepti Syneo (eHF)

Pepti Syneo is an extensively hydrolysed formula for the dietary management of mild to moderate CMA.

Beyond clinical improvements and symptom relief in CMA infants^{17,21,26}.

Pepti Syneo has been shown to:

- Be safe and well tolerated³¹
- Promote normal growth and development²²
- Rebalance the gut microbiota by increasing levels of bifidobacteria¹⁷
- Reduce asthma-like symptoms at one year follow-up²¹
- Be the most palatable eHF by HCPs and parents in the UK^{32,33}



Neocate Syneo (AAF)

Neocate Syneo is an amino acid based formula for the dietary management of severe or complex CMA.

Studies have consistently shown clinical improvements and symptom relief in CMA infants with Neocate Syneo^{19,27,28}. Neocate Syneo has also been shown to:

- Be safe and well tolerated²³
- Promote normal growth and development¹⁸
- Rebalance the gut microbiota of CMA infants closer to that of healthy breastfed infants^{9,18-20}
- Result in fewer infections^{18-20,27,28}
- Result in lower medication use^{9,18,19,27,28}
- Result in lower hospital admissions^{20,27,28}



Important: Nutrilon Pepti Syneo is a food for special medical purposes. For the dietary management of cow's milk protein allergy. Neocate Syneo is a food for special medical purposes. For the dietary management of cow's milk protein allergy, multiple food allergies and other indications where an amino acid-based diet is recommended. Must be used under medical supervision after full consideration of all feeding options including breastfeeding. Information intended for Healthcare Professionals only.

REFERENCES

1. Pensabene L. et al. *Nutrients*. 2018;10(11).
2. Weimer DS. et al. *Cureus*. 2022;14(8):e27604.
3. Perdijk O. et al. *Front Immunol*. 2018;9:143.
4. Feehley, T. et al. *Nature medicine*, 25(3), 448–453.
5. Berni Canani R. et al. *The ISME journal*, 10(3), 742–750.
6. Ling Z. et al. *Applied and environmental microbiology*, 80(8), 2546–2554.
7. Thompson-Chagoyan, O. C. et al. *Pediatric allergy and immunology* : official publication of the European Society of Pediatric Allergy and Immunology, 21(2 Pt 2), e394–e400.
8. Roger L. C. et al. *Microbiology (Reading, England)*, 156(Pt 11), 3329–3341.
9. Candy DCA. et al. *Pediatr Res*. 2018;83(3):677-86.
10. Sorensen K. et al. *Immun Inflamm Dis*. 2022;10(3):e572.
11. Meyer R. et al. *The World Allergy Organization journal*, 16(7), 100785.
12. Carr LE. et al. *Front Immunol*. 2021;12:604080.
13. Gibson GR. et al. *Nature Reviews Gastroenterology & Hepatology*. 2017;14(8):491-502.
14. Hill C. et al. *Nat Rev Gastroenterol Hepatol*. 2014;11(8):506-14.
15. Swanson KS. *Nat Rev Gastroenterol Hepatol*. 2020;17(11):687-701.
16. Chua M. C. et al. *Journal of pediatric gastroenterology and nutrition*, 65(1), 102–106.
17. van der Aa LB. et al. *Clin Exp Allergy*. 2010;40(5):795-804.
18. Burks AW. et al. *Pediatr Allergy Immunol*. 2015;26(4):316-22.
19. Fox AT. et al. *Clin Transl Allergy*. 2019;9:5.
20. Chatchatee P. et al. *J Allergy Clin Immunol*. 2022;149(2):650-8.e5.
21. van der Aa LB. et al. *Allergy*. 2011;66(2):170-7.
22. Abrahamse-Berkeveld M. et al. *J Nutr Sci*. 2016;5:e42.
23. Harvey BM. et al. *Pediatr Res*. 2014;75(2):343-51.
24. Eichler HG. *Clin Pharmacol Ther*. 2021;109(5):1212-8.
25. National Institute for Health and Care Excellence (NICE). *Introduction to real-world evidence in NICE decision making*. 2022.
26. Hubbard GP. et al. *Immun Inflamm Dis*. 2022;10(6):e636.
27. Sorensen K. et al. *Nutrients*. 2021;13(3).
28. Sorensen K. *Nutrients*. 2021;13(7).
29. Kunz, C. et al. *Annual review of nutrition*, 20, 699–722.
30. Oozeer, R. et al. *The American journal of clinical nutrition*, 98(2), 561S–71S.
31. Giampietro PG. et al. *Pediatr Allergy Immunol*. 2001;12(2):83-6.
32. Maslin K et al. *Pediatr Allergy Immunol*. 2018;29(8):857-62.
33. Data on file, updated independent taste panel report, Campden BRI, October 2020.

E.R. : Danone Belux sa, Quai des Usines 160, 1000 Bruxelles -V.U. : Danone Belux nv – Werkhuizenkaai 160 – 1000 Brussel - 03/2024

Diagnosis of Fanconi Anaemia in child with massive pulmonary embolism: case report and literature review

Pierre H. François^{a,c}, Lucie Rouffange^b, Stefan Schiffers^b, Pierre Philippet^b, Christophe Chantrain^b

^a CHC Liège, Department of Paediatrics, Liège, Belgium

^b CHC Liège, Department of Paediatrics, Sector of Paediatric Haemato-Oncology, Liège, Belgium

^c UCLouvain, Medical School, Brussels, Belgium

pierre.francois.med@gmail.com

Keywords

Fanconi anaemia ; pulmonary embolism ; persistent cytopenia ; children ; case report.

Abstract

Fanconi anaemia is a rare inherited syndrome characterised by bone marrow failure, congenital anomalies and predisposition to malignancy. We report the case of a teenager who presented with massive pulmonary embolism and persistent moderate cytopenia. His biological work-up revealed an abnormal chromosomal break leading to the diagnosis of Fanconi anaemia and antithrombin III deficiency. Despite the presence of other promoting factors, we discuss whether the risk of thromboembolic events might be increased in patients with congenital or acquired aplastic anaemia.

Introduction

Fanconi anaemia (FA) is a rare inherited (mainly autosomal recessive) disorder characterised by congenital abnormalities, progressive bone marrow failure, and a predisposition to malignancy. FA is caused by mutations in the *FANCA* family of genes, which encode for proteins involved in desoxyribonucleic acid (DNA) repair, leading to genomic instability. The most frequently mutated genes are *FANCA*, *FANCC* and *FANCG* (1).

Congenital malformations are the most common presenting features. They typically include skin findings like café-au-lait spots, short stature, thumb or other radial ray abnormalities, axial skeletal malformations, congenital heart disease and genitourinary, renal, gastrointestinal, central nervous system, ear, and eye abnormalities. Haematological manifestations include thrombocytopenia, macrocytic anaemia or pancytopenia due to progressive bone marrow failure. Myelodysplastic syndromes (MDS), acute myeloid leukaemia and squamous cell carcinoma of skin, head, neck and tongue are among the malignancies that are increased in patients with FA (1).

FA is usually diagnosed in the first decade of life. However, recent studies on large registries supported by genetic analysis have shown a wide spectrum of clinical presentation with diagnosis sometimes delayed into adulthood (1).

We report the clinical history of a teenager who presented with massive pulmonary embolism (PE). Careful examination revealed discrete phenotypic abnormalities and persistent moderate cytopenia suggesting the diagnosis of FA. This observation was consistent with other reports describing an increase of venous thromboembolism (VTE) in patients with acquired or congenital aplastic anaemia (AA) (2-5).

Case reports

A 15-year-old boy was initially treated for right pneumonia. Biology showed an inflammatory syndrome (C-reactive protein 149 mg/L [N <5]), aregenerative macrocytic anaemia (haemoglobin: 10.5g/dl [N 11-14.3], MCV: 104 fL [N 81-87], reticulocytes: $44 \times 10^3/\text{mm}^3$ [N 39-100]) with normal folic acid and vitamin B12, normoleukocytosis (WBC: $5.21 \times 10^3/\text{mm}^3$ [N 5.2-9.7], neutrophils: $2.77 \times 10^3/\text{mm}^3$ [N 2.7-6.7]) and thrombocytopenia (platelets: $71 \times 10^3/\text{mm}^3$ [N 180-299]). He clinically improved after antibiotherapy and biological evolution showed a decrease of the inflammatory syndrome but persistence of macrocytic anaemia (haemoglobin: 9.7 g/dl, MCV: 104 fL), thrombocytopenia (platelets: $66 \times 10^3/\text{mm}^3$) and appearance of a mild neutropenia at $1.26 \times 10^3/\text{mm}^3$ (Table 1).

Two months later, after a four-hour bus journey, the child presented with acute dyspnoea and chest oppression. Blood tests showed macrocytosis without anaemia (haemoglobin: 14.4g/dl, MCV: 105fl), normal leukocytosis (WBC: $6.62 \times 10^3/\text{mm}^3$), thrombocytopenia (platelets: $40 \times 10^3/\text{mm}^3$), and no inflammatory syndrome (Table 1). He rapidly progressed to hypoxemic respiratory failure and obstructive shock. Computed tomography pulmonary angiography showed a massive bilateral pulmonary embolism (PE). The patient was treated urgently with surgical thrombectomy with sternotomy (thrombocytopenia contraindicated thrombolysis) followed by anticoagulation with enoxaparin. Doppler examination of the lower limbs revealed no deep vein thrombosis (DVT). The respiratory condition improved rapidly but biological abnormalities such as thrombocytopenia (platelets: between 49 and $53 \times 10^3/\text{mm}^3$) and macrocytosis (MCV: between 103 and 128 fL) persisted with the progressive onset of moderate leukopenia (WBC: $3.01 \times 10^3/\text{mm}^3$) and anaemia (haemoglobin: 7.1 g/dl) (Table 1).

The initial coagulation work-up was normal (before anticoagulant treatment): INR 1.15, ACT (activated cephalin time) 34 seconds (N 25-42), C and S protein levels at 105% and 93% respectively (N 70-130%). Lupus anticoagulant and antiphospholipid tests were negative. Thorough thrombophilia evaluation revealed antithrombin III (ATIII) deficiency with repeated levels between 50 and 60 % and serum homocysteine levels at the upper limit of normal (11 $\mu\text{mol/L}$ for a standard between 4 and 10). Low ATIII levels were also found in the patient's mother and two sisters, suggesting a familial deficiency. Genetic workup revealed no factor V LEIDEN mutation or factor II mutation.

Several clinical features were noted in the context of moderate cytopenia: small size (height: 156cm, < 5th percentile), triangular face, hypotelorism, subtle hypotrophy of the thenar eminence and an increase in foetal haemoglobin to 8.5% (N < 2%). Medullary puncture showed moderate hypoplasia without myelodysplasia or clonal abnormalities. The mitomycin C test showed an increase in chromosomal breakages, suggesting the diagnosis of FA. Molecular analysis confirmed that the patient was a heterozygous carrier of 2 deletions of the *FANCA* gene. Morphological examination revealed no other cardiac, renal or bone abnormalities.

The patient was anticoagulated with dabigatran. He required 2 red blood cell transfusions and is currently being considered for unrelated hematopoietic cell transplantation. Anticoagulation will need to be maintained throughout the transplantation.

Discussion

FA is a genetically and phenotypically heterogeneous disorder. A large study analysing data from the International Fanconi Anaemia Registry (IFAR) has shown that approximately one third of patients have no major congenital malformations. In these patients, diagnosis is usually delayed and made after the occurrence of haematological dysfunction (1). Similarly, investigations in children and young adults have suggested that genetic screening should be considered in all patients presenting AA or MDS even in the absence of familial history or physical abnormality (6). Our patient displayed discrete dysmorphic signs and short stature but the FA diagnosis was finally evoked in the context of PE, revealing persistent macrocytic aregenerative anaemia and moderate thrombocytopenia.

PE is rare in children. It has a bimodal distribution with higher incidence in infants and adolescents. The Canadian and Dutch registries report incidence rates of VTE - which includes both DVT and PE - of 0.07 to 0.14 per 10,000 children (7). In paediatrics, the main risk factors for VTE are central venous catheters, hereditary thrombophilia, immobility, inflammatory conditions such as systemic infections or inflammatory diseases, haematological malignancies, solid cancers, trauma, surgery, use of hormonal contraceptives and nephrotic syndromes. More than 95% of children with VTE have at least one underlying clinical condition (7).

Several factors may have favoured PE in our patient. First, the repeated low ATIII levels observed were consistent with an inherited deficiency. Inherited ATIII deficiency is an autosomal dominant disorder caused by a mutation in the *SERPINC1* gene that results in a reduction in AT levels of between 40 and 60% (type I) or functionally defective AT (type II). Although we do not have genetic confirmation, the reduced levels measured in the patient and several family members suggest a hereditary AT III type I deficiency.

Second, venous stasis resulting from 4 hours of immobilisation during the bus journey may also have promoted thromboembolism. In a systematic review, Rajpurkar and colleagues reported a prevalence of immobilisation of 38% in paediatric patients with PE (62 out of 163 patients) (8). In our patient, echo doppler of the lower limb showed no DVT. In large series, only 30 to 60% of patients with PE associated with immobilisation have DVT (7).

A previous pulmonary infection may also have contributed to the PE in our patient. By increasing blood coagulability and venous stasis, infection and subsequent inflammation are known to promote thromboembolism. This risk of VTE increases 2-4-fold following respiratory infection, and the association is strongest in the first 2 weeks after the onset of infection, with a gradual decline thereafter (9).

Finally, we wondered whether the diagnosis of FA in our patient was merely coincidental or whether it might have played a role in the development of PE in addition of other risk factors. A prospective comparative study has shown a 2.5-fold higher incidence of VTE in patients with AA compared with non-AA patients. This study involved mainly adult patients (with only 24% of subjects under 49 years of age) treated exclusively for secondary and idiopathic AA (5). VTE has also been reported in children and young adults with inherited AA such as Blackfan-Diamond syndrome. Several risk factors have been identified in these cases: central venous catheters, treatment with interleukin-3 for Blackfan-Diamond anaemia, and snakebite in a patient with iron overload induced by repeated transfusions (2-4). These observations do not exclude a role of immune dysregulation and altered haematopoiesis in promoting VTE in AA. Pro-inflammatory cytokines namely tumour necrosis factor alpha (TNF α), interleukin 6, and interleukin 2 contribute to the pathogenesis of bone marrow failure in AA. TNF α also induces the production of reactive oxygen species and the activation of several transcription factors such as nuclear factor kappa-light-chain-enhancer of activated B cells (NF-kappa B). In addition, NF-kappa B plays a role in vascular smooth muscle cell growth, vascular remodelling, atherogenesis, and VTE (5). A potential link between FA and thromboembolism has also been supported by a recent animal model of FA. Raman and colleagues reported that *FANCA*^{-/-} and *FANCO*^{-/-} zebrafish had a shortened venous time to occlusion. They hypothesised that erythrocyte lysis due to complement, as observed in aplastic anaemia, may promote this thrombotic feature (10).

Conclusion

To our knowledge, this is the first report of PE in a patient with FA. There is insufficient evidence to confirm a link between the two diseases. However, a review of the scientific literature revealed some interesting observations. In addition to ATIII deficiency and immobilisation, the prothrombotic immune changes associated with bone marrow failure and the recent pulmonary infection may have favoured the occurrence of VTE in our patient.

This report also highlights the importance of considering the diagnosis of congenital aplastic anaemia when faced with unexplained persistent cytopenia in children, adolescents and young adults, even in the absence of an obvious congenital abnormality.

Acknowledgements

The authors would like to thank the patient and his parents for allowing us to publish this interesting case.

Table 1: Laboratory examination at the first admission with pneumonia, two months later at the second admission with pulmonary embolism and during the follow-up.

Parameters, Normal Values	Day 0 Pneumonia	Day 10	Day 60 Pulmonary embolism	Day 66 Post- thrombectomy	Day 150 Follow-up
Haemoglobin, 11.0-14.3 g/dL	10.5	9.7	14.4	10.1	7.1
MCV, 81-87 fL	104	104	105	103	128
Reticulocyte, 39-100 10 ³ /mm ³	44		11	97	200
Total leukocyte count, 5.2-9.7 10 ³ /mm ³	5.21	4.66	6.62	4.42	3.01
Neutrophil count, 2.7-6.7 10 ³ /mm ³	2.77	1.26	5.73	1.7	1.37
Platelet count, 180-299 10 ³ /mm ³	71	66	40	49	53
CRP, <5 mg/L	150	16	7		

MCV = mean cell volume; CRP = C-reactive protein.

Disclosure statement

All authors declare that they have no conflicts of interest.

REFERENCES

1. Auerbach AD. Fanconi anemia and its diagnosis. *Mutat Res.* 2009;668(1-2):4-10.
2. Norris ML, Klaassen R. Central venous catheter thrombosis as a cause of SVC obstruction and cardiac tamponade in a patient with Diamond-Blackfan anemia and iron overload. *Pediatr Blood Cancer.* 2006;46(1):112-4.
3. Gillio AP, Faulkner LB, Alter BP, Reilly L, Klafter R, Heller G, et al. Treatment of Diamond-Blackfan anemia with recombinant human interleukin-3. *Blood.* 1993;82(3):744-51.
4. Makis A, Kattamis A, Grammeniatis V, Sihlimiri P, Kotsonis H, Iliadis A, et al. Pulmonary embolism after snake bite in a child with Diamond-Blackfan anemia. *J Pediatr Hematol Oncol.* 2011;33(1):68-70.
5. Lin CL, Lin CL, Tzeng SL, Chung WS. Aplastic anemia and risk of deep vein thrombosis and pulmonary embolism: A nationwide cohort study. *Thromb Res.* 2017;149:70-5.
6. Keel SB, Scott A, Sanchez-Bonilla M, Ho PA, Gulsuner S, Pritchard CC, et al. Genetic features of myelodysplastic syndrome and aplastic anemia in pediatric and young adult patients. *Haematologica.* 2016;101(11):1343-50.
7. Ramiz S, Rajpurkar M. Pulmonary Embolism in Children. *Pediatr Clin North Am.* 2018;65(3):495-507.
8. Rajpurkar M, Biss T, Amankwah EK, Martinez D, Williams S, Van Ommen CH, et al. Pulmonary embolism and in situ pulmonary artery thrombosis in paediatrics. A systematic review. *Thromb Haemost.* 2017;117(6):1199-207.
9. Cha SI, Choi KJ, Shin KM, Lim JK, Yoo SS, Lee J, et al. Clinical characteristics of pulmonary embolism with concomitant pneumonia. *Blood Coagul Fibrinolysis.* 2016;27(3):281-6.
10. Raman R, Ramanagoudr-Bhojappa R, Dhinoja S, Ramaswami M, Carrington B, Jagadeeswaran P, et al. Pancytopenia and thrombosis defects in zebrafish mutants of Fanconi anemia genes. *Blood Cells Mol Dis.* 2022;93:102640.



Notre formule la plus avancée

Développée pour être combinée **avec et après l'allaitement**



8 fois moins de risque de coliques¹

Grâce à notre combinaison unique de pré-* et postbiotiques**



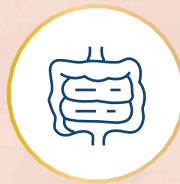

Tolérance gastro-intestinale facile¹⁻⁵



Selles molles proches de celles de bébés allaités⁶⁻⁷

Grâce au β -palmitate et prébiotiques scGOS:lcFOS (9:1)



125 ANS
DE RECHERCHE

Sans huile de palme ajoutée

Emballage recyclable



Important : L'allaitement maternel est l'alimentation idéale pour les bébés. Informations exclusivement réservées au corps (para)médical.
*scGOS/lcFOS (9:1) ** Nos postbiotiques sont le résultat de notre processus de fermentation unique. Références: **1.** Rodriguez-Herrera A, et al. Nutrients, 2019;11(7):1530. **2.** Miles AM & Calder PC. Nutr Res, 2017;44:1-8. **3.** Bronsky J, et al. JPGN, 2019;68:742-60. **4.** Delplanque B, et al. JPGN, 2015;61:8-17. **5.** Kennedy K, et al. Am J Clin Nutr, 1999;70:920-7. **6.** Rodriguez-Herrera A, et al. JPGN, 2016a;62: Abstract G-P-230.422. **7.** Havlicekova Z, et al. Nutrition Journal, 2016;15:28 - E.R.: Danone Belux S.A. - Quai des Usines 160 - 1000 Bruxelles

Case report

Multifocal Invasive Group A Streptococcus Infection in a Previously Healthy 17-Month-Old Child: A Rare Case Report

Ysaline Marchione, Marc Hainaut

CHU Saint-Pierre, Department of Pediatrics, Université Libre de Bruxelles, Brussels, Belgium.

ysaline.marchione@ulb.be

Keywords

Group A β -hemolytic *Streptococcus*; urinary tract infection; multifocal infection; case report.

Abstract

Group A β -hemolytic *Streptococcus* is a highly pathogenic organism with multiple virulence factors enabling it to invade a wide range of sterile sites. Multifocal dissemination of infection is not uncommon. However, urinary tract infection is very rarely reported.

We describe an atypical case of a 17-month-old boy in whom a streptococcal urinary tract infection delayed the diagnosis of a multifocal invasive infection with more classic joint involvement.

Case Report

Group A β -hemolytic *Streptococcus* (GAS), also known as *Streptococcus pyogenes*, is a human-restricted gram-positive bacterium that colonizes epithelial surfaces. It can lead to asymptomatic carriage or cause a wide spectrum of clinical presentations ranging from local infections such as pharyngitis to invasive disease including streptococcal toxic shock syndrome (STSS) (1). Indeed, this pathogenic organism possesses multiple virulence factors that allow it to invade many sterile sites (2). Invasive group A streptococcal infection (iGAS) is defined by the isolation of GAS from a normally sterile body site (3). iGAS can manifest as bacteremia without focus, severe pneumonia, osteoarticular infection, endocarditis, meningitis, necrotizing fasciitis, STSS, etc. However, urinary tract infections (UTI) due to GAS are exceptionally reported. Necrotizing fasciitis and STSS are both associated with the production of exotoxins that act superantigens inducing an exaggerated immune response resulting in a severe clinical picture (1,4,5). Over the past forty years, the incidence and severity of iGAS has steadily increased worldwide (1,2). Although it can affect individuals of all ages, the highest rates are found in children under the age of 5 and adults over the age of 60 (1,5,6). The clinical manifestations of iGAS in children differ from those in adults. Pediatric patients have a lower rate of STSS and necrotizing fasciitis. Osteoarticular infections are uncommon but, in contrast, more frequent than in adults, accounting for 4.5% to 24% of pediatric patients with iGAS (1,4,5). Most cases of iGAS occur in otherwise healthy children without chronic conditions. The main points of entry are the respiratory tract and the skin (6). Surgical wounds, skin lesions and chickenpox are therefore some of the known predisposing risk factors, although nearly half of affected children have none (5,6). The overall case fatality rate for iGAS is 8-19%, corresponding to an estimated 160,000 deaths per year worldwide and it rises to nearly 50% when the infection is complicated by a STSS (4,6,7,8). In all studies, the mortality rate in children is at least half that of adults (1,5,7,8). However, iGAS is often severe in children, accounting for approximately 40% of intensive care unit admissions (5).

We present the case of a previously healthy 17-month-old boy who developed an iGAS with an unusual multifocal presentation: upper urinary tract infection, hip arthritis and bacteremia.

Case presentation

A 17-month-old boy presented to the emergency department with a 2 day history of fever up to 39.6°C and intermittent episodes of vomiting.

Since the previous day, his general condition had deteriorated with a decreased feeding and avoidance of standing and walking. He had no contributing medical history other than recurrent acute otitis media. His vaccinations were up to date. Vital signs were within normal limits (heart rate = 137 bpm, oxygen saturation = 96%, blood pressure = 101/70 mmHg). On physical examination, the toddler was pale, with pharyngeal erythema and showed signs of discomfort. He refused to stand up, remaining in a sitting position. Mobilization of both hips appeared to be painful, but without range of motion limitation, joint swelling, warmth or erythema. Laboratory tests revealed a severe inflammatory syndrome (white blood cell (WBC) count = 32.12 x10e9/L with an absolute neutrophil count = 25.6 x10e9/L and C-reactive protein = 359 mg/L). A urine sample obtained by transurethral bladder catheterization showed leukocyturia with >800 WBC/ μ L. The patient was admitted and started on intravenous antibiotics with temocillin 50 mg/kg/day in 2 doses, given the diagnosis of urinary tract infection. The day after admission, a limp in the left lower limb was noted. In contrast to the previous day, the patient had now markedly restricted range of motion of the left hip, but still no associated local signs of inflammation. Ultrasound imaging confirmed a left hip joint effusion, and an evacuating joint aspiration was promptly performed. The macroscopic purulent appearance and the microscopic analysis of the synovial fluid were consistent with bacterial arthritis. Therefore, on the first day of hospitalization, the antibiotic therapy was changed to a broad-spectrum antibiotic, ceftriaxone 100mg/kg/day in a single dose. The patient became afebrile on the same day. Blood, urine and joint fluid cultures all showed the presence of *Streptococcus pyogenes*, leading to the final diagnosis of multifocal iGAS with bacteremia, upper urinary tract infection, and left hip arthritis. Antibiotic susceptibility testing revealed that the bacterium was susceptible to penicillin-G, erythromycin, clindamycin, levofloxacin and vancomycin. On the third day of hospitalization, the patient was switched from broad-spectrum antibiotic coverage with ceftriaxone to dual therapy with intravenous amoxicillin (200mg/kg/day in 4 doses) and clindamycin (30mg/kg/day in 3 doses). Despite the absence of hemodynamic instability, a potentially toxic erythematous rash developed, justifying the addition of clindamycin without requiring intravenous immunoglobulin. The patient's gait gradually improved, albeit with a residual limp. Magnetic resonance imaging of the left lower extremity performed on the ninth day of hospitalization showed no osteomyelitis associated with septic arthritis. Abdominal ultrasound showed no deep focus of infection between the bladder and the left hip

and no urinary tract abnormalities were found on abdominal ultrasound. Laboratory tests gradually returned to normal, and a baseline immune blood workup was unremarkable. On the 10th day of hospitalization, after 7 days of intravenous antibiotic therapy with amoxicillin and clindamycin, considering the criteria of clinical improvement and resolution of the inflammatory syndrome, oral amoxicillin (100mg/kg/day) was continued for 14 days, while clindamycin was discontinued. At the two-month follow-up visit, the limp was completely resolved.

Discussion

Since the mid-1980s, iGAS has increased in incidence and severity worldwide. It may be partly attributed to the emergence of new virulent strains (1,9). In high-income countries, the reported annual incidence ranges from 1.6 to 3.8/100,000 (6,8). This is at least two to three times higher than the incidence of invasive meningococcal disease in Europe. Indeed, due to the development of vaccines against childhood pathogens such as *Neisseria meningitidis* and their introduction into immunization programs, iGAS has become an emerging cause of severe infection in children (7). After a period of reduced incidence related to the lockdown during the COVID-19 pandemic in 2020-2021, several European countries have reported a new increase in the number of iGAS cases since September 2022, especially in children younger than 10 years (10).

In our case of multifocal iGAS, although bacteremia and arthritis are classic manifestations, UTI is exceptionally reported. In children, we found only one observational study conducted in Kenya from 1998 to 2011 that revealed that UTI could be one of the manifestations of iGAS, identifying 6 patients with UTI among 369 cases of pediatric iGAS (4). In addition, the propensity of GAS to disseminate to multiple sites can complicate management. In our patient, because of the early diagnosis of upper UTI on admission, the clinical signs of limping, highly suspicious for osteoarticular infection, were ignored and delayed the diagnosis and appropriate treatment of hip arthritis (i.e., joint cavity drainage and appropriate antibiotic therapy).

The adjunction of an antitoxin antibiotic such as clindamycin to conventional beta-lactam therapy is widely recommended in the literature for the treatment of iGAS, particularly in case of necrotizing fasciitis, STSS or clinical signs suggestive of toxin production (rash, gastrointestinal signs, hemodynamic disturbances) (9,11). In our patient, the addition of clindamycin was justified by the appearance of an erythematous-macular rash, which raised concern of a toxic rash. Clindamycin is a lincosamide that inhibits protein synthesis and thus exotoxin production. Compared to penicillin, in addition to its antitoxin activity, clindamycin has a superior post-antibiotic effect, better tissue penetration and activity against bacteria in stationary phase, so it is not affected by inoculum size or growth stage (9). However, clindamycin should not be used alone as a small proportion of GAS are resistant to it (5-10% in Belgium but almost 30% in the USA), whereas there is no resistance to penicillin to date (1,2). Nevertheless, GAS strains with unusually high minimum inhibitory concentrations for ampicillin and amoxicillin have recently been reported in the United States, although they are still clinically susceptible to β -lactams (12). The optimal total duration of antibiotic therapy for iGAS is unclear because data are limited. Without specifying the minimum intravenous duration, most authors recommend a minimum of 10 to 14 days of treatment, to be tailored to each patient's situation. The occurrence of septic arthritis in our patient's clinical picture explains the total duration of amoxicillin treatment of 21 days. Intravenous immunoglobulins are generally recommended for all hemodynamically unstable patients and/or patients admitted to intensive care and/or those with STSS or necrotizing fasciitis (9,11). Since our case did not meet any of its severity criteria, immunoglobulins were not required. There is no international consensus regarding secondary chemoprophylaxis for contacts. In a systematic review published by Laho et al. in 2021, the authors recommend prophylaxis with first-generation cephalosporins for all household members of the patients and for contacts at high risk of complications related to iGAS (11).

Conclusion

Given its increasing incidence and severity, early recognition of iGAS is imperative to ensure prompt and appropriate treatment. However, the initial clinical presentation is often non-specific, may even be unusual and plurifocal as in our patient, and therefore challenging to diagnose. Despite decades of research, the development of an effective vaccine for the prophylaxis of GAS infections remains a major issue and has been declared a priority by the World Health Organization (WHO) in 2018 (13).

Conflict of interest

The authors have no conflicts of interest to declare.

REFERENCES

1. Canetti M, Carmi A, Paret G, Goldberg L, Adler A, Amit S, et al. Invasive Group A Streptococcus Infection in Children in Central Israel in 2012–2019. *Pediatr Infect Dis J*. 2021 Jul;40(7):612–6.
2. Brouwer S, Rivera-Hernandez T, Curren BF, Harbison-Price N, De Oliveira DMP, Jespersen MG, et al. Pathogenesis, epidemiology and control of Group A Streptococcus infection. *Nat Rev Microbiol*. 2023 Jul;21(7):431–47.
3. Miller KM, Lamagni T, Cherian T, Cannon JW, Parks T, Adegbola RA, et al. Standardization of Epidemiological Surveillance of Invasive Group A Streptococcal Infections. *Open Forum Infect Dis*. 2022 Sep 15;9(Supplement_1):S31–40.
4. Seale AC, Davies MR, Anampiu K, Morpeth SC, Nyongesa S, Mwarumba S, et al. Invasive Group A Streptococcus Infection among Children, Rural Kenya. *Emerg Infect Dis*. 2016 Feb;22(2):224–32.
5. Thielemans E, Oliver J, McMinn A, Baker C, Britton PN, Clark J, et al. Clinical Description and Outcomes of Australian Children With Invasive Group A Streptococcal Disease. *Pediatr Infect Dis J*. 2020 May;39(5):379–84.
6. Martin J, Murchan S, O'Flanagan D, Fitzpatrick F. Invasive Group A streptococcal disease in Ireland, 2004 to 2010. *Eurosurveillance* [Internet]. 2011 Oct 13 [cited 2022 Aug 1];16(41). Available from: <https://www.eurosurveillance.org/content/10.2807/ese.16.41.19988-en>.
7. Lithgow A, Duke T, Steer A, Smeesters PR. Severe group A streptococcal infections in a paediatric intensive care unit: Severe group A streptococcal infections. *J Paediatr Child Health*. 2014 Sep;50(9):687–92.
8. Nelson GE, Pondo T, Toews KA, Farley MM, Lindegren ML, Lynfield R, et al. Epidemiology of Invasive Group A Streptococcal Infections in the United States, 2005–2012. *Clin Infect Dis*. 2016 Aug 15;63(4):478–86.
9. Walker MJ, Barnett TC, McArthur JD, Cole JN, Gillen CM, Henningham A, et al. Disease Manifestations and Pathogenic Mechanisms of Group A Streptococcus. *Clin Microbiol Rev*. 2014 Apr;27(2):264–301.
10. World Health Organization, Increase in Invasive group A streptococcal infections in children among children in Europe, including fatalities [Internet]. 2022 Dec 12 [cited 2023 May 02]. Available from: <https://www.who.int/europe/news/item/12-12-2022-increase-in-invasive-group-a-streptococcal-infections-among-children-in-europe--including-fatalities>.
11. Laho D, Blumental S, Botteaux A, Smeesters PR. Invasive Group A Streptococcal Infections: Benefit of Clindamycin, Intravenous Immunoglobulins and Secondary Prophylaxis. *Front Pediatr*. 2021 Aug 20;9:697938.
12. Chochua S, Metcalf B, Li Z, Mathis S, Tran T, Rivers J, et al. Invasive Group A Streptococcal Penicillin Binding Protein 2x Variants Associated with Reduced Susceptibility to β -Lactam Antibiotics in the United States, 2015–2021. *Antimicrob Agents Chemother*. 2022 Sep 20;66(9):e00802-22.
13. World Health Organization. Rheumatic fever and rheumatic heart disease. Report by the Director General. Seventy-First World Health Assembly. [Internet]. 2018 May 26 [cited 2023 May 02]. Available from: https://apps.who.int/gb/ebwha/pdf_files/WHA71/A71_R14-en.pdf.

Juvenile trabecular ossifying fibroma in an 12 year old patient, a case report

Mara Lahr^{a,b}, Marc Servais^c, Jean-Evrard Cabay^d, Eugène Mutijima Nzaramba^e, Marie-Françoise Dresse^{a,b}, Claire Geurten^a

^a Department of Pediatrics, Centre Hospitalier Universitaire de Liège, Liège, Belgium

^b Université de Liège, Liège, Belgium

^c Department of Otorhinolaryngology, Centre Hospitalier Régional de la Citadelle, Liège, Belgium

^d Department of Radiology, Centre Hospitalier Régional de la Citadelle, Liège, Belgium

^e Department of Anatomopathology, Centre Hospitalier Universitaire de Liège, Liège, Belgium

lahr.mara@gmail.be

Keywords

Juvenile ossifying fibroma ; Trabecular ossifying fibroma ; Benign fibro-osseous tumors.

Abstract

Juvenile ossifying fibroma (JOF) is one of the rarest entities within the very heterogeneous and large group of benign fibro-osseous tumors. It is often diagnosed in the first two decades of life, is usually asymptomatic, and affects males and females equally. JOF commonly arises in the mandibular or maxillary region and has a particularly aggressive behavior, characterized by rapid growth and a high risk of recurrence (estimated at 20-50%). Surgical enucleation, followed by curettage and/or osteotomy remains the mainstay of treatment.

Case Report

A 12-year-old boy presented for investigation of a painful mandibular mass noted after minor trauma to the mandible. The patient was afebrile and there was no evidence of infection. His past medical history was uneventful. Physical examination confirmed an inferior-lateral right mandibular mass that was firm and nonmobile, without skin lesions. Full mouth opening was prevented by the lesion, thus solid food intake was compromised.

Blood tests showed no evidence of inflammation. Serological screening was negative. A CT scan of the mandible showed an encapsulated formation of approximately 5 cm in width, located within the right ascending branch of the lower mandible, facing the dental root 48. MRI showed no evidence of bone destruction. An FDG PET-CT showed hyperavidity of the lesion with a suspicious adenopathy in level IIa (upper jugular nodes), homolaterally (Figure 1 and 2).

A biopsy was performed and revealed a tumoral structure with osteogenic differentiation and lamellar osteoid matrix, amidst a disrupted osteoblastic and connective structure. Histology was consistent with a juvenile trabecular ossifying fibroma.

Conservative surgical endobuccal resection was performed, followed by 6 weeks of maxillomandibular block to optimize bone consolidation (Figure 3).

Full mandibular mobility and masticatory forces were regained after removal of the consolidation block.

However, the 12 month follow-up MRI showed clear signs of relapse in the lower right mandible. The CT scan confirmed the presence of multiple tumoral lesions located within the right posterior mandible and possibly the coronoid process.

Considering the extent of the lesion and the short remission period, curettage was not considered an appropriate option. A radical resection of the posterior mandible, including the condylar process, is planned. Reconstruction will be performed with a fibular graft.

Discussion

Juvenile ossifying fibroma (JOF) is a rare benign entity belonging to the group of fibro-osseous tumors. JOF has a clinically more aggressive nature and a high recurrence rate compared to a conventional ossifying fibroma generally seen in adults (1,2). The underlying molecular mechanisms remain largely unknown (1,3).

There are two histological subtypes of JOF: the trabecular and the psammomatoid JOF (1-4).

The trabecular subtype is characterized by a cellular fibrous stroma composed of spindled fibroblast cells with a lamellar osteoid matrix without osteoblastic rimming and immature bony trabeculae surrounded by plump osteoblasts (1,4,5). Trabecular JOF affects the craniofacial bones, predominantly the jaw (1,5).

In contrast, the psammomatoid subtype contains cellular fibroblastic stroma with curved and spherical ossicles (1,2,4,5). Psammomatoid JOF more commonly involves the paranasal sinuses and the periorbital region (2,5).

Figure 1: Head and neck MRI T1 with fat suppression and contrast (Gadolinium).

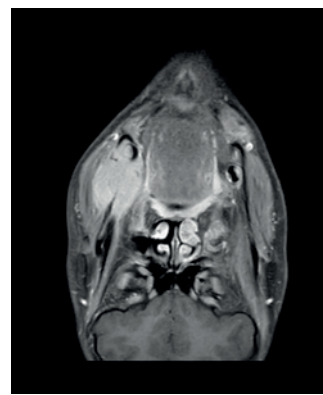

Figure 2: FDG PET-CT.



Figure 3: Post Surgery X Ray.



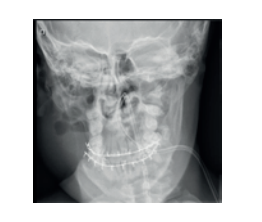

Trabecular JOF is generally found in younger patients (< 15 years) compared to psammomatoid JOF (mean age 16-33 years) (2,3,5,6). There doesn't seem to be a gender predilection, although some studies describe a male:female ratio of 3:2 (1-4).

Clinical presentation is silent in most cases. Dental displacement and indolent swelling are often described (1,2,3,5). Nasal obstruction, ptosis or exophthalmos may be found in paranasal or periorbital locations.

In some cases, previous trauma is associated with JOF (1).

Although JOF is often locally aggressive and prone to recurrence (estimated 20-50% recurrence rate), malignant transformation to sarcoma has not been reported so far (2,3). Even though the lesions are usually well demarcated, their rapid growth and its osteolytic nature with cortical thinning may mimic malignant entities such as sarcoma, hematopoietic neoplasms, secondary metastasis or odontogenic tumors (3,6,7).

The lesions often present as unilocular mixed lesions, with radiolucent and radiopaque entities (1,2). The cortical outline remains intact, although cortical thinning may be seen (3,5).

Clinical, histological and radiological features assist the clinician in differentiating a malignant lesion from a benign lesion. An overview of the differential diagnosis can be found in the Appendix.

There is no consensus regarding optimal treatment. Enucleation and curettage with peripheral ostectomy remains the main first-line treatment strategy (1,6). Second line treatment consists of hemimaxillectomy and peripheral resection (8). In some cases bone grafting is required for

reconstruction. This procedure is particularly challenging in the pediatric population, as bone growth is still ongoing.

In most studies, there doesn't seem to be a difference in outcome between limited or extensive surgery (1). However, some studies have reported lower recurrence rates after complete resection (5,8). Because osteotomy has a much higher morbidity rate, it remains the second treatment choice (5,8).

Patients often face a long rehabilitation process with prolonged maxillomandibular block, esthetic challenges and articular mandibular dysfunction leading to feeding difficulties.

Conclusion

JOF is a benign fibro-osseous tumor without potential of malignant transformation. Still, its rarity and its silent presentation can make diagnosis challenging. Differential diagnosis with odontogenic tumors, sarcoma, hematopoietic neoplasms, Langerhans cell histiocytosis or secondary metastasis is important. Surgical resection is the mainstay of treatment, although harboring its own challenges, such as aggressive surgery, sometimes requiring bone grafting, an high local recurrence rates. These features contribute to increase JOF's potential morbidity. Long-term follow-up is strongly recommended (1).

Conflict of interest

The authors have no conflict of interest to declare with regard to the subject discussed in this manuscript.

APPENDIX: Recapitulative chart of the differential diagnosis.

	Sex Ratio	Age	Radiological features	Histological features	Treatment	Prognosis
Juvenile ossifying fibroma	No gender predilection	< 15 years	Osteolytic nature with cortical thinning	Trabecular or psammomatoid type	Enucleation/curettage or peripheral ostectomy	High recurrence rate: 20-50%
Ossifying Fibroma	9:5 female:male ratio	Mostly adults, 20-40 years	Mixed radiolucent / radiopaque lesion	Trabeculae of woven bone lined by active osteoblasts	Enucleation/curettage or peripheral ostectomy	Very rare recurrence
Langerhans cell histiocytosis	2:3 male:female ratio	Children < 15 years, often 1-4 years	Osteolytic lesion with irregular margin	Clonal proliferation of Langerhans Cells	Surgical curettage / systemic chemotherapy / corticosteroids	- Depending on initial site - Unisystemic or multisystemic lesion
Osteoblastoma	Male predilection	Adults, often 20-30 years	Mixed radiopaque and radiolucent lesion	Bony trabeculae lined by osteoblasts	Surgical Excision (+ Radiotherapy)	Recurrence rate: up to 20%
Osteosarcoma	Male predilection	Adults, often 30-40 years	Osteolytic and osteogenic nature with cortical destruction	Immature osteoid formation: proliferation of neoplastic mesenchymal cells with spindle shaped, epithelioid, or plasmacytoid appearance	- Ablative surgery - Adjuvant chemotherapy - Adjuvant radiotherapy	5 year survival rate of 65%
Odontogenic tumors	9:7 male:female ratio	Mean age 11.6 years	Radiolucent lesion	Fibromyxoid tissue with variable cellularity surrounded by a cuboidal to columnar odontogenic epithelium	Excision / enucleation	No reports of recurrence
Hodgkin Lymphoma	Male preponderance 3:1	Peak in 4th decade, but affects also children	FDG/PET-CT MRI with increased T2 signal	Presence of Hodgkin/Reed Sternberg cells	Radiotherapy/chemotherapy	Ten year survival 80-99%
Non Hodgkin Lymphoma	Male predilection	Average age of 65 years (Several types mostly in children like Burkitt's Lymphoma)	FDG/PET-CT MRI with increased T2 signal	Absence of Hodgkin/Reed Sternberg cells	Radiotherapy/chemoimmunotherapy	5 year survival rate of 72,7%
Fibrous Dysplasia	Slight female predilection	Mean age 20 years	CT Scan: - Radiodense lesion with ground glass appearance - Radiolucent/cystic lesion	Cellular fibrous connective tissue with irregular bony trabeculae	- Surgical resection - Bisphosphonates - « Wait and see »	Recurrence rate: up to 84%

REFERENCES

1. Hemmati P, Dearani JA, Daly RC, King KS, Ammash NM, Cetta F, et al. Early Outcomes of Cardiac Surgery in Patients with Noonan Syndrome. *Semin Thorac Cardiovasc Surg.* 2019;31(3):507-13.
2. Seifi S, Foroghi R, Rayyani A, Kiani M, Mohammadi MR. Juvenile trabecular ossifying fibroma—a case report. *Indian J Surg Oncol.* 2018;9(2):260–4. doi:10.1007/s13193-018-0759-1.
3. Malathi N, Radhika T, Thamizhchelvan H, Ravindran C, Ramkumar S, Giri G, et al. PSAMMOMATOID juvenile ossifying fibroma of the jaws. *J Oral Maxillofac Pathol.* 2011;15(3):326. doi:10.4103/0973-029x.86710.
4. Sultan AS, Schwartz MK, Caccamese JF, Papadimitriou JC, Basile J, Foss RD, et al. Juvenile trabecular ossifying fibroma. *Head Neck Pathol.* 2017;12(4):567–71. doi:10.1007/s12105-017-0862-6.
5. Slootweg PJ, Panders AK, Koopmans R, Nikkels PG. Juvenile ossifying fibroma. an analysis of 33 cases with emphasis on histopathological aspects. *J Oral Pathol and Med.* 1994;23(9):385–8. doi:10.1111/j.1600-0714.1994.tb00081.x.
6. Chrcanovic BR, Gomez RS. Juvenile ossifying fibroma of the jaws and paranasal sinuses: A systematic review of the cases reported in the literature. *Int J Oral Maxillofac Surg.* 2020;49(1):28–37. doi:10.1016/j.ijom.2019.06.029.
7. Harishankar S, Chandra Hj, Krishna V, Tahir M. Juvenile aggressive ossifying fibroma. *Natl J Maxillofac Surg.* 2022;13(4):183. doi:10.4103/njms.njms_70_18.
8. Osunde O, Iyogun C, Adebola R. Juvenile aggressive ossifying fibroma of the maxilla: A case report and review of the literature. *Ann Med Health Sci Res.* 2013;3(2):288. doi:10.4103/2141-9248.113685.
9. Titinchi F. Juvenile ossifying fibroma of the maxillofacial region: Analysis of Clinico-pathological features and Management. *Med Oral Patol Oral Cir Bucal.* 2021; doi:10.4317/medoral.24592.

COMPLEMENTARY REFERENCES FOR THE APPENDIX

1. McCarten KM, Nadel HR, Shulkin BL, Cho SY. Imaging for diagnosis, staging and response assessment of hodgkin lymphoma and non-Hodgkin Lymphoma. *Pediatr Radiol.* 2019;49(11):1545–64. doi:10.1007/s00247-019-04529-8
2. Krooks J, Minkov M, Weatherall AG. Langerhans cell histiocytosis in children. *J Am Acad Dermatol.* 2018;78(6):1047–56. doi:10.1016/j.jaad.2017.05.060
3. Mirmohammad Sadeghi H, Karimi A, Derakhshan S, Aminishakib P, Parchami K. Conventional osteosarcoma of the mandible: Report of a rare case. *Clin Case Rep.* 2021;9(9). doi:10.1002/ccr3.4843
4. Krishnan S, Krishna VK, Periasamy S, Kumar SP, Krishnan M. A rare case of benign osteoblastoma of the mandible. *Cureus.* 2022; doi:10.7759/cureus.25799
5. Petrovic I, Ahmed ZU, Hay A, Rosen EB, Lu C, Hameed M, et al. Sarcomas of the mandible. *J Surg Oncol.* 2019; doi:10.1002/jso.25477
6. Gonuguntla S, Nama R, Vanajakshi C, Mandadi S, Madireddy J. Osteoblastoma of mandible in Child: A case report. *J Pharm Bioallied Sci.* 2020;12(5):640. doi:10.4103/jpbs.jpbs_100_20
7. Bologna-Molina R, Pereira-Prado V, Sánchez-Romero C, González-González R, Mosqueda-Taylor A. Primordial odontogenic tumor: A systematic review. *Med Oral Patol Oral Cir Bucal.* 2020; doi:10.4317/medoral.23432
8. Brown JM, Steffensen A, Trump B. Clinical features and overall survival of osteosarcoma of the mandible. *Int J Oral Maxillofac Surg.* 2023;52(5):524–30. doi:10.1016/j.ijom.2022.10.005
9. Faustino IS, Fernandes PM, Pontes HA, Mosqueda Taylor A, Santos Silva AR, Vargas PA, et al. Langerhans cell histiocytosis in the oral and maxillofacial region: An update. *J Oral Pathol and Med.* 2021;50(6):565–71. doi:10.1111/jop.13207
10. Padmanaban K, Kamalakaran A, Raghavan P, Palani T, Rajiah D. Langerhans cell histiocytosis of the mandible. *Cureus.* 2022; doi:10.7759/cureus.28222
11. Thandra KC, Barsouk A, Saginala K, Padala SA, Barsouk A, Rawla P. Epidemiology of non-hodgkin's lymphoma. *Medical Sciences.* 2021;9(1):5. doi:10.3390/medsci9010005
12. Kesavan M, Eyre TA, Collins GP. Front-line treatment of high grade B cell Non-Hodgkin Lymphoma. *Curr Hematol Malig Rep.* 2019;14(4):207–18. doi:10.1007/s11899-019-00518-8
13. Triantafyllidou K, Venetis G, Karakinaris G, Iordanidis F. Ossifying fibroma of the jaws: A clinical study of 14 cases and review of the literature. *Oral Surg Oral Med Oral Pathol Oral Radiol.* 2012;114(2):193–9. doi:10.1016/j.tripleo.2011.07.033
14. Dalle Carbonare M, Manisali M. Surgical management of syndromic versus non-syndromic craniofacial fibrous dysplasia: A systematic review and meta-analysis. *Br J Oral Maxillofac Surg.* 2022;60(9):1166–75. doi:10.1016/j.bjoms.2022.06.002
15. Chandavarkar V, Patil P, Bhargava D, Mishra M. A rare case report of Craniofacial Fibrous Dysplasia. *J Oral Maxillofac Pathol.* 2018;22(3):406. doi:10.4103/jomfp.jomfp_21

Pseudomonas aeruginosa skin infections in two immunocompetent children under one year of age

Charlotte Dupriez^{a,b,c}, Marine Creuven^b, Christelle Christiaens^b, Vincent Bernier^a

^a Pediatric Dermatology, Department of Pediatrics, CHC-Montlégia, Liège, Belgium

^b Pediatric Infectious Diseases, Department of Pediatrics, CHC-Montlégia, Liège, Belgium

^c Complementary Master in Pediatrics, Catholic University of Louvain (UCL), Brussels, Belgium

charlotte.dupriez@student.uclouvain.be

Keywords

Pseudomonas aeruginosa, ecthyma gangrenosum, panniculitis, neutropenia.

Abstract

We describe two cases of *Pseudomonas aeruginosa* skin infections in immunocompetent children, both following viral infections. The first one presented with fever and erythematous cutaneous nodules that enlarged and developed into abscesses. Biopsy of a nodule revealed panniculitis with *P. aeruginosa*. The second case presented with deep necrotic inguinal ulcers consistent with ecthyma gangrenosum. These two presentations are rare conditions in healthy infants without bacteremia. This report aims to answer questions such as the source of the contamination, the usefulness of the antibiotics or surgical drainage in the treatment, and the association of leukopenia with infection or immunodeficiency.

Introduction

Pseudomonas aeruginosa is a ubiquitous, aerobic, gram-negative bacillus that preferentially thrives in moist environments (1). The primary condition for a *P. aeruginosa* infection is to be colonized. After that, several conditions must be present such as a huge bacterial load, virulence factors (adhesion, antibiotic resistance, biofilm formation, secretion of toxins and enzymes), or an immune deficiency (transient or permanent). *P. aeruginosa* is frequently reported in cutaneous infections, more often in primary infections, by contact with a damaged skin or skin maceration, as seen in conditions such as pyoderma, folliculitis, bathtub contact, intertrigo, but also in secondary infections by blood dissemination in immunocompromised patients, such as in ecthyma gangrenosum (EG), a necrotic ulcerating skin lesion (1). Recently, however more cases have been reported in immunocompetent children (2). Although ecthyma gangrenosum is a well-described entity, a case of nodular *P. aeruginosa* panniculitis in an immunocompetent child without bacteremia has never been described in the literature so far.

Cases Reports

We report a 6-month-old girl with a 3-day history of fever and bronchitis. She presented with three erythematous cutaneous nodules on the right arm and left leg (Figure 1A). A blood analysis revealed a C-reactive protein (CRP) level of 177.1 mg/L [N < 5.0 mg/L] with hyperleukocytosis. The next day, the number of nodules increased to eight. Systemic antibiotherapy was started for suspected cutaneous bacterial infection, first with intramuscular ceftriaxone for two days due to lack of easy venous access, then with intravenous amoxicillin plus clavulanic acid for nine days. The neutrophil count dropped to 1590/mm³ [N 6000-17500/mm³], while the CRP level decreased. In the following days, the nodules evolved into clinical, ultrasound-documented abscesses with a dark erythematous central aspect and painful fluctuation. On the seventh day, the skin began to peel (Figure 1B). Biopsy of a nodule showed panniculitis with pus, leukocyte infiltrate, and culture showed massive growth

Figure 1: A. The nodule on the right arm at admission. / B. New nodules appeared the next day on the left arm and began to peel 7 days after admission.



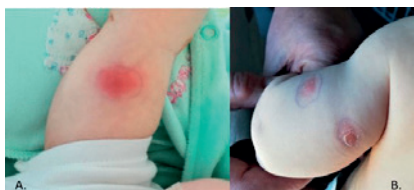

Figure 2: inguinal ulcerative necrotic lesions. Left ulcer close-up view.



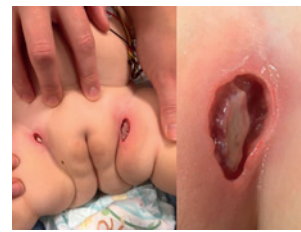

Figure 3: healing status at the time of discharge.



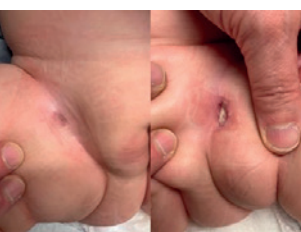

of *P. aeruginosa*. Surgical punctures of the other abscesses also drained pus with positive *P. aeruginosa* cultures. The child recovered rapidly. On day 10, systemic antibiotics were discontinued and oral ciprofloxacin was started for two weeks. Repeated blood cultures were negative. An extensive workup did not reveal any deep infectious damage (cardiac and abdominal ultrasound, bone scintigraphy). Humoral immunity (dosage of all types and subtypes of immunoglobulins) and cellular immunity (dosage and types, subtypes of lymphocytes) were normal. The child experienced a progressive decrease of abscesses with and after antibiotics. An uneventful second decrease in the neutrophil count was noted after one month (minimal at 260/mm³), but later it remained steadily normal, and complete cutaneous healing was noted after three months.

The second case is a 10-month-old girl who presented to the pediatric emergency department with a 4-day history of fever and two inflammatory necrotic lesions on both inguinal folds. She had a recent history of bronchiolitis and right otitis media. The cutaneous lesions rapidly progressed to deep ulcers with inflammatory margins and fibrin deposition (Figure 2). Blood samples initially showed an elevated CRP level (167 mg/L) and a decreased neutrophil count (940/mm³). Cellular immunity (dosage and types, subtypes of lymphocytes) and humoral immunity (dosage of all types and subtypes of immunoglobulins) were normal. Nitroblue tetrazolium blood test was unremarkable. Blood cultures remained negative. Ulcer swab cultures grew *P. aeruginosa* and confirmed the diagnosis of ecthyma gangrenosum. Piperacillin and tazobactam were administered intravenously for 10 days, and ciprofloxacin was continued per os until ulcer swab cultures were negative. Wound management consisted of physiologic solution cleansing, alginate foam, and silver dressing. Both ulcers healed completely within one month (Figure 3). Neutrophil counts remained consistently normal after discharge.

Discussion

Our two cases are similar in that they were immunocompetent children who had a viral infection prior to the *P. aeruginosa* skin infection and both developed mild neutropenia. They hadn't received antibiotics before and they didn't have sepsis or bacteremia proven by a positive blood culture.

In the first case, the eruption could be mistaken for erythema nodosum, but this hypersensitivity reaction is usually located on the lower limbs. It belongs to a broader group of cutaneous manifestations called panniculitis. Panniculitis is characterized by inflammation of the subcutaneous adipose tissue. It can be associated with infections, enzymatic disorders, post-steroid, malignant, lipoatrophic, physiological agents (cold panniculitis, injections, blunt trauma), subcutaneous fat necrosis of the newborn, sclerema neonatorum, selected syndromes (H syndrome, CANDLE syndrome) (3). When panniculitis is due to bacterial infection, a neutrophilic infiltrate is found throughout the fat lobules, sometimes extending into the dermis, and very often developing into an abscess. In erythema nodosum, the inflammation is localized in the septa of the hypodermis. Differential diagnosis with erythema nodosum or other causes of panniculitis can be challenging before evolution to abscess (4). Bacterial panniculitis may be caused directly by contamination in close proximity (an infected skin wound or a device containing a contaminated fluid) or by hematogenous spread (bacteremia) (4). Most cases of nodular panniculitis due to *P. aeruginosa* presented with bacteremia and in immunocompromised patients (5,6,7). Three cases of nodular panniculitis in the adult population have been reported in the absence of bacteremia but with the presence of an infected skin defect in close proximity (6). In our case, the child did not have a skin-breaking lesion before the appearance of the nodules. Given the presence of disseminated lesions, we postulate a blood, intestinal, or respiratory route rather than a cutaneous source. We therefore searched for an external source of *P. aeruginosa* contamination, but found none at home in the plastic bathtub, the tap used for filling, the aerosol mask and connector used for bronchitis treatment, and the "Babycook" device. However, the aerosol mask and connector were tested after being properly washed by the mother. Her twin brother and the family did not have any skin lesions. Azapagasi et al. described a case of sepsis associated with subcutaneous nodules rapidly progressing to ecthyma gangrenosum in a 6-month-old infant with bilateral otitis media (5). In our case, the immune defense of the child, a transient, undetectable bacterial entry with less virulent associated factors could explain the less aggressive local evolution and the absence of ecthyma gangrenosum.

In the second case, ecthyma gangrenosum (EG) is a rare skin lesion caused by *P. aeruginosa* in 73.65% of cases, but other bacteria have been described such as *Escherichia coli*, *Citrobacter freundii*, *Klebsiella pneumoniae*, as well as some fungi (*Candida albicans*, *Fusarium*, and others) (8). The clinical presentation is hemorrhagic bullae or red nodules that develop into necrotic ulcers surrounded by an inflammatory halo within 12-24 hours, with a central black crust masking the deep ulcer. The mechanism is an uncommon vasculitis involving the media and adventitia of blood vessels in the dermis. It can be due to a hematogenous infection or primary cutaneous infection. This skin manifestation often heralds a *P. aeruginosa* sepsis, but may also reveal a predisposing condition such as malignancy or immunodeficiency (9). It has also been described in preterm infants, skin burns, and malnutrition. In our case, we cannot confirm the route of inoculation, but given preserved clinical condition of the child, we assume a cutaneous contamination due to local maceration of the napkin area. This maceration site may explain the absence of black crust.

The neutropenia present in both cases may be due either to the viral bronchitis, causing a transient neutropenia, or to a direct neutropenic effect of *P. aeruginosa*. *P. aeruginosa* is known to secrete toxins that reduce the number of neutrophils in the blood vessels and inhibit their migration to infected areas (10). We know that neutrophils are the predominant host defense against *P. aeruginosa*. Immune deficiency should be evaluated in all patients, especially chronic or cyclic neutropenia, hypogammaglobulinemia or immunodeficiency (acquired and primary), and malignancy (2). Cohen et al. discussed five cases of previously healthy children who presented with ecthyma gangrenosum (2). Two of them had a viral infection and neutropenia. The presence of a viral infection or recent antibiotic therapy are risk factors in immunocompetent children (2,9). Chusid and Hillmann postulated that

viral infection affects the gastrointestinal mucosal barrier and subsequently reduces host defense (11).

The need for antibiotic therapy targeting *P. aeruginosa* and careful wound care is well known in EG. However, in the healing of abscess lesions, it is discussed in addition to surgical drainage (12). In the first case, the identification of *P. aeruginosa* was delayed due to the initial absence of abscesses and negative blood cultures. We were not able to assess the efficacy of the intravenous non-targeted antibiotics, but we noted an actual improvement with the surgical punctures and decided not to change the antibiotics until the results of the skin biopsy were available. Ciprofloxacin, although theoretically more appropriate, did not seem to improve the presumed spontaneous healing process after surgery and was not timely correlated with the previous decrease in blood inflammatory tests. In comparison, we know that the surgical treatment is more effective than antibiotic therapy alone in cutaneous abscesses caused by *Staphylococcus aureus* (12). It is important to perform this initial step of surgical drainage and bacteriologic sampling when faced with multiple abscesses.

Conclusion

Skin infections due to *P. aeruginosa* in healthy children have been described in recent years. Transient neutropenia induced by viral infection is a risk factor that allows *P. aeruginosa* to infect the child, but may also be a consequence of the direct action of *P. aeruginosa*. Immunodeficiency must always be excluded. Ecthyma gangrenosum requires prompt diagnosis and treatment with the appropriate antibiotic because of the serious skin injury and the potential association with sepsis. The diagnosis and the treatment of a panniculitis due to *P. aeruginosa* is more challenging as this entity is not well described. In our case, the surgical approach seemed more valuable than the antibiotics.

Conflict of interest

The authors have no conflicts of interest to declare with regard to the topic discussed in this manuscript.

REFERENCES

1. Morand A, Morand J-J. Pseudomonas aeruginosa en dermatologie. Ann Dermatol Venerol. 2017;144(11):666-75.
2. Cohen N, Capua T, Bilavsky E, Dias-Polak H, Levin D, Grisar-Soen G. Ecthyma gangrenosum skin lesions in previously healthy children. Acta Paediatr. 2014;104:e134-e138.
3. Paller AS, Mancini AJ. The Hypersensitivity Syndromes. In: Hurwitz, editor. Clinical Pediatric Dermatology: A Textbook of Skin Disorders of Childhood and Adolescence. Fifth Edition. London: Elsevier; 2016. p. 485-488.
4. Delgado-Jimenez Y, Fraga J, Garcia-Diez A. Infective panniculitis. Dermatol Clin. 2008;26(4):471-80.
5. Azapagasi E, Öz FN, Uysal Yazıcı M, Ceylan D, Ocak E, Taşçı Yıldız Y, et al. Pseudomonas aeruginosa Sepsis in a Previously Healthy Infant with Subcutaneous Nodules and Mastoid Bone Destruction. J Pediatr Intensive Care. 2021;10(2):148-51.
6. Roriz M, Maruani A, Le Bidre E, Mached M-C, Mached L, Samimi M. Locoregional multiple nodular panniculitis induced by Pseudomonas aeruginosa without septicemia. Three cases and focus on predisposing factors. JAMA Dermatol. 2014;150(6):628-32.
7. Yendo TM, de Castro Pante C, Miyamoto D. Pseudomonas aeruginosa as an uncommon agent of infectious panniculitis. An Bras Dermatol. 2022;97(3):326-31.
8. Vaiman M, Lazarovitch T, Heller L, Lotan G. Ecthyma gangrenosum and ecthyma-like lesions: review article. Eur J Clin Microbiol Infect Dis. 2014;34(4):633-9.
9. Biscaye S, Demonchy D, Afanetti M, Dupont A, Haas H, Tran A. Ecthyma gangrenosum, a skin manifestation of Pseudomonas aeruginosa sepsis in a previously healthy child. Medicine (Baltimore). 2017;96(2):e5507.
10. Wuyts L, Wojciechowski M, Maes P, Matthieu L, Lambert J, Aerts O. Juvenile ecthyma gangrenosum caused by Pseudomonas aeruginosa revealing an underlying neutropenia: case report and review of the literature. J Eur Acad Dermatol Venerol. 2019;33(4):781-5.
11. Chusid MJ, Hillmann SM. Community-acquired Pseudomonas sepsis in previously healthy infants. Pediatr Infect Dis J. 1987;6:681-4.
12. Robinson JL. « La prise en charge des abcès cutanés à Staphylococcus aureus méthicillinorésistant d'origine non nosocomiale chez les enfants » Paediatr Child Health. 2011;16:115-6.

Mustela®

Multifunctionele Balsem

met **3 avocado-extracten**

BIO gecertificeerd

99,7%

Ingrediënten
van natuurlijke
oorsprong*

Multifunctionele verzorging
die de droge zones van het
gezicht en het lichaam **voedt,
herstelt en beschermt**
Een unieke formule die de
huidbehoefte van het
hele gezin dekt



Gelaat



Ellebogen



Handen



Lippen



Knieën



Voeten



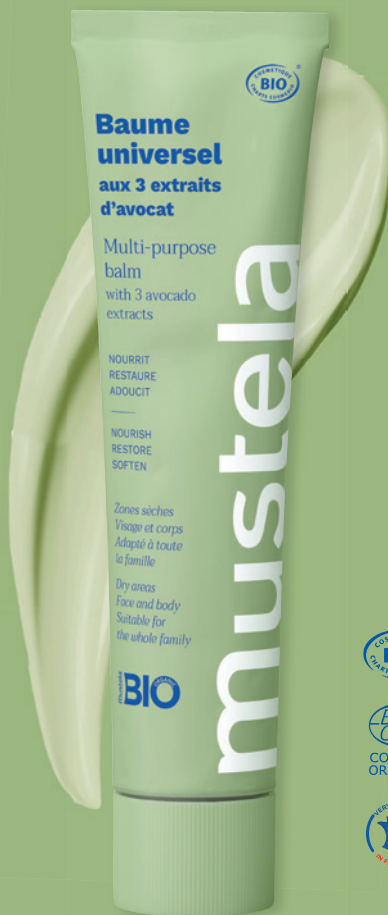

Cosmetisch product
Tube van 75ml
Recycleerbare tube en etui**

*Waarde berekend op basis van ISO 16128
**Sorteringscriteria voor de Belgische markt

Case report

Vomiting, constipation, and weight loss as presenting symptoms of primary hyperparathyroidism in a paediatric patient: a case report

Anneleen Engelen^{a,1}, Eline Hensels^{a,1}, Marieke Den Brinker^{a,b}, Hilde Dotremont^a, Annick France^a, Karolien Van De Maele^{a,b}

^aUniversity of Antwerp, Antwerp University Hospital, Department of Paediatrics, Edegem, Belgium

^bUniversity of Antwerp, Laboratory of Experimental Medicine and Paediatrics and member of the Infla-Med Centre of Excellence, Antwerp, Belgium

¹ These authors contributed equally and share first authorship

anneleen.engelen@uza.be
henselseleine@gmail.com

Keywords

Primary hyperparathyroidism ; Hypercalcemia ; Paediatrics ; Case report.

Abstract

A 15-year-old boy presented with vomiting, constipation and weight loss. Venous blood gas showed high ionised calcium. Serum calcium and parathormone were elevated. ECG showed signs consistent with hypercalcaemia. CT-scan of the parathyroid glands showed two nodules suspicious for adenoma. Symptomatic hypercalcaemia was treated with intravenous hyperhydration and bisphosphonates. Electrolyte imbalances were supplemented. Definitive treatment consisted of parathyroidectomy. There were no postoperative complications and calcium homeostasis was restored.

PHPT is uncommon in paediatric patients and can present with a diverse range of symptoms. Knowledge of its primary diagnosis and treatment is important for general paediatricians, especially in cases of hypercalcaemia.

Introduction

Primary hyperparathyroidism (PHPT) is a medical condition characterised by excessive production of parathormone (PTH), resulting in hypercalcemia (1, 2). It is an uncommon condition in children, with an incidence of 1 in 300,000. The aetiology includes a single parathyroid adenoma (60-92%), four-gland hyperplasia (0-40%), or rarely parathyroid carcinoma. PHPT can manifest with a broad spectrum of symptoms, including gastrointestinal, renal, psychiatric/neurological and bone manifestations. However, it can also present as an asymptomatic incidental biochemical finding or lead to end-organ damage. Given its rarity and diverse symptomatology, there is often a delay in the diagnosis of PHPT in children, who typically exhibit symptoms at the time of presentation (3). Although PHPT is infrequent in the paediatric population, the initial approach to diagnosis and the management of hypercalcemia in children remains crucial for general paediatricians. As cases of PHPT in children are scarce, the principles of care are mainly extrapolated from broader experience in adults.

Case presentation

Clinical presentation

A 15-year-old male patient with no relevant prior medical history presented at the emergency department with symptoms of persistent vomiting for two weeks and a total weight loss of eight kilograms (12% of his total body weight). He had a fever at the onset of the symptoms, which resolved spontaneously. He complained of vasovagal tendencies and constipation. There were no other complaints. He had recently travelled to Morocco but there were no other environmental risk factors. Metoclopramide, domperidone, paracetamol and ibuprofen were started by the family doctor without any effect. On referral, he showed signs of dehydration with a capillary refill of four seconds and abdominal pain in the right and left fossa.

Diagnostic assessment

The venous blood gas was normal except for an ionised calcium of 2.34 mmol/L (1.20-1.32). Pending further laboratory results, a CT scan of the brain was performed, which showed no evidence of space-occupying lesions. Abdominal ultrasound visualised some enlarged lymph nodes in the right fossa and hyperechoic kidneys. Initial laboratory findings included a sedimentation rate of 20 mm/h (0-10), thrombocytosis of 457,000/ μ L (166,000-396,000), C-reactive protein 4.4 mg/L (<10); creatinine 1.26 mg/dL (0.60-1.10), urea 84 mg/dL (13-43), uric acid 9.8 mg/dL (2.4-7.9), with an estimated glomerular filtration rate of 48.2 mL/min/1.73m² (>90) due to acute kidney injury caused by dehydration and hypovolemia. Calcium was 3.97 mmol/L (2.25-2.67), phosphorus 0.79 mmol/L (1.00-1.78), parathormone 374 ng/L (18.5-88.0), di-OH vitamin D 98.3 pg/mL (19.0-95.0). Lipase was 76 IU/L (12-53) with no other liver function tests abnormalities. Neuron specific enolase (NSE) was 33.1 μ g/L (<16.3). Electrocardiogram at presentation showed ST elevation in V2 and V3 and a short QTc interval due to hypercalcaemia. CT scan of the parathyroids showed two nodules, one inferior to the left thyroid lobe and a smaller one posterior to the right thyroid lobe, suspicious for parathyroid adenoma.

Therapeutic intervention

In the emergency department, our patient received a bolus of normal saline after which a maintenance fluid infusion was started. Constipation was treated with a single enema and the initiation of macrogol. Because of the PHPT caused by multiple parathyroid adenomas and an increase in serum calcium, fluid administration was increased to hyperhydration at 3000 mL/m²/24h and pamidronate 1 mg/kg was given intravenously over a period of 4 hours. The evening after the second dose of pamidronate the patient developed a fever without clinical focus and with low inflammatory parameters. There was no need for antibiotic therapy. There was no

Figure 1: Electrocardiograms of our patient: A) ECG at presentation , B) ECG day two of hospitalisation.

A



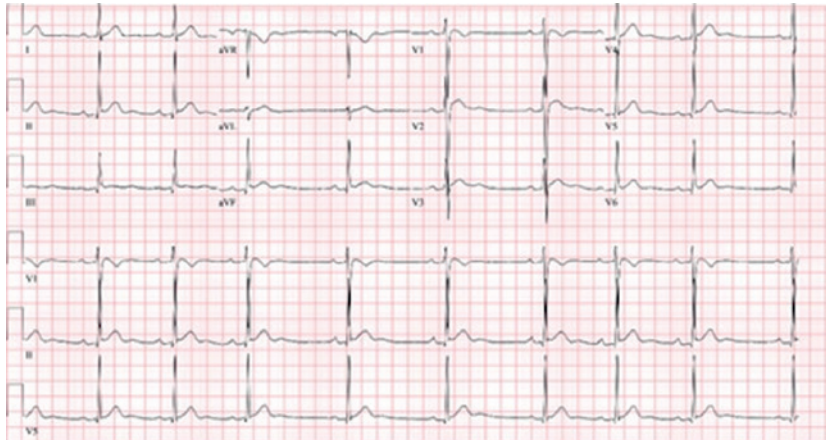

B



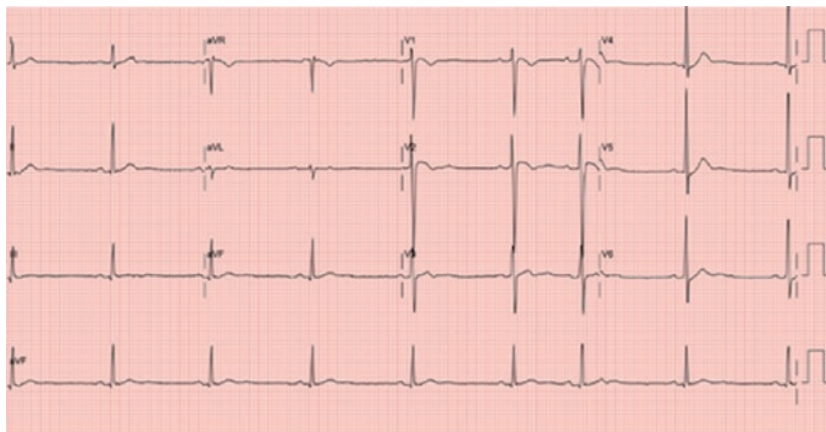

recurrence of fever. It was most likely caused by the administration of bisphosphonate. Two days later serum calcium normalised, phosphate decreased, for which supplementation with sodium phosphate was started. However, he developed paraesthesia of the left arm and the face, for which supplementation was increased. Because of further decrease in calcium after pamidronate there was need for intravenous calcium supplementation. He also developed hypokalaemia and hypomagnesaemia, which required supplementation. After two days of intravenous calcium supplementation, switch to oral therapy was possible. With this regimen, the electrolyte imbalances were restored. All supplements were weaned over a period of fourteen days, after which they could all be stopped. A surgical resection, parathyroidectomy, was planned three weeks after initial presentation. By the time of re-admission for surgery, he had developed hypercalcaemia again for which hyperhydration was restarted, resulting in stable calcium levels. After parathyroidectomy there was no need for intravenous calcium supplementation because of the hypercalcaemia on admission. One day after surgery calcium carbonate was started, (1000 mg, three times a day). After surgery he developed hypophosphatemia which resolved without supplementation. Parathormone normalised rapidly after parathyroidectomy. After two days he was discharged from the hospital with only calcium carbonate and paracetamol.

Follow-up and outcomes

Calcium was checked weekly after discharge. Supplementation could be weaned and was stopped ten days after surgery. Due to low vitamin D, vitamin D and calcium supplementation was restarted and continued to date. Genetic testing for MEN1 and MEN2A/2B were negative, a

spinal radiograph showed a sclerotic aspect of the endplates of the thoracic and lumbar vertebrae with early signs of Rugger jersey spine morphology as seen in parathyroidism. Abdominal MRI scan was normal and showed no evidence of an insulinoma.

Discussion

Although PHPT is rare in the paediatric population, it is important for general paediatricians to have a clear understanding of its diagnosis and management. Early recognition and appropriate management of hypercalcaemia are crucial for optimal patient outcomes.

Asymptomatic PHPT is common in adult patients (1). In paediatric patients, symptomatic presentation is more frequent. It is therefore important to be aware of the symptoms caused by hypercalcaemia. Our patient presented with predominantly gastrointestinal complaints. Non-specific symptoms such as vomiting, weight loss and constipation. Acknowledging the combination of hypercalcaemia and elevated PTH was essential in our case. This led to the diagnosis of PHPT. We also screened for malignancy, even though hypercalcaemia caused by malignancy usually shows suppressed PTH (1).

The initial assessment of hypercalcaemia should include a complete blood count, total and ionised calcium, PTH, phosphorus, renal function tests, 1,25-hydroxyvitamin D, 25-hydroxyvitamin D levels, bone density scan, and renal ultrasound (3). To distinguish PHPT from familial hypocalcaemic hypercalcaemia (FHH) a urine calcium/creatinine ratio should be obtained. The UK

guidelines also recommend genetic testing of all children with PHPT, including screening for CaSR and menin mutations (CASR and MEN1 genes). Additional tests should be performed if the former tests are normal, if there is a positive family history, or if anatomopathology shows an atypical adenoma, or carcinoma (3, 4).

The goal of medical management in paediatric patients with PHPT is to control the hypercalcaemia. The first step is hydration to restore euvolemia, this may include a bolus infusion followed by an infusion of three to four litres of normal saline over a period of 24-48 hours. Denosumab or bisphosphonates may be added to the treatment plan to inhibit bone resorption. Pamidronate 60-90 mg in 500 mL NaCl 0.9% over 2-4 hours can be given intravenously. Bisphosphonates can cause transient fever, flu-like symptoms, myalgias and transient hypocalcaemia and hypophosphatemia as seen in our patient. The result can be seen after four days and the effect can last from a few days to eight weeks. In addition, calcitonin can be used to achieve a more rapid fall in serum calcium. Loop diuretics can be associated to induce calciuresis. Glucocorticoids should be considered for refractory hypercalcaemia. Ketoconazole should be considered in certain conditions. Calcimimetics can be given as adjuvant therapy when treating patients with bisphosphonates or denosumab. In case of severe refractory hypercalcaemia, dialysis should be started. Finally, mobilisation should be initiated as soon as possible (3-5).

The definitive treatment for PHPT is surgery: parathyroidectomy. Based on recommendations from the National Institutes of Health (NIH), all paediatric patients with PHPT should undergo surgery. The goal of this surgery is to remove the abnormal parathyroid glands and preserve the normal ones.

Figure 2:

Medical imaging in the work-up of our patient with PHPT: A) Spinal radiography ; Rugby jersey spine describes the prominent endplate densities at multiple contiguous vertebral levels to produce an alternating sclerotic-lucent appearance, this mimics the horizontal stripes of a rugby jersey (6). B) CT-scan parathyroids ; nodule 1 (posterior to the right thyroid lobe, inferior part, 0.5x0.4x0.7 cm) and nodule 2 (inferior to the left thyroid lobe, 1.3x1.0x2.1 mm), shown with arrows.



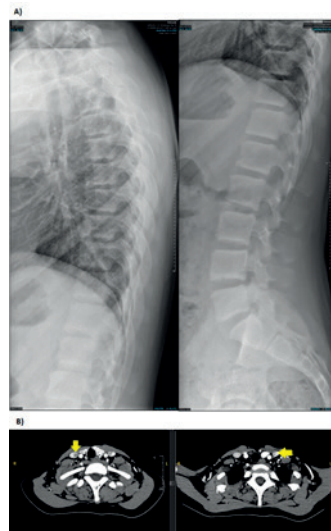

Preoperative imaging is critical because of the aforementioned potential for abnormal localisation of the adenoma. Cervical ultrasound can be a first-choice investigation as it is easily accessible and non-invasive. A better investigation, especially for the detection of ectopic adenomas is a dual-phase technetium-99m-sestamibi scan with single-photon emission computed tomography/computed tomography (SPECT/CT) (2). In our case, this study was requested, but could not be performed because our patient had undergone a CT scan with contrast administration the day before. Therefore, ectopic adenomas could not be definitively excluded, although the CT scan did not show any mediastinal masses. CT has a sensitivity of 40-86% for detecting an adenoma. Another option would have been an MRI-scan with contrast, which has a sensitivity of 69-88%. This preoperative imaging will determine the surgical approach. If possible a minimally invasive procedure is the first choice because of its advantages: shorter operative time, lower hospital costs, shorter length of stay, and fewer episodes of postoperative hypocalcaemia (2).

Figure 3:

Evolution of laboratory findings in our patient. Serum calcium (in mmol/L), with normal values between 2.25 mmol/L and 2.67 mmol/L; and serum parathormone (in ng/L), with normal values between 18.5 ng/L and 88.0 ng/L. Both in function of time. Marked date (September 13th) is the date on which surgery, parathyroidectomy, was performed as definitive treatment for PHPT.



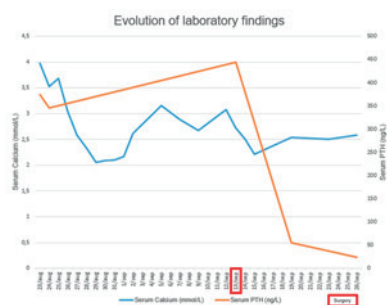

Our patient underwent a minimally invasive procedure, which resulted in a short hospital stay and no hypocalcaemia. The most common post-operative complication is hypocalcaemia (hungry bone syndrome), which requires supplementation. Follow-up of serum calcium is necessary to assess surgical outcome, as PTH levels may remain elevated despite normal calcium levels (2).

Conclusion

Primary hyperparathyroidism is a rare condition in the paediatric population and can present with a large variety of symptoms, from asymptomatic to end-organ damage. This case demonstrated that the

presenting symptoms can be very non-specific and therefore a patient with these symptoms may present to any emergency department. Therefore, a general knowledge of the initial diagnosis and management of PHPT and hypercalcaemia is essential for all healthcare professionals.

Conflict of interest

The authors have no conflicts of interest in relation to the subject matter of this manuscript.

REFERENCES

1. Walker MD, Bilezikian JP. Primary Hyperparathyroidism. South Dartmouth, Massachusetts, USA: MDText.com, Inc.; 2000 [cited 2023 Aug 23]. Available from: <https://www.ncbi.nlm.nih.gov/books/NBK278923/>.
2. Burke JF, Chen H, Gosain A. Parathyroid conditions in childhood. *Semin Pediatr Surg.* 2014;23(2):66-70.
3. Alagaratnam S, Kurzwinski TR. Aetiology, Diagnosis and Surgical Treatment of Primary Hyperparathyroidism in Children: New Trends. *Horm Res Paediatr.* 2015.
4. Goltzman D. Approach to Hypercalcemia. South Dartmouth, Massachusetts, USA: MDText.com, Inc.; 2000 [cited 2023 Aug 23]. Available from: <https://www.ncbi.nlm.nih.gov/books/NBK279129/>.
5. Stokes VJ, Nielsen MF, Hannan FM, Thakker RV. Hypercalcemic Disorders in Children. *J Bone Miner Res.* 2017;32(11):2157-70.

Case Report

Capillary malformation – arteriovenous malformation syndrome (CM-AVM): a diagnosis not to be missed

Phaedra Willaert^{a,b}, Hannelore De Maeseneer^b, Dirk Van Gysel^{b,c}

^a Faculty of Medicine, KU Leuven, Belgium

^b Department of Pediatrics, O.L.V Hospital Aalst, Belgium

^c Department of Dermatology, Interdisciplinary Unit of Pediatric Dermatology, Vrije Universiteit Brussel, University Hospital Brussels, Belgium

dirk.van.gysel@olvz-aalst.be

Keywords

CM-AVM, capillary malformation – arteriovenous malformation syndrome, case report, child.

Abstract

We present 2 patients with multifocal, small, round to oval, red and pink spots, some with a white halo. The diagnosis of capillary malformation - arteriovenous malformation syndrome (CM-AVM) was made based on their (common) characteristic clinical features and confirmed genetically by documenting a (different) germline heterozygous mutation in the *RASA1* gene. In patients with a genetically confirmed diagnosis of CM-AVM, we recommend that at least one brain MRI angiography be performed at baseline and on a low-threshold basis in individuals with symptoms to rule out intracranial arteriovenous malformations and arteriovenous fistulas.

Introduction

Capillary malformation – arteriovenous malformation syndrome (CM-AVM) is a subtype of capillary malformations, clinically characterized by the presence of multifocal, small, round to oval, pink or red spots, often with a white halo (1).

We present 2 recent cases from our department, in which the presumptive diagnosis was clinically made and genetically confirmed.

Case reports

Case 1

An otherwise healthy 4.5-year-old boy presented with multiple round to oval pink lesions 1-2 cm diameter, some with a white halo, on his face, neck and extremities (Figure 1). Some of these lesions had been present since birth, while others had appeared more recently. Based on the characteristic appearance of these lesions a presumptive diagnosis of CM-AVM syndrome was made.

When this diagnosis was explained to the parents, the 33-week pregnant mother reported having similar lesions on her trunk and extremities (Figure 2).

We performed peripheral blood genetic testing on the boy and his mother and found the same heterozygous nonsense mutation (NM_002890.2): c.2125C>T, p. (Arg709Ter) in the *RASA1* gene in both.

Case 2

A few months later, a 16-month-old boy presented with similar lesions. The pink oval macules on his back and buttocks had been present since birth, whereas the lesions on his arm and knee appeared more recently (Figure 3). Genetic testing documented a heterozygous deletion of 2 nucleotides (NM_002890.2): c.261_262del, p. (Gly89Argfs*22) in the *RASA1* gene.

Discussion

CM-AVM is an autosomal dominant disorder with a prevalence of approximately 1 in 100,000. In the current International Society for the Study of Vascular Anomalies (ISSVA) classification (last updated in 2018), CM-AVM is a subtype of simple vascular malformations (2) (Table 1).

Based on the underlying germline mutation CM-AVM is further subdivided into CM-AVM1 with a mutation in the *RASA1* gene (50% of cases) and CM-AVM2, caused by a mutation in the *EPHB4* gene (25% of cases) (3). On top of the germline mutation, a somatic “second hit” is required for the disease to develop. This explains the high inter- and intrafamilial clinical variability and the variable penetrance (1,4,5).

Both CM-AVM1 and CM-AVM2 are characterized by the presence of multifocal, small, round to oval, pink or red macules, often with a white halo. Some of these capillary malformations are already visible at birth, while others appear during the next few years of childhood.

However, CM-AVM1 and CM-AVM2 differ in some aspects. Annular lesions, lip telangiectasia, and Bier spots are found only in CM-AVM2, while associated fast-flow vascular malformations are more common in CM-AVM1 (10% of cases) than in CM-AVM2 (3% of cases). These fast-flow vascular malformations include intracranial and extracranial AVM, AVF and Parkes-Weber syndrome. Symptoms of intracranial AVM/AVF can occur already early in life, with life-threatening complications including hemorrhage, congestive heart failure, and neurological consequences.

In both cases presented here (and in the mother of case 1), MRI angiography of the brain and spine excluded the presence of intra- and extracranial AVM and AVF.

Recently ultrasound examination showed that CM in CM-AVM syndrome are also fast-flow lesions, suggesting that the capillary malformations in CM-AVM should be considered as pre-AVM. This implies that CM-AVM syndrome will have to be classified differently in the next ISSVA classification.

In the differential diagnosis, the skin lesions may be confused with other macular skin lesions such as café-au-lait macules and cutaneous mastocytosis. Other syndromes with cutaneous vascular malformations include Klippel-Trénaunay-Weber syndrome, Parkes-Weber syndrome, hereditary hemorrhagic telangiectasia (HHT, Rendu-Osler-Weber syndrome), and Sturge Weber syndrome (6).

The presumptive clinical diagnosis should be confirmed by genetic testing of the patient and any at-risk family members. Routine performance

Table 1: ISSVA Classification 2018 International Society for the Study of Vascular Anomalies (2).

Simple vascular malformations	Causal gene
Capillary malformations (CM)	
Naevus simplex (aka "salmon patch", "angel's kiss" and "stork bite")	
Cutaneous and / or mucosal CM (aka "port-wine" birthmark)	
Nonsyndromic CM	<i>GNAQ</i>
CM with CNS and / or ocular anomalies (Sturge-Weber syndrome)	<i>GNAQ / GNA11</i>
CM with bone and / or soft tissue overgrowth	<i>GNA11 / PIKCA / HRAS / PIK3R1 / AKT</i>
Diffuse CM with overgrowth (DCMO)	<i>GNA11 / PIK3CA</i>
Reticulate CM	
CM of MIC-CAP (microcephaly-CM)	<i>STAMBP</i>
CM of MCAP (megalencephaly - CM - polymicrogyria)	<i>PIK3CA</i>
CM of CM-AVM	<i>RASA1 / EPHB4</i>
Cutis marmorata telangiectatica congenita (CMTc)	<i>GNA11</i>
Telangiectasia	
Hereditary hemorrhagic telangiectasia (HHT)	<i>ENG / ACVRL1 / SMAD4</i>
Others	

of MRI angiography of the brain and spine is still a matter of debate. However, based on recent research documenting the potential life-threatening complications of associated AVM and AVF early in life, we recommend that brain MRI be performed at baseline and repeated in symptomatic individuals (7).

Treatment depends on the clinical manifestation of CM-AVM. For CM and telangiectasias that are only of cosmetic concern the patient may be referred to a dermatologist for pulsed dye laser treatment. For associated AVM or AVF, the risks and benefits of intervention must be considered, with embolization and surgery being the 2 interventional options. If the patient experiences cardiac overload, referral to cardiology required. For hemihyperplasia and/or leg-length discrepancies an orthopedist may be consulted, and an otolaryngologist for epistaxis.

Conclusion

In both cases presented here the diagnosis of CM-AVM was made on the basis of their (common) characteristic clinical features, and confirmed genetically, documenting a (different) germline heterozygous mutation in the *RASA1* gene. In patients with a genetically confirmed diagnosis of CM-AVM we recommend that at least a brain MRI be performed at baseline and on a low-threshold basis in individuals with symptoms to exclude intracranial AVM and AVF.

Conflict of interest

The authors have no conflict of interest to declare.

Financial support

There was no external funding.

Informed consent

Informed consent was obtained from both patients.

Figure 1: 4.5 year old boy with small, round to oval, pink macules on the face, neck, trunk and extremities.



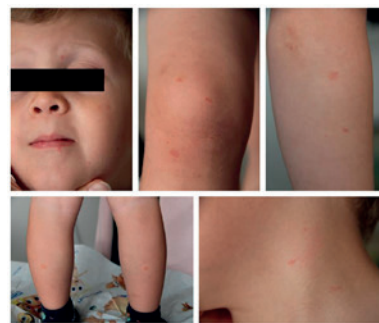

Figure 2: Mother of the 4.5 year old boy with round to oval, pink macules on trunk and extremities.



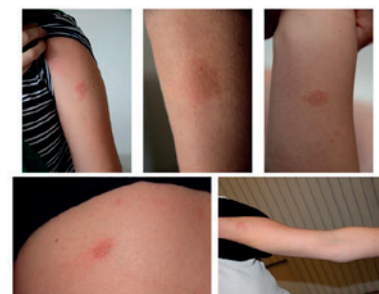

Figure 3: 16-month-old boy with pink macules on back, buttocks and extremities.



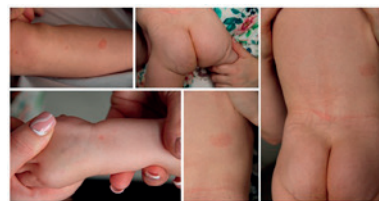

REFERENCES

1. Revencu N, Boon LM, Mendola A, Cordisco MR, Dubois J, Clapuyt P, et al. *RASA1* mutations and associated phenotypes in 68 families with capillary malformation-arteriovenous malformation. *Hum Mutat.* 2013;34(12):1632-41.
2. ISSVA Classification of Vascular Anomalies ©2018 International Society for the Study of Vascular Anomalies. [Cited 2023 Dec 27]. Available from: <https://www.issva.org/classification>.
3. Amyere M, Revencu N, Helaers R, Pairet E, Baselga E, Cordisco M, et al. Germline Loss-of-Function Mutations in *EPHB4* Cause a Second Form of Capillary Malformation-Arteriovenous Malformation (CM-AVM2) Deregulating RAS-MAPK Signaling. *Circulation.* 2017;136(11):1037-1048.
4. Revencu N, Boon LM, Mulliken JB, Enjolras O, Cordisco MR, Burrows PE, et al. Parkes Weber syndrome, vein of Galen aneurysmal malformation, and other fast-flow vascular anomalies are caused by *RASA1* mutations. *Hum Mutat.* 2008;29(7):959-65.
5. Revencu N, Fastre E, Ravoet M, Helaers R, Brouillard P, Bisdorff-Bresson A, et al. *RASA1* mosaic mutations in patients with capillary malformation-arteriovenous malformation. *J Med Genet.* 2020;57(1):48-52.
6. Ustaszewski A, Janowska-Glowacka J, Wolyńska K, Pietrzak A, Badura-Stronka M. Genetic syndromes with vascular malformations - update on molecular background and diagnostics. *Arch Med Sci.* 2020;17(4):965-991.
7. Boccara O, Mazereeuw J, Martin L, Bessis D, Hubiche T, Chiaverini C, et al. Central nervous system screening in capillary malformation-arteriovenous malformation syndrome: An observational study. *J Am Acad Dermatol.* 2022;87(4):914-916.

SPA® Reine

Naturellement pure, de la source à la bouteille.

“UNE EAU MINÉRALE STRICTEMENT CONTRÔLÉE.”

Entretien avec Arnaud Collignon, Water Ressources Manager, chez SPA® qui explique les mesures de protection des zones de captage dans les Fagnes et les contrôles réalisés pour garantir une eau pure, très faiblement minéralisée et d'une composition constante.

“LES CRITÈRES POUR LE LABEL “CONVIENT POUR LA PRÉPARATION DES ALIMENTS POUR NOURRISSONS.”

AC : Pour bénéficier du label “convient pour la préparation des aliments pour nourrissons”, une eau doit répondre à différents critères : une très grande pureté, constante dans le temps et une composition faible en minéraux, ce qui est le cas pour SPA® Reine puisqu'elle est faiblement minéralisée avec une très faible teneur notamment en calcium, fluor, chlorures, sodium mais aussi en nitrates et en nitrites. Autant de critères auxquels SPA® Reine répond parfaitement. Pour ces raisons, SPA® Reine est une eau de premier choix pour la maman allaitante et pour le nourrisson.

Très pauvre en sels minéraux

SPA® Reine est très pauvre en sels minéraux : sa teneur en résidus secs est de 38 mg par litre seulement. Il s'agit de la quantité de sels minéraux qui subsiste après évaporation de l'eau. Or, une eau pauvre en sels minéraux ne sature pas inutilement votre organisme.

Très faible teneur en sodium (sel)

SPA® Reine ne contient que 3 mg/l de sodium et convient donc idéalement pour les régimes pauvres en sel.

Extrêmement pure

Grâce à la nature pure et intacte ainsi qu'à la protection exceptionnelle depuis plus de 125 ans et à son trajet souterrain, SPA® Reine compte parmi les eaux les plus pures d'Europe.

“DES ANALYSES QUOTIDIENNES ASSURÉES PAR UN LABORATOIRE AGRÉÉ.”

AC : L'eau de Spa respecte en tous points les exigences de la réglementation européenne en la matière. Ainsi, l'eau est analysée quotidiennement pour évaluer sa qualité microbiologique et sa composition chimique. Elle est contrôlée aussi bien à la source qu'avant ou après sa mise en bouteille. Dans un souci d'excellence, le contrôle de l'eau est poussé au-delà de la réglementation avec des contrôles réguliers sur un large éventail de paramètres microbiologiques, physico-chimiques et organiques par le Laboratoire de Spadel (certifié ISO 17025). De plus, des laboratoires indépendants contrôlent régulièrement l'absence de contaminants émergents (pesticides et leurs métabolites, résidus de médicaments, perturbateurs endocriniens, virus,...). Sans compter les contrôles microbiologiques hebdomadaires, Spadel a analysé en 2020 quelques 53.204 paramètres sur les eaux de Spa.

“UNE ZONE DE CAPTAGE SANS AUCUNE ACTIVITÉ HUMAINE.”

AC : La zone de protection de l'eau minérale de Spa s'étend sur plus de 13 000 hectares. A l'intérieur de ce périmètre, il n'y a aucune activité industrielle, pas d'agriculture, pas de pesticides afin de garantir une très grande pureté des eaux. Depuis la source jusqu'à la bouteille, l'eau reste en circuit fermé et ne voit pas la lumière du jour. Tous les matériaux en contact avec l'eau, conduites ou emballages, sont très régulièrement testés et analysés pour garantir leur caractère inerte et non polluant. Les emballages garantissent également une qualité de l'eau et une pureté préservée. Un suivi continu des lignes de production est assuré. Toutes ces procédures et ces contrôles, permettent d'offrir et de garantir une eau de grande qualité et d'une pureté irréprochable.

Mieux boire. Mieux vivre.

Burden of *Helicobacter pylori* infection in children undergoing upper gastrointestinal endoscopy in Vietnam

PhD thesis presented on November 28th, 2023 at the Université Libre de Bruxelles, Belgium

CamTu Nguyen ^{a,b}

Promoters: Phuong Nguyen Ngoc Van ^c, Patrick Bontems ^{b,d}

^aDepartment of Gastroenterology, City Children's Hospital, Ho Chi Minh City, Vietnam.

^bFaculty of Medicine, Université Libre de Bruxelles, Brussels, Belgium.

^cDepartment of Biostatistics and Informatics, Pham Ngoc Thach University of Medicine, Ho Chi Minh City, Vietnam.

^dDepartment of Gastroenterology, Hôpital Universitaire des Enfants Reine Fabiola, Brussels, Belgium.

cam.tu.nguyen@ulb.be

Keywords

Helicobacter pylori; Antibiotic resistance; Heteroresistance; Eradication rate; VacA genotypes; CagA gene; Biopsy-based tests; Monoclonal stool antigen test; Peptic ulcer disease; Point mutations of 23S rRNA gene.

Helicobacter pylori, first described in 1983, is one of the most common chronic bacterial infections worldwide (1, 2). It is mainly acquired in childhood, persists for life if left untreated, and can cause chronic gastritis, peptic ulcers and, in some cases, contribute to the development of gastric cancer later in adulthood (3–5). Vietnam has a high prevalence of *H. pylori* infection in adults and children (70%) (2). The incidence of peptic ulcer disease in children is on the rise, while the eradication effectiveness is decreasing mainly due to high antibiotic resistance (6–10). The important questions in *H. pylori* research remain what is the true burden of *H. pylori* infection in terms of its prevalence, the incidence of *H. pylori*-associated gastroduodenal complications, its antibiotic resistance patterns, and the effectiveness of treatment in Vietnamese symptomatic children?

In this context, a prospective multicenter clinical series study was conducted at the two tertiary Children's Hospitals in Ho Chi Minh City, Vietnam's largest city to investigate the burden of *H. pylori* infection among Vietnamese children. Between October 2019 and May 2021, a total of 394 children were included with a mean age of 9.4 ± 2.5 years and 217 were girls (55%). Five gastric biopsies were obtained during endoscopy to perform *H. pylori* culture, histological examination, polymerase chain reaction (PCR) to detect urease gene (*ureA*), virulence genes (cytotoxin-associated gene A (*cagA*), vacuolating cytotoxin A (*vacA* genotypes)), and point mutations on 23S rRNA gene conferring clarithromycin resistance. Diagnosis of *H. pylori* infection was based on a positive culture or histological evidence in combination with a positive rapid urease test or a positive PCR assay of *ureA* according to internationally recognized criteria. An eradication treatment was prescribed for patients with confirmed *H. pylori* infection. After completion of therapy, a monoclonal stool antigen test was performed to evaluate the eradication status.

The first result showed a very high prevalence of *H. pylori* infection (80%). In particular, children living in Ho Chi Minh City had a higher prevalence than other neighboring provinces in Southern Vietnam. Level comparable to school-aged children in the community, peptic ulcer

disease was more common than anticipated with a prevalence of 19% while nodularity was the most common endoscopic finding (60.7%) (11). Erosion and erythema accounted for 7.7% and 12.2%, respectively. Of children diagnosed with peptic ulcers, 93.8% were infected with *H. pylori*. Interestingly, among these patients, the *vacA* genotypes *s1/m1* (31.4%) and *s1/m1m2* (indicating mixed infections, 40.4%) were found to be the prevalent strains. Furthermore, *cagA*⁺ strains were significantly higher in children with ulcers while the *vacA s1/m2* genotype was more common in children without ulcers.

The second result addressed the question of antibiotic resistance. *H. pylori* culture with two separate antimicrobial susceptibility testing was positive in 123 patients. The minimum inhibitory concentrations were determined by the Etest method. A remarkably high primary antibiotic resistance was demonstrated, especially for clarithromycin (68.5%), levofloxacin (55.1%), and metronidazole (31.5%). Notably, amoxicillin resistance reached 25.8%, far exceeding the typical worldwide resistance rate of less than 5% (12). The multidrug resistance accounted for 67.7%. The rate of heteroresistance, the coexistence of susceptible and resistant strains in the same patient, was 6.5%. This is posing significant challenges for treatment since, if only one biopsy is taken in routine, the resistant strains can be missed when only the susceptible strains grow on a plate. Additionally, the prevalence of the A2143G point mutation on the 23S rRNA gene, associated with macrolide resistance, was frequent. However, no other point mutations were detected in Vietnamese children. Interestingly, this is the first report of heteroresistant strains emerging in Vietnamese children.

The third result focused on the accuracy of a monoclonal stool antigen test used to confirm *H. pylori* eradication after treatment in Vietnamese children and for epidemiological purposes. The stool test's sensitivity, specificity, positive predictive value, negative predictive value, and accuracy were 87.4%, 95.2%, 99.2%, 51.3%, and 88.4%, respectively. This indicates its useful role in detecting *H. pylori* in epidemiological studies and confirming the eradication post-treatment.

The last result investigated the effectiveness and tolerability of first-line regimens. Among 280 patients prescribed for eradication treatment, the

most commonly used regimen was standard triple therapy containing esomeprazole, amoxicillin, and metronidazole (EAM) (65.4%), followed by quadruple therapy containing esomeprazole, amoxicillin, metronidazole, and bismuth subcitrate (EAMB) (25.7%), and clarithromycin-based triple therapy (EAC) (4.6%). Eradication status was assessed at six weeks after completing the treatment regimens, using a monoclonal stool antigen test. Overall, the success rate was disappointingly low, with only 56.1% (78/139) in the per-protocol analysis and 27.9% (78/280) in the intention-to-treat analysis. The per-protocol eradication rate with EAMB was higher compared to EAM or EAC, but the differences did not reach statistical significance. Surprisingly, the study revealed a higher treatment success rate in boys, but lower rates in underweight children and those infected with *cagA*-positive *H. pylori* strains.

In summary, the findings of this work highlight the problematic prevalence of *H. pylori* infection and peptic ulcer disease in symptomatic children. A complex and high-level antibiotic resistance pattern, including multi-resistance and heteroresistance, necessitates an appropriate management strategy for *H. pylori* infection in Vietnamese children. This includes raising clinician awareness of accurate diagnosis, implementing strict antibiotic stewardship, and optimizing tailored treatment to improve eradication rates and reduce ulcer complications., reinfection, and antibiotic resistance.

REFERENCES

1. Marshall B, Warren JR. Unidentified curved bacilli in the stomach of patients with gastritis and peptic ulceration. *The Lancet* [Internet]. 1984 Jun 16 [cited 2023 Jun 12];323(8390):1311–5. Available from: [https://www.thelancet.com/journals/lancet/article/PIIS0140-6736\(84\)91816-6/fulltext](https://www.thelancet.com/journals/lancet/article/PIIS0140-6736(84)91816-6/fulltext).
2. Hooi JKY, Lai WY, Ng WK, Suen MMY, Underwood FE, Tanyingoh D, et al. Global Prevalence of *Helicobacter pylori* Infection: Systematic Review and Meta-Analysis. *Gastroenterology* [Internet]. 2017/05/01 ed. 2017 Aug;153(2):420–9. Available from: <https://www.ncbi.nlm.nih.gov/pubmed/28456631>.
3. Goh KL, Chan WK, Shiota S, Yamaoka Y. Epidemiology of *Helicobacter pylori* Infection and Public Health Implications. *Helicobacter Camb Mass*. 2011;16(s1):1–9.
4. Marshall BJ. One Hundred Years of Discovery and Rediscovery of *Helicobacter pylori* and Its Association with Peptic Ulcer Disease. In: *Helicobacter pylori* [Internet]. John Wiley & Sons, Ltd; 2001 [cited 2023 Jun 3]. p. 19–24. Available from: <https://onlinelibrary.wiley.com/doi/abs/10.1128/9781555818005.ch3>.
5. IARC. Schistosomes, liver flukes and *Helicobacter pylori*. IARC Working Group on the Evaluation of Carcinogenic Risks to Humans. Lyon, 7–14 June 1994. IARC Monogr Eval Carcinog Risks Hum. 1994;61:1-241.
6. Nguyen TC, Pham TNT, Nguyen AT. *Helicobacter pylori* induced gastritis and peptic ulcer disease in children: Clinical features, endoscopic findings and efficacy of oac regimen in eradication therapy. *Ho Chi Minh City J Med*. 2011;1(15):294–301.
7. Nguyen PT, Hoang LP, Nguyen VT, Pham TD, Nguyen AT. Clinical manifestations and management of peptic ulcer diseases in children at Children's Hospital 1 from June 2013 to January 2014. *Ho Chi Minh City J Med*. 2014;18(Supplement of No 4-2014):41–7.
8. Nguyen TU, Truong TMH, Le TH, Hoang TTH. Epidemiological characteristics; clinical manifestations of gastritis and peptic ulcer disease caused by *Helicobacter pylori* in children at the National Pediatric Hospital. *Vietnam J Med Res*. 2016;101(3):71–81.
9. Nguyen TV, Bengtsson C, Yin L, Nguyen GK, Hoang TT, Phung DC, et al. Eradication of *Helicobacter pylori* in children in Vietnam in relation to antibiotic resistance. *Helicobacter* [Internet]. 2012/07/05 ed. 2012 Aug;17(4):319–25. Available from: <https://www.ncbi.nlm.nih.gov/pubmed/22759333> <https://onlinelibrary.wiley.com/doi/pdfdirect/10.1111/j.1523-5378.2012.00950.x?download=true>.
10. Quek C, Pham ST, Tran KT, Pham BT, Huynh LV, Luu NB, et al. Antimicrobial susceptibility and clarithromycin resistance patterns of *Helicobacter pylori* clinical isolates in Vietnam. *F1000Res* [Internet]. 2016/09/02 ed. 2016;5:671. Available from: <https://www.ncbi.nlm.nih.gov/pubmed/27583131>.
11. Che TH, Nguyen TC, Ngo DTT, Nguyen HT, Vo KT, Ngo XM, et al. High Prevalence of *Helicobacter pylori* Infection Among School-Aged Children in Ho Chi Minh City, VietNam. *Int J Public Health* [Internet]. 2022 Nov 10 [cited 2022 Dec 2];67:1605354. Available from: <https://www.ssph-journal.org/articles/10.3389/ijph.2022.1605354/full>.
12. Savoldi A, Carrara E, Graham DY, Conti M, Tacconelli E. Prevalence of Antibiotic Resistance in *Helicobacter pylori*: A Systematic Review and Meta-analysis in World Health Organization Regions. *Gastroenterology* [Internet]. 2018 Nov [cited 2023 Mar 21];155(5):1372-1382.e17. Available from: <https://www.ncbi.nlm.nih.gov/pmc/articles/PMC6905086/>.

Exploring the Immune Horizon: Systemic Inflammatory Diseases in the Era of SARS-CoV-2 and Beyond

TPhD thesis presented on November 16th, 2023 at Ghent University, Ghent, Belgium

Levi Hoste ^{a,b}

Promoter: Filomeen Haerynck ^{a,b}

Co-promoters: Joke Dehoorne ^{a,b}, Simon J. Tavernier ^{b,c,d}

^a Department of Paediatrics, Ghent University Hospital, Ghent, Belgium

^b Department of Internal Medicine and Paediatrics, Ghent University, Ghent, Belgium

^c Department of Medical Genetics, Ghent University Hospital, Ghent, Belgium

^d Faculty of Sciences, Department of Biomedical Molecular Biology, Ghent University, Ghent Belgium

levi.hoste@ugent.be

Keywords

Mis-C ; Inflammation ; SARS-CoV-2.

Introduction

Fever is one of the oldest and most common symptoms in humans (1). Research on fever as a aetiology, outcome, or by-stander effect of disease has advanced our understanding of hundreds of clinical entities that are characterized by systemic inflammation.

The immune system plays a pivotal role in the induction and mediation of fever and in its recovery (2, 3). Soluble molecules, such as signalling messengers (cytokines) and cellular players, such as leukocytes, participate in complex, intertwined, and evolutionarily conserved relationships to promote health, avoid sickness, and repair damage to the body. The variability of immune responses largely determines inter-individual differences in the susceptibility to and severity of infection, autoimmunity, and other inflammatory diseases. Likewise, when the delicate balance between pro-inflammatory and counter-regulatory immune signals is disturbed, (hyper)acute, chronic, or recurrent systemic inflammation may develop (4). Patients presenting with such symptoms may carry specific genetic variants, or their diseases may be part of a growing number of heritable or non-genetic autoinflammatory (AID), systemic autoimmune (AI), or hyperinflammatory (HI) disorders.

Challenges, aims and objectives

The underlying cause of systemic inflammation remains undefined in a significant proportion of patients, for which *four important challenges* can be identified. First, the diagnosis of patients with systemic inflammation is challenging owing to the *non-specificity of symptoms* (including fever but also arthralgia, skin rash, lymphadenopathy, etc.). Second, routine laboratory tests, such as increases in white blood cells, C-reactive protein, and erythrocyte sedimentation rate are frequently abnormal both during and between symptomatic episodes. In line with clinical features, these routine tests frequently do not distinguish between types of inflammation. Owing to next-generation sequencing techniques, the diagnostic value of genetic research has skyrocketed, while its costs and turn-over time are rapidly tumbling. Nevertheless, as a third challenge, *genetic mutational screening* has limited sensitivity in most diseases characterized by systemic inflammation. Fourth, the therapeutic landscape in inflammatory disorders has broadened with the increasing availability of *biologicals*. These novel treatments allow for an unprecedented possibility to provide tailored therapy and improve morbidity and mortality of patients. However,

access to these therapeutics has been impeded for multiple reasons, such as high procurement costs and restrictive reimbursement criteria. Because of diagnostic challenges, these therapies can be prescribed to the wrong populations, curtailing the usefulness of these compounds.

Because of these four challenges, large numbers of patients with suspected and even genetically proven inflammatory disorders are refrained from relevant risk stratification and appropriate treatment, which potentially causes irreversible organ damage and increased morbidity and mortality. This burdens not only patients but also the healthcare system. Hence, accurate, specific, and timely diagnosis is important for further patient management, including diagnostic investigations and subsequent personalized treatment to improve patient outcomes (5).

Faced with these problems, specific aims were identified. It was envisioned that *immunological characterization of patients presenting with systemic inflammatory conditions would advance our pathophysiological understanding* of these diseases, which would subsequently contribute to solutions that efficiently and effectively *tackle the aforementioned challenges*.

Part 1: A novel virus out for blood

The coronavirus 2019 (COVID-19) pandemic imposed unseen challenges for clinical research and care for patients. The series of events that took place from March 2020 onwards were unanticipated at the start of this thesis but would develop as a notable opportunity to study paediatric and adult immunopathology associated with febrile disease in the context of severe acute respiratory syndrome coronavirus 2 (SARS-CoV-2). The occurrence of multisystem inflammatory syndrome in children (MIS-C), a novel and rare hyperinflammatory condition that affects children weeks after SARS-CoV-2 infection, was exemplary of this, making that – as it turned out – the lion's share of research during this doctoral research was dedicated to MIS-C.

First, a systematic literature review encompassing the first 953 published patients was performed (Figure 1A) (6). MIS-C was characterized as a heterogeneous febrile disease (99.4% have fever at presentation), mostly affecting school-aged children (median age of 8 years). Patients with MIS-C were found to frequently present gastrointestinal (85.6%) and cardiocirculatory (79.3%) manifestations, including that more than half of patients (56.3%) present with hemodynamic shock. Although

Figure 1: Overview of research performed during this PhD. Activities related to MIS-C research are shown in panels A, B, and C (in the Era of SARS-CoV-2). Research on blood cytokine signatures in patients with HI, AID or AI is outlined in panels D to E. Abbreviations used: acetylsalicylic acid (ASA), autoimmune disease (AI), autoinflammatory disease (AID), extracorporeal membrane oxygenation (ECMO), hyperinflammation (HI), intensive care unit (ICU), interferon gamma (IFN γ), intravenous immunoglobulins (IVIG), Kawasaki disease (KD), multisystem inflammatory syndrome in children (MIS-C).

Part 1. In the Era of SARS-CoV-2...



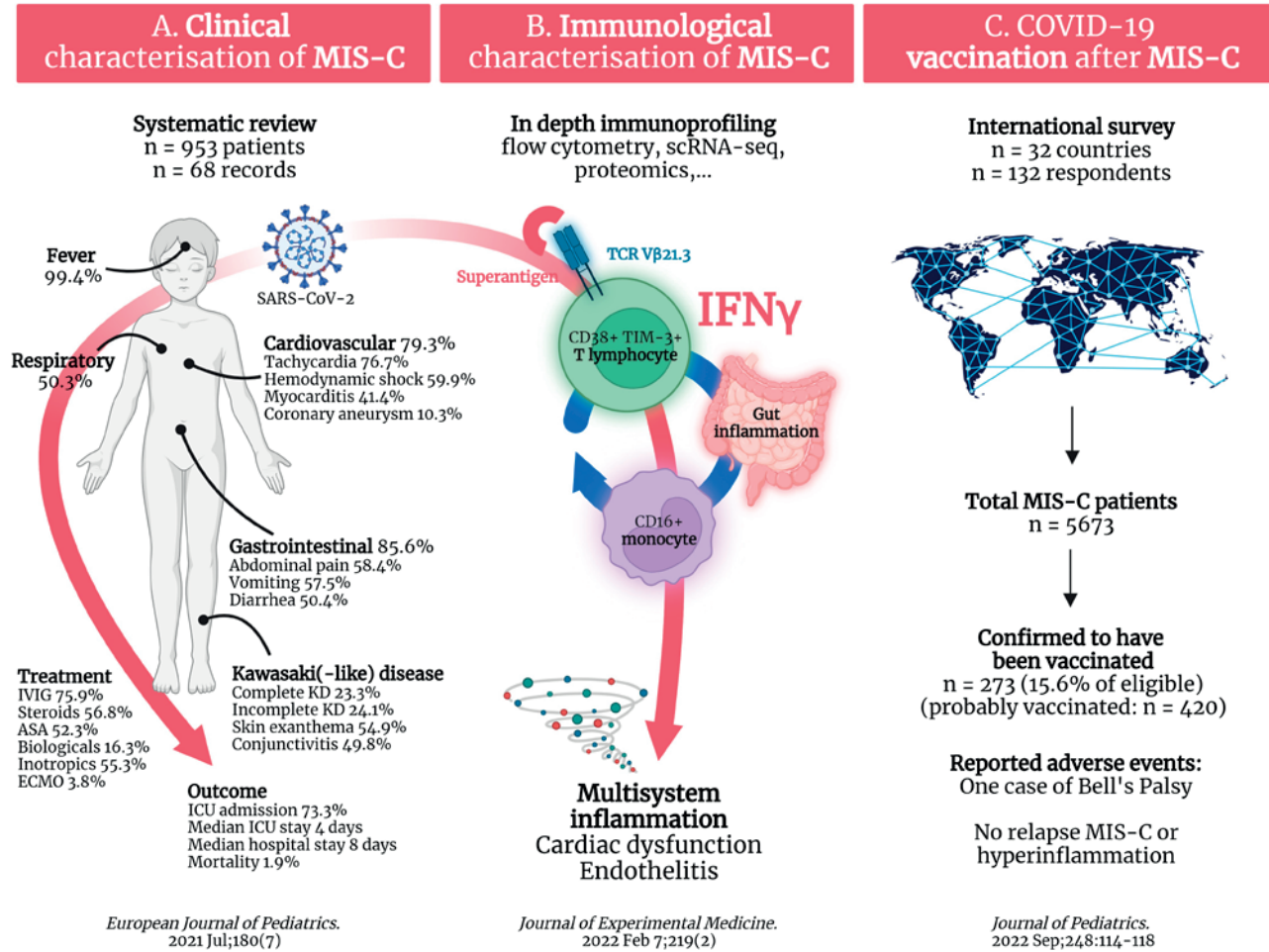

Part 2. ... and Beyond



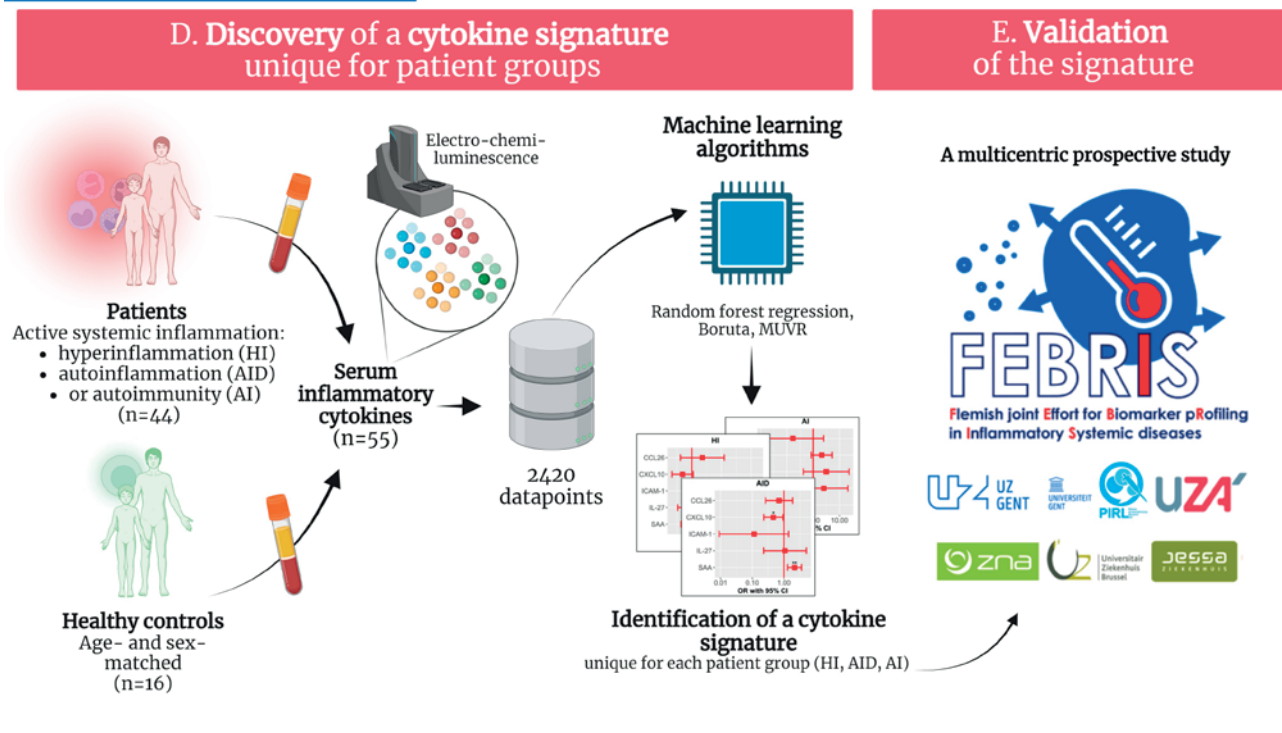

intensive care interventions (73.3%) were needed in the majority of cases, the associated mortality rate was less than 2%, and short-term outcomes were favourable. Comparing with historical Kawasaki disease cohorts or COVID-19 children, MIS-C patients were older, and represent more systemic inflammation, lymphocytopenia and thrombocytopenia, and higher markers of myocardial injury and coagulopathy. Finally, the sensitivity of MIS-C case definitions was studied. From our dataset, we established that the WHO definition was preferred, as it was more precise (its criteria encompass a proven association with SARS-CoV-2 and multisystem involvement), while comprising 97% of cases.

Second, an extensive immunological evaluation was performed in a cohort of 14 patients, all of whom clinically mirrored the description from the systematic review and whose blood was stored during maximal inflammation and early clinical resolution (7). In-depth immune profiling was carried out using flow cytometry, single cell RNA sequencing (scRNA-seq), T cell receptor repertoire analysis and serum proteomics, and findings were compared with healthy controls and adult patients with severe COVID-19 (Figure 1B). We established that MIS-C is associated with vascular endothelitis and gastrointestinal epithelial injury, as witnessed by increased blood levels of FABP2. Persistence of patrolling monocytes was found to differentiate MIS-C from severe COVID-19. MIS-C was characterized by an excess of IFN γ whereas serum concentrations of type I interferon were enhanced in severe COVID-19. T cells implicated in MIS-C pathogenesis were activated, functional, proliferative and cytotoxic. Cells harbouring the T cell receptor (TCR) V β 21.3 were selectively expanded. This skewed TCR repertoire was characterized by promiscuous usage of Va and unbiased V(D)J recombination, indicating interactions outside the classical complementarity determining regions, akin to immunopathology driven by superantigens (SAG) such as toxic shock syndrome. Using a computational tool modelling intercellular communication, we confirmed IFN γ as a central cytokine. Finally, normalization of IFN γ , loss of TIM-3, and contraction of patrolling monocytes upon clinical resolution highlight their potential role in immunopathogenesis. Based on this study, we propose that MIS-C is characterized by gut epithelium damage and IFN γ -mediated inflammation driven by superantigen stimulated T cells. Putting a break on type 2 interferon might abrogate the systemic hyperinflammation. Emapalumab, a monoclonal antibody blocking IFN γ , or interfering with JAK/STAT signalling might represent attractive alternatives for rare cases of refractory MIS-C.

Because our immunological work-up suggested that a superantigen is involved in MIS-C pathogenesis, a relevant question to ask was whether re-exposure to viral proteins, for example, as with SARS-CoV-2 messenger RNA vaccines, could trigger relapses of hyperinflammation (8). By an international survey performed in 32 countries by the end of 2021, substantial variation in vaccine policy after MIS-C was established. Reassuringly, at that time, at least 273 patients had received a SARS-CoV-2 vaccine after MIS-C without reports of MIS-C relapses or other severe inflammatory side effects (Figure 1C).

Part 2: Moving Beyond SARS-CoV-2

With the near-vanishing of MIS-C in the final year of this doctoral thesis and in keeping with the original objectives of this thesis, the focus of research again shifted to patient populations suffering from a diverse repertoire of immune-mediated inflammatory diseases. We recruited 44 patients (median age 6.5y; 18/26 M/F) with active inflammatory disease of known clinical and/or genetic origin, including nine patients with HI, 27 with AID, 8 with systemic AI, and 16 healthy controls (Figure 1D). Fifty-five serum proteins were quantified and a multidimensional biomarker dataset was created. Its 2420 datapoints were mined by a combination of unsupervised machine learning algorithms (random forest classification, MUVr, and Boruta). From this discovery cohort, a five-plex signature (CCL26, CXCL10, ICAM-1, IL-27, and SAA) was purified that maximally separated patients by disease group. In our cohort, high ICAM-1 levels were associated with HI. In AID, a higher SAA was found, but relatively less CXCL10. A trend for higher CXCL10 levels and statistically low SAA levels was observed in patients with systemic AI. Using the five cytokines in logistic regression modelling revealed a high statistical significance for HI ($P=0.001$), AID, and systemic AI ($P<0.0001$).

Predictive accuracy was excellent for systemic AI (AUC 0.94) and AID (AUC 0.91) and good for HI (AUC 0.81). Principal component analysis and unsupervised hierarchical clustering confirmed the separation of disease groups. In current experimental work, this cytokine signature is being prospectively validated in a multicentre cohort study that received FWO-TBM funding (FEBRIS) (Figure 1E).

Conclusions

The results from this thesis illustrate the potential benefits of clinical data synthesis and biomarker and immune cell profiling to characterize inflammatory diseases. It was shown that such an approach is feasible, appealing from a scientific point of view, and has clinical relevance, whether or not occurring in the context of novel diseases elicited by emerging viruses, or in a host of febrile diseases with extensive heterogeneity of immunopathology. Future work adopting similar and alternative tools for extensive immunological characterization should be facilitated in order to identify, interpret, and operate on the source, mediators, or downstream pathways in multiple febrile diseases and to offer additional clues regarding the diagnosis, staging, and prognosis, which will have a relevant impact on patients affected by these and other diseases.

Conflict of interest

None to be declared.

REFERENCES

1. Atkins E. Fever: its history, cause, and function. *Yale J Biol Med.* 1982;55(3-4):283-9.
2. Larsen GL, Henson PM. Mediators of inflammation. *Annu Rev Immunol.* 1983;1:335-59.
3. Medzhitov R. Origin and physiological roles of inflammation. *Nature.* 2008;454(7203):428-35.
4. Medzhitov R. The spectrum of inflammatory responses. *Science.* 2021;374(6571):1070-5.
5. Arnow PM, Flaherty JP. Fever of unknown origin. *Lancet.* 1997;350(9077):575-80.
6. Hoste L, Van Paemel R, Haerynck F. Multisystem inflammatory syndrome in children related to COVID-19: a systematic review. *Eur J Pediatr.* 2021;180(7):2019-34.
7. Hoste L, Roels L, Naesens L, Bosteels V, Vanhee S, Dupont S, et al. TIM3+ TRBV11-2 T cells and IFN γ signature in patrolling monocytes and CD16+ NK cells delineate MIS-C. *J Exp Med.* 2022;219(2).
8. Hoste L, Soriano-Arandes A, Buddingh EP, Whittaker E, Belot A, Ulloa-Gutierrez R, et al. Severe Acute Respiratory Syndrome Coronavirus 2 Vaccination in Children with a History of Multisystem Inflammatory Syndrome in Children: An International Survey. *J Pediatr.* 2022;248:114-8.

Editorial Policy

Belgian Journal of Paediatrics
ISSN 2466-8907 (printed version) - ISSN 2566-1558 (digital version)

Aims and scope

The *Belgian Journal of Paediatrics* (*Belg J Paediatr*) is the Official Journal of the Belgian Society of Paediatrics.

The *Belgian Journal of Paediatrics* publishes peer reviewed original research articles, review articles, short communications, case reports and images on all aspects of paediatrics. In addition, all official reports of the Belgian Academy of Paediatrics are published in the journal.

The Belgian Journal of Paediatrics aims to connect all Belgian paediatricians with stimulating, scientifically sound, peer-reviewed articles.

The Journal is published quarterly. The journal is available in a printed version and electronic version. The electronic version is accessible through the website of the Belgian Society of Paediatrics at <https://bvksbp.be/bjp.php>.

Editors

Editors-in-Chief:

M. Raes, University Hospital Leuven and Jessa hospital, Hasselt, Belgium

C. Chantrain, CHC MontLégia, Liège, Belgium

Associate editors:

C. Barrea, University Hospital Liège, Liège, Belgium

O. Danhaive, Cliniques Universitaires Saint-Luc, Brussels, Belgium

I. Decuyper, University Hospital Antwerp, Edegem, Belgium

S. Derechter, University Hospital Leuven and Heilig Hart Hospital, Leuven

E. Duval, University Hospital Antwerp, Edegem, Belgium

V. Guy-Viterbo, Queen Fabiola Children's University Hospital, Brussels, Belgium

L. Hoste, University Hospital Ghent, Ghent, Belgium

L. Panneel, University Hospital Antwerp, Edegem, Belgium

A. Roctus, University Hospital Leuven, Leuven, Belgium

I. Roggen, Queen Fabiola Children's University Hospital, Brussels, Belgium

Y. Vandenplas, University Hospital Brussels, Brussels, Belgium

K. Van De Maele, University Hospital Antwerp, Edegem, Belgium

K. van Hoeve, University Hospital Leuven, Leuven, Belgium

A. Vuckovic, Queen Fabiola Children's University Hospital, Brussels, Belgium

M. Wojciechowski, University Hospital Antwerp, Edegem, Belgium

Editorial office: N. Meignen, UZ Leuven, Herestraat 49, 3000 Leuven.

Mail: bjp@belgjpaediatrics.com

Website: <http://www.belgjpaediatrics.com/>

Publisher: Vivactis, Gustave Demey Avenue 57, B-1160 Auderghem, Belgium.

Owner: Belgische Vereniging voor Kindergeneeskunde – Société Belge de Pédiatrie
Editorial Policy (version 8, April 2023)

Editorial principles

Editorship: All papers submitted to the *Belgian Journal of Paediatrics* are previewed by a member of the editorial team. Papers that are of sufficient novelty and impact for publication are forwarded for peer review. Other papers are returned without review after editorial decision. If one of the editors has a conflict of interest with a submitted manuscript or with the authors, he or she will abstain from the editorial board decision process.

Invited Editors: Invited Editors are appointed by the Editors to coordinate the compilation of a special chapter of the Journal dedicated to a particular subject. They choose the topics of the chapter; they contact the authors with expertise in the field and protect the expected deadlines for the reviews. In addition, they write an editorial letter for the special chapter.

Manuscript submission: Guidelines for preparing and submitting manuscripts are described in the section "Instructions for authors". No publication fee is charged, neither for the manuscript nor for illustrative figures whether or not in colour. The editors will ensure the confidentiality of the author's work.

Authorship criteria: Authors should meet the criteria for authorship according to the recommendations of International Committee of Medical Journal Editors (ICMJE) available at www.icmje.org. Only persons that have substantially contributed to all of the following are considered as authors: conception and design, acquisition, analysis and interpretation of data; drafting the article or revising it critically; final approval of the version published. The corresponding author should declare in the online submission that these criteria have been satisfied. Persons who have contributed to the study or manuscript but who do not fulfil the criteria for authorship have

to be listed under a heading "acknowledgments". Financial and material support should also be acknowledged. Any change in authors after initial submission must be approved by all authors and must be explained to the Editor. The Editor may contact any of the authors and / or contributors to verify whether they agree to any change. The authors are fully responsible for the propositions and statements in their article. Although the Editors try to recognize and reject misconduct to the best of their ability, neither the Editorial Board of the Belgian Journal of Paediatrics, nor the Executive Board of the Belgian Paediatric Society are responsible for malpractice by authors.

Misconduct: Reviewers of the manuscripts and readers of the journal are encouraged to report malpractice. Whenever misconduct is effectively established, the Editors will notify the author's institution and inform the readers of the Journal.

Copyright: By accepting publication in the Belgian Journal of Paediatrics authors automatically transfer copyright to the journal.

Ethical standards: Human subjects research requires ethics committee approval. This should be documented in the 'methods' section of the paper. It is the author's responsibility to ensure that a patient's anonymity is carefully protected. Information that could possibly identify patients should not be included in the paper, unless the information is essential for scientific purposes and a written informed consent for publication was obtained from patients and/or both their parents or guardians. This should be added as a separate page(s) to the manuscript. Even when consent was given, identifying details should be omitted if not essential. Special attention should be given to patient's images, names, initials, hospital numbers. The registration number and the site of registry of clinical trials should be provided in the 'methods' section of the manuscript.

When reporting experiments on animals, authors should indicate whether the institutional rules and/or national legislation for the care and use of laboratory animals was respected.

Negative studies: The Belgian Journal of Paediatrics agrees with the International Committee of Medical Journal Editors statement regarding the obligation to publish negative studies.

Duplicate or prior publication: Only original manuscripts that have not been published before (except in the form of an abstract or as part of a published lecture or a thesis) can be accepted.

Reproduction of material from other sources: any written or illustrative material that has been or will be published elsewhere must be duly acknowledged and accompanied by the written consent of the copyright holder and credit the source(s) in the article.

Publication embargo: Every submission accepted for publication in the Belgian Journal of Paediatrics is under embargo until it is published. This means that until then it may not be disclosed to third parties. However, prior presentation of study data as an abstract or poster at a scientific meeting is acceptable, as well as publication of abstracts in print and online conference proceedings, but authors should not distribute copies of the original manuscript.

Peer review: All received papers will be peer reviewed after editorial approval by at least two external and independent reviewers solicited by the Editors. In order to avoid conflicts of interest, these reviewers cannot belong to the same institution as the authors. Following the review process, a decision will be made to accept as such or with minor or major revisions, or to reject. In case of controversy or strong disagreement regarding the merits of the work, an additional review may be solicited or one of the journal's editors might give an evaluation. The reviewers' names will be blinded to the authors. Manuscripts will be resubmitted to the reviewers after revision by the authors if the manuscript satisfactorily addresses the comments from the reviewers and editors. The editors are responsible for the final decision to accept or reject a manuscript. Authors will be notified about the decision and, if the manuscript is accepted, the timing of publication. Roles and responsibilities of peer reviewers are described in the section "Instructions for peer reviewers".

Advertising: Advertisers are not allowed to influence or modify the content of accepted articles before publication. Advertisement of products like alcohol, tobacco or products known to be harmful for children's health are not allowed in the journal. Editors have the final authority to accept advertisements in each published issue of the Journal. Each advertisement is clearly identified as such and is preferably not inserted in the body of the manuscript. The Belgian Society of Paediatrics oversees the advertising policy of the Journal. The Editors are not responsible for the advertising on linked sites of the electronic version of the journal.

Complaints: Complaints regarding Editorial decisions have to be addressed to the Editorial Office bjp@belgipaediatrics.com. All complaints will be analysed by the Editorial Team and a detailed answer will be provided.

Instructions for authors

Journal Sections

The *Belgian Journal of Paediatrics* publishes the following types of manuscripts:

Research Articles: Research articles are papers reporting the results of original research (clinical study, clinical trial, meta-analysis). Articles are limited to 250 words for the Abstract, 500 words for the Introduction, 1500 words for the Discussion and overall 4500 words (excluding abstract and references), 30 references and eight figures or tables. Note that BJP does not permit supplementary material, hence all of the methods and results must be described in the body of the manuscript. We ask authors to aim for accuracy, clarity and brevity and not to repeat results in detail that are clearly shown in a table or figure. We encourage the use of the EQUATOR reporting guidelines (<https://www.equator-network.org>). For clinical trials and clinical studies, the number and place of approval by an ethical committee has to be mentioned in the 'methods' section, as well as the registration number and the site of registry for clinical trials.

Review Articles: Review articles are broadly based and should sum up the current state of the research on a particular topic in an authoritative way. Reviews should include an abstract of no more than 250 words and have a main text range between 1500-4000 words (excluding abstract and references), with up to 30 references, three figures and three tables.

- **Systematic Review:** A systematic review aims to answer a research question by a systematic literature search based on specific inclusion and exclusion criteria and an evaluation of the methodological quality of the included articles. A systematic review may possibly be accompanied by a meta-analysis of the results. Authors are encouraged to use the PRISMA checklist (available from <https://www.prisma-statement.org>). A PRISMA style flow diagram has to be included (<https://www.prisma-statement.org/PRISMAStatement/FlowDiagram>).
- **Scoping review:** A scoping review shares similarities with a systematic review as it also addresses a research question but with less strict inclusion criteria than a systematic review. Scoping reviews focus on nature, characteristics and number of studies with the purpose to identify knowledge gaps. Authors are encouraged to use the PRISMA checklist for scoping reviews available from <https://www.prisma-statement.org/Extensions/ScopingReviews>.
- **Narrative Review:** A narrative review gives an update on the current understanding of the pathophysiology, diagnosis and treatment of a disease, in a descriptive format. A narrative review may be illustrated by one or more case descriptions.

Case Reports: Case reports are limited to an abstract of 100 words, main text of 1500 words (excluding abstract and references), three tables and/or figures, and 10 references. Authors are encouraged to follow the CARE Case Report Guidelines (<https://www.care-statement.org>).

Photo quiz: The aim of this section is to stimulate visual recognition of clinical images that paediatricians may encounter in their practice. Clinical images include photographs of visible clinical signs, medical imaging, procedures, histological or cytological preparations. Submissions to this section should consist of 2 separate parts. The title of the manuscript should not mention the diagnosis. Manuscripts should be submitted without abstract. Keywords may be descriptive but must not contain the diagnosis. Make sure to remove any information that could identify a patient.

A first part with maximum 2 high quality figures without legends and a brief clinical history of maximum 500 words, but no mention of diagnosis. The last sentence should be 'What is the diagnosis?'

Second part: maximum 800 words for diagnosis, description of figures and short discussion and maximum 5 references.

Written informed consent for publication of the images should be obtained from the patient (if possible) and both parents or guardians. This should be added to the manuscript as a separate page(s).

Short Communications: Short Communications are limited to an abstract of 100 words, main text of 1500 words (excluding abstract and references), 1 table and/or 1 figure, and 10 references. They should be approved for publication by the editors.

- **Brief communication:** Contains reports of original research. Can include any of the study types listed under Research Articles.

- **Made in Belgium:** Summary of a PhD thesis defended by a paediatrician affiliated with a Belgian institution or working in Belgium. The title of the PhD thesis must be followed by a subtitle "PhD thesis presented on [date-] at [university or high school], [city], Belgium. The author is the PhD student. Promotors and co-promotors are listed under the author. For this article type, no abstract is requested.
- **Focus on symptoms:** A short schematic or algorithmic approach for symptoms that are frequently encountered by a clinician. For this article type, no abstract is requested.

Insights: Insight pieces are written pieces deemed insightful to the work and/or life of paediatricians and can be submitted by everyone. They should be limited to 1500 words and should be approved for publication by the editors. For this article type, no abstract is requested and may include one table or figure, if essential, and five or fewer references.

Correspondence to the Editor: Correspondence should be limited to 400 words and may include one table or figure, if essential, and five or fewer references. Correspondence relates to a specific aspect of a previously published paper of which the authors of that paper are invited to write a reply that is published together with the letter.

Reviews of books: Book reviews related to paediatrics can be submitted by authors who want to share their experience with the readers of BJP. Book reviews should not exceed 500 words and may include one table or figure, if essential, and five or fewer references. The editors take the decision whether or not to publish.

Submission information

Manuscripts must be submitted online at <http://belgipaediatrics.com/index.php/bjp/submissions>.

Outline of the online submission process

The online submission platform consists of five modules: 'Start', 'Upload Submission', 'Enter Metadata', 'Confirmation', 'Next Steps'.

- 1.1. 'Start'
 - 1.1.1. Make a choice of section and category of the manuscript.
 - 1.1.2. Check all submission requirements.
 - 1.1.3. Letter to the editor: provide a brief explanation of why the manuscript should be considered for publication in the *Belgian Journal of Paediatrics* and mention additional information that may be useful to the editor. Authors are strongly encouraged to provide the names and email addresses of 4 potential reviewers.
 - 1.1.4. Check author under 'Submit As'.
 - 1.1.5. Check 'Acknowledge the copyright statement'.
2. 'Upload submission'
 - 2.1. Pay attention please: in this module only the manuscript body and supplementary files, such as figures, tables, authorizations, parental consent, letter to the editor or other supplements) can be uploaded. The title, abstract, authors' names and affiliations and keywords should be entered in the metadata module.
 - 2.2. Manuscripts should be submitted as single-line spaced Word files in Arial font size 10.
 - 2.3. Please read carefully and apply the editorial rules underneath before submitting your manuscript.
3. 'Enter Metadata'
 - 3.1. Title, abstract, list of contributors and keywords
 - 3.1.1. Authors should be entered in the list of contributors. Author's affiliation, e-mail address, and other personal data can be edited. The order of authors and corresponding author (principal author) can be defined.
 - 3.1.2. Authors should pay particular attention to keywords as keywords are used by search engines to retrieve articles. To enhance traceability and impact of their work authors are encouraged to use MeSH terms (Medical Subject Headings) as keywords. MeSH provides tools to help authors: MeSH on demand, an automatic identification of terms from the abstract text (available from: <https://meshb.nlm.nih.gov/MeSHonDemand>) and MeSH browser to search terms from an existing list of keywords (available from: <https://meshb.nlm.nih.gov/search>).
4. Confirmation: go back to review and adjust any of the information you have entered before continuing. When you are ready, click "Finish Submission"

Authors should meet the criteria for authorship according to the "Uniform Requirements for Manuscripts Submitted to Biomedical Journals: Writing and Editing for Biomedical Publication" available at www.icmje.org. Each person listed as an author is expected to have participated in the manuscript to a significant extent. Persons who have contributed to the study or manuscript but who do not fulfil the criteria for authorship have to be listed under a heading "acknowledgments". Although the editors and reviewers make every effort to ensure the validity of published manuscripts, the final responsibility rests with the authors, not with the Journal, its editors, or the publisher.

Language: Manuscripts must be submitted in English. The chosen English spelling, UK or US spelling must be used consistently throughout the article. It is recommended that authors, who are not very familiar with English, are strongly encouraged to seek assistance in writing the article.

Scientific writing:

- Bacteria names should be italicized, e.g. *Staphylococcus aureus*. After writing the complete name of a microorganism upon first use, the genus name can be shortened to just the capital letter, e.g. *S. aureus*. When discussing unnamed species, the abbreviation 'sp.' is used to refer to a single unnamed species, and 'spp.' refers to more than one unnamed species. More information can be found at <https://www.enago.com/academy/write-scientific-names-in-a-research-paper-bacteria/>.
- Virus names (the organism that makes you sick) should not be italicized. Virus species names should be written in italics and should not be abbreviated. More information can be found at <https://talk.ictvonline.org/information/w/faq/386/how-to-write-virus-species-and-other-taxa-names>.
- Gene symbols should be italicized, e.g. CFTR gene. Full written gene names should not be italicized, e.g. cystic fibrosis transmembrane conductance regulator gene. Gene products should not be italicized, e.g. CFTR protein. More information can be found at <https://insight.jci.org/kiosks/publish/genestyle>.

Information that may allow identification of patients: information that could possibly identify patients should not be included in the paper, unless the information is essential for scientific purposes. A signed informed consent from patients and their parents or legal guardians authorizing publication should be added as a separate file to the manuscript.

Abstracts: Abstracts should not contain references. Preferably, abbreviations should not appear in abstracts. However, if important for readability two or three different abbreviations can be accepted. These abbreviations should be spelled out at their first occurrence in the abstract. Abstracts for Research articles must be limited to 250 words and must be structured to the following headings: Objective, Methods, Results, Interpretation / Conclusion. Abstracts for Case reports or Short Communications must be limited to 100 words and should not include subsections.

Abbreviations: Always spell out abbreviations at first mention and place the acronym or abbreviation in parentheses immediately after. All subsequent uses, including tables and figures, should use the abbreviation or acronym. Abbreviations should be limited to terms that are both long and frequently (more than three times) repeated in the text. Try to avoid using more than six abbreviations in a paper, otherwise the text appears to be written in code.

Text: Organise the manuscript according to the instructions in the article type section. Sections must appear in the following order: Introduction, Materials and Methods, Results, and Discussion, Conclusion, Acknowledgements if any, Conflicts of Interest, References, Figure legends. Acknowledgements should include individuals who have contributed to the work (provided materials, technical assistance, etc.), but do not fulfil the criteria for authorship; all such individuals should agree to being included in this way before the manuscript is submitted. The Acknowledgements should also include sources of financial support for the work.

Data Analysis: Description of data analysis should provide the specific methods used, their rationale, the underlying assumptions, whether data met those assumptions, and how any missing data were handled.

Units of measurement and laboratory values: Follow internationally accepted rules and conventions: use the international system of units (SI). If other units are mentioned, please give their equivalent in SI. If applicable, normal values should be given in parenthesis when the value is first stated.

Drugs and other products: non-proprietary names of drugs or other products should be used, unless a specific trade name is essential for discussion.

Eponyms and acronyms: Eponyms should be used in their non-possessive form (e.g. Down syndrome and not Down's syndrome). Acronyms should be avoided. If this is not possible, they should be fully explained when first used.

Tables: Tables should be printable in a single page in portrait orientation. They should be typed in the same font as the rest of the paper, as text tables (rather than as figures). Screen captured tables are not allowed. Tables should be numbered in order of appearance in the text. Tables and their legends should be submitted as separate files.

Figures: All figures must be submitted as separate files in JPEG format. Do not submit your figures embedded in a Microsoft Word or Adobe PDF document (i.e., as a .DOC or a .PDF file). The resolution must be at least 600 dpi. Figures should be cited in order of appearance. Each figure must have a legend. Figure legends should appear after the References, as part of the main document of the paper.

Please do not include extra text (including keys and headings) in the artwork, spell out keys and headings in the figure legend instead. Photographs of recognizable persons should be accompanied by a signed release from the patient or legal guardian authorizing publication, as described above. Masking eyes to hide identity is not sufficient.

Patient privacy, informed consent and ethical standards: If the work involves the use of human subjects, the author should ensure that the work has been carried out in accordance with The Code of Ethics of the World Medical Association (Declaration of Helsinki) for experiments involving humans. Authors should include a statement in the manuscript that written informed consent was obtained from the parents or guardians of the children who served as subjects of the study and, when appropriate, assent from the patients themselves. For clinical trials and clinical studies, the number and place of approval by an ethical committee has to be mentioned in the 'methods' section, as well as the registration number and the site of registry for clinical trials. The privacy rights of human subjects must always be observed. Race / ethnicity, gender or religion should only be mentioned if relevant to the content or purpose of the article.

Animal rights: All animal experiments should comply with the ARRIVE guidelines and should be carried out in accordance with EU Directive 2010/63/EU for animal experiments, or the National Institutes of Health guide for the care and use of Laboratory animals (NIH Publications No. 8023, revised 1978) and the authors should clearly indicate in the manuscript that such guidelines have been followed. The sex of animals must be indicated, and where appropriate, the influence (or association) of sex on the results of the study.

References: Arrange references in order of first appearance in the text. The references must be formatted according to Vancouver style (Quick reference guide available from: https://guides.lib.monash.edu/ld.php?content_id=48260115).

Reference numbers in the text must be put at the end of the sentence, between brackets and inside the punctuation. Separate by a comma if more than one reference is cited, for example (1,5,8). For sequences of consecutive numbers, the first and last number of the sequence should be separated by a hyphen, for example (1-4). Only published papers or papers in press should be included in the reference list. Personal communications or unpublished data must be cited in parentheses in the text with the author's names, the source and year.

The reference list, numbered in the order of mention in the text, must appear at the end of the manuscript.

For journal articles:

Authors. Title of the Article. Name of the Journal. Publication year;Volume number¹ (Issue number) :pagination. According to the Uniform Requirements the first six authors are named, followed by et al. if there's more than six. Authors are referenced as their surname followed by initials. Separate authors' names by a comma if more than one author. Abbreviate journal titles in the style used in the NLM Catalog (available from: <https://www.ncbi.nlm.nih.gov/nlmcatalog/journals/>). If in a journal a volume page numbering goes uninterrupted, the number of the issue may be omitted.

Examples:

Less than 6 authors: Gonzalez-Aguero A, Vicente-Rodriguez G, Gomez-Cabello A, Ara I, Moreno LA, Casajus JA. A combined training intervention programme increases lean mass in youths with Down syndrome. *Res Dev Disabil*. 2011;32(6):2383-8.

More than 6 authors: Bervoets L, Van Noten C, Van Roosbroeck S, Hansen D, Van Hoorenbeeck K, Verheyen E, et al. Reliability and Validity of the Dutch Physical Activity Questionnaires for Children (PAQ-C) and Adolescents (PAQ-A). *Arch Public Health*. 2014;72(1):47.

For an article published online ahead of the print version: Bilal J, Riaz IB, Naqvi SAA, Bhattacharjee S, Obert MR, Sadiq M, et al. Janus Kinase Inhibitors and Risk of Venous Thromboembolism: A Systematic Review and Meta-analysis. *Mayo Clin Proc*. 2021 Apr 8;S0025-6196(21)00054-9. doi: 10.1016/j.mayocp.2020.12.035. Online ahead of print.

For electronic journal articles:

The word [Internet] in square brackets should be inserted after the abbreviated journal title.

1. If available.

The date cited [in square brackets] must be included after the date of publication.

The URL (web address) must be included at the end of the reference.

For electronic journal articles with a DOI, include the DOI (digital object identifier) at the end of the reference, after the URL.

Examples:

Stockhausen L, Turale S. An explorative study of Australian nursing scholars and contemporary scholarship. *J Nurs Scholarsh* [Internet]. 2011 Mar [cited 2013 Feb 19];43(1):89-96. Available from: <http://search.proquest.com/docview/858241255>.

Kanneganti P, Harris JD, Brophy RH, Carey JL, Lattermann C, Flanagan DC. The effect of smoking on ligament and cartilage surgery in the knee: a systematic review. *Am J Sports Med* [Internet]. 2012 Dec [cited 2013 Feb 19];40(12):2872-8. Available from: <http://ajs.sagepub.com/content/40/12/2872> DOI: 10.1177/0363546512458223.

For a book:

Print book: Authors. Title of book. Edition number (if not first). Place of Publication: Publisher; Year of publication. Pagination.

Electronic book: Authors. Title of web page [Internet]. Place of publication: Publisher (or sponsor of website); year published [cited YYYY Mon DD]. Number of pages. Available from: URL DOI: (if available).

Examples:

For a book: Carlson BM. Human embryology and developmental biology. 4th ed. St. Louis: Mosby; 2009. 541 p.

For an electronic book: Shreeve DF. Reactive attachment disorder: a case-based approach [Internet]. New York: Springer; 2012 [cited 2012 Nov 2]. 85 p. Available from: <http://dx.doi.org/10.1007/978-1-4614-1647-0>.

For a chapter in a book:

In a print book: Authors. Title of chapter. In: Editor AA, Editor BB, Editors. Title of book. Edition number (if not first). Place of publication: Publisher, year of publication. Start and end page (of chapter).

In an electronic book: Authors. Title of chapter. In: Editor AA, Editor BB, Editors. Title of book [Internet]. Place of publication: Publisher, year of publication. [cited YYYYMonDD]. Page or chapter number/. Available from: URL DOI (if available).

Example:

In a print book: Meltzer PS, Kallioniemi A, Trent JM. Chromosome alterations in human solid tumors. In: Vogelstein B, Kinzler KW, editors. The genetic basis of human cancer. New York: McGraw-Hill; 2002. p. 93-113.

In an electronic book: Halpen-Felsher BL, Morrell HE. Preventing and reducing tobacco use. In: Berlan ED, Bravender T, editors. Adolescent medicine today: a guide to caring for the adolescent patient [Internet]. Singapore: World Scientific Publishing Co.; 2012 [cited 2012 Nov 3]. Chapter 18. Available from: http://www.worldscientific.com/doi/pdf/10.1142/9789814324496_0018.

More examples of other published, particularly material from internet, and unpublished material can be found in the quick Vancouver reference guide (https://guides.lib.monash.edu/ld.php?content_id=48260115) or on the website of the U.S. National Library of Medicine: https://www.nlm.nih.gov/bsd/uniform_requirements.html.

Refer to the List of Journals Indexed in Index Medicus for abbreviations of journal names, or access the list at <http://www.nlm.nih.gov/archive/20130415/tsd/serials/lji.html>.

Disclosure of potential conflicts of interest: The corresponding author must disclose any conflicts of interest on behalf of all co-authors. Co-author enquiries should be recorded and retained by the corresponding author. The disclosure declaration must be written in a separate paragraph after the conclusion and before the references.

After submission

Manuscripts must comply with the guidelines described in the instructions for authors. After submission, the manuscripts are first reviewed editorially. Manuscripts not prepared according to the instructions for authors will be returned to the author(s) before starting the review process.

All manuscripts considered for publication undergo peer review. The editors assign at least two external and independent reviewers. The reviewers' names are blinded to the authors. Reviewers are requested to maintain the confidentiality of the review process: not sharing, discussing with third parties, or disclosing information from the reviewed paper.

When resubmitting a manuscript after review the authors should indicate clearly their responses to the reviewers' comments. A document in which the reviewers'

comments are answered point by point should be provided with the revised manuscript and include a copy of the original manuscript with track changes displaying the changes made. All co-authors should approve the revised manuscript version. The corresponding author should confirm approval in the point-by-point answer document. All components of the manuscript (point-by-point response letter, clean revised manuscript, manuscript with track changes, figures, tables, etc.) must be resubmitted even if no changes have been made at revision. To submit a revision, go to <https://belgjaediatrics.com/index.php/bjp/login> and log in as an Author. Your submission record can be found by clicking on "View" → "Revisions" → "Upload file".

After acceptance

Corresponding authors will receive electronic page proofs to check the copy-edited and typeset article before publication. Portable document format (PDF) files of the typeset pages and support documents will be sent to the corresponding author by e-mail. It is the author's responsibility to ensure that there are no errors in the proofs. Changes that have been made to conform to journal style will stand if they do not alter the authors' meaning. Only the most critical changes to the accuracy of the content will be made, no substantial changes can be made at this point. The publisher reserves the right to deny any changes that do not affect the accuracy of the content. Proofs must be checked carefully, and corrections returned within 1 week of reception. Any errors found after this time will result in an erratum and not an article correction.

Publication embargo: Publication embargo as described in the editorial policy section applies until effective publication of an accepted manuscript.

Corrections: Requests to publish corrections should be sent to the editorial office. Corrections are reviewed by the editors and published in the next journal issue as an erratum.

Copyright: By accepting publication in the Belgian Journal of Paediatrics authors automatically transfer copyright to the journal.

Reprints: Reprints are available from the website of the Belgian Society of Paediatrics at <http://bvksbp.be/bjp/php>.

Instructions for peer reviewers

Review of a submitted manuscript by at least two external and independent reviewers who are solicited by the editors. The reviewers' names will be blinded to the authors. Authors' identities are not blinded to the reviewers.

Reviewers should only agree if they feel qualified to review a manuscript and are able to return the review within a reasonable time-frame of maximum three weeks. If they cannot review, it is helpful to make suggestions for alternative reviewers.

Reviewers must refuse to review a manuscript in case of any potentially conflicting or competing interest.

Reviewers are requested to maintain confidentiality about the manuscripts and the information they contain.

Reviewers must provide a fair, honest, and unbiased assessment of the strengths and weaknesses of the manuscript. Comments to the authors will be passed in full to authors. The reviewers can also provide additional confidential comments to the editors, which will not be passed to the authors.

If the reviewer has concerns about misconduct during the elaboration or submission of the manuscript, he must notify the editor. This also applies to the case where the reviewer notices important similarities between the manuscript and a published article.

Instructions for invited editors

Each year, a number of issues address a special chapter dedicated to a particular topic. Two guest editors, a Dutch-speaking and a French-speaking, are responsible for the content of these chapters.

A number of six manuscripts per chapter is expected. If more than six articles are needed to elaborate the topic of the chapter correctly, the editors can decide to spread the chapter over two issues.

The tasks of the invited editors are:

- To make choices of topics
- To invite authors
- To supervise the manuscripts in terms of content
- To protect the expected deadline for publication
- To write an editorial introducing the chapter

Editorial review and solicitation of peer reviewers will be done by the editorial team of the BJP.

Vitamine D

Il existe une solution plus simple que de compter les gouttes
Er bestaat iets gemakkelijker dan druppels tellen



VISTA-D3™

PETITS COMPRIMÉS FONDANTS
SMELTTABLETJES



5 DOSAGES / DOSERINGEN (ui/ie)

400 – 600 – 800 – 1000 – 2000 – (3000 pour adultes / voor volwassenen)

ADMINISTRATION TRÈS PRATIQUE / PRAKTISCHE TOEDIENING

- **ENFANTS:** sucer ou croquer
- **ENFANTS AVEC MALABSORPTION:** laisser fondre sous la langue
- **BÉBÉS:** dissoudre dans une petite cuiller d'eau ou dans le biberon
- **KINDEREN:** zuigen of knabbelen
- **KINDEREN MET MALABSORPTIE:** laten smelten onder de tong
- **BABY'S:** oplossen in een lepeltje water of in de zuigfles

TRÈS BIEN ACCEPTÉ / ZEER GOED AANVAARD

- **GOÛT FRAIS ET NEUTRE**
- **SANS:** lactose, gluten, sucre, édulcorant synthétique, colorants
- **FRISSE, NEUTRALE SMAAK**
- **ZONDER:** lactose, gluten, suiker, synthetische zoetstoffen, kleurstoffen

MOINS DE 5€ PAR MOIS / MINDER DAN 5€ PER MAAND

VISTA-D3™

avec vista pour vos petits patients
met vista voor uw patientjes

BESOIN D'ECHANTILLONS / STALEN AANVRAGEN

Envoyez votre choix et votre adresse postale par mail à:

Email uw keuze en postadres naar:

office@vitalife.be

